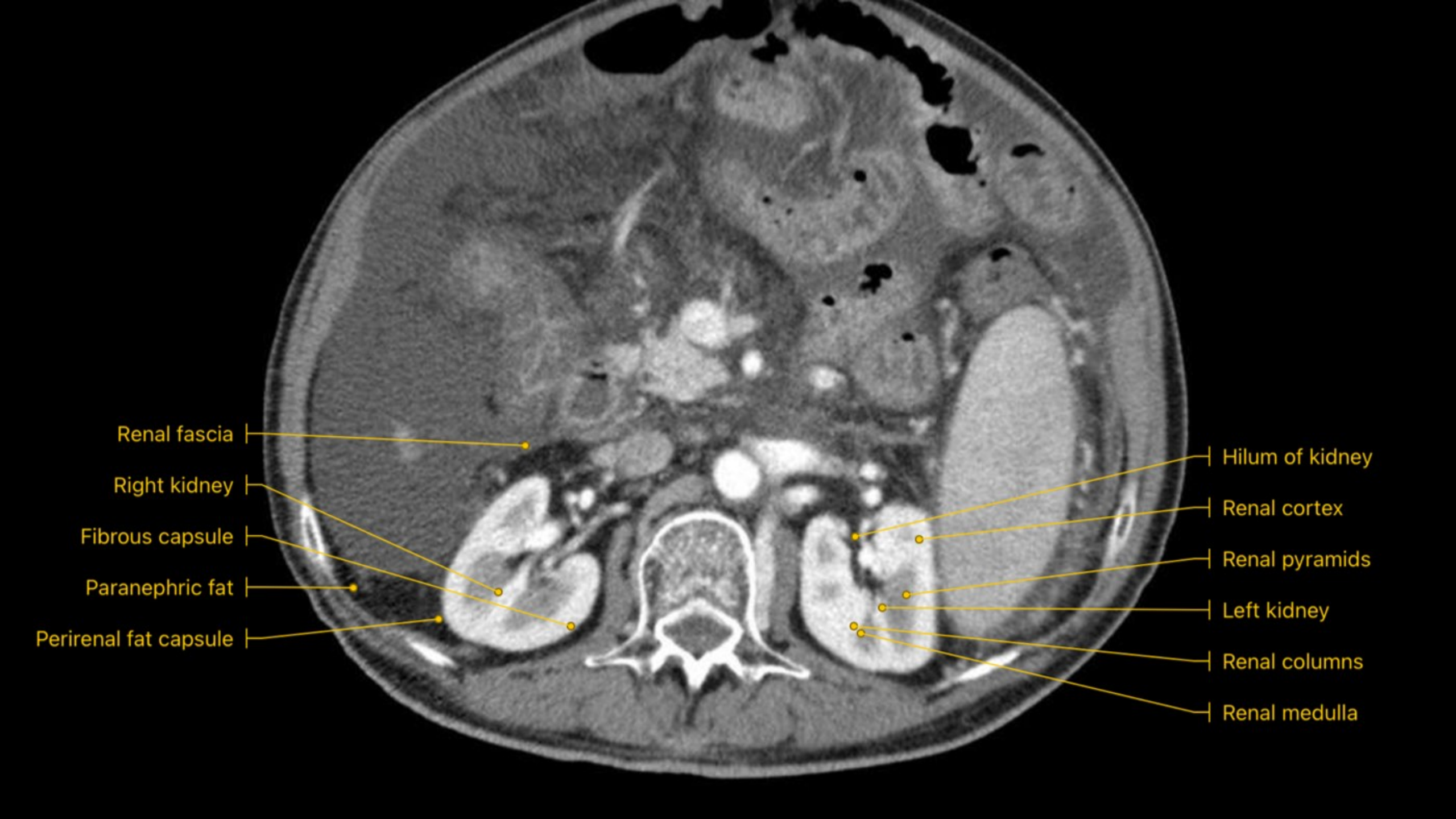
Renal fascia
Right kidney
Fibrous capsule
Paranephric fat
Perirenal fat capsule
Hilum of kidney
Renal cortex
Renal pyramids
Left kidney
Renal columns
Renal medulla

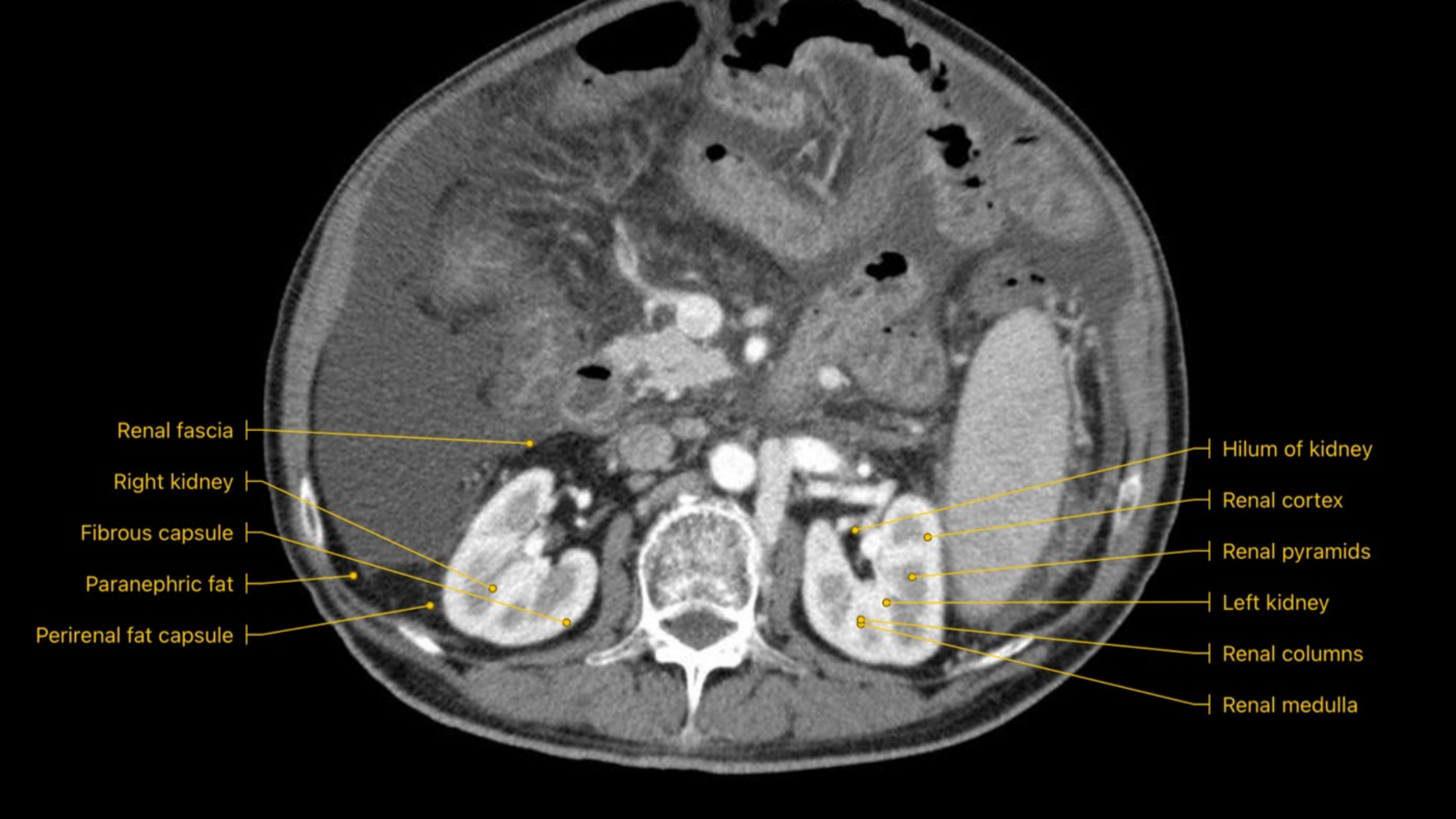
Renal fascia
Right kidney
Fibrous capsule
Paranephric fat
Perirenal fat capsule
Hilum of kidney
Renal cortex
Renal pyramids
Left kidney
Renal columns
Renal medulla

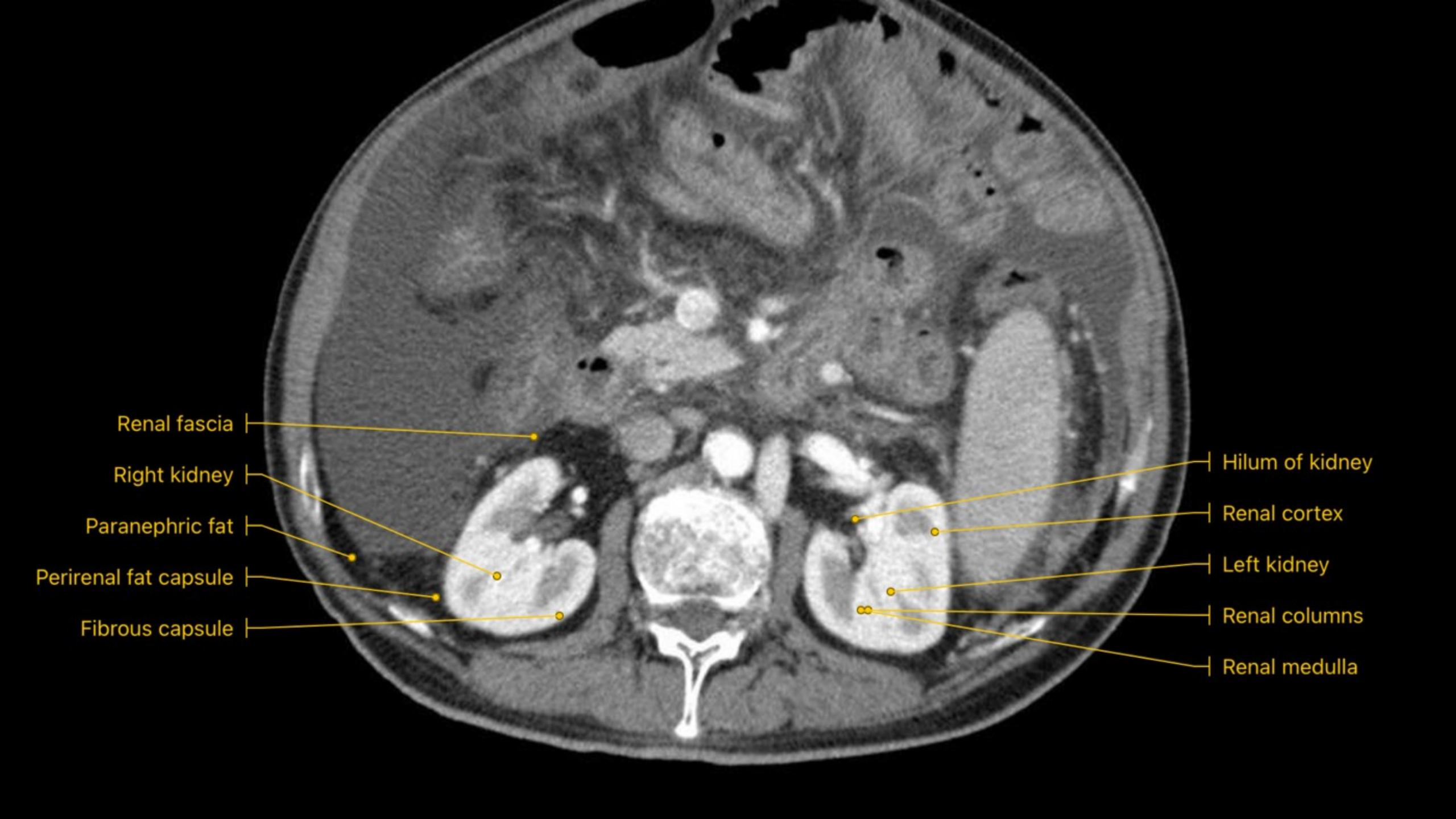
Renal fascia
Right kidney
Paranephric fat
Perirenal fat capsule
Fibrous capsule
Hilum of kidney
Renal cortex
Left kidney
Renal columns
Renal medulla

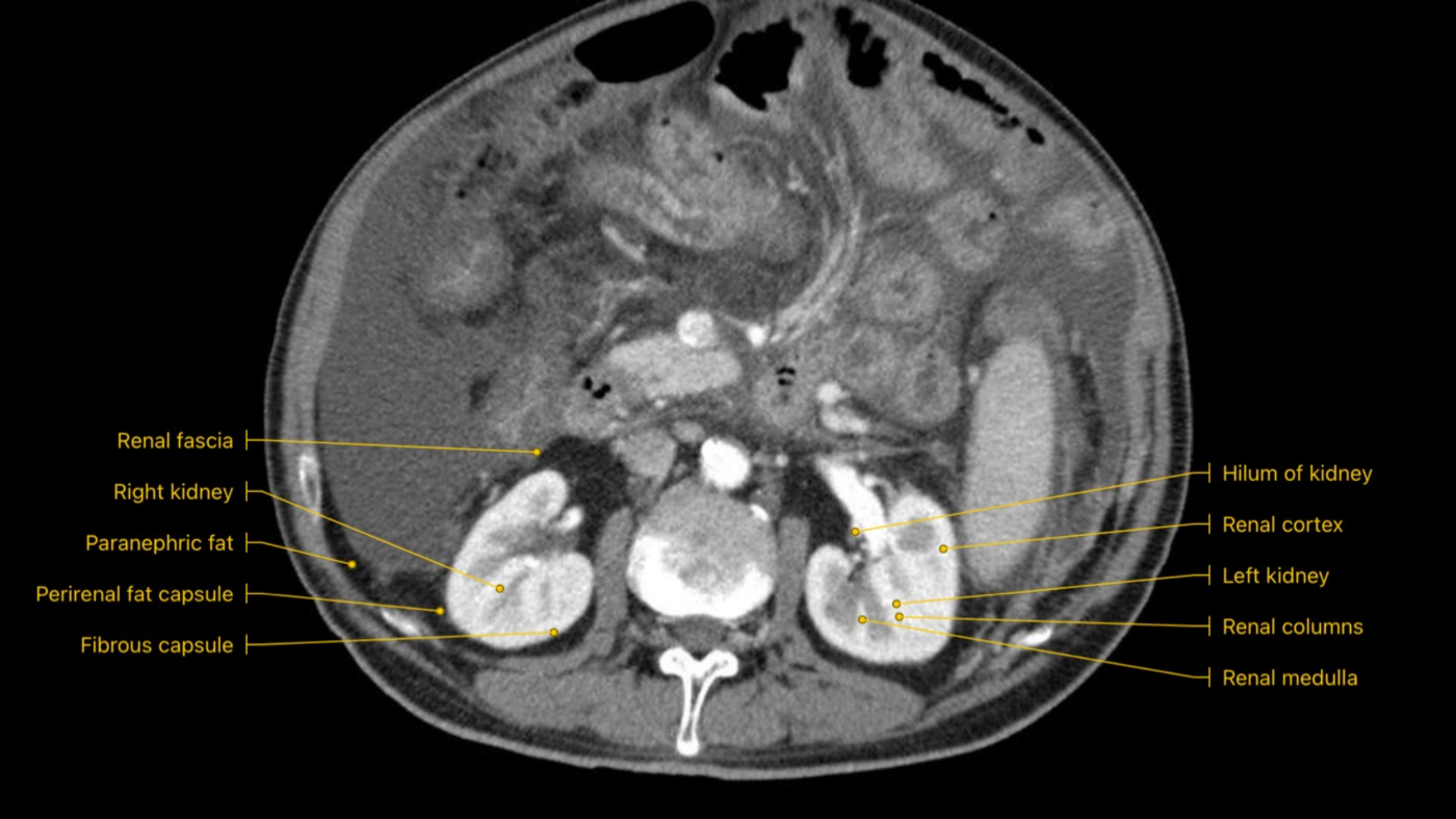
Renal fascia
Right kidney
Paranephric fat
Perirenal fat capsule
Fibrous capsule
Hilum of kidney
Renal cortex
Left kidney
Renal columns
Renal medulla

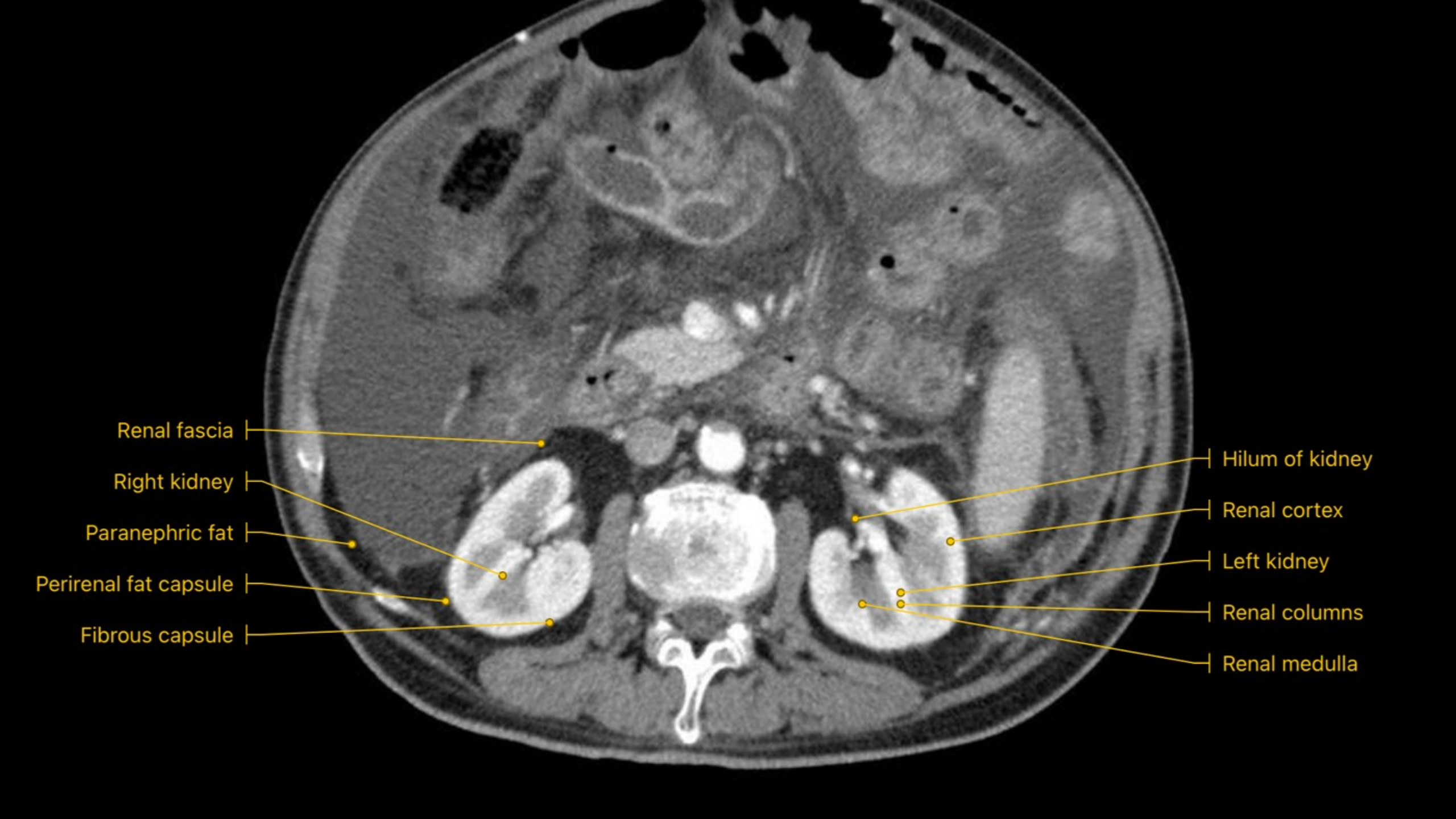
Renal fascia
Right kidney
Paranephric fat
Perirenal fat capsule
Fibrous capsule
Hilum of kidney
Renal cortex
Left kidney
Renal columns
Renal medulla

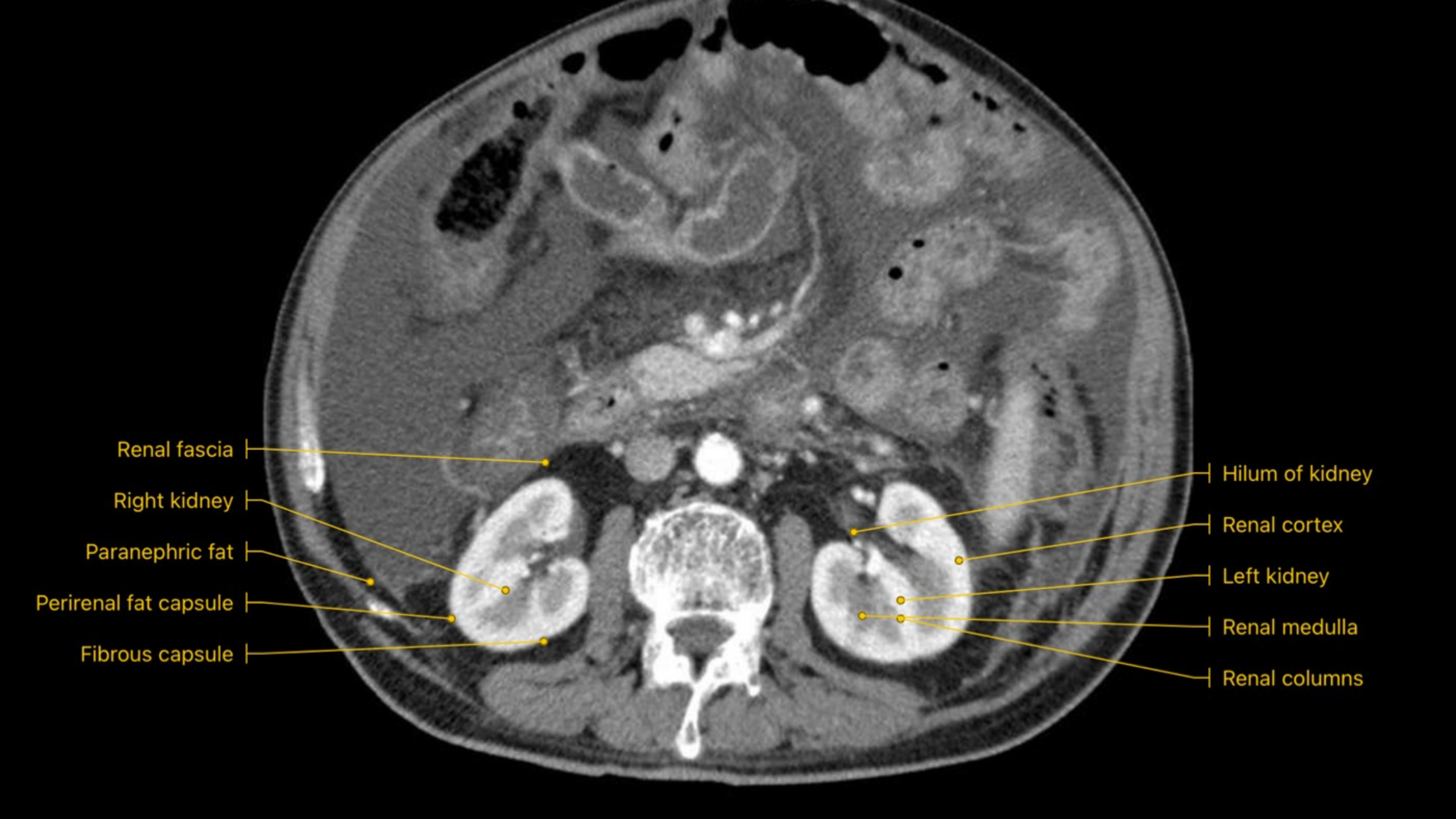
Renal fascia
Right kidney
Paranephric fat
Perirenal fat capsule
Fibrous capsule
Hilum of kidney
Renal cortex
Left kidney
Renal medulla
Renal columns

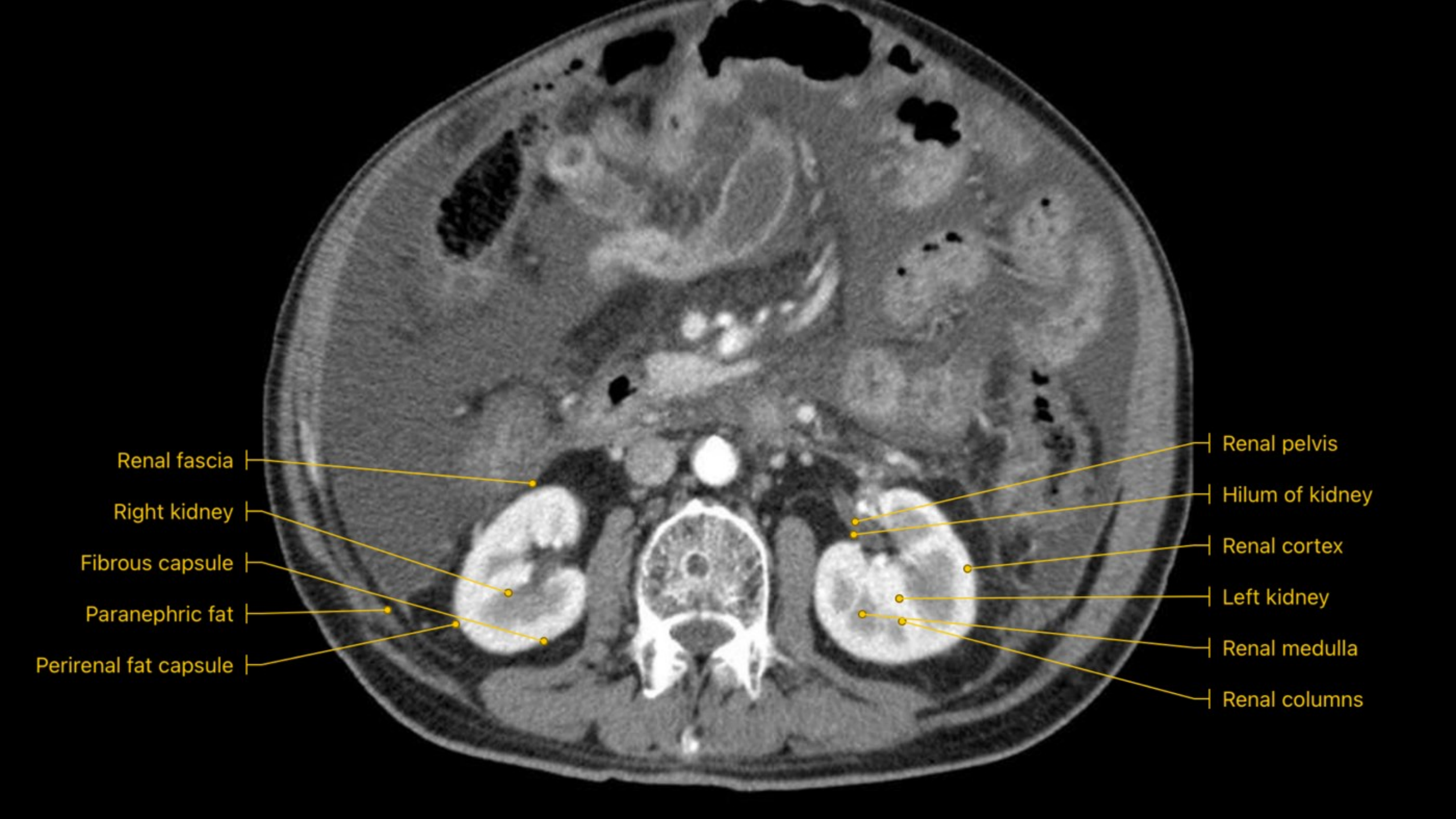
Renal fascia
Right kidney
Fibrous capsule
Paranephric fat
Perirenal fat capsule
Renal pelvis
Hilum of kidney
Renal cortex
Left kidney
Renal medulla
Renal columns

Right ureter
Renal fascia
Right kidney
Fibrous capsule
Perirenal fat capsule
Paranephric fat
Left ureter
Hilum of kidney
Renal pelvis
Renal cortex
Left kidney
Renal medulla
Renal columns

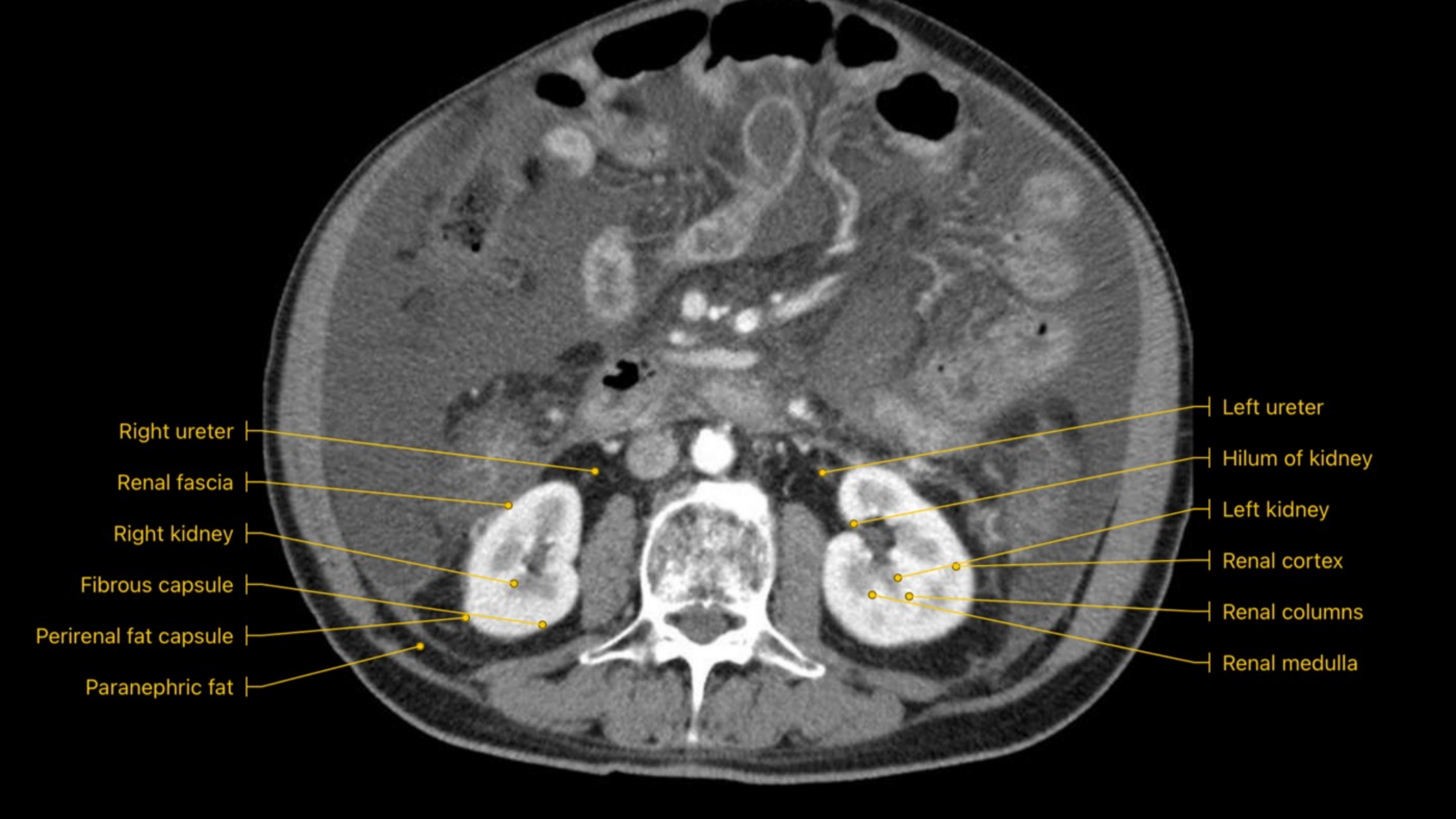
Right ureter
Renal fascia
Right kidney
Fibrous capsule
Perirenal fat capsule
Paranephric fat
Left ureter
Hilum of kidney
Left kidney
Renal cortex
Renal columns
Renal medulla

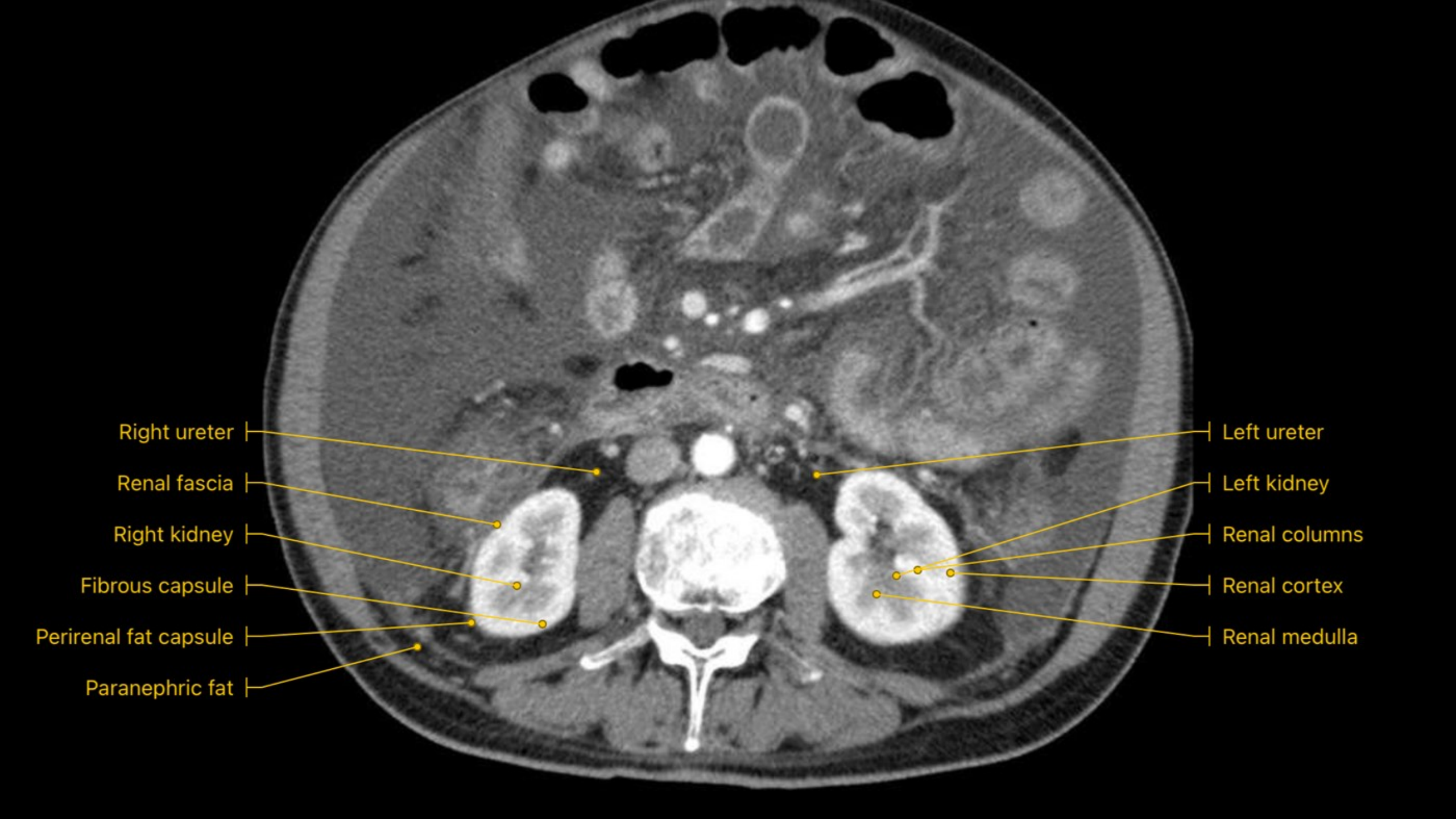
Right ureter
Renal fascia
Right kidney
Fibrous capsule
Perirenal fat capsule
Paranephric fat
Left ureter
Left kidney
Renal columns
Renal cortex
Renal medulla

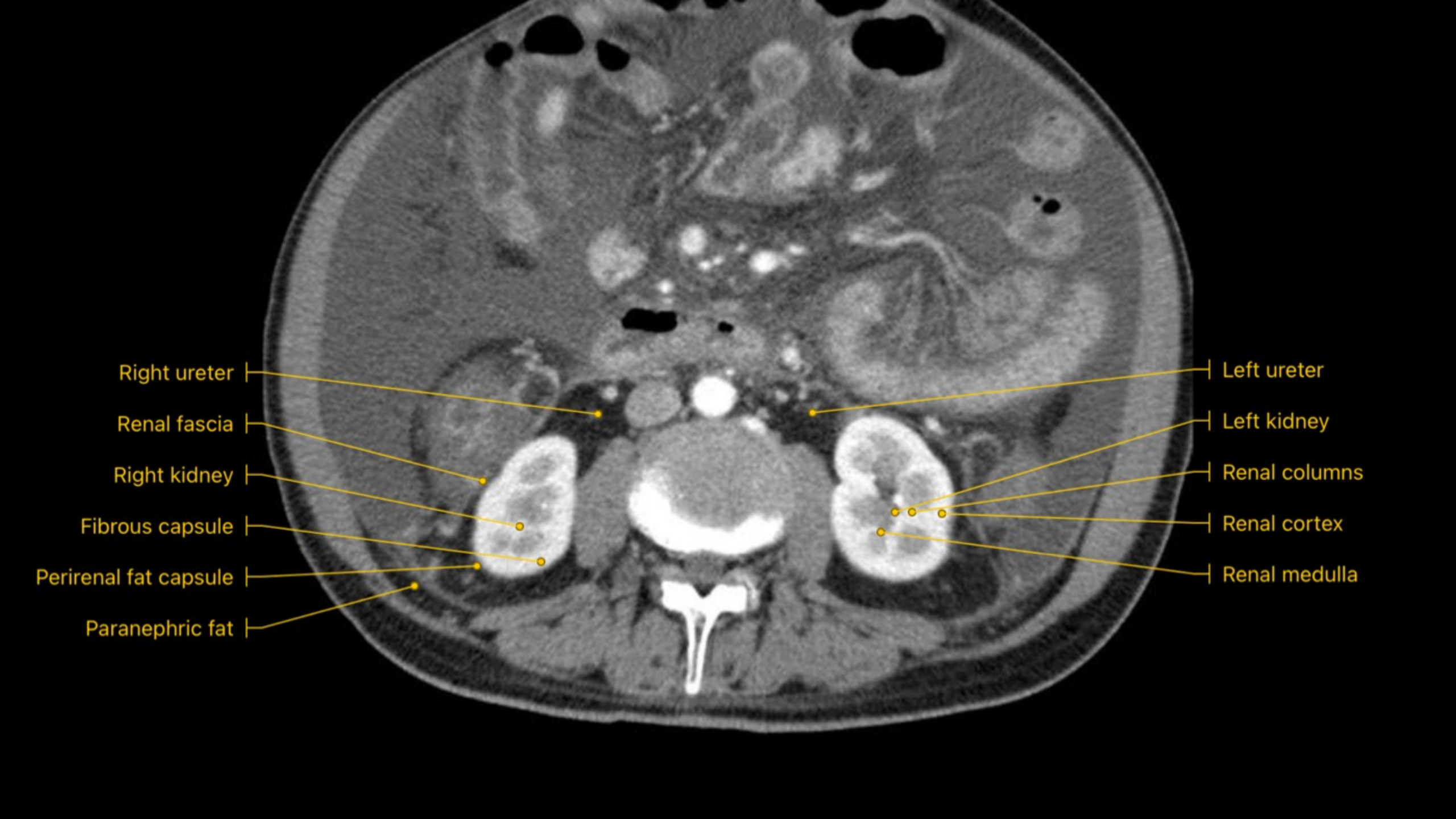
Right ureter
Renal fascia
Right kidney
Fibrous capsule
Perirenal fat capsule
Paranephric fat
Left ureter
Left kidney
Renal columns
Renal cortex
Renal medulla

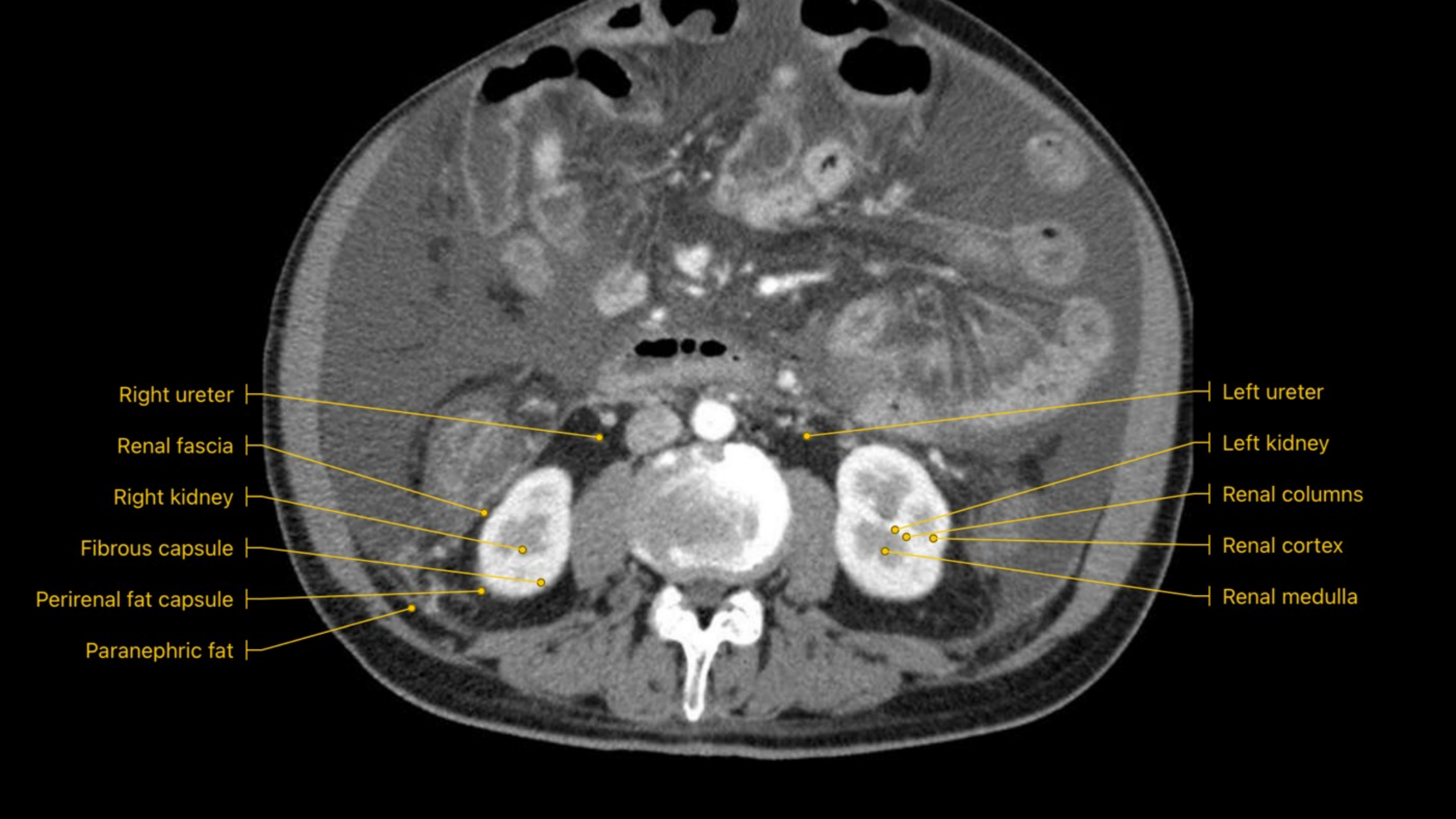
Right ureter
Renal fascia
Right kidney
Fibrous capsule
Perirenal fat capsule
Paranephric fat
Left ureter
Left kidney
Renal columns
Renal cortex
Renal medulla

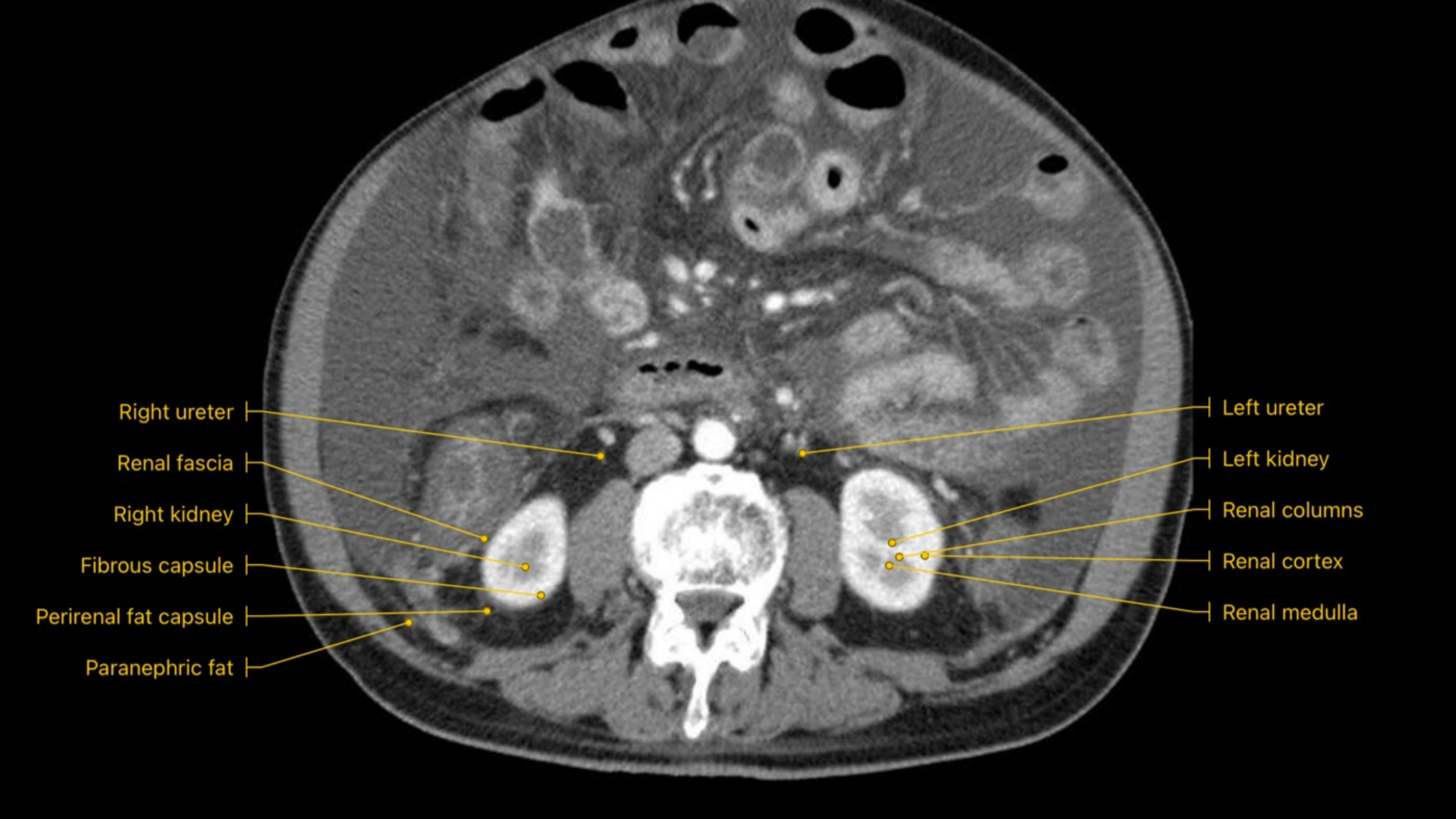
Right ureter
Renal fascia
Right kidney
Fibrous capsule
Perirenal fat capsule
Paranephric fat
Left ureter
Left kidney
Renal columns
Renal cortex
Renal medulla

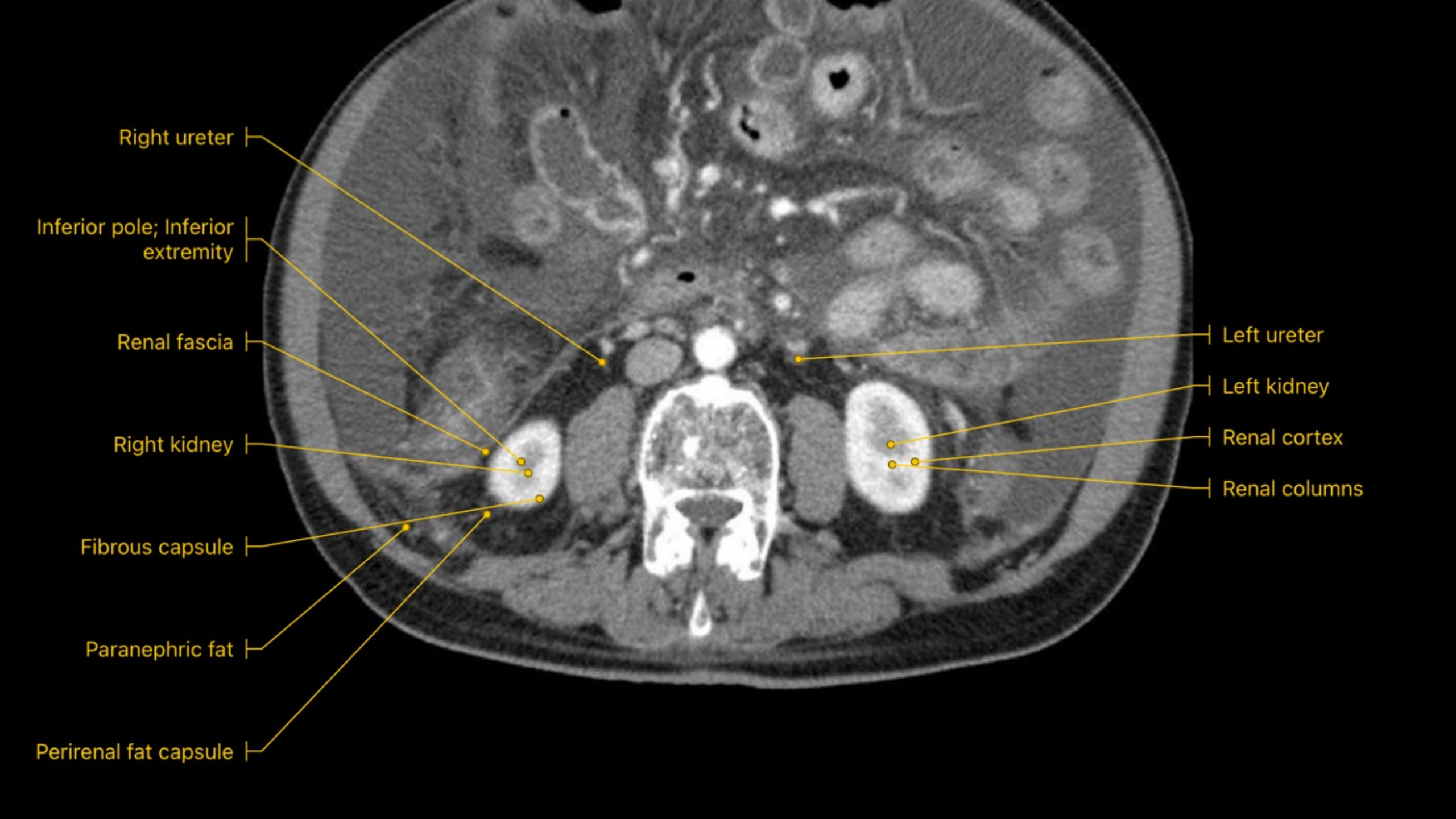
Right ureter
Inferior pole; Inferior extremity
Renal fascia
Right kidney
Fibrous capsule
Paranephric fat
Perirenal fat capsule
Left ureter
Left kidney
Renal cortex
Renal columns

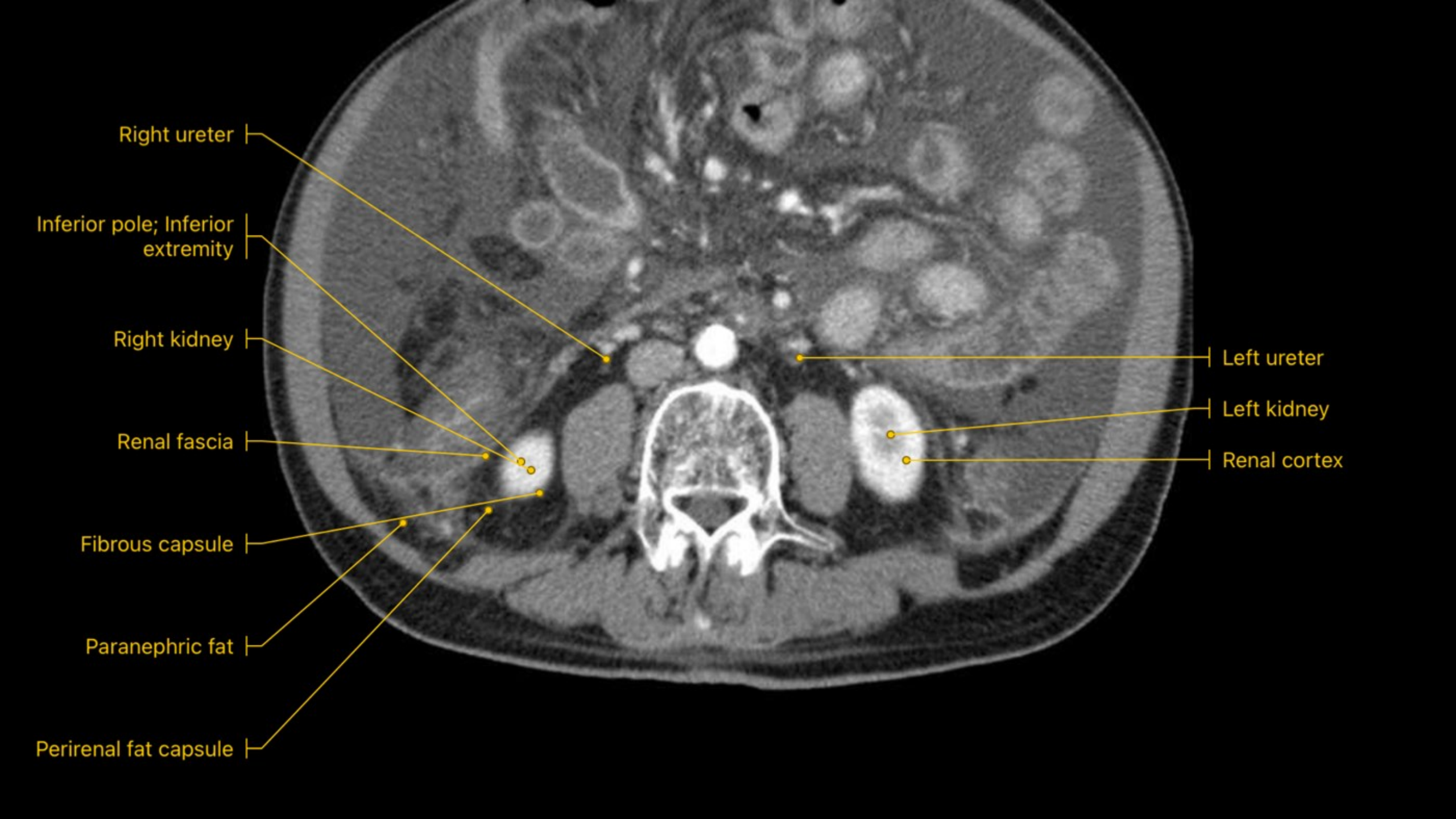
Right ureter
Inferior pole; Inferior extremity
Right kidney
Renal fascia
Fibrous capsule
Paranephric fat
Perirenal fat capsule
Left ureter
Left kidney
Renal cortex

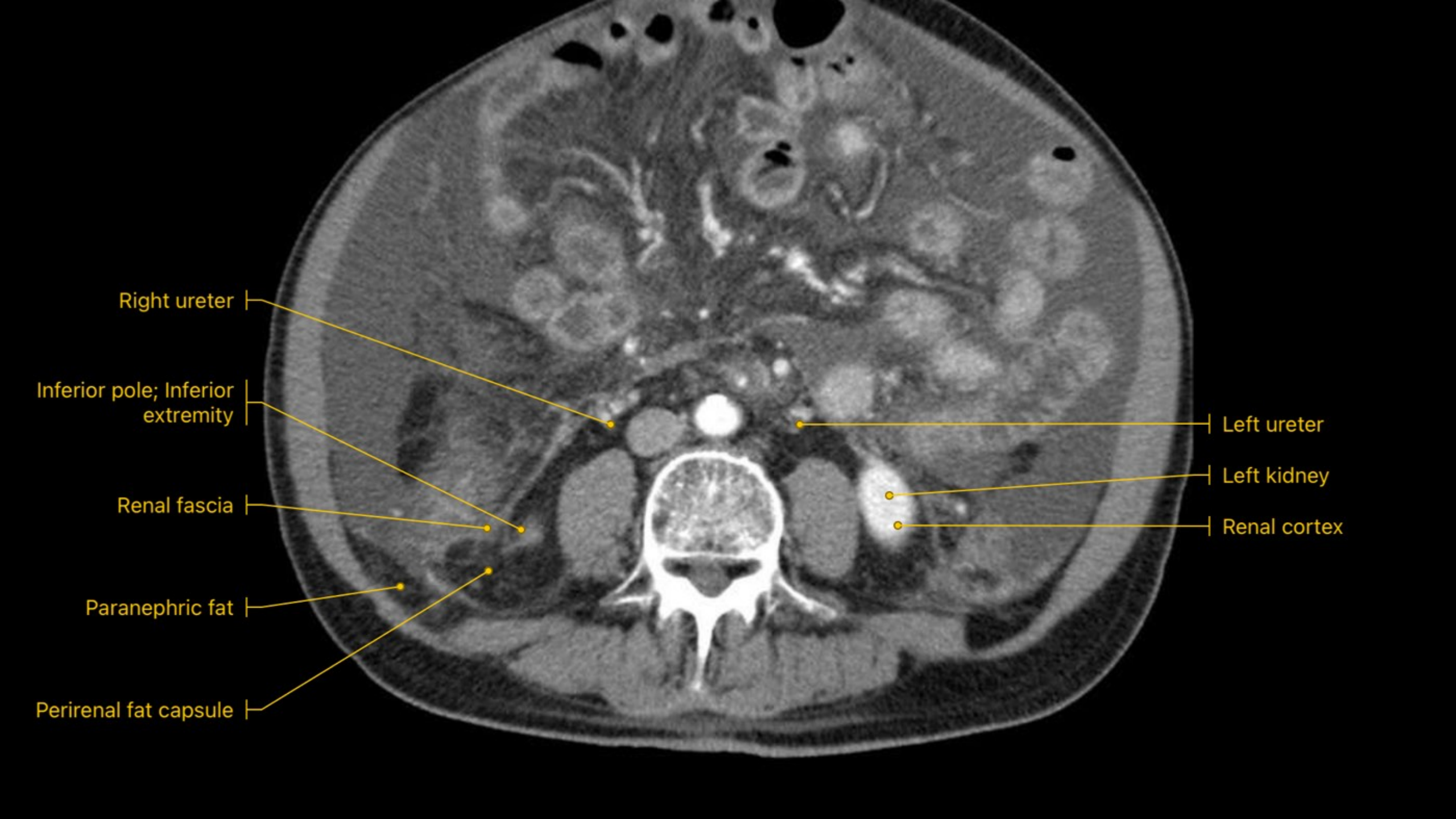
Right ureter
Inferior pole; Inferior extremity
Renal fascia
Paranephric fat
Perirenal fat capsule
Left ureter
Left kidney
Renal cortex

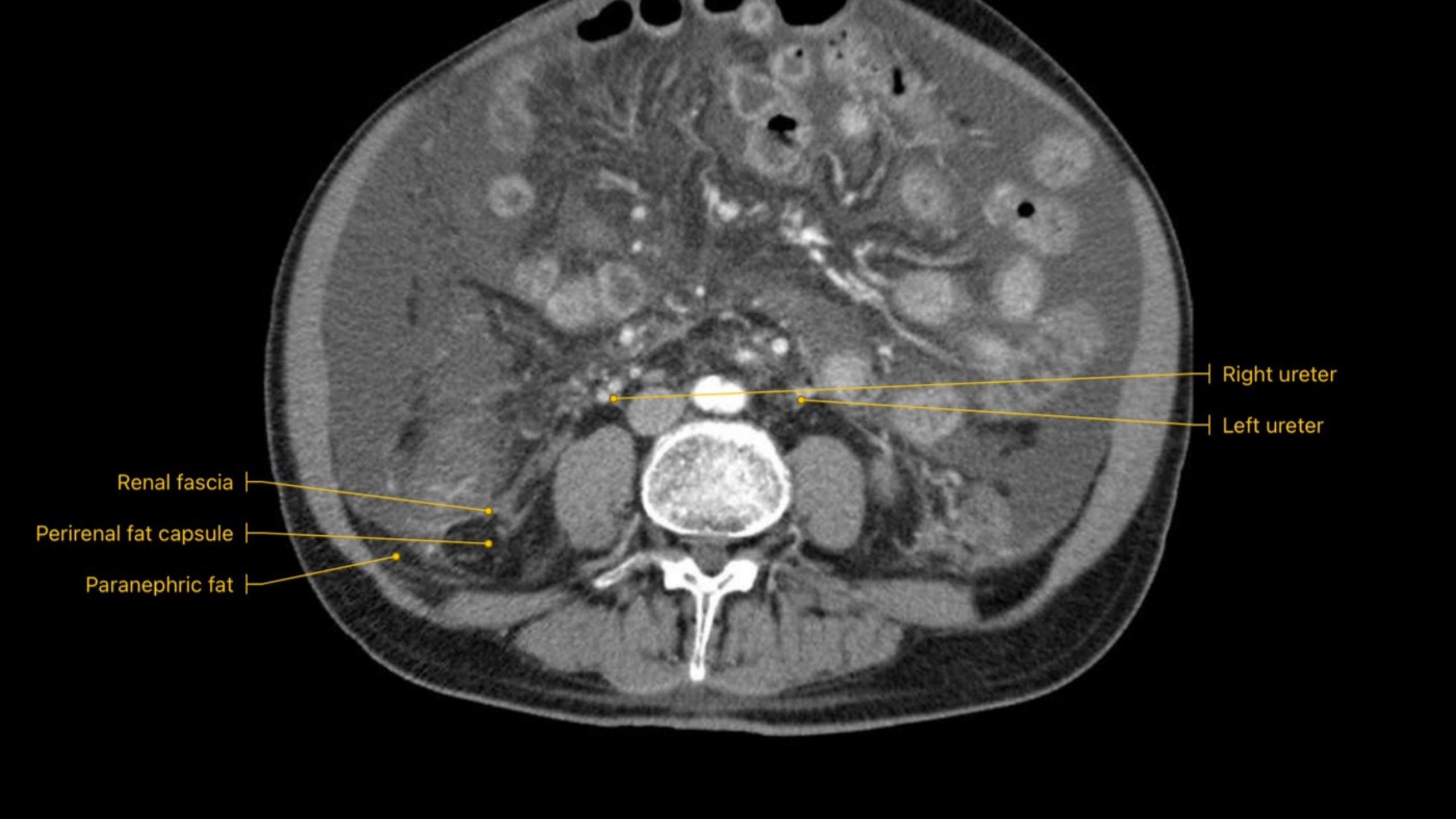
Right ureter
Left ureter
Renal fascia
Perirenal fat capsule
Paranephric fat

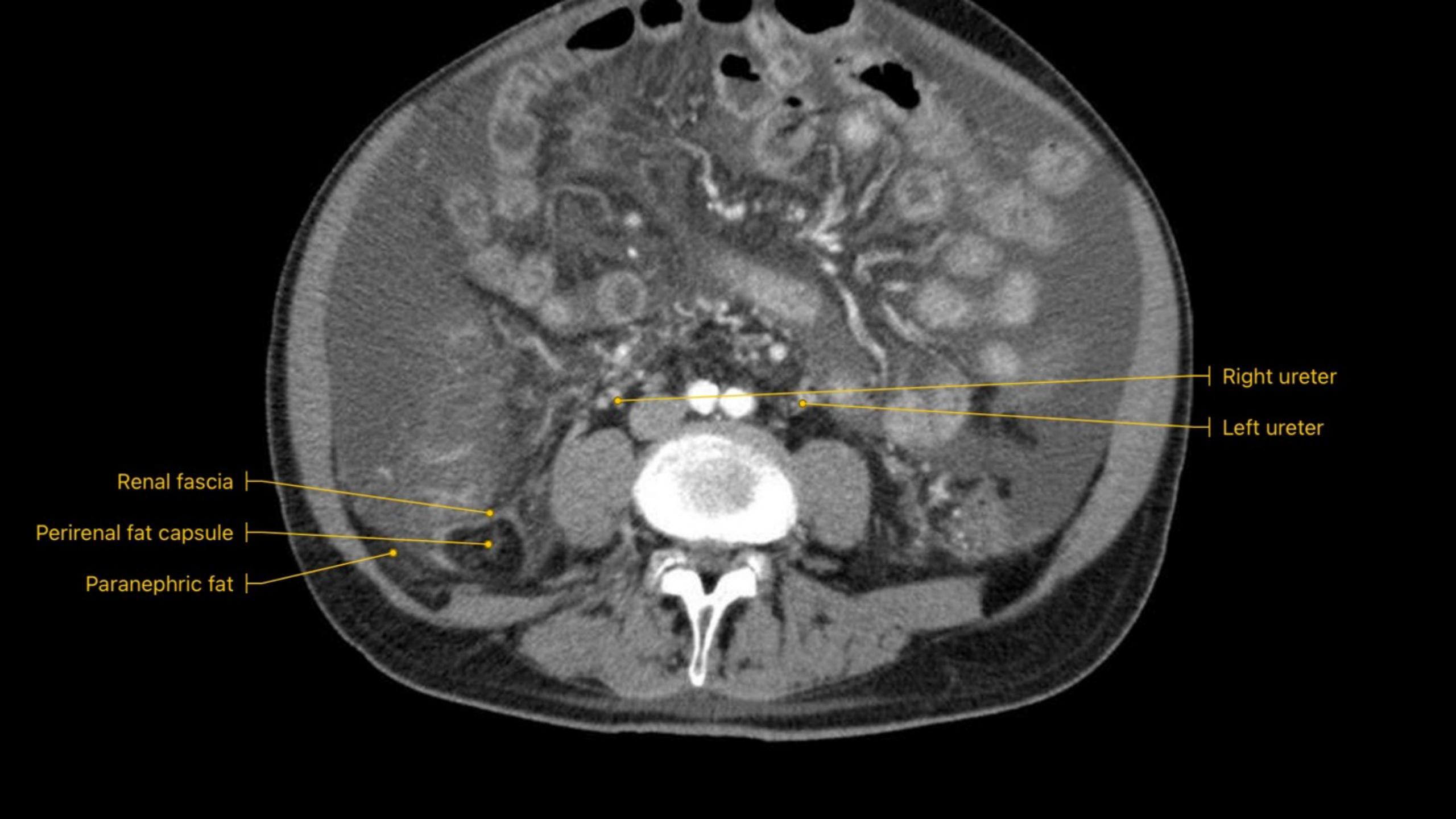
Right ureter
Left ureter
Renal fascia
Perirenal fat capsule
Paranephric fat

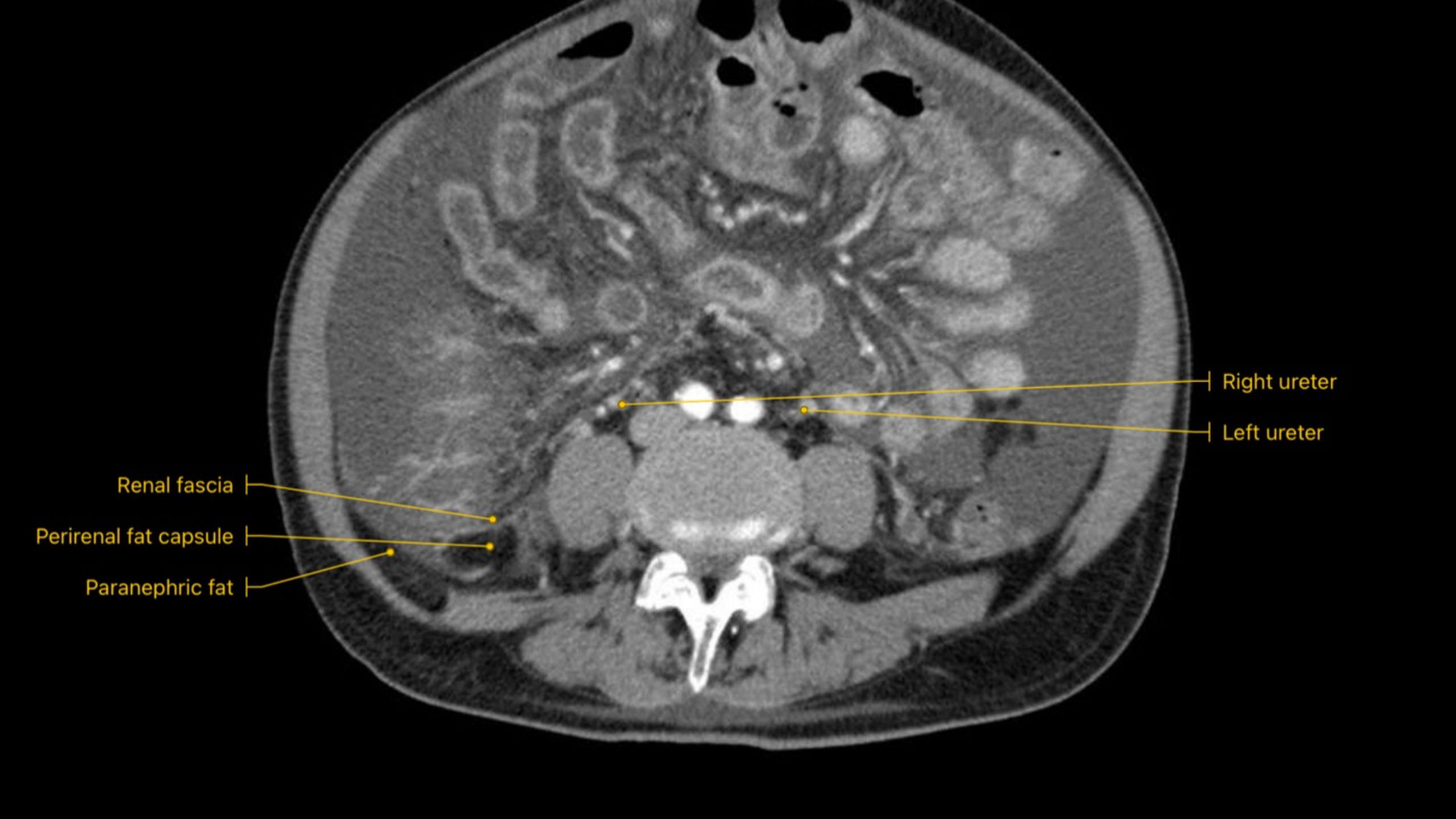
Right ureter
Left ureter
Renal fascia
Perirenal fat capsule
Paranephric fat

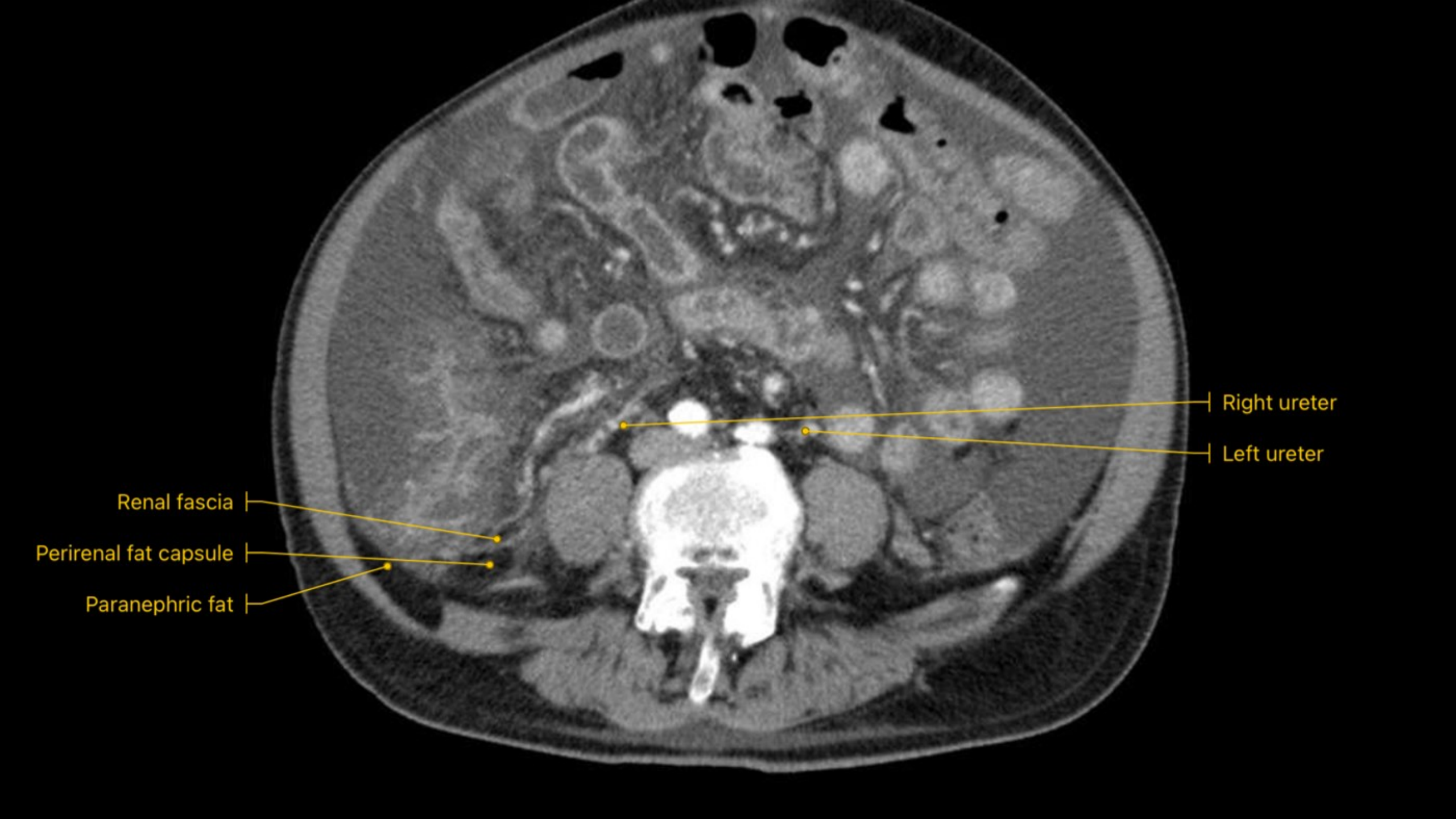
Right ureter
Left ureter
Renal fascia
Perirenal fat capsule
Paranephric fat

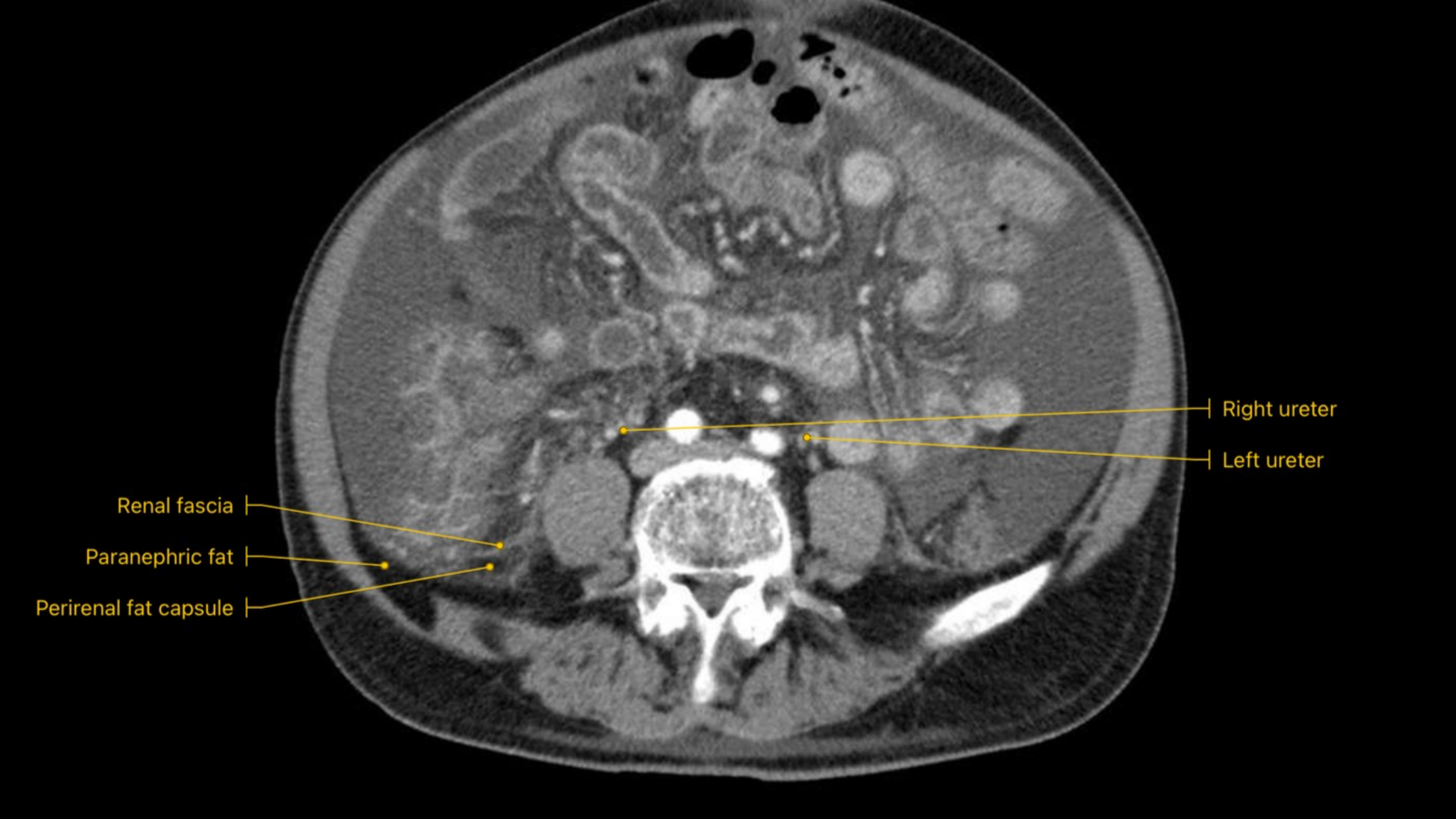
Right ureter
Left ureter
Renal fascia
Paranephric fat
Perirenal fat capsule

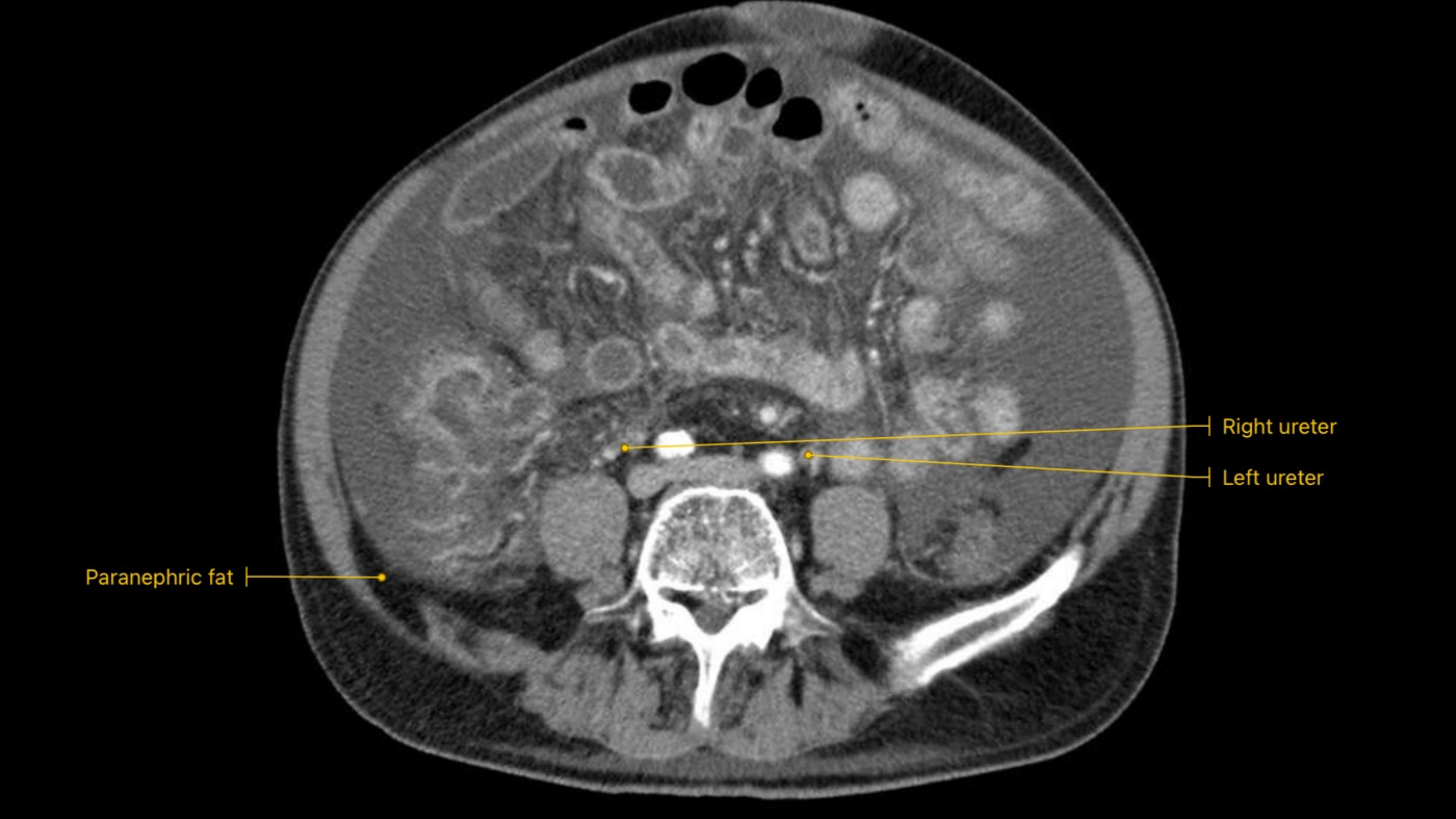
Right ureter
Left ureter
Paranephric fat

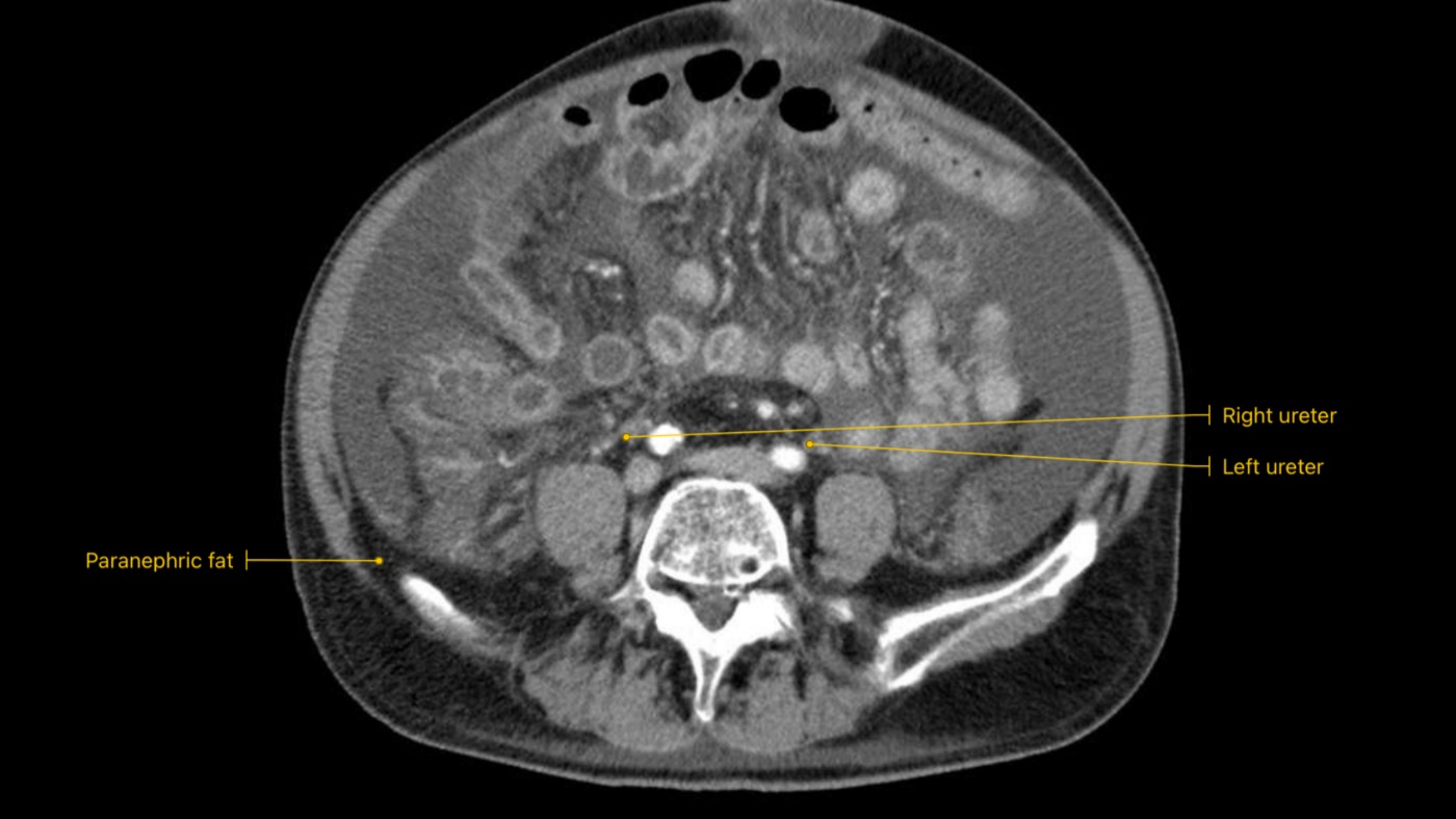
Right ureter
Left ureter
Paranephric fat

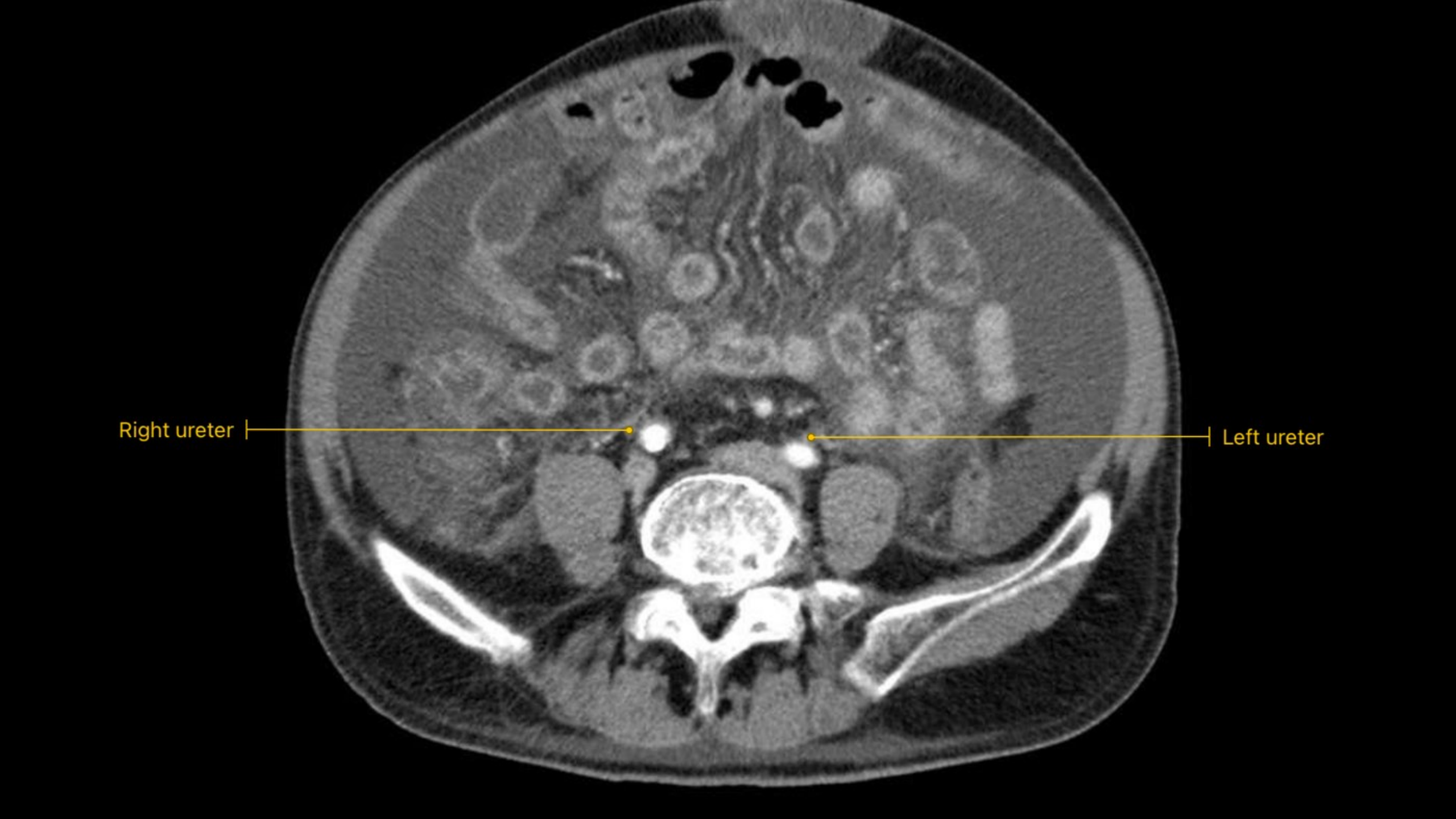
Right ureter
Left ureter

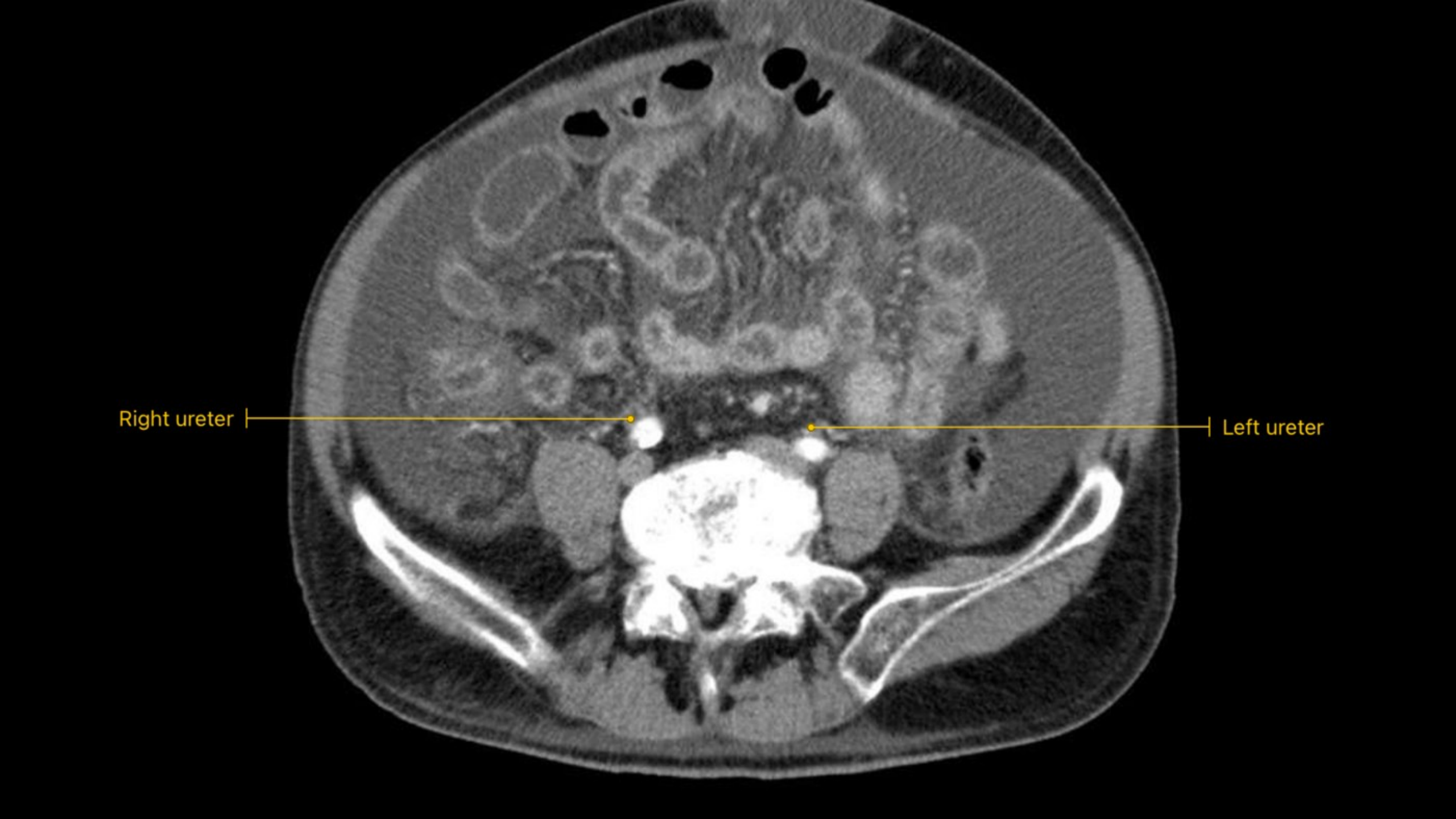
Right ureter
Left ureter

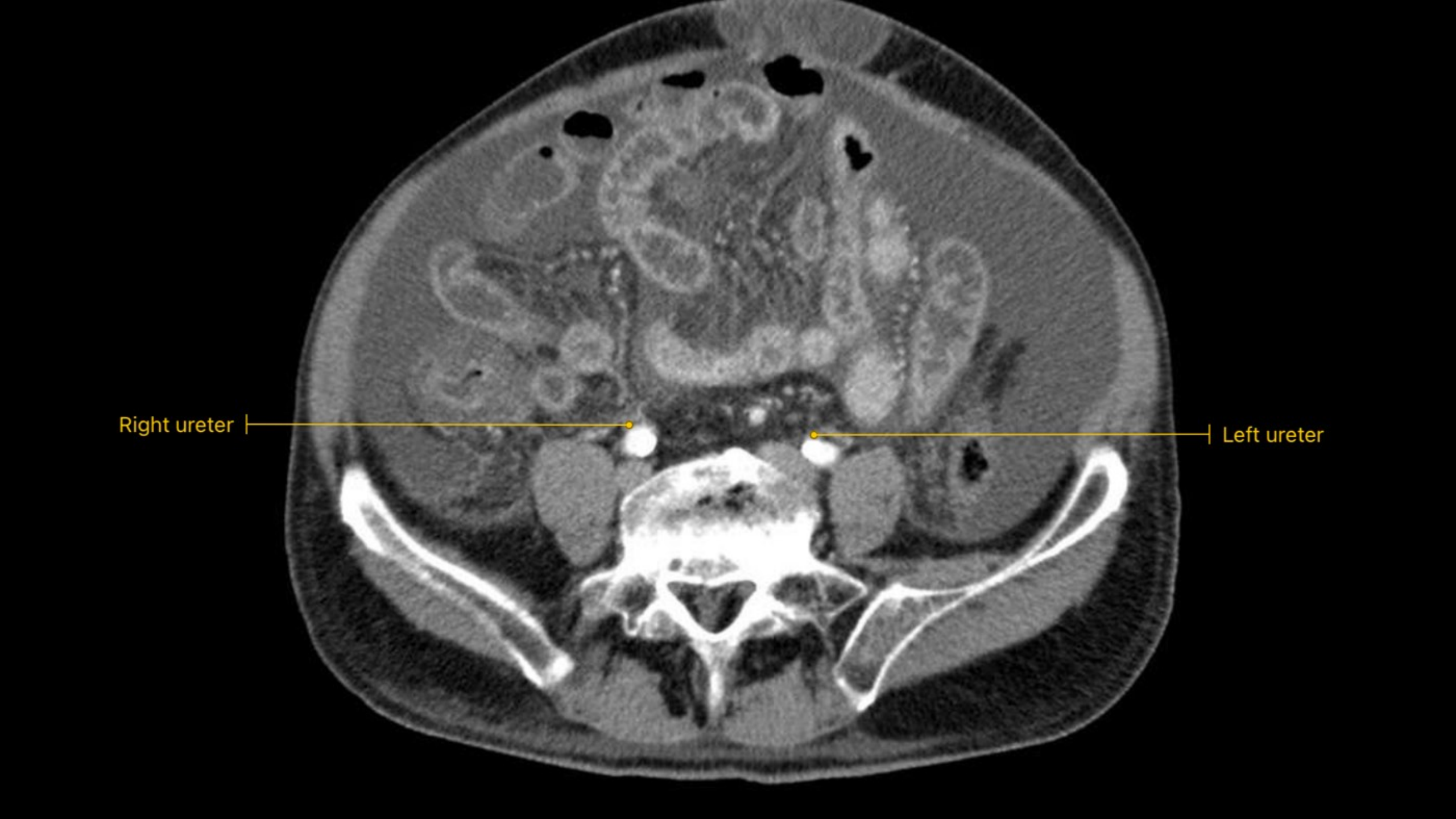
Right ureter
Left ureter

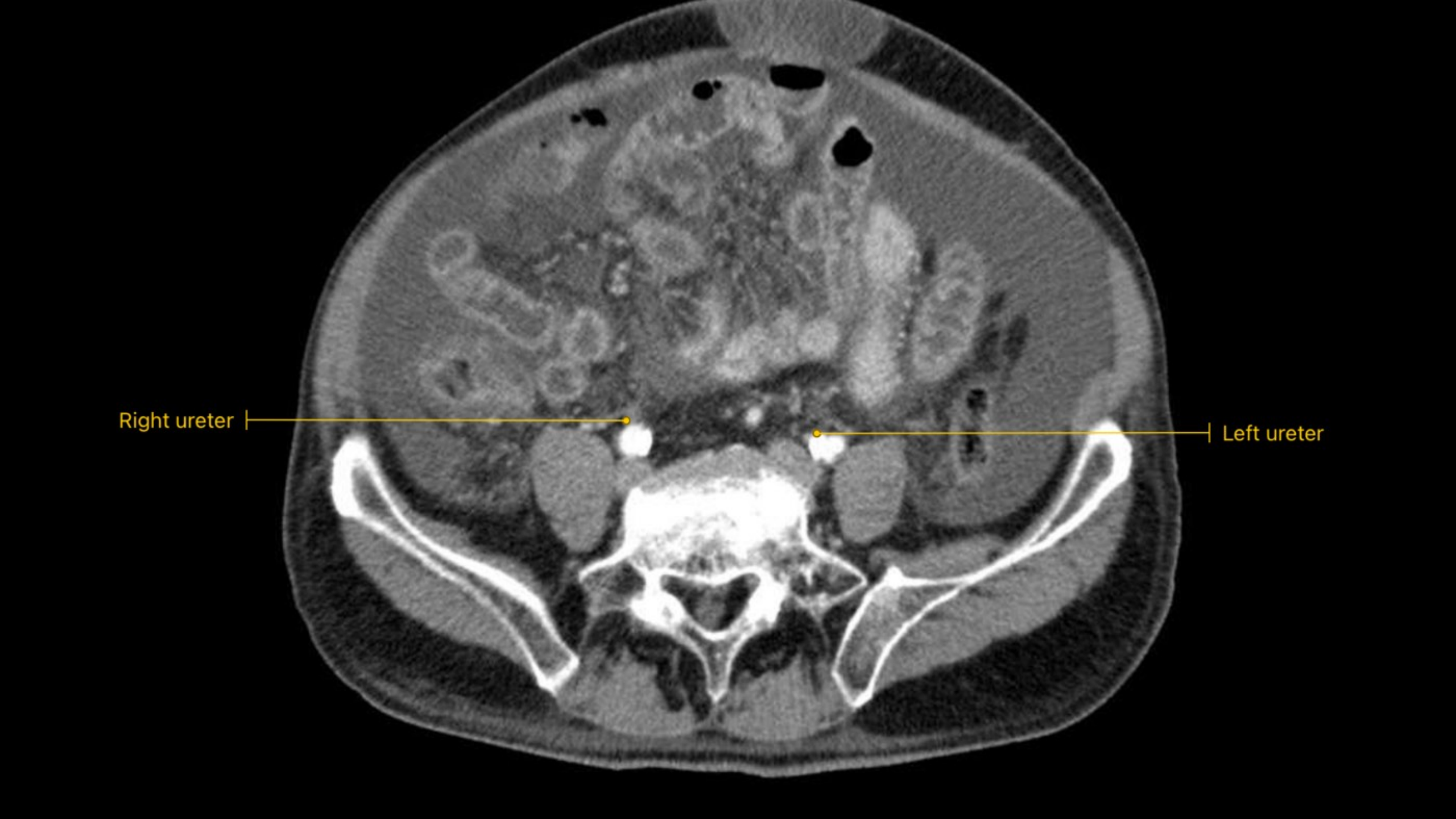
Right ureter
Left ureter

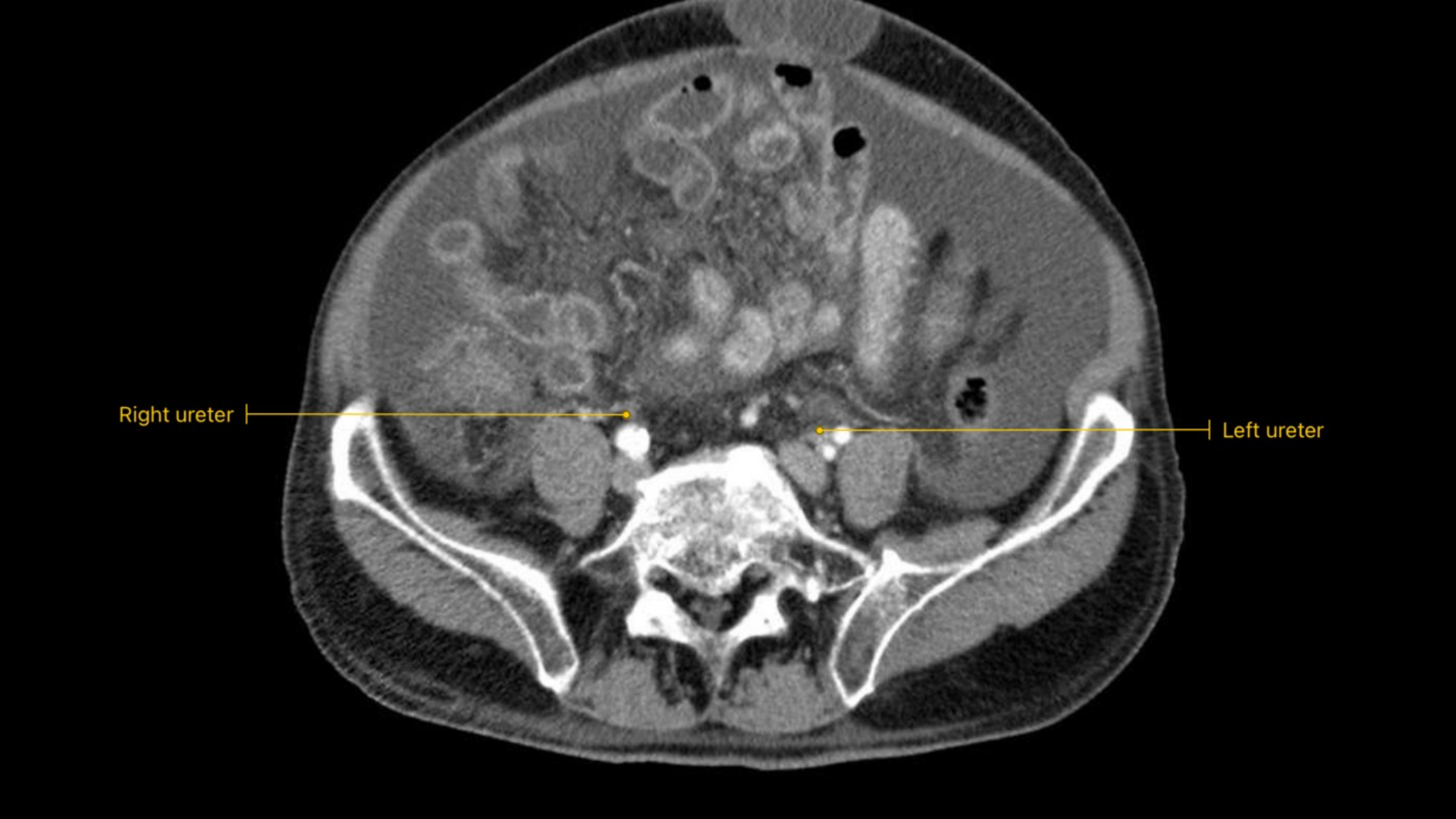
Right ureter
Left ureter

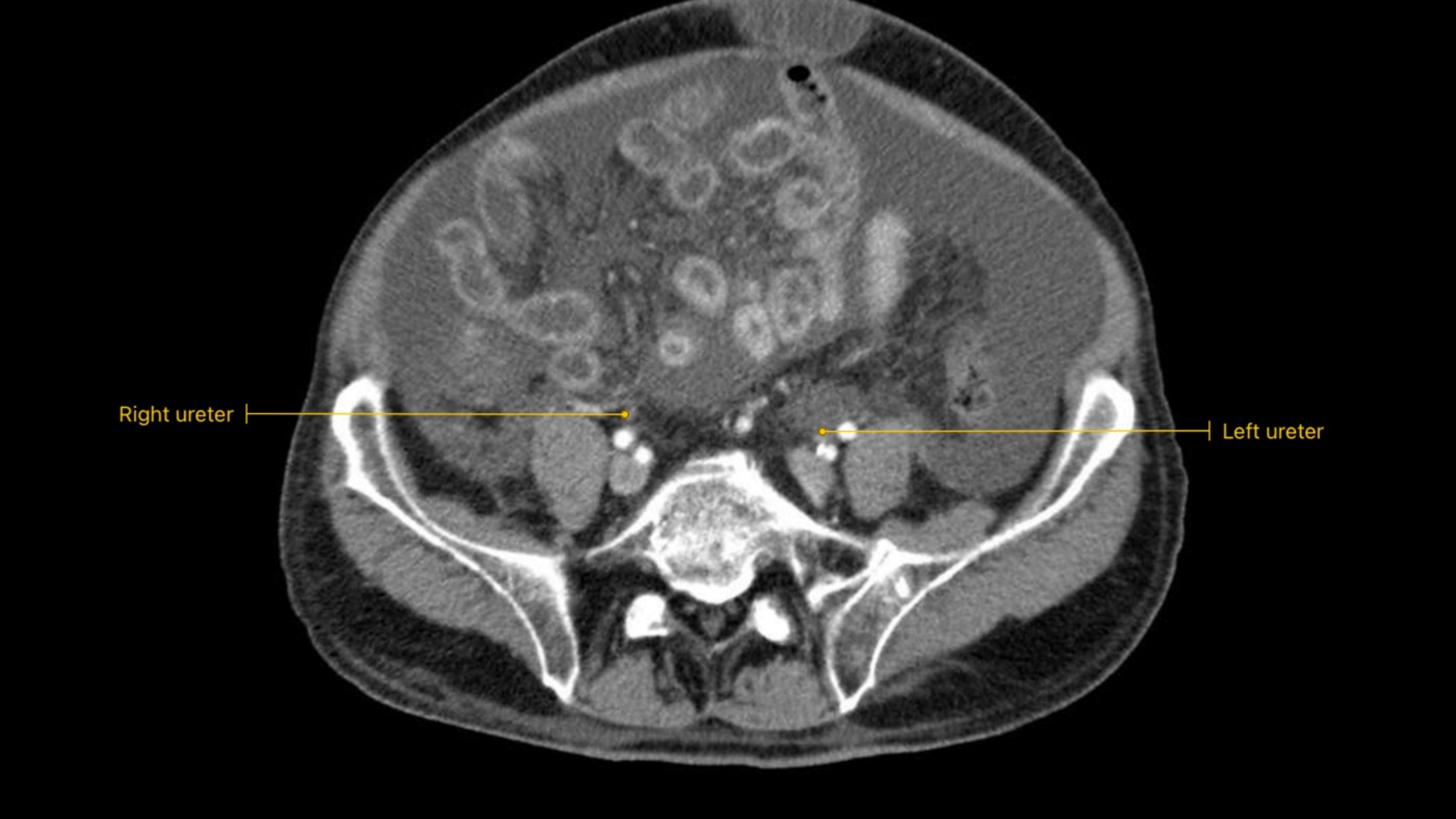
Right ureter
Left ureter

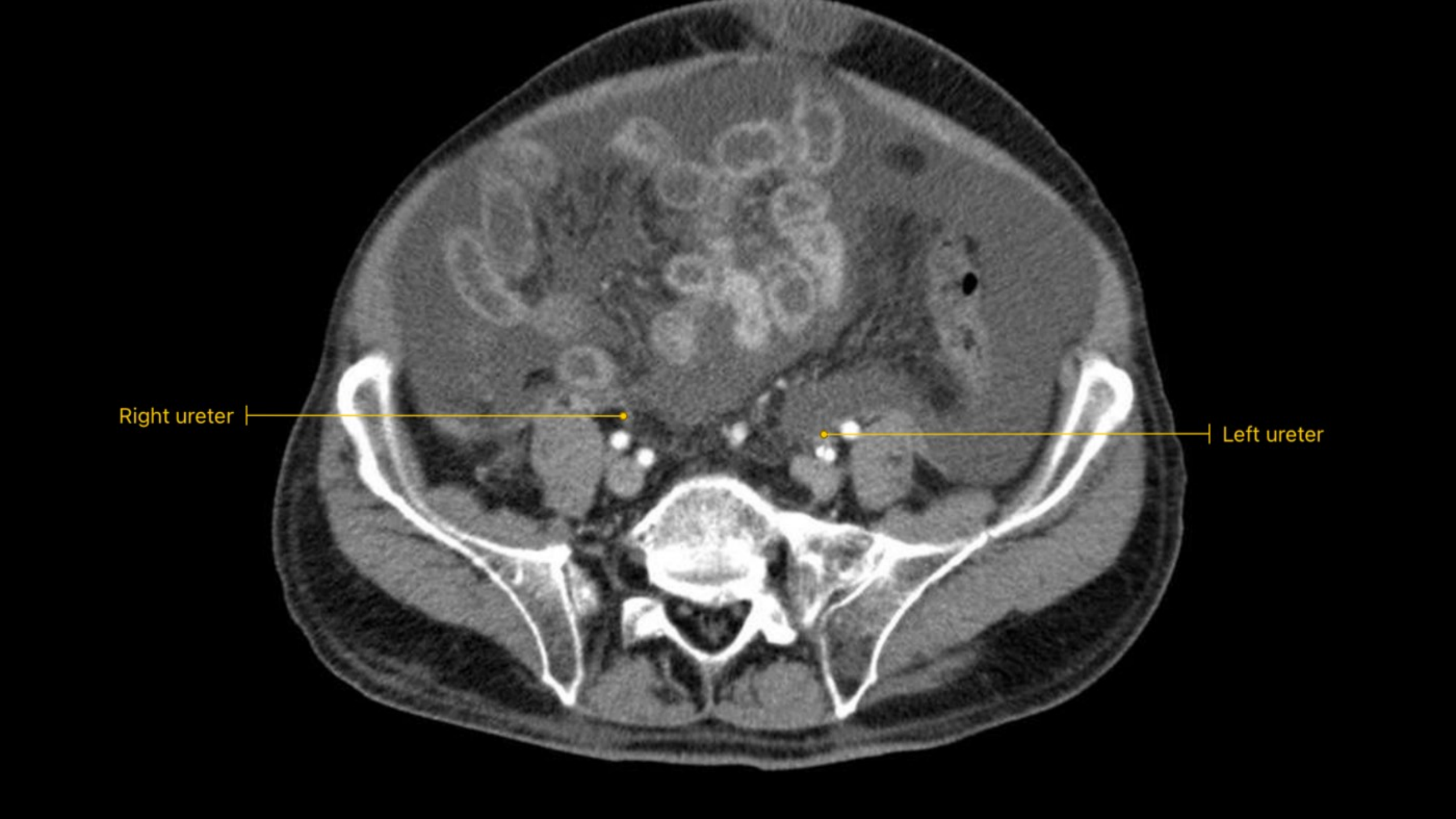
Right ureter
Left ureter

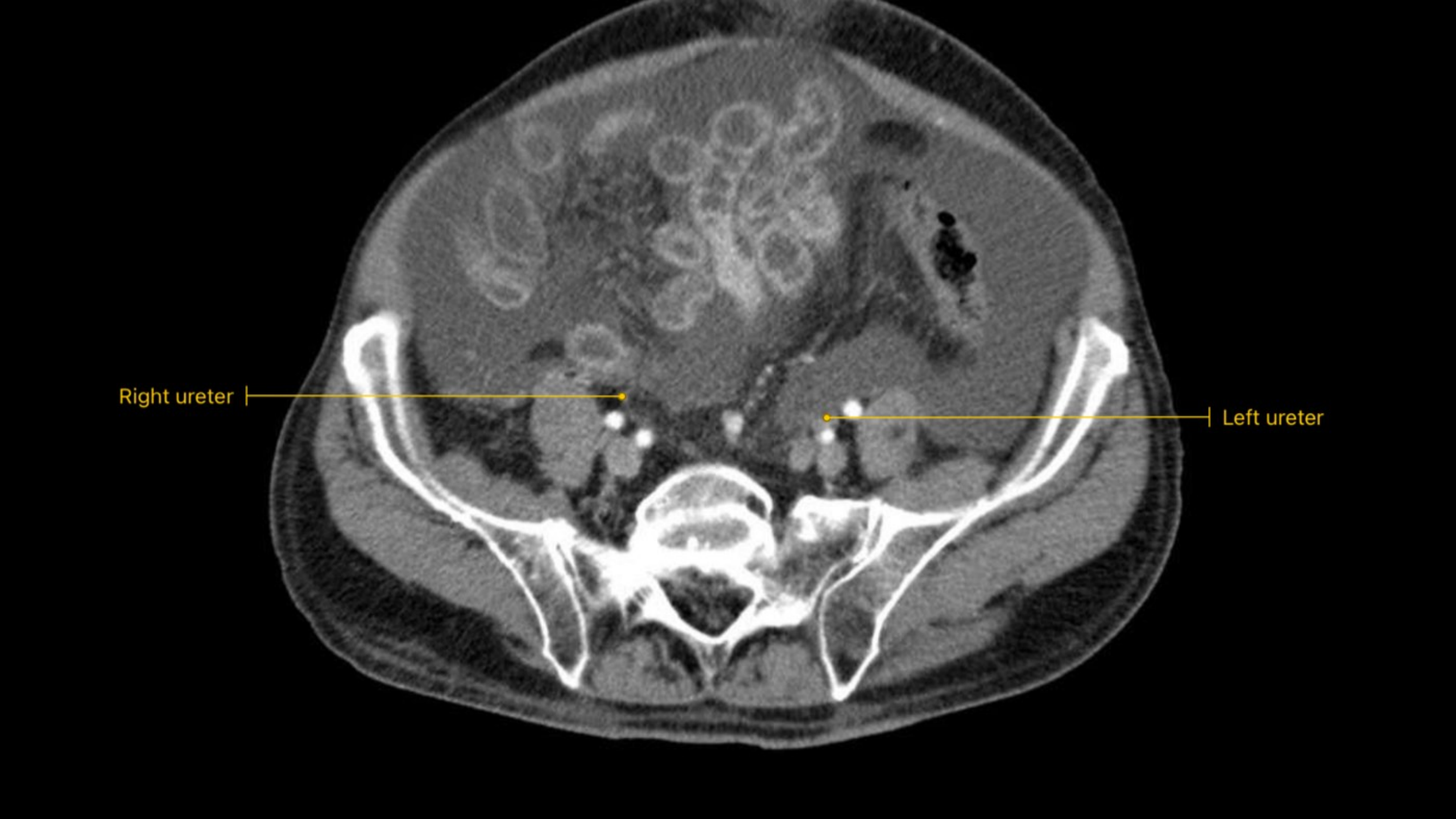
Right ureter
Left ureter

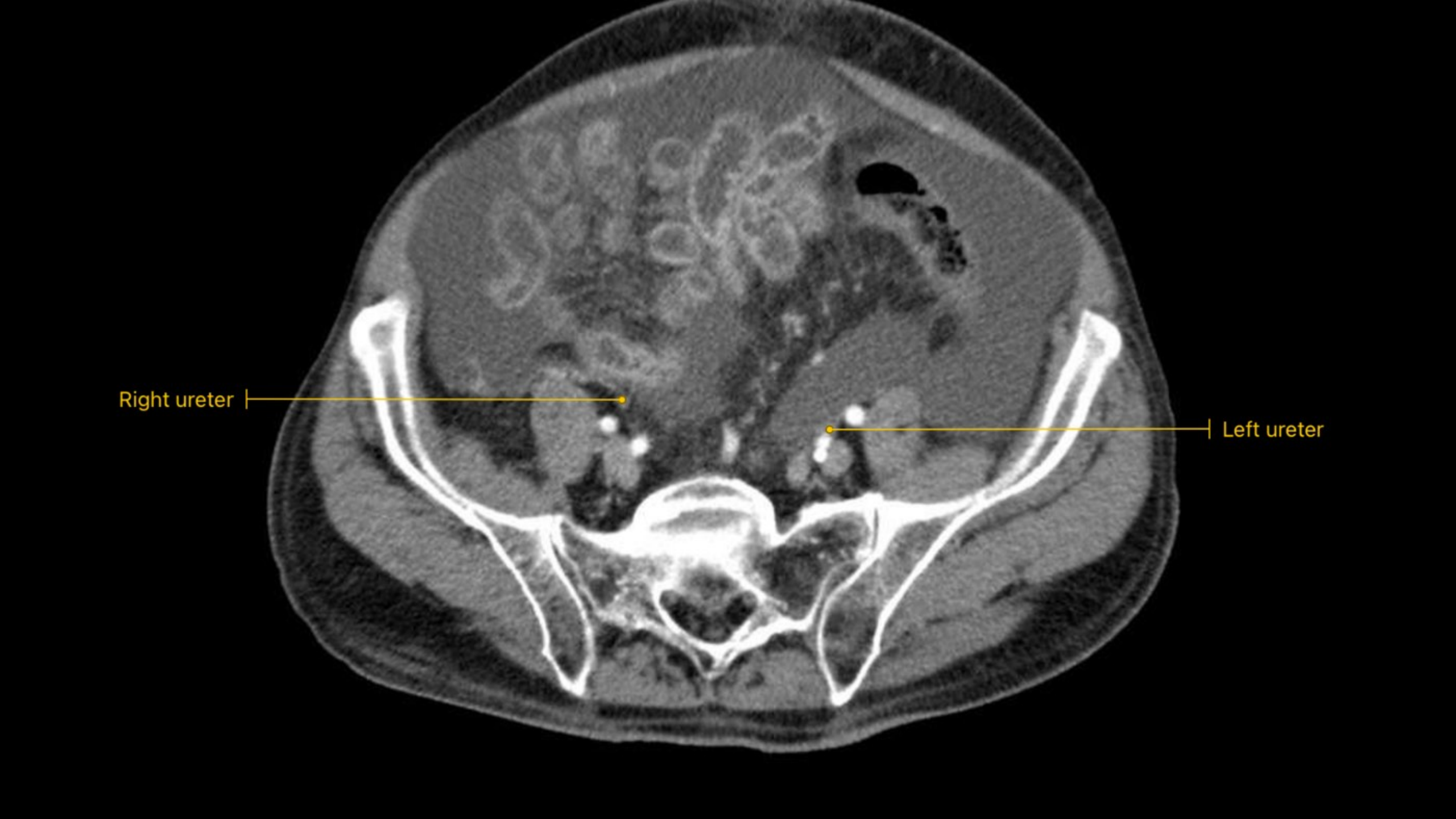
Right ureter
Left ureter

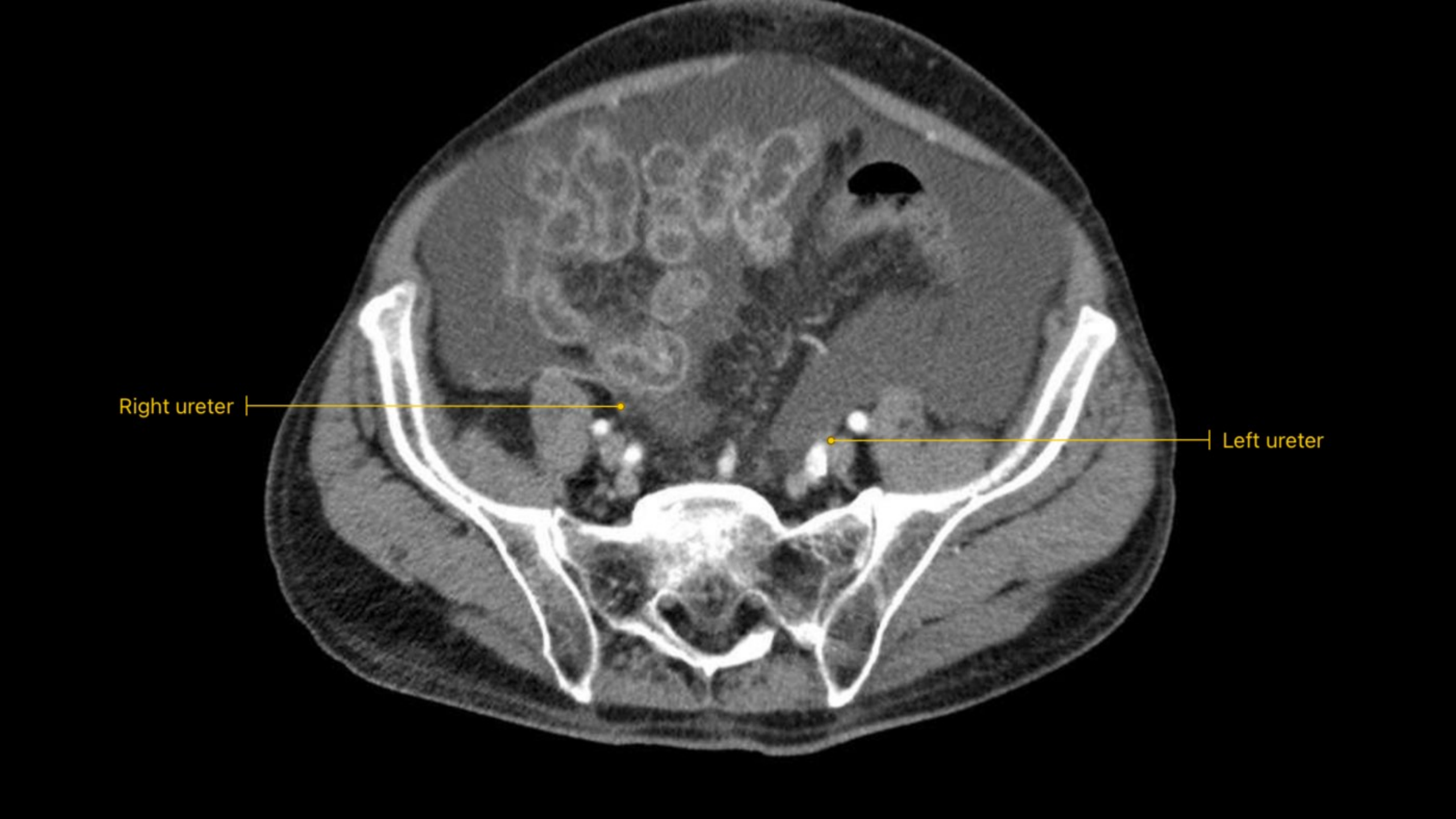
Right ureter
Left ureter

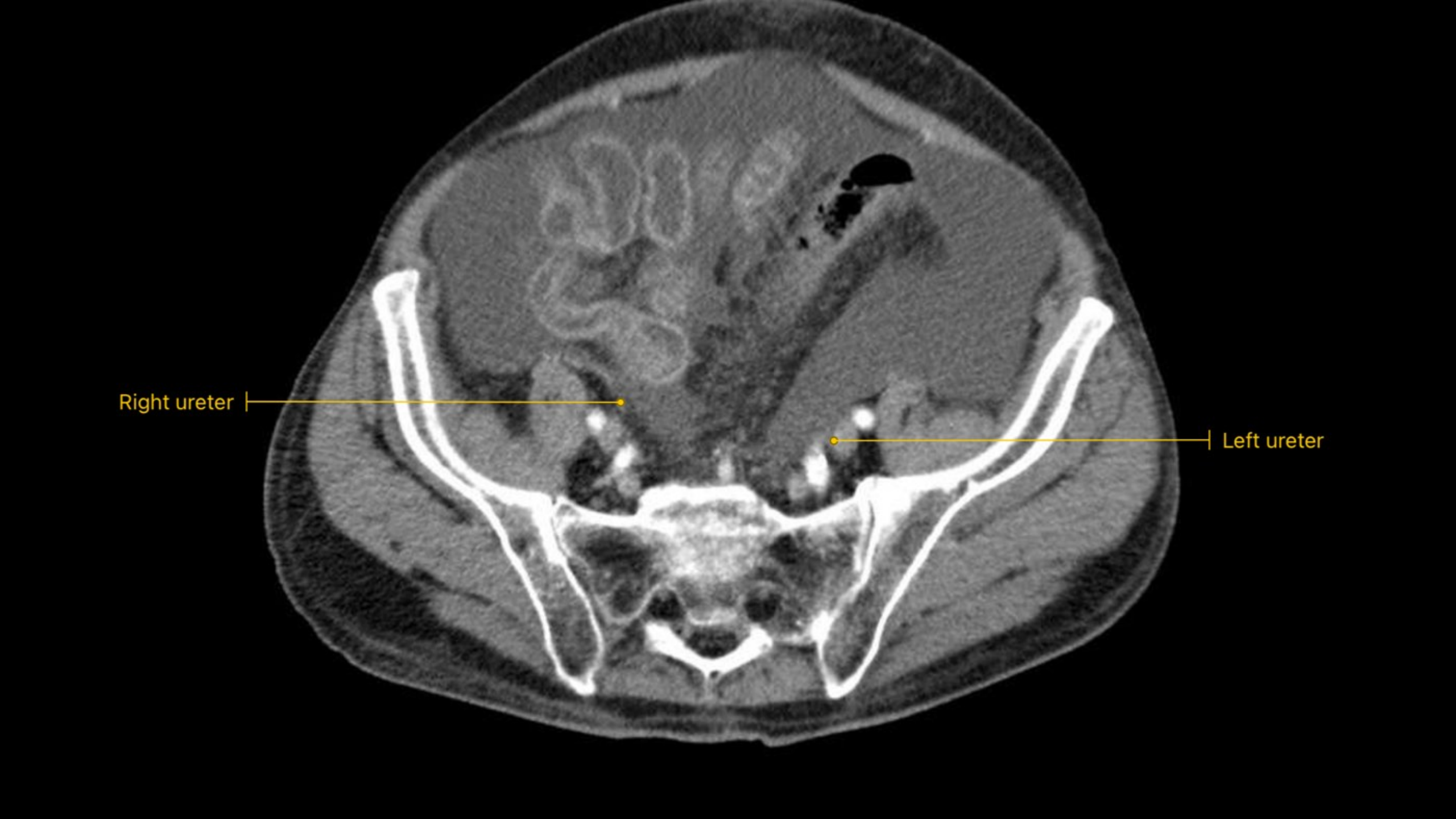
Right ureter
Left ureter

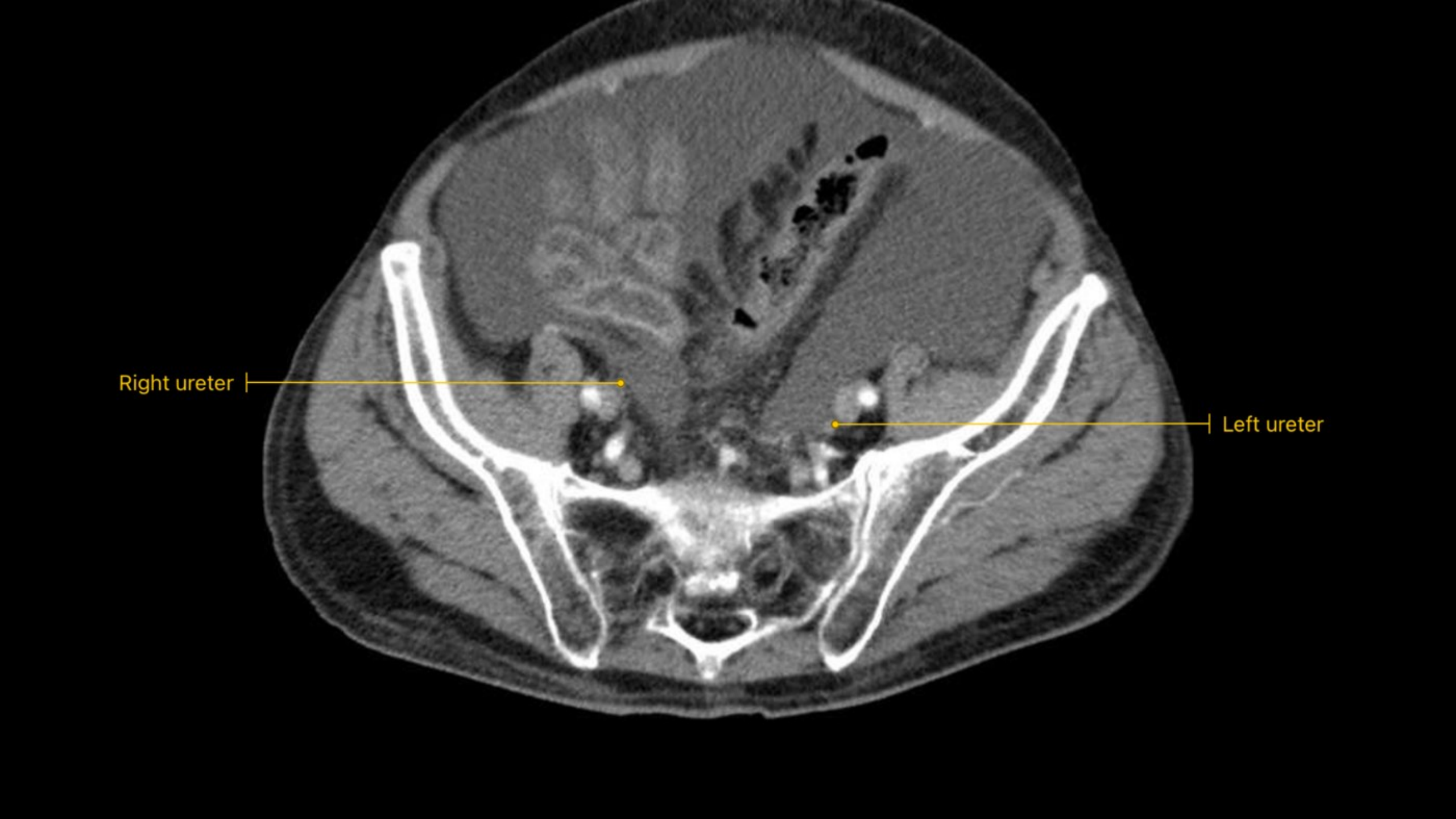
Right ureter
Left ureter

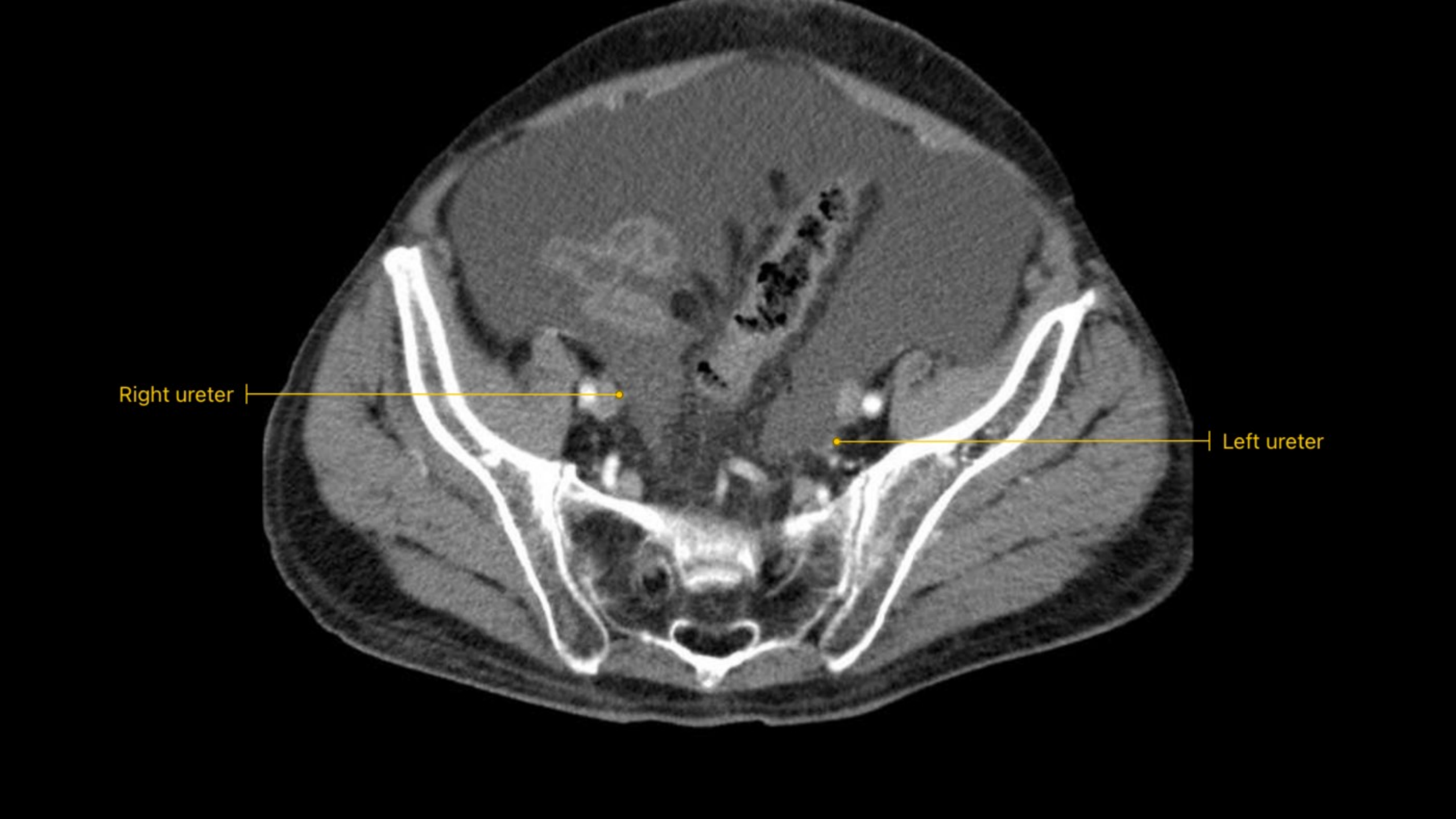
Right ureter
Left ureter

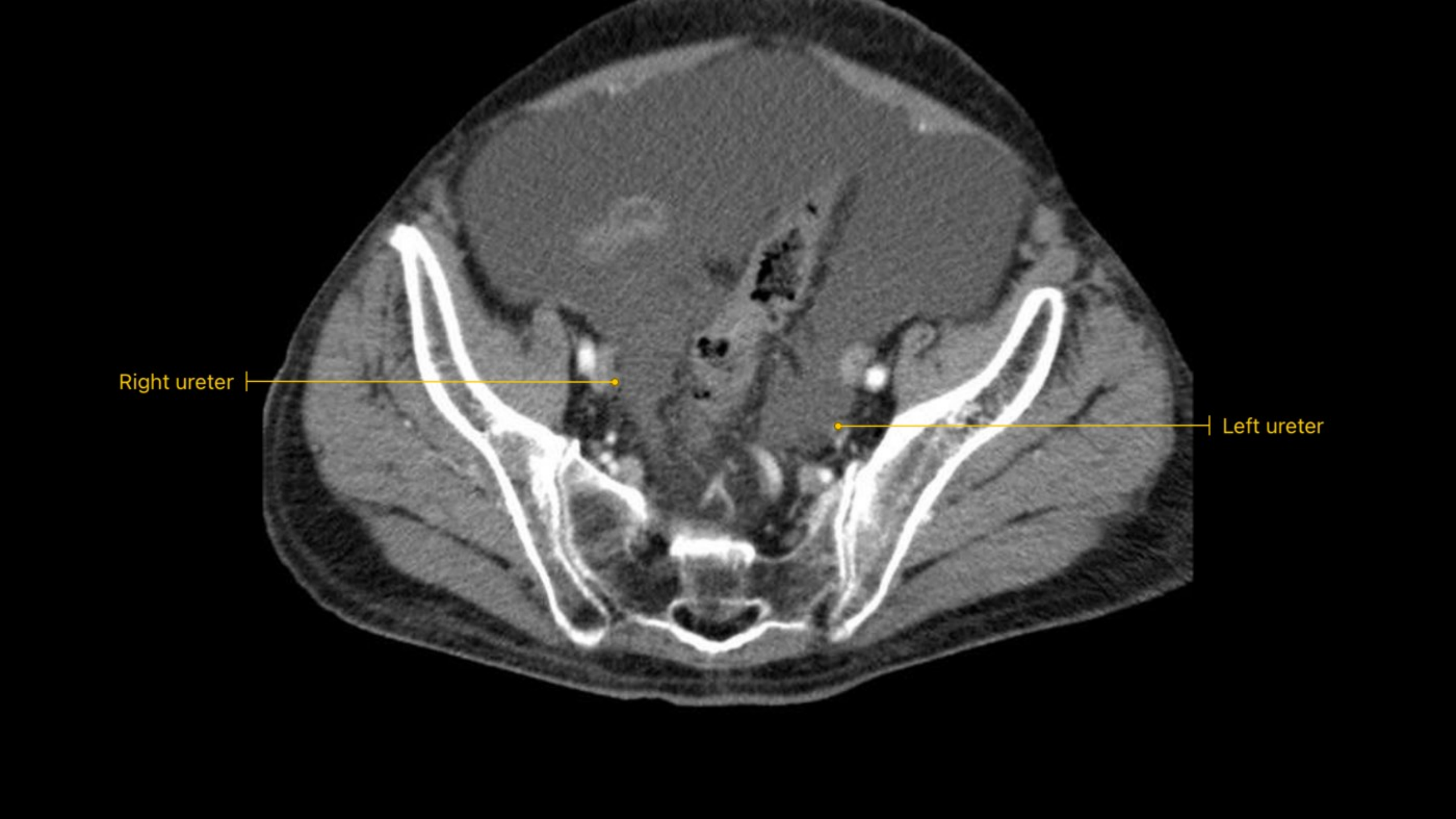
Right ureter
Left ureter

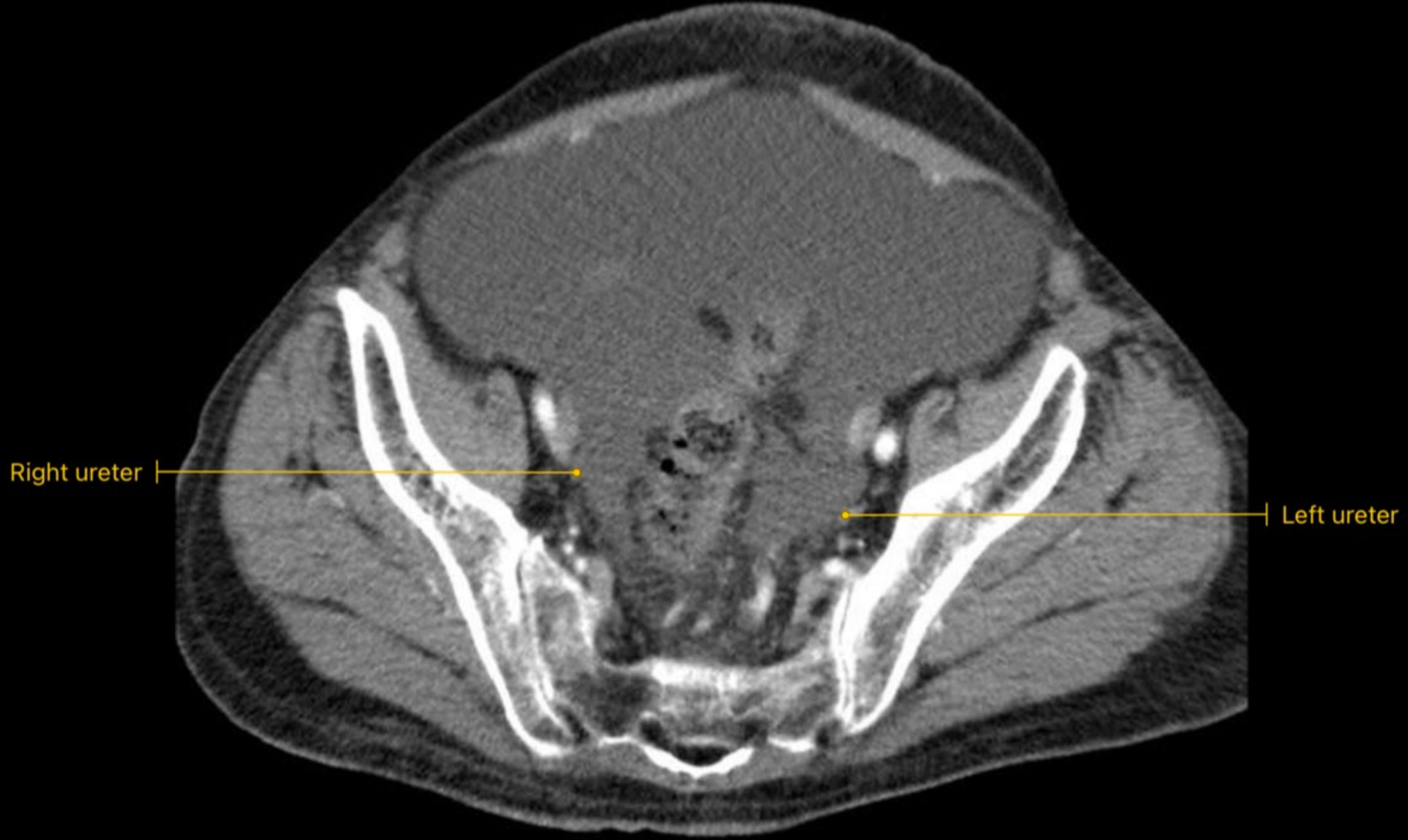
Right ureter
Left ureter

Right ureter
Left ureter

Right ureter
Left ureter

Right ureter
Left ureter

Right ureter
Left ureter

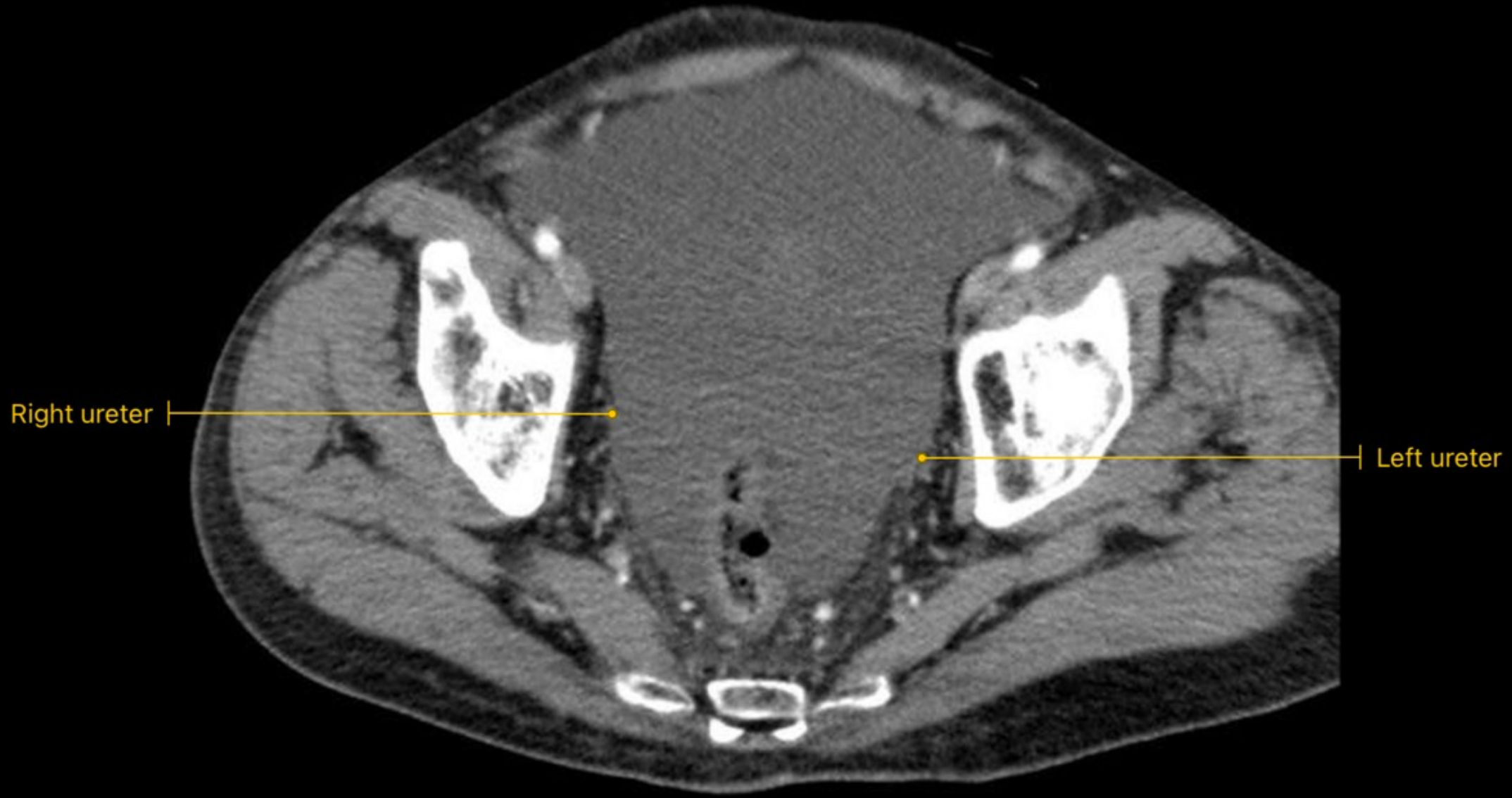
Right ureter
Left ureter

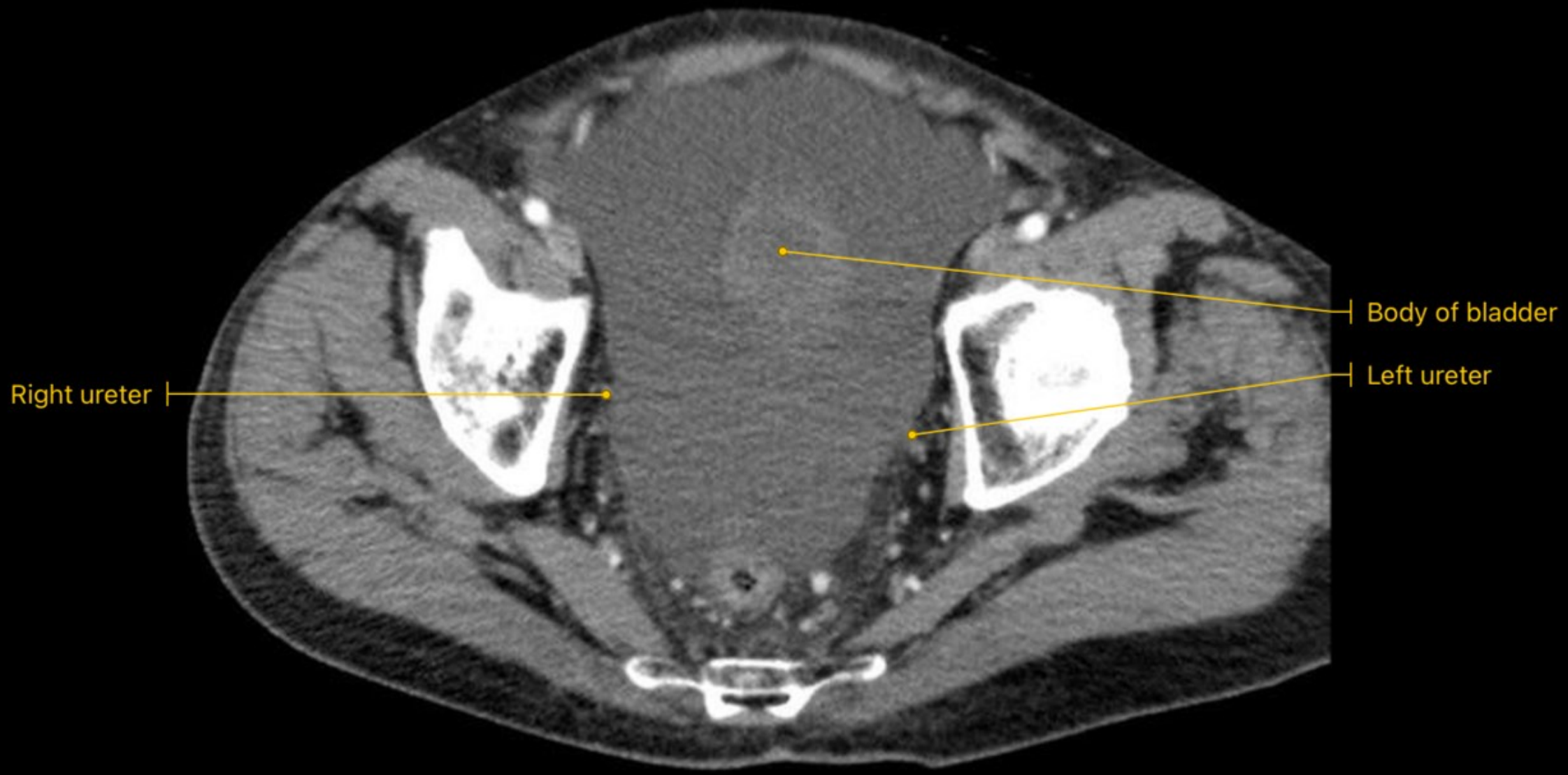
Body of bladder
Left ureter
Right ureter

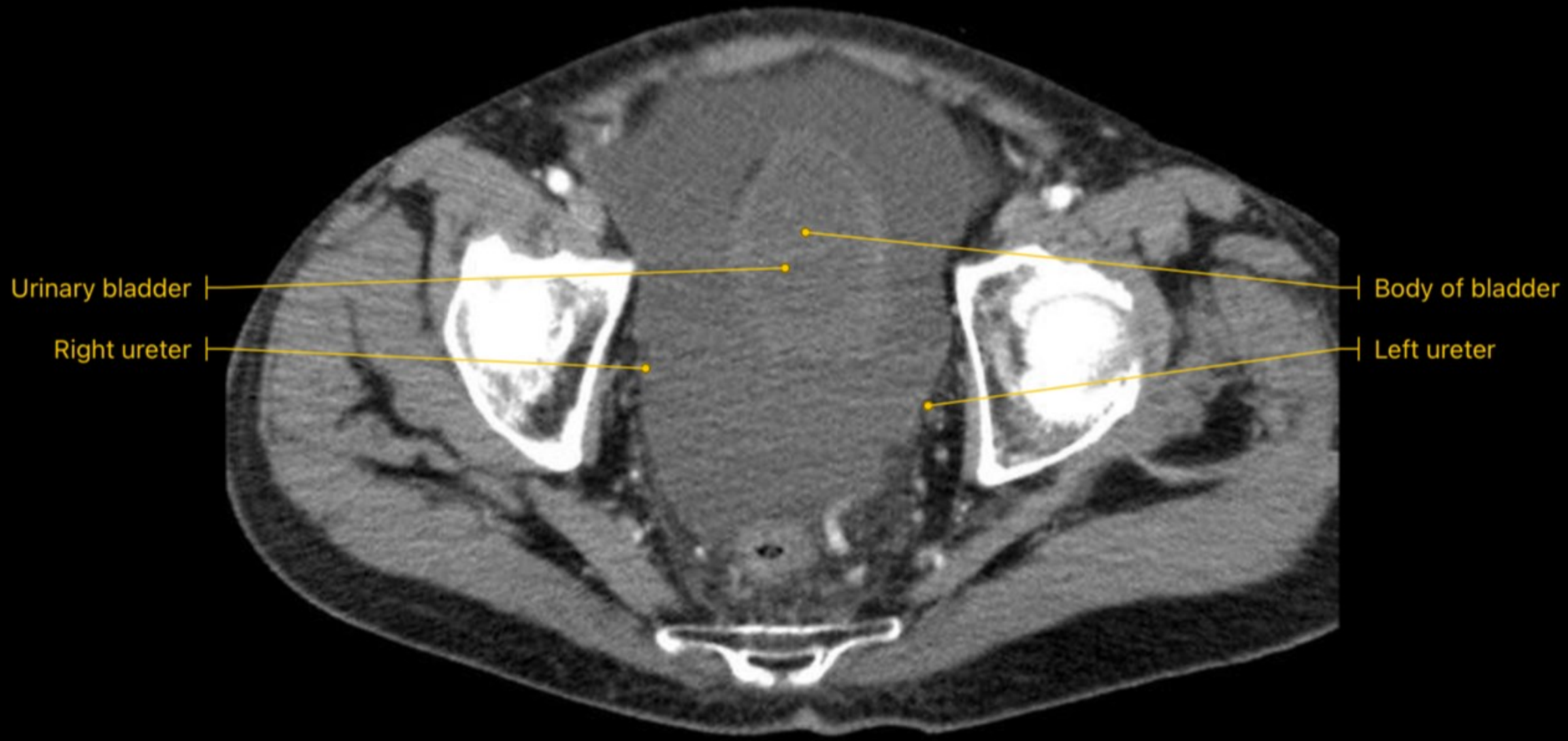
Urinary bladder
Right ureter
Body of bladder
Left ureter

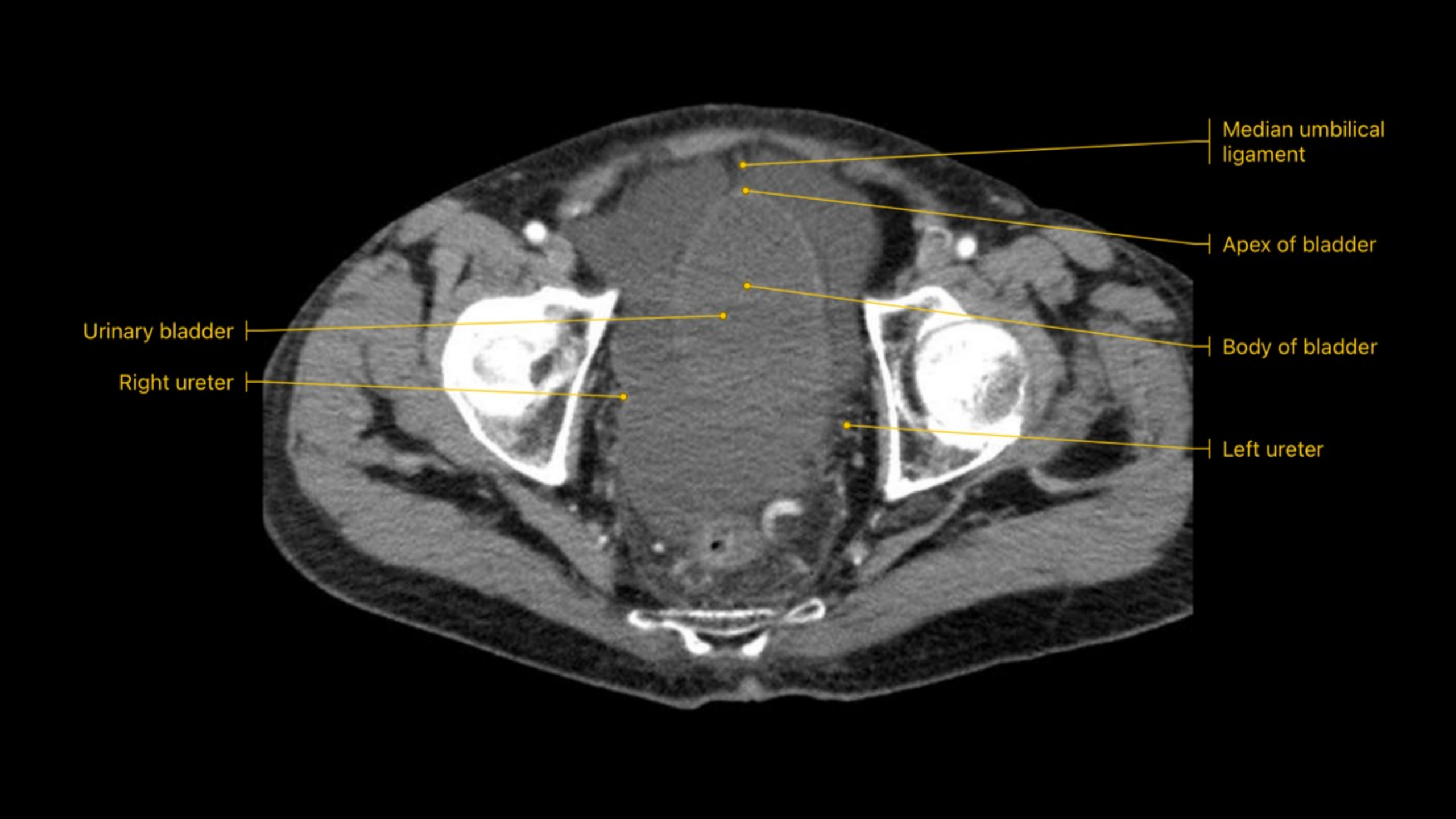
Median umbilical ligament
Apex of bladder
Urinary bladder
Body of bladder
Right ureter
Left ureter

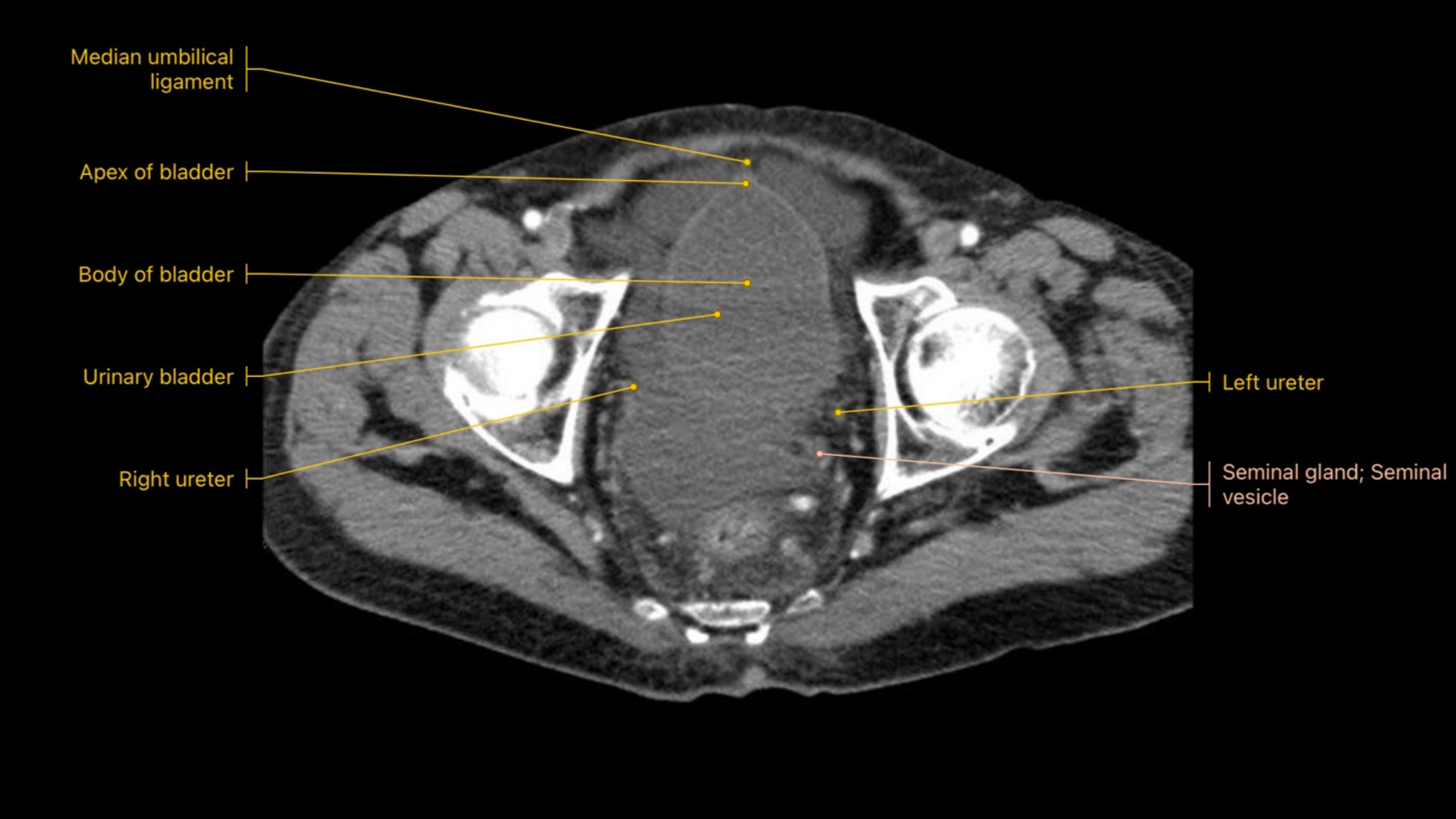
Median umbilical ligament
Apex of bladder
Body of bladder
Urinary bladder
Right ureter
Left ureter
Seminal gland; Seminal vesicle

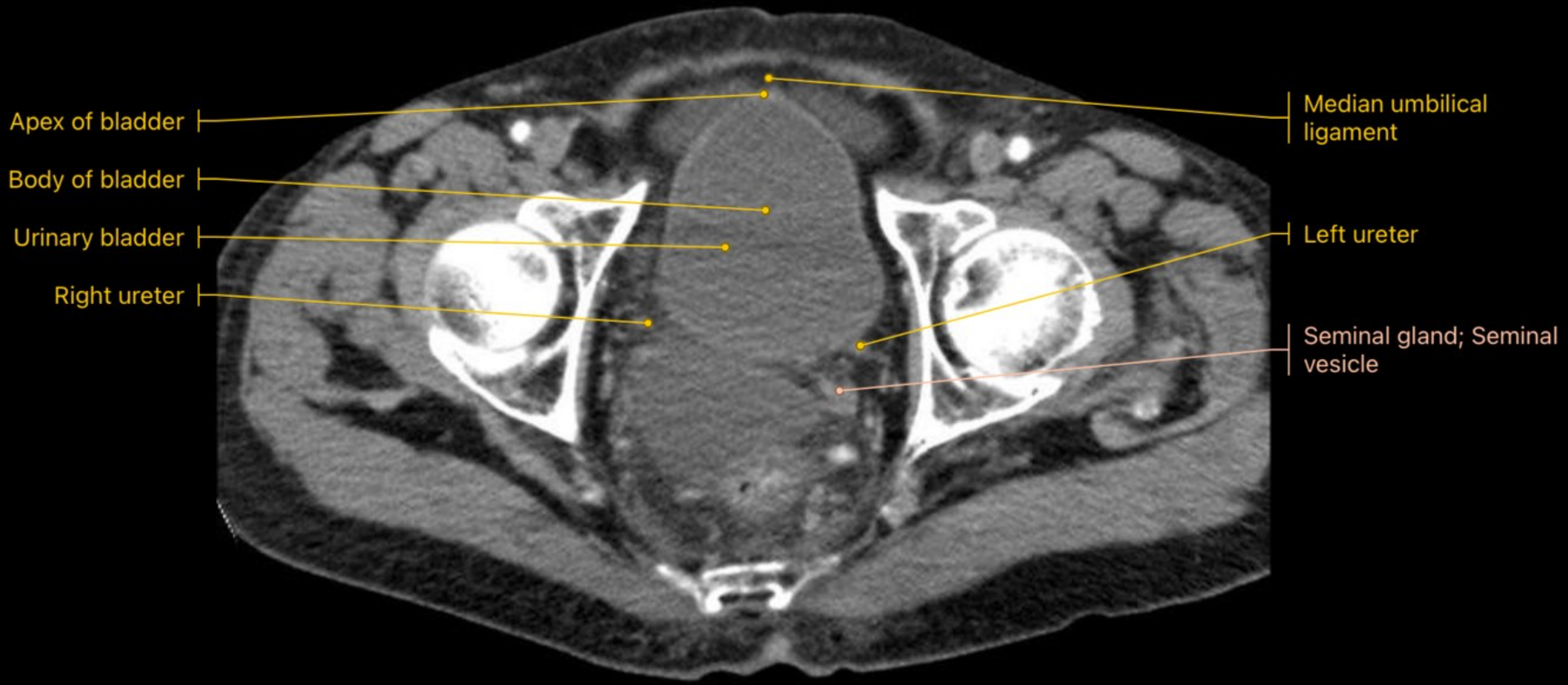
Apex of bladder
Body of bladder
Urinary bladder
Right ureter
Median umbilical ligament
Left ureter
Seminal gland; Seminal vesicle

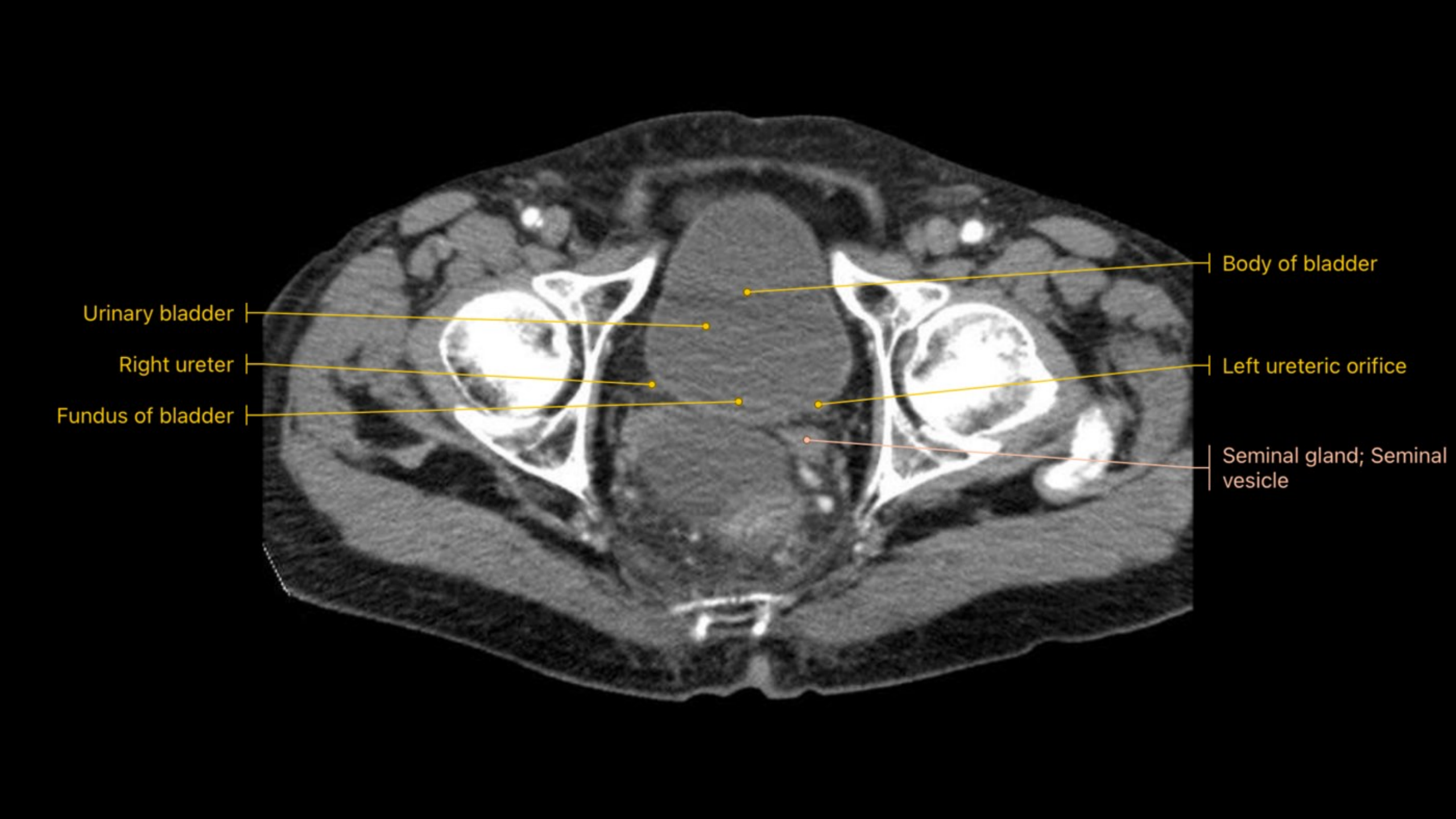
Urinary bladder
Right ureter
Fundus of bladder
Body of bladder
Left ureteric orifice
Seminal gland; Seminal vesicle

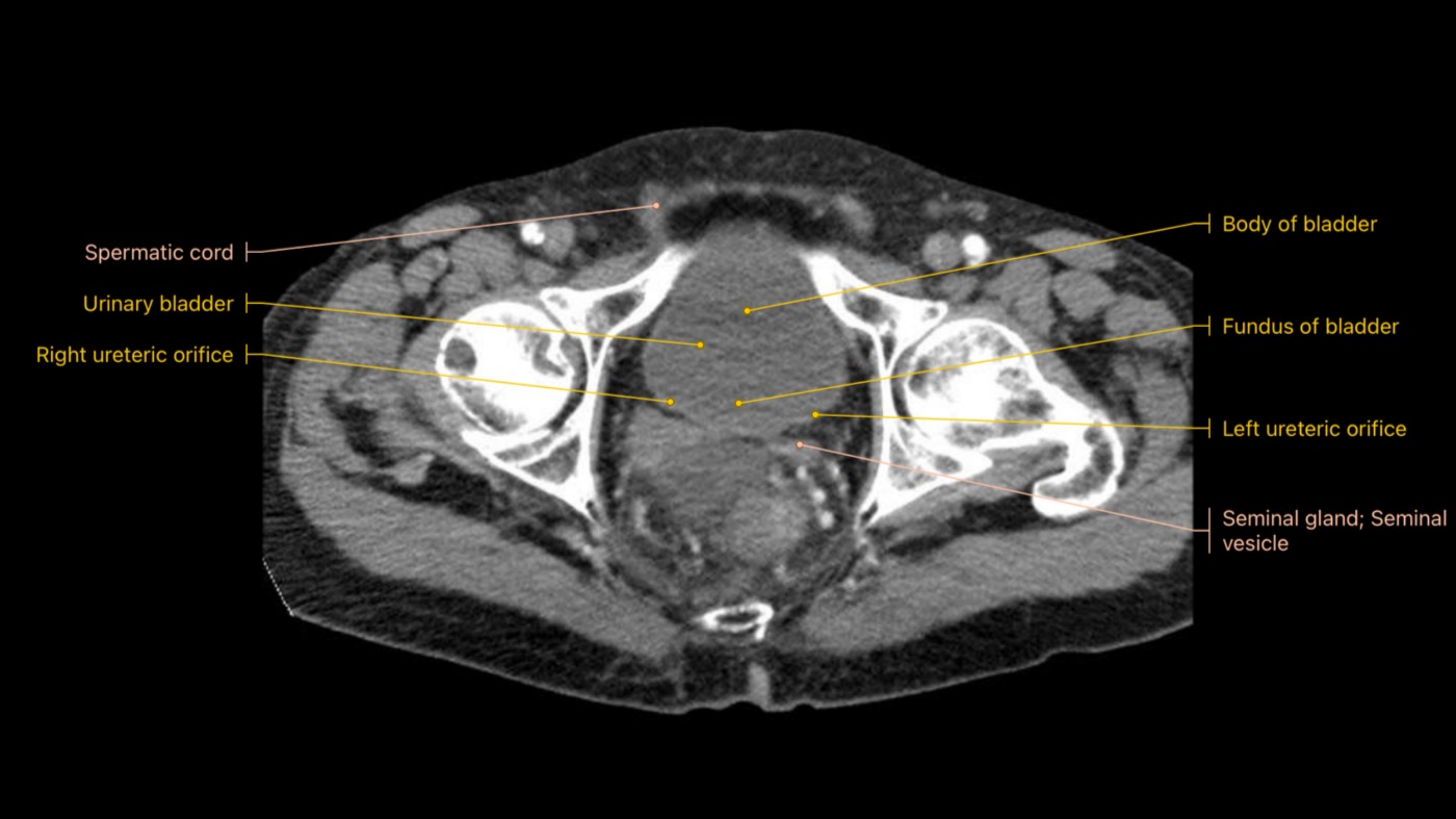
Spermatic cord
Urinary bladder
Right ureteric orifice
Body of bladder
Fundus of bladder
Left ureteric orifice
Seminal gland; Seminal vesicle