

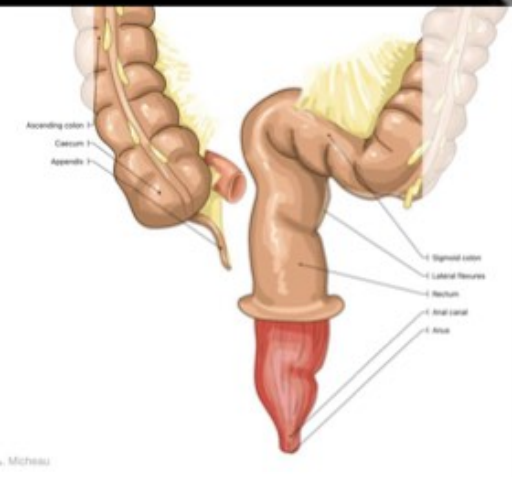
Appendix

Caecum

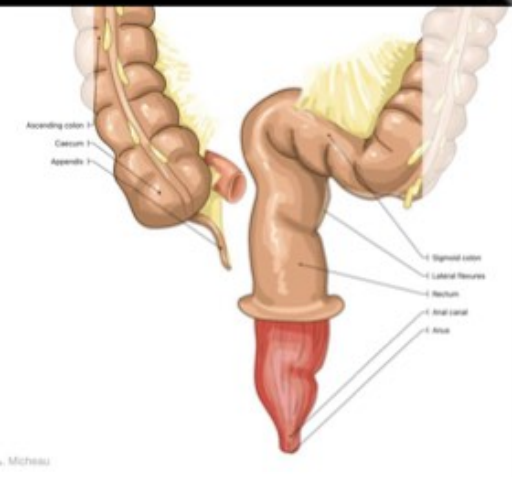
6cm long

Ileum

Descending colon



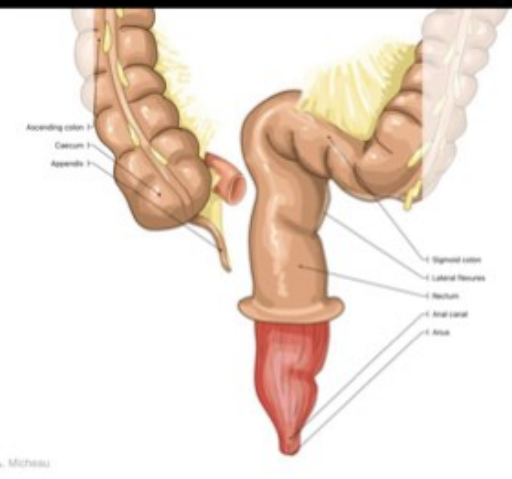
Appendix | Ileum
Appendix | Descending colon
Caecum



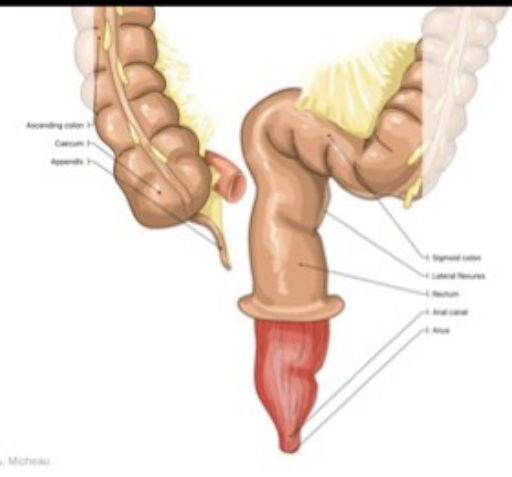
Appendix | Ileum

Appendix | Descending colon

Caecum



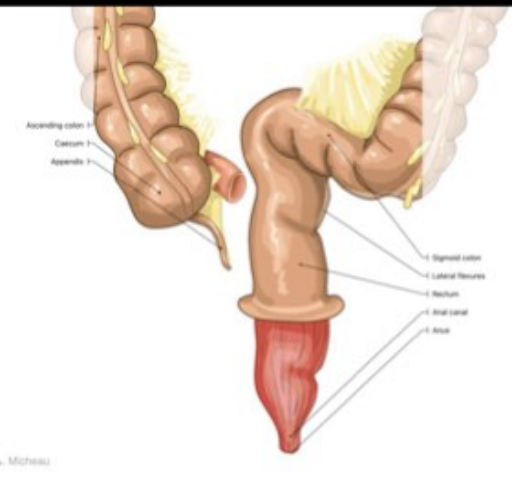
Appendix | Ileum
Appendix | Descending colon
Caecum



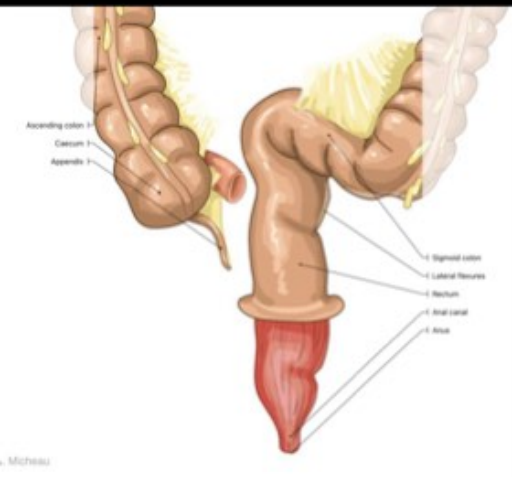
Appendix | Ileum

Appendix | Descending colon

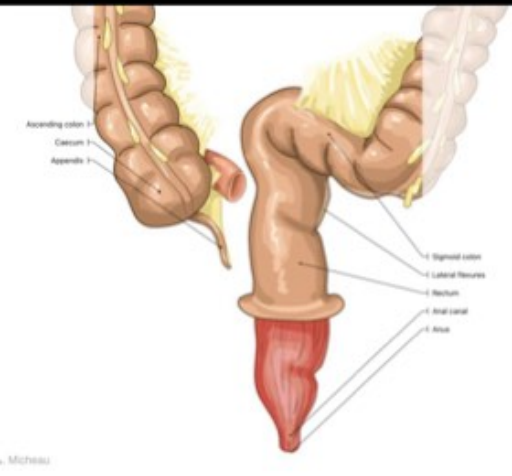
Caecum



Appendix | Ileum
Appendix | Descending colon
Caecum



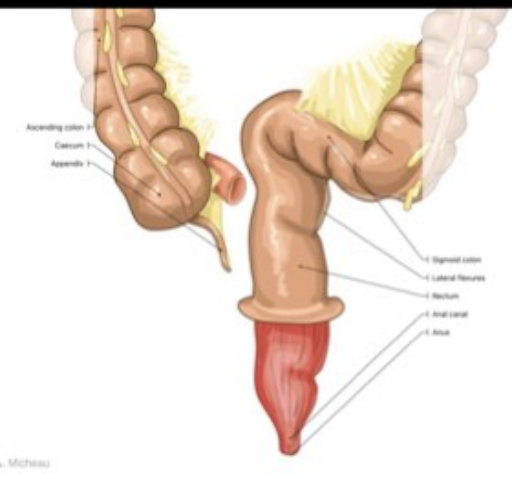
Appendix | Ileum
Appendix | Descending colon
Caecum



Appendix | Ileum

Appendix | Descending colon

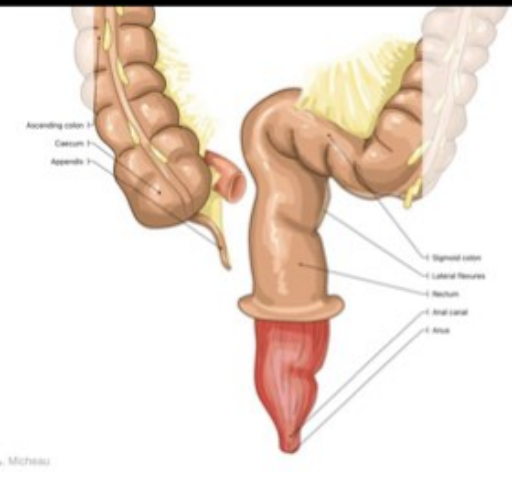
Caecum

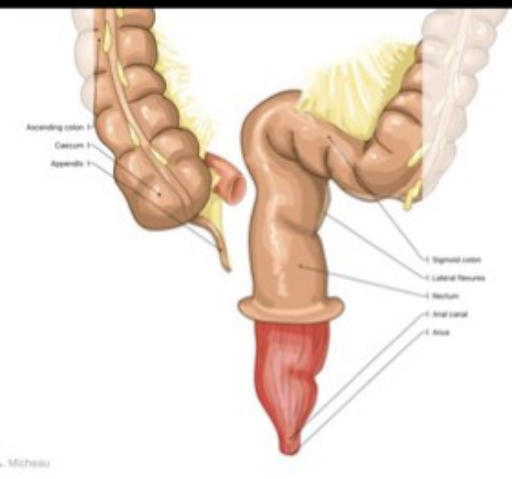


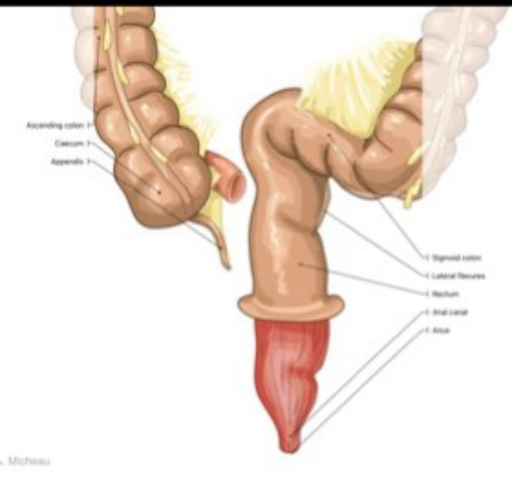
Caecum

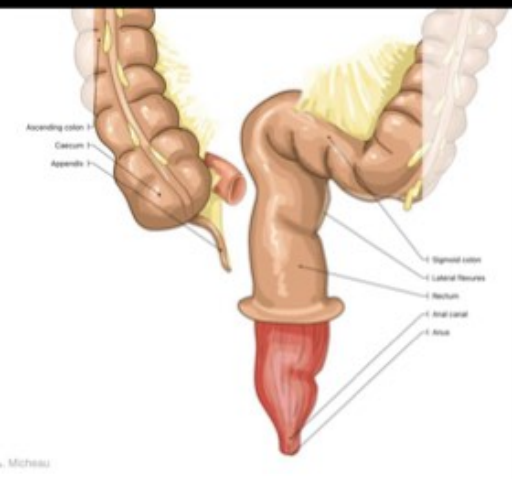
Ileum

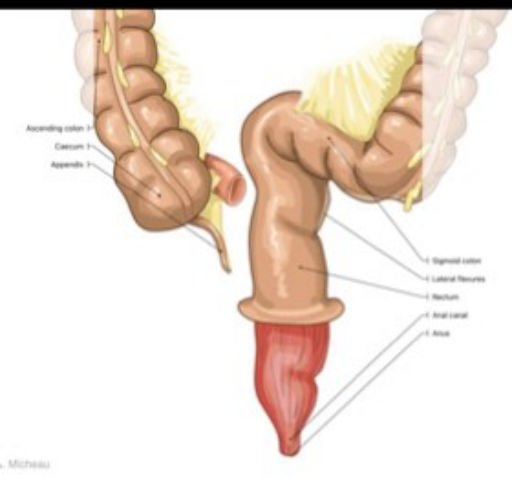
Descending colon

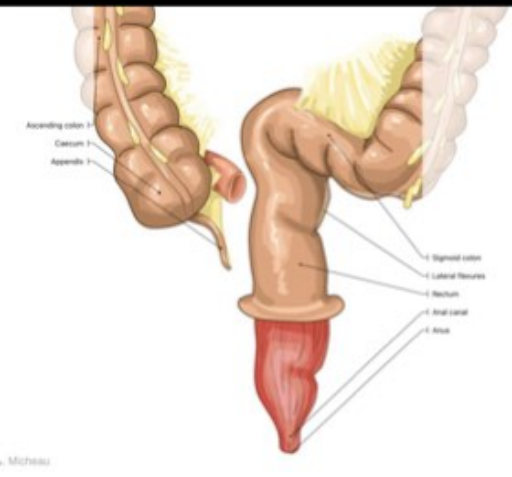


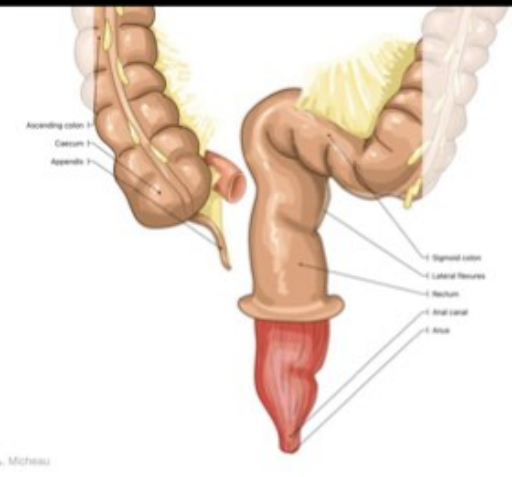


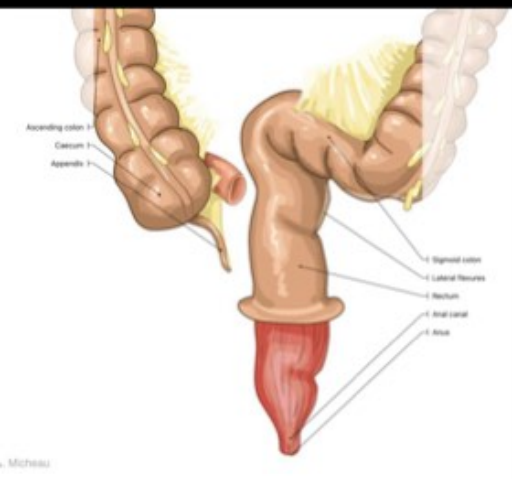


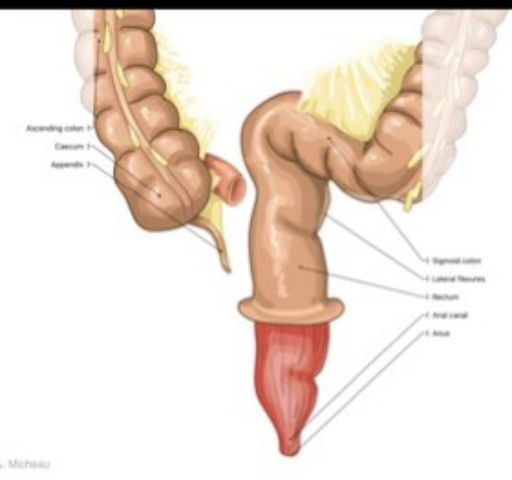


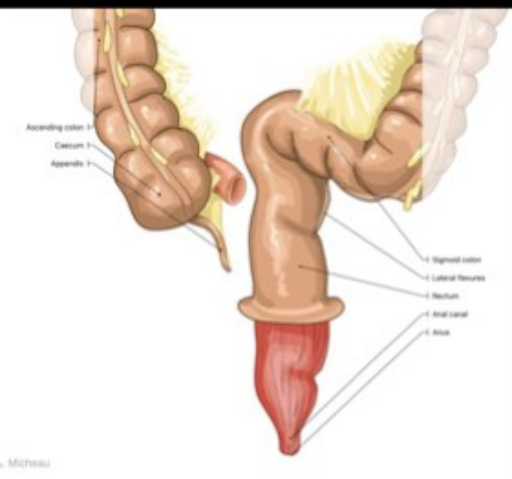


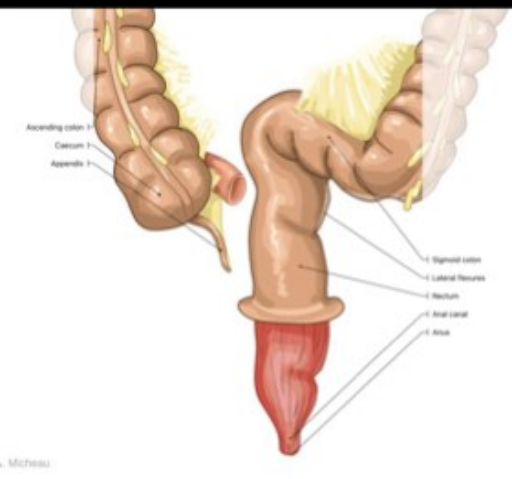


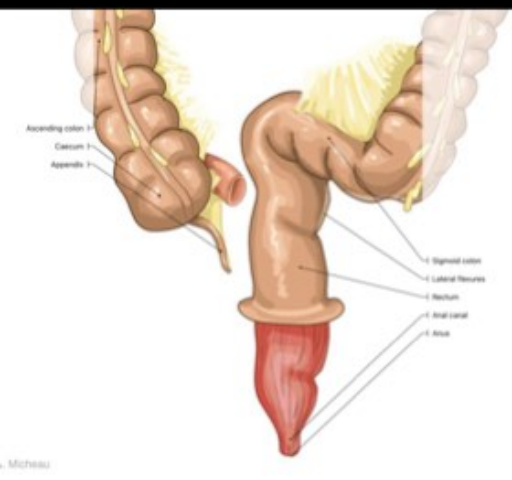


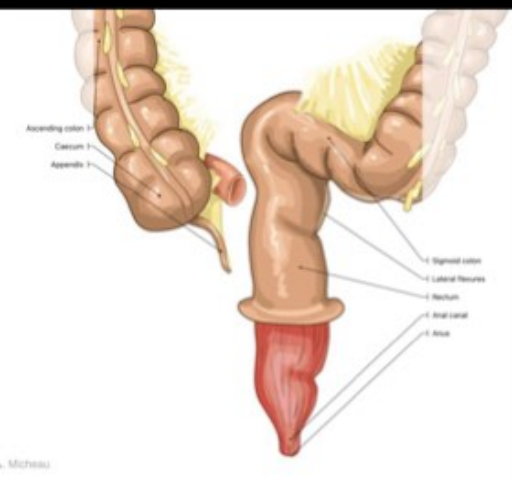


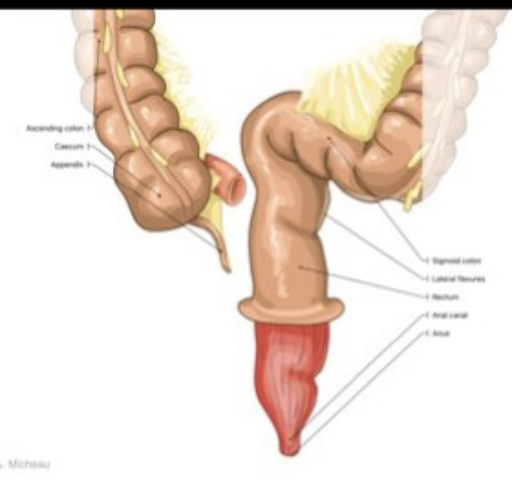


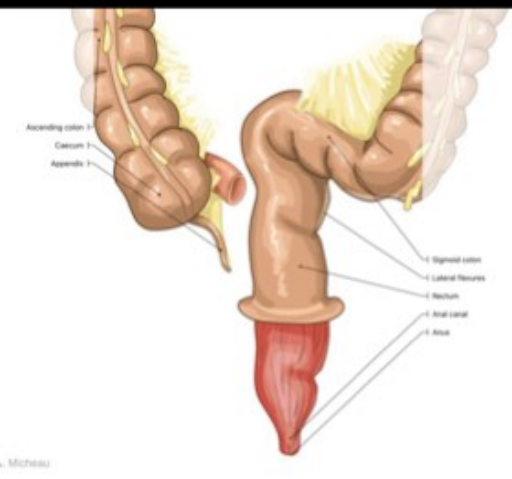


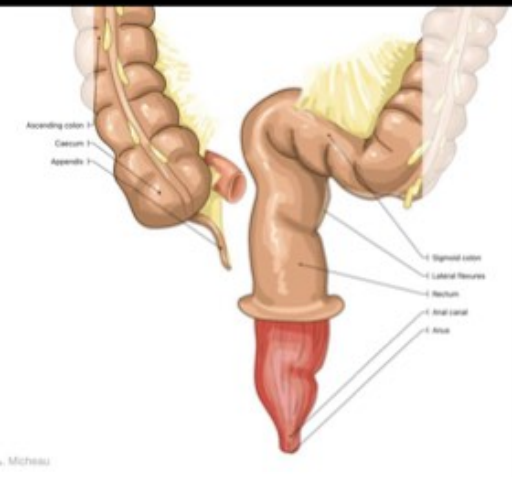








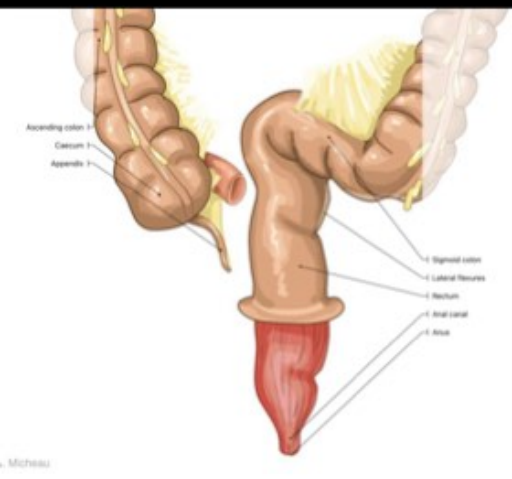


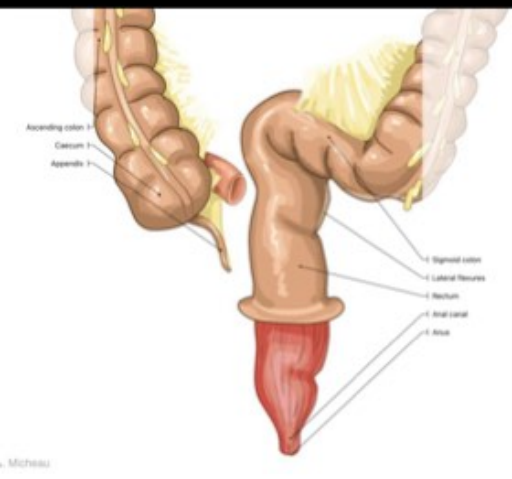


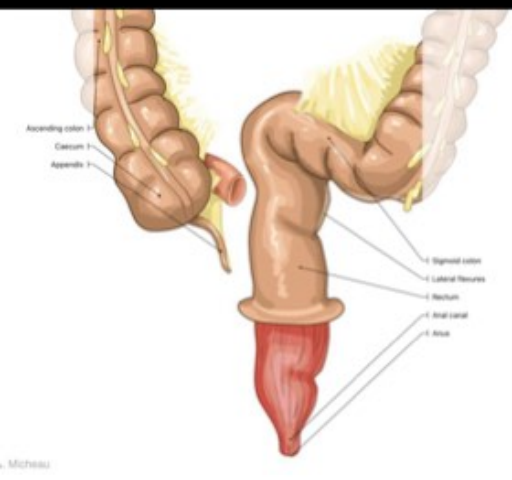
Caecum

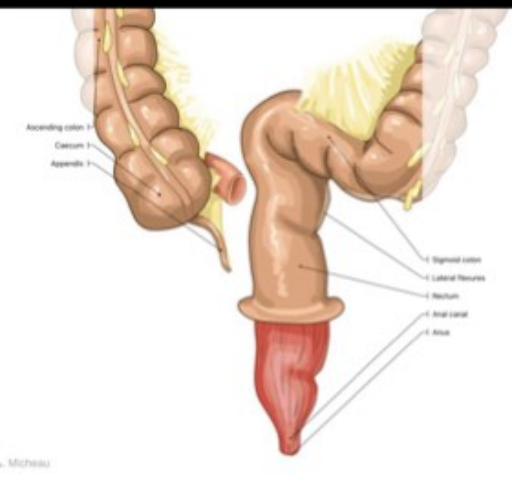
Ileum

Descending colon





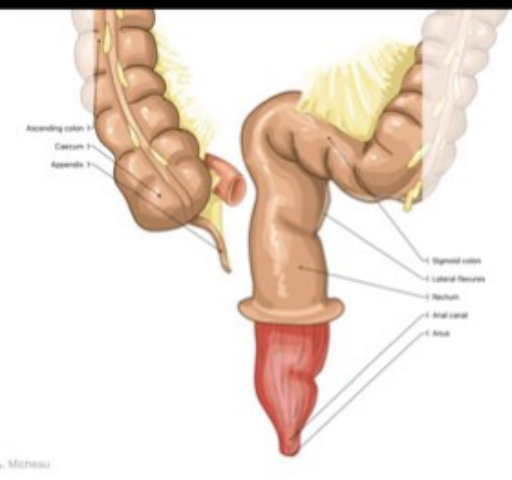
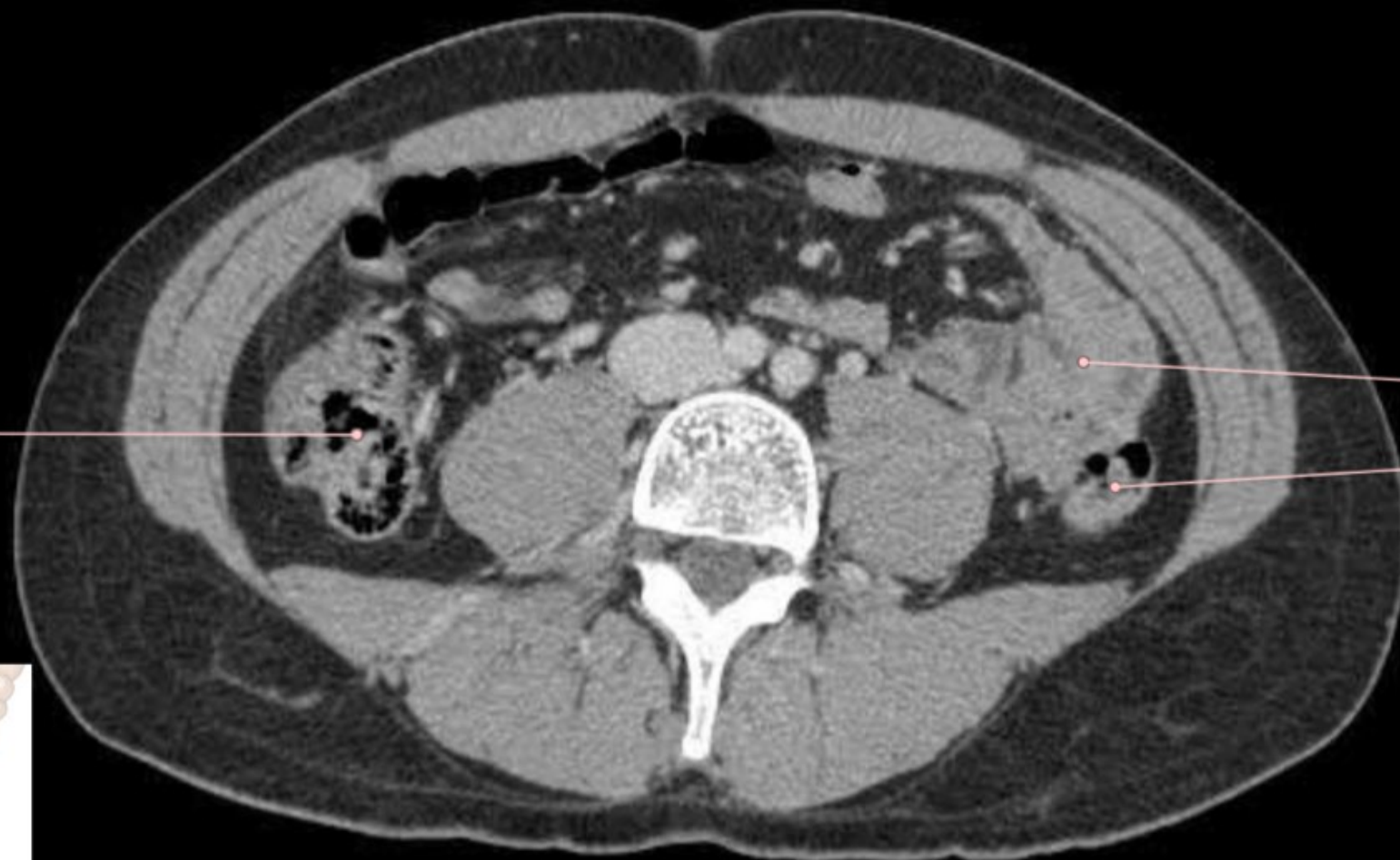




Ascending colon

Ileum

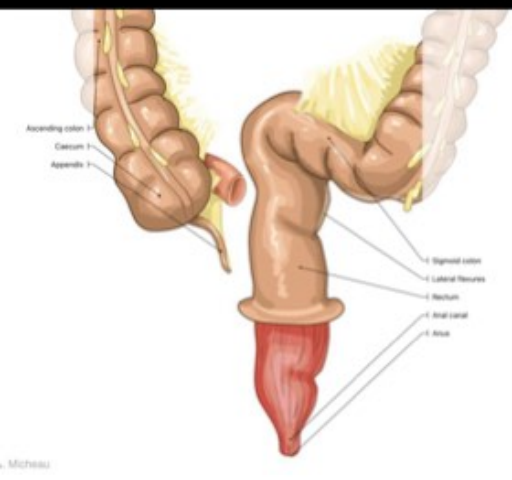
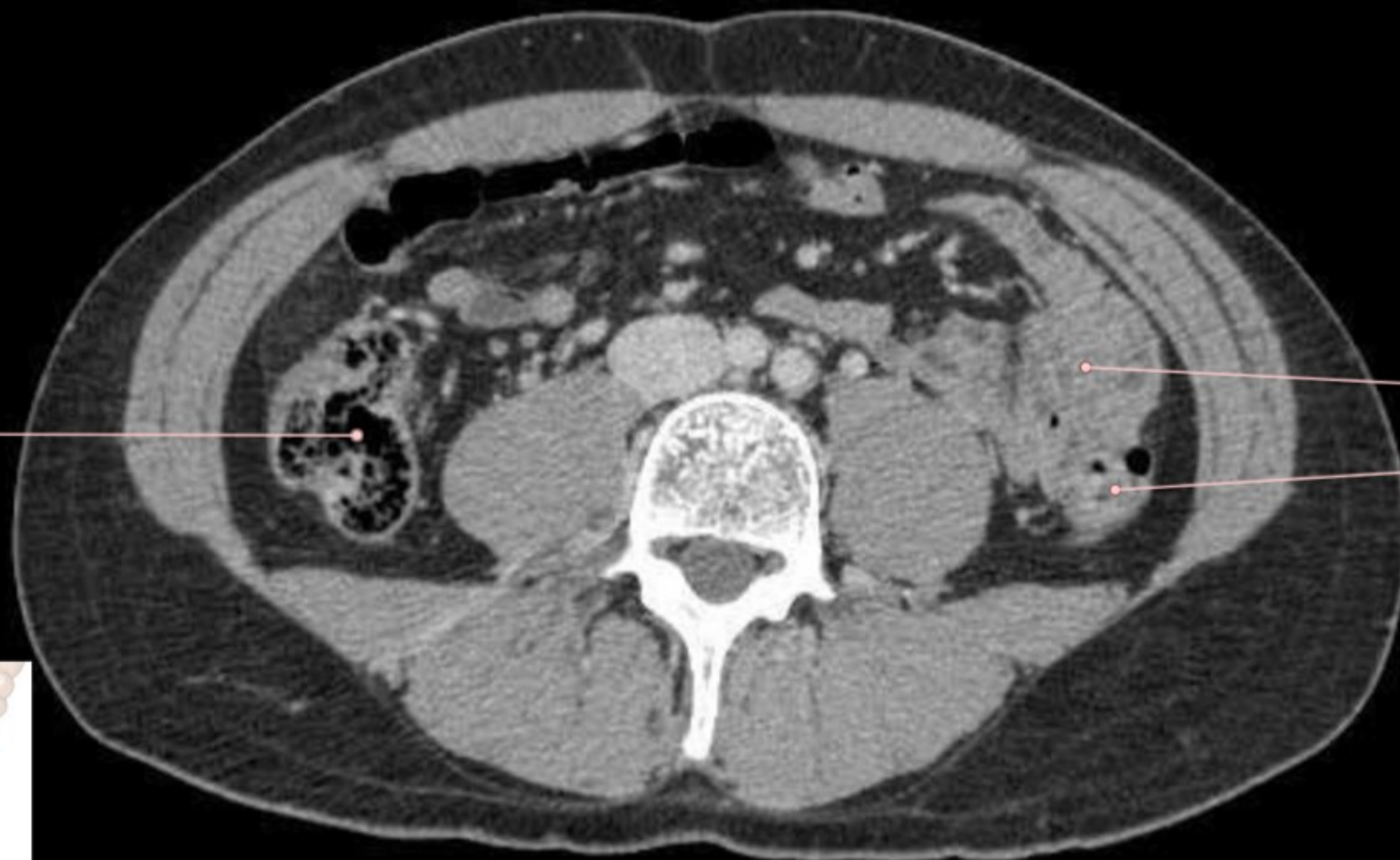
Descending colon



Ascending colon

Ileum

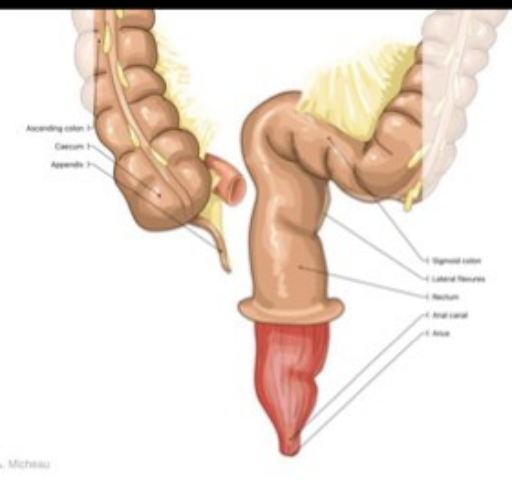
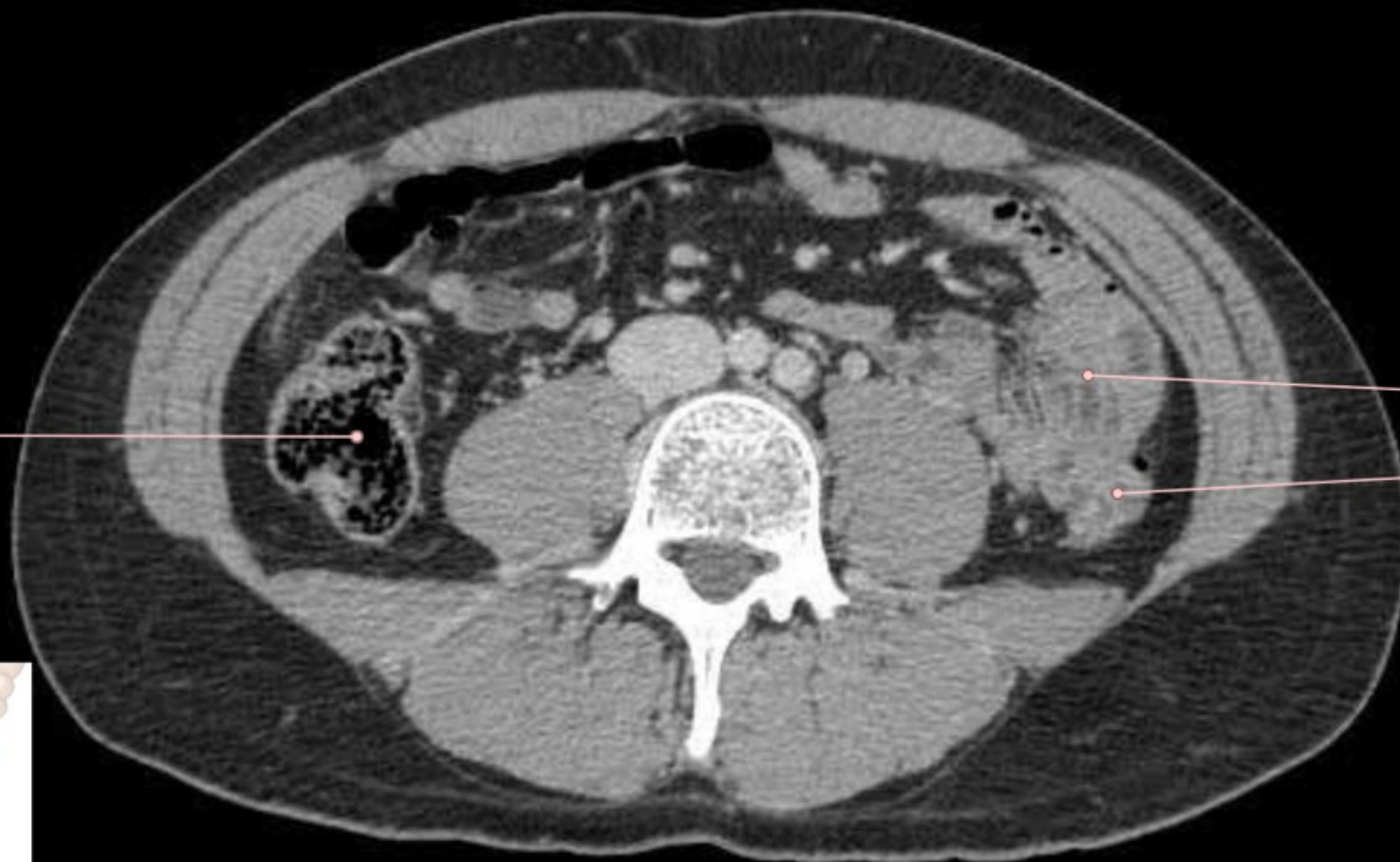
Descending colon



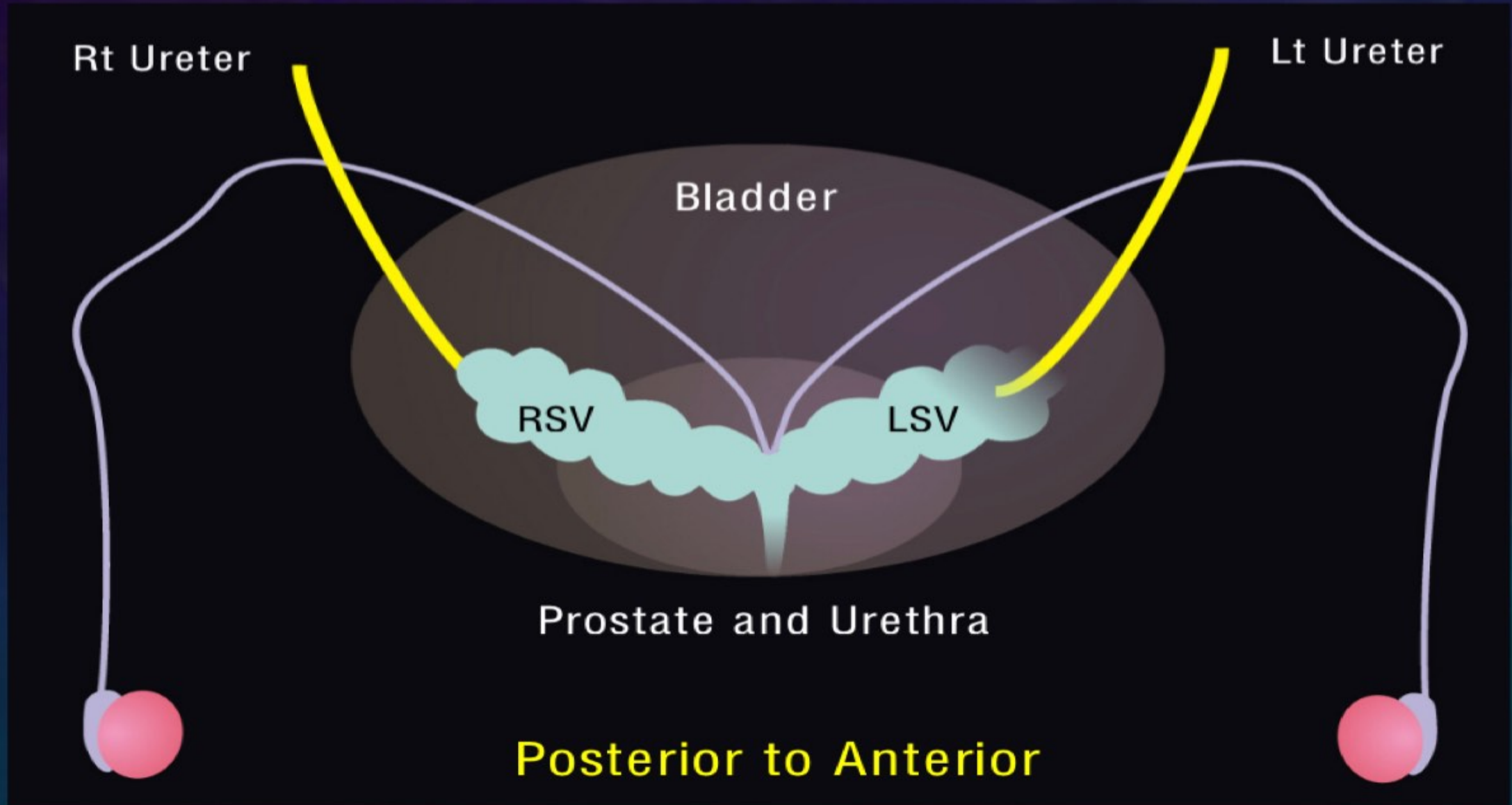
Ascending colon

Ileum

Descending colon



Male Pelvis - Landmarks



Male Pelvis - Landmarks

Rt Ureter

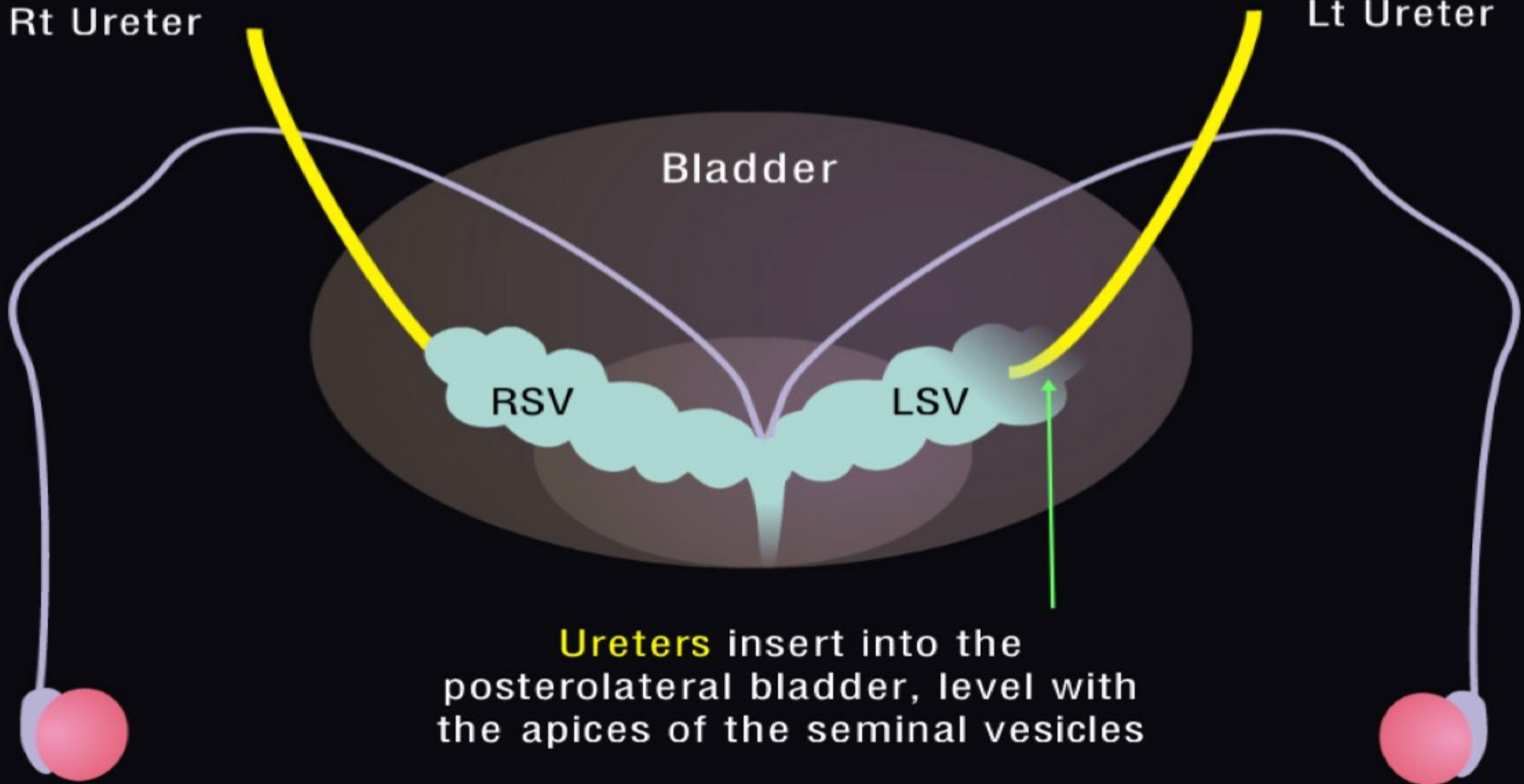
Lt Ureter

Bladder

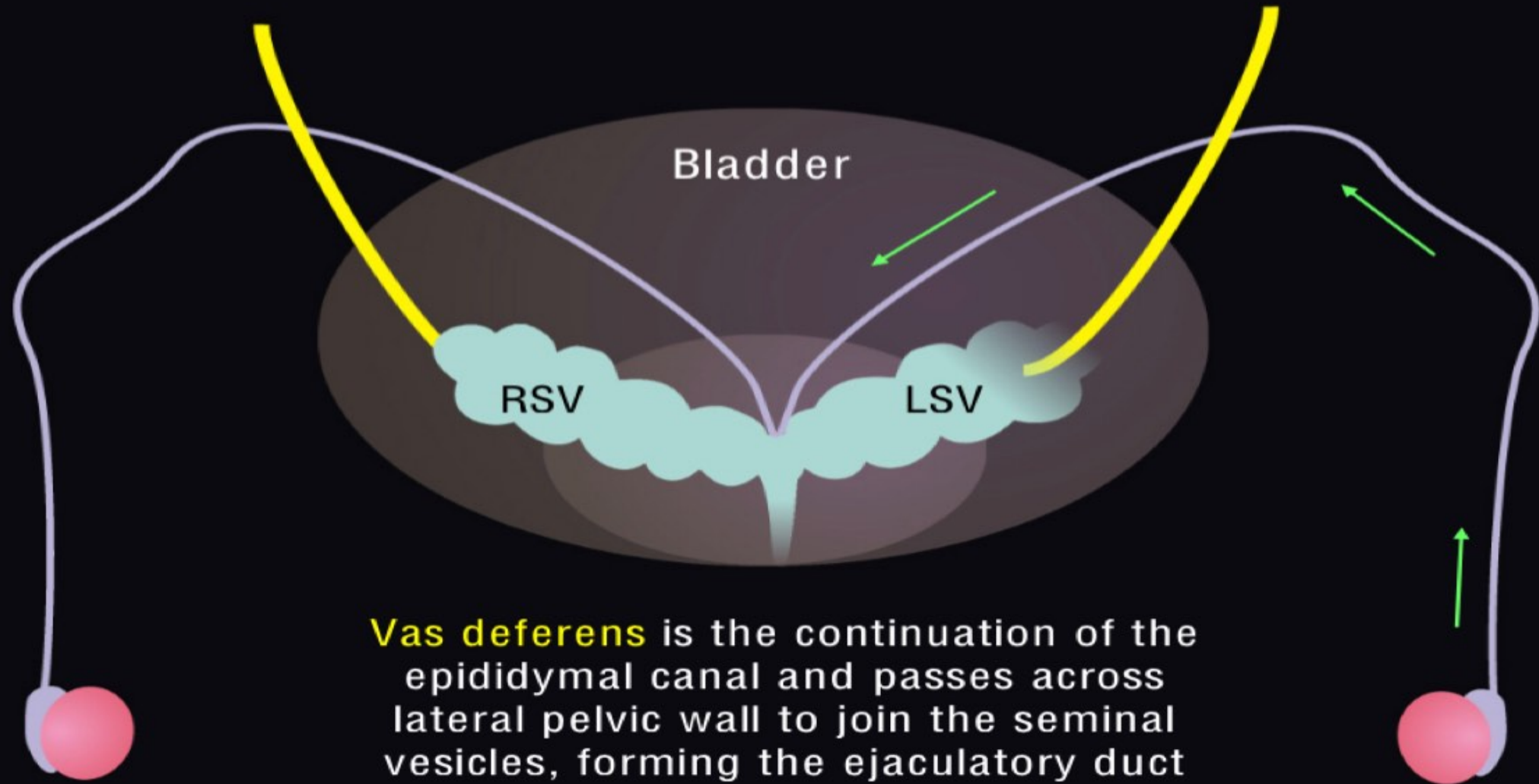
RSV

LSV

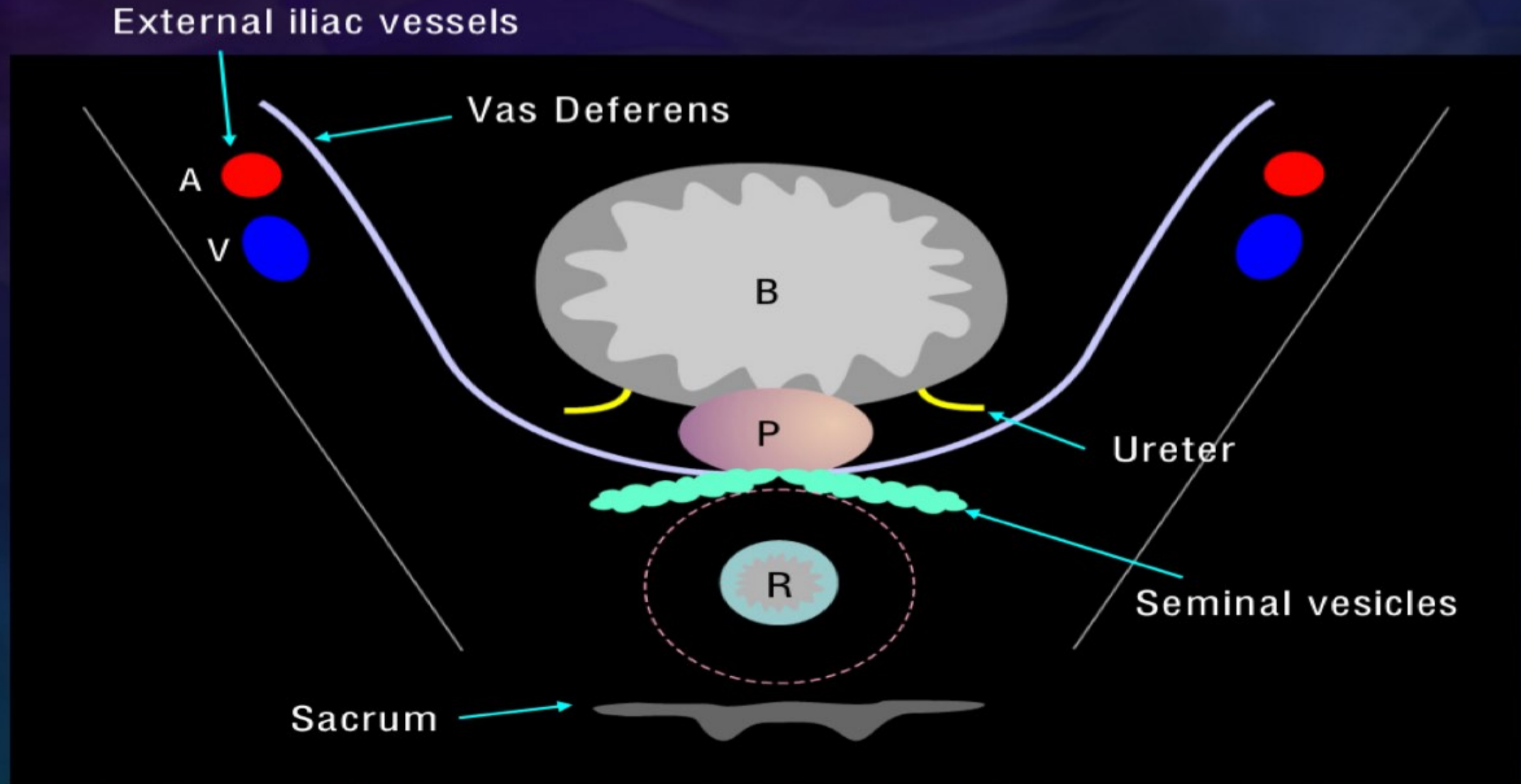
Ureters insert into the posterolateral bladder, level with the apices of the seminal vesicles



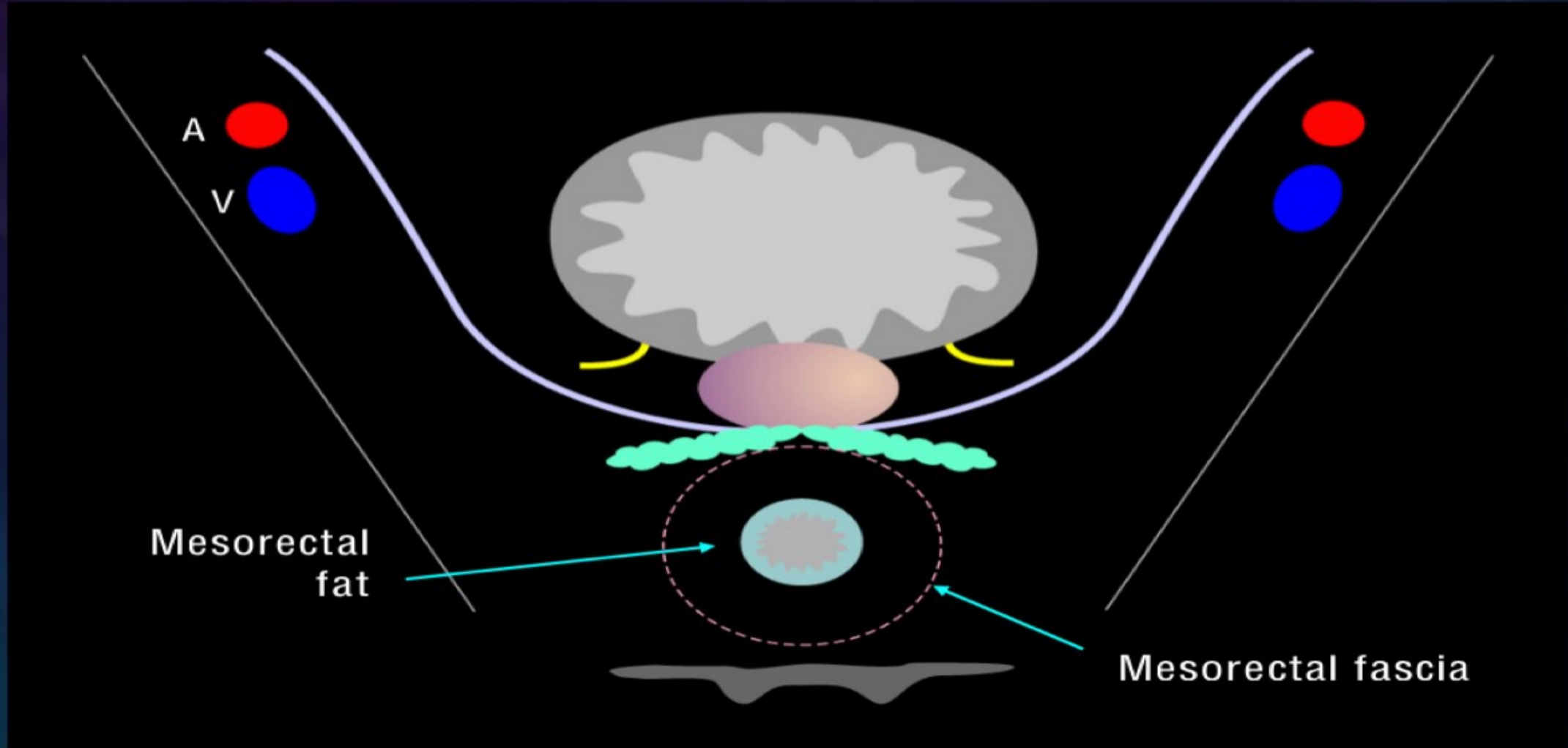
Male Pelvis - Landmarks

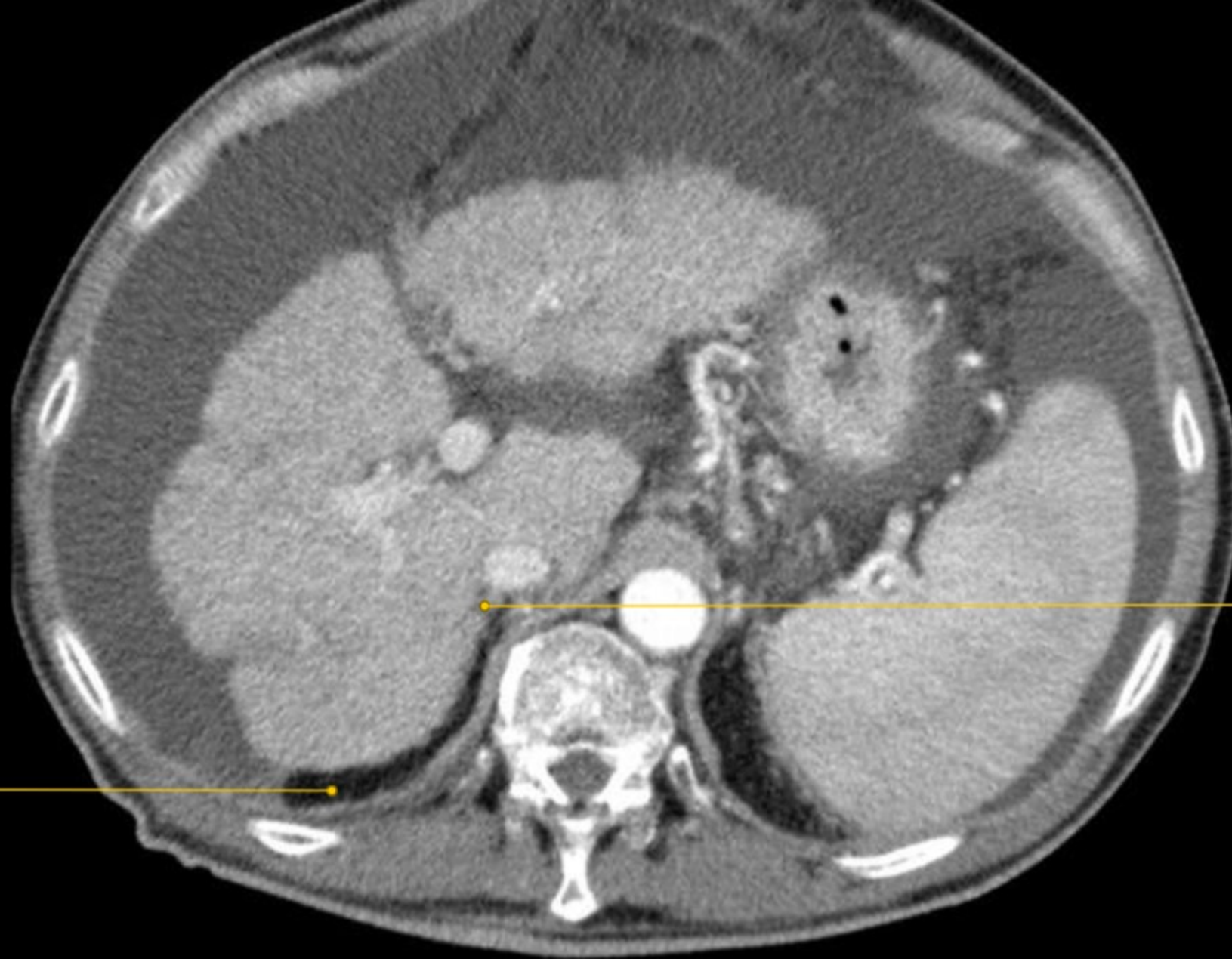


Male Pelvis – Axial anatomy



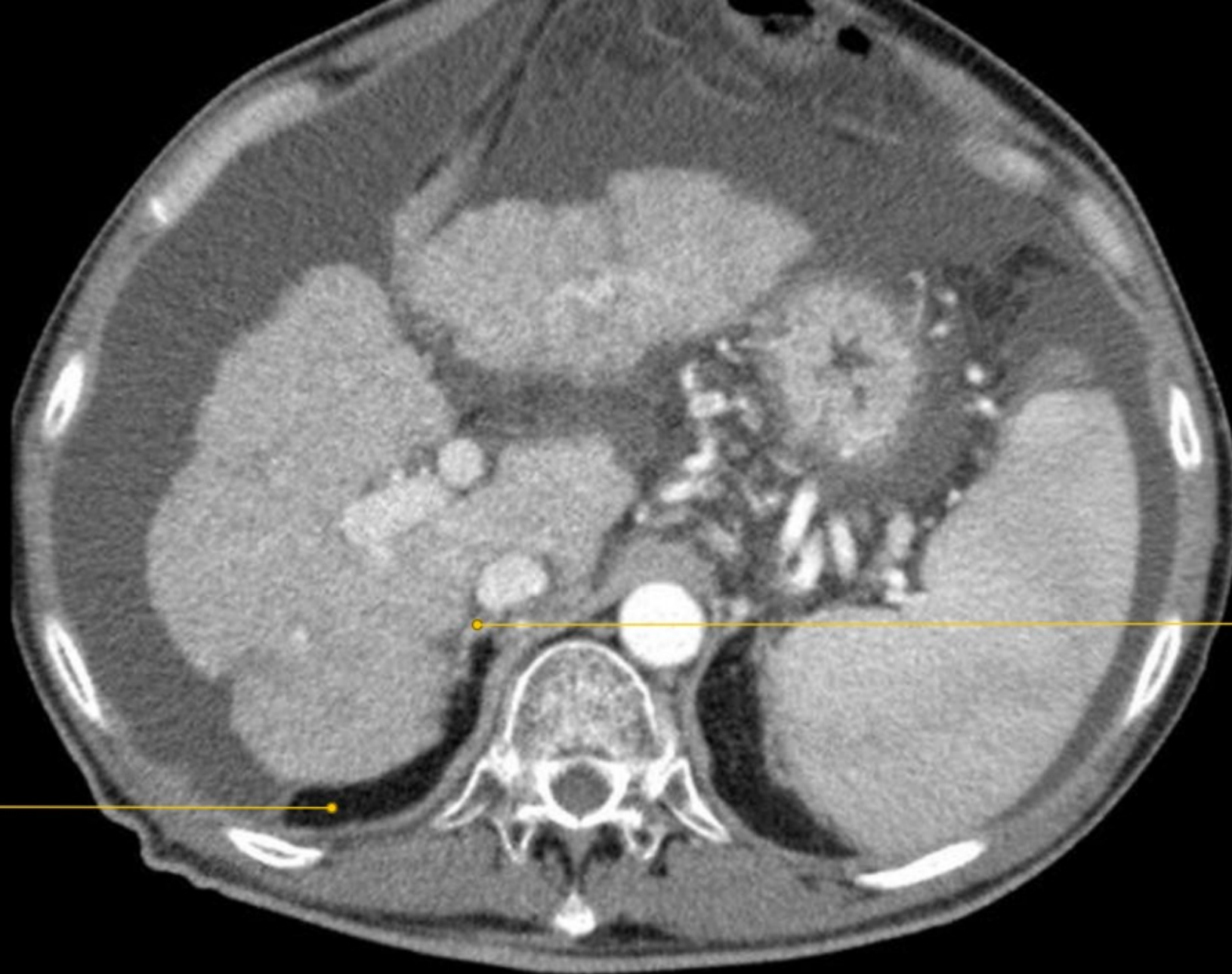
Male Pelvis – Axial anatomy





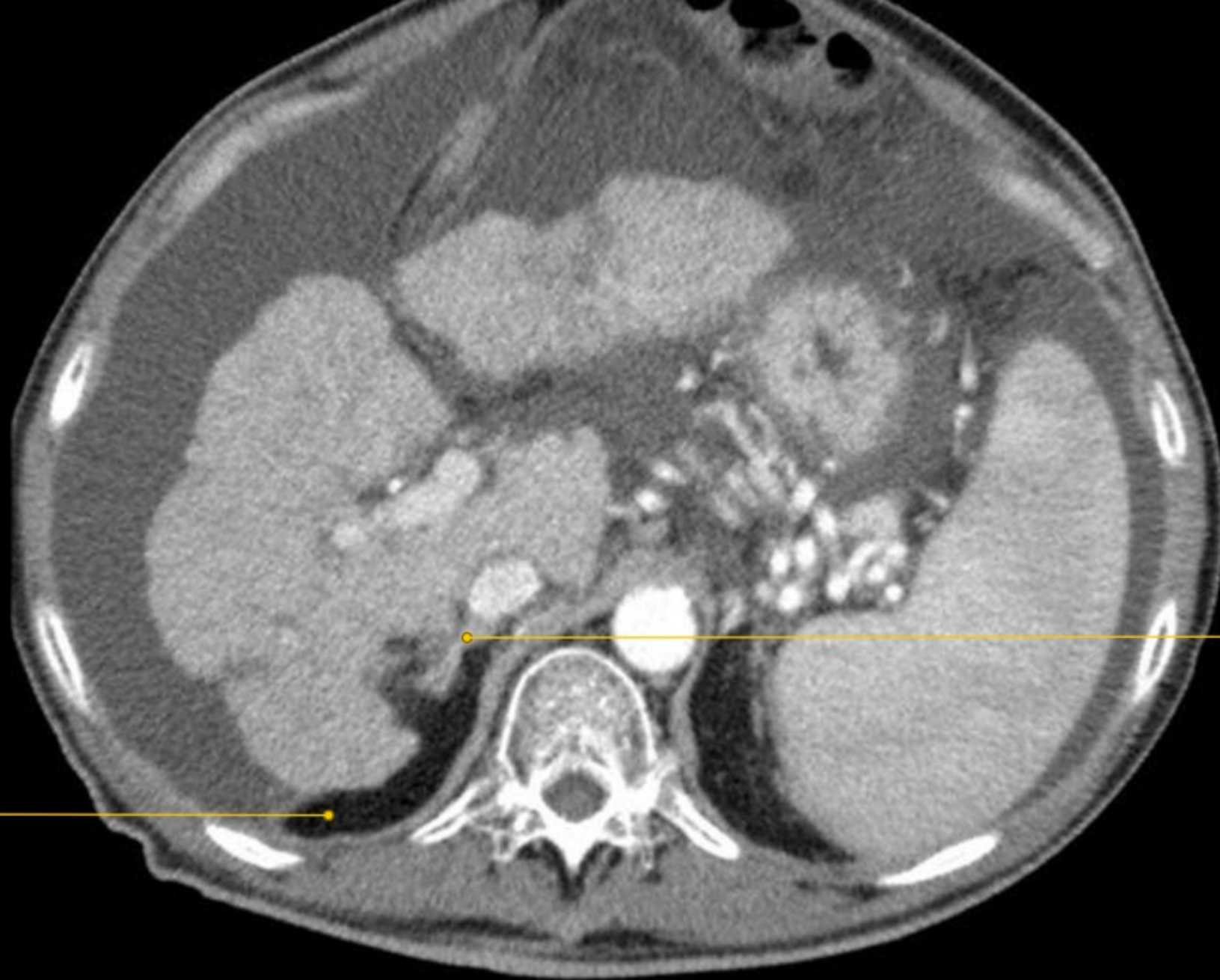
Right suprarenal gland

Perirenal fat capsule



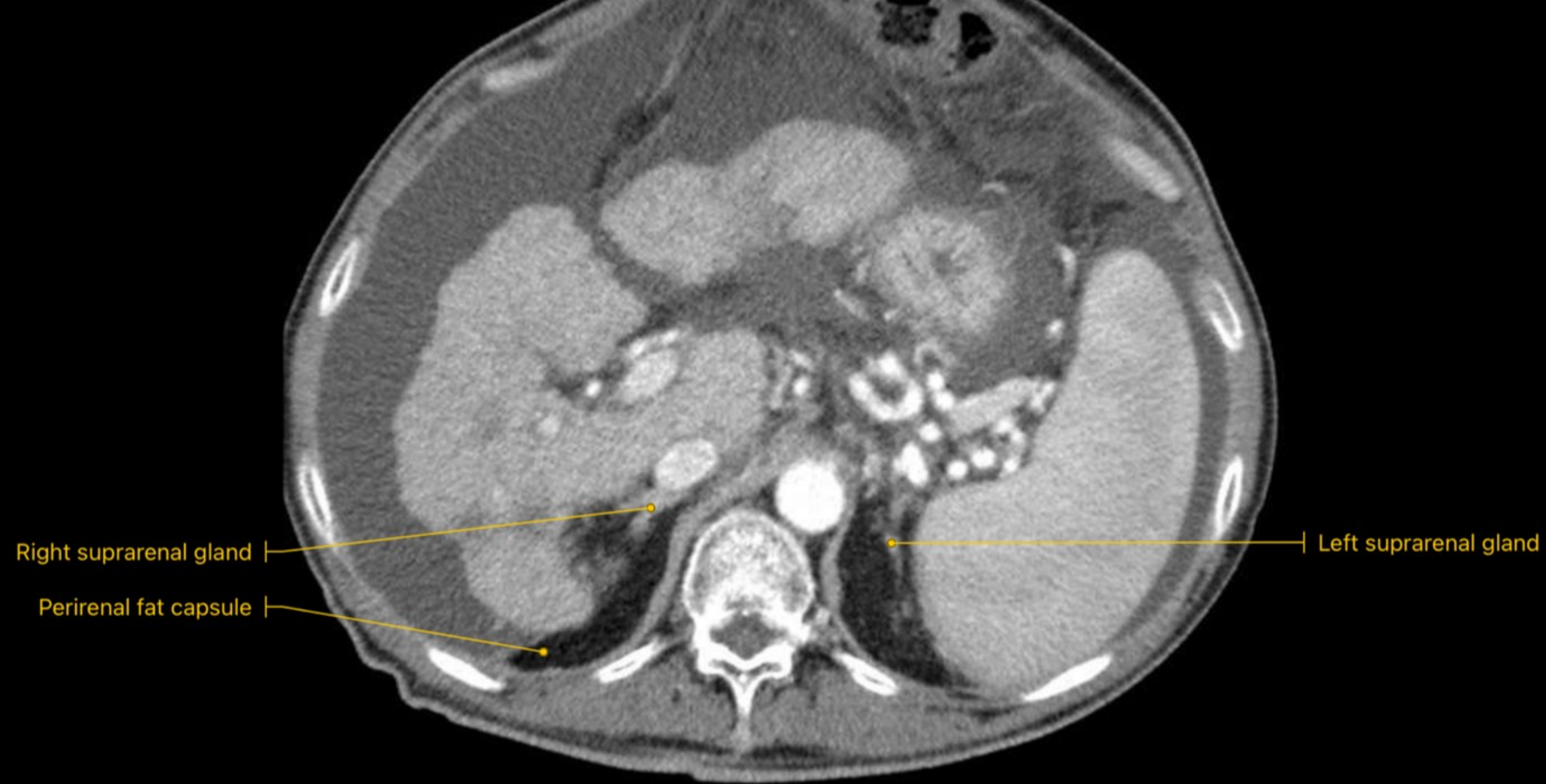
Right suprarenal gland

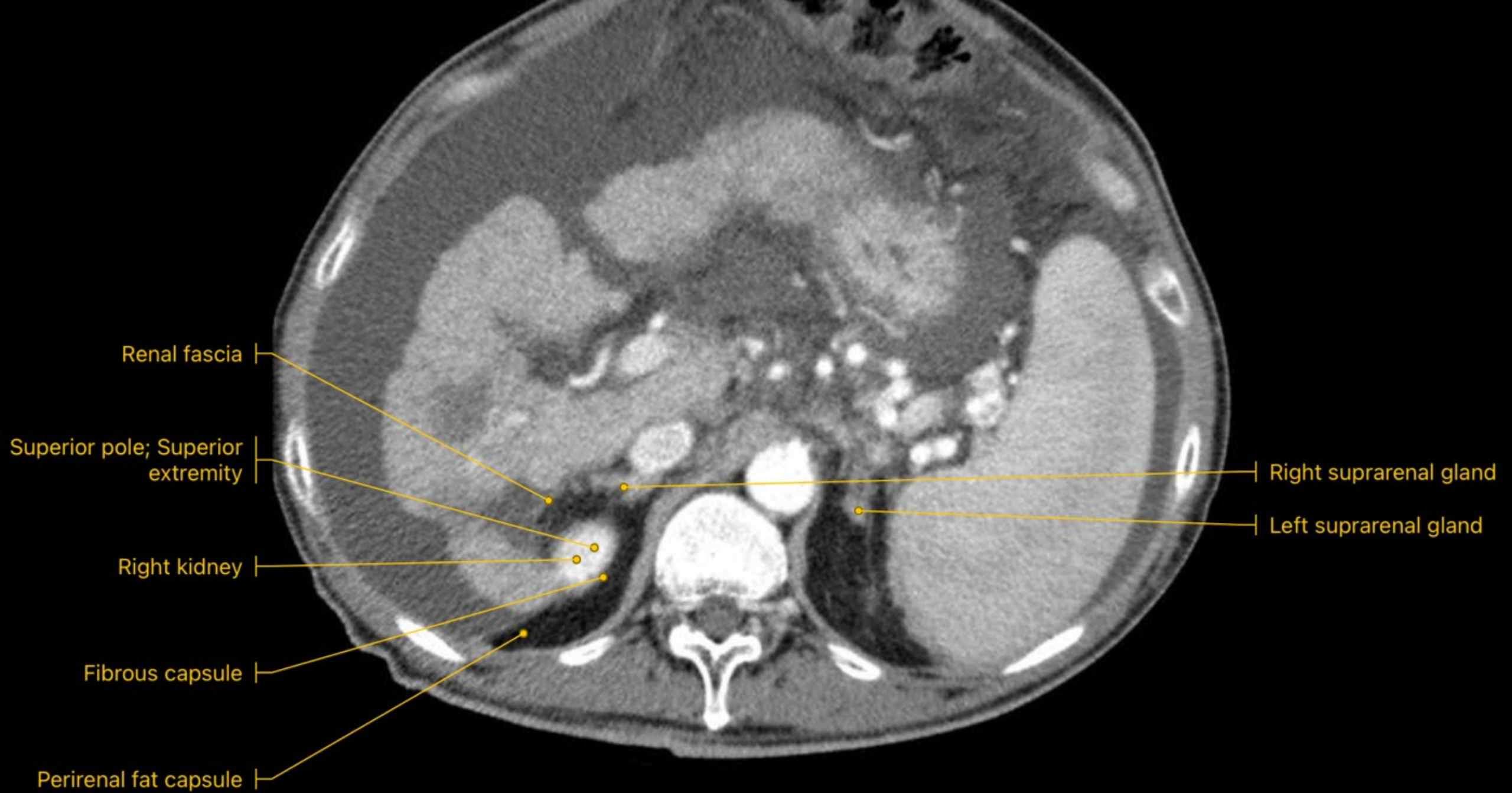
Perirenal fat capsule

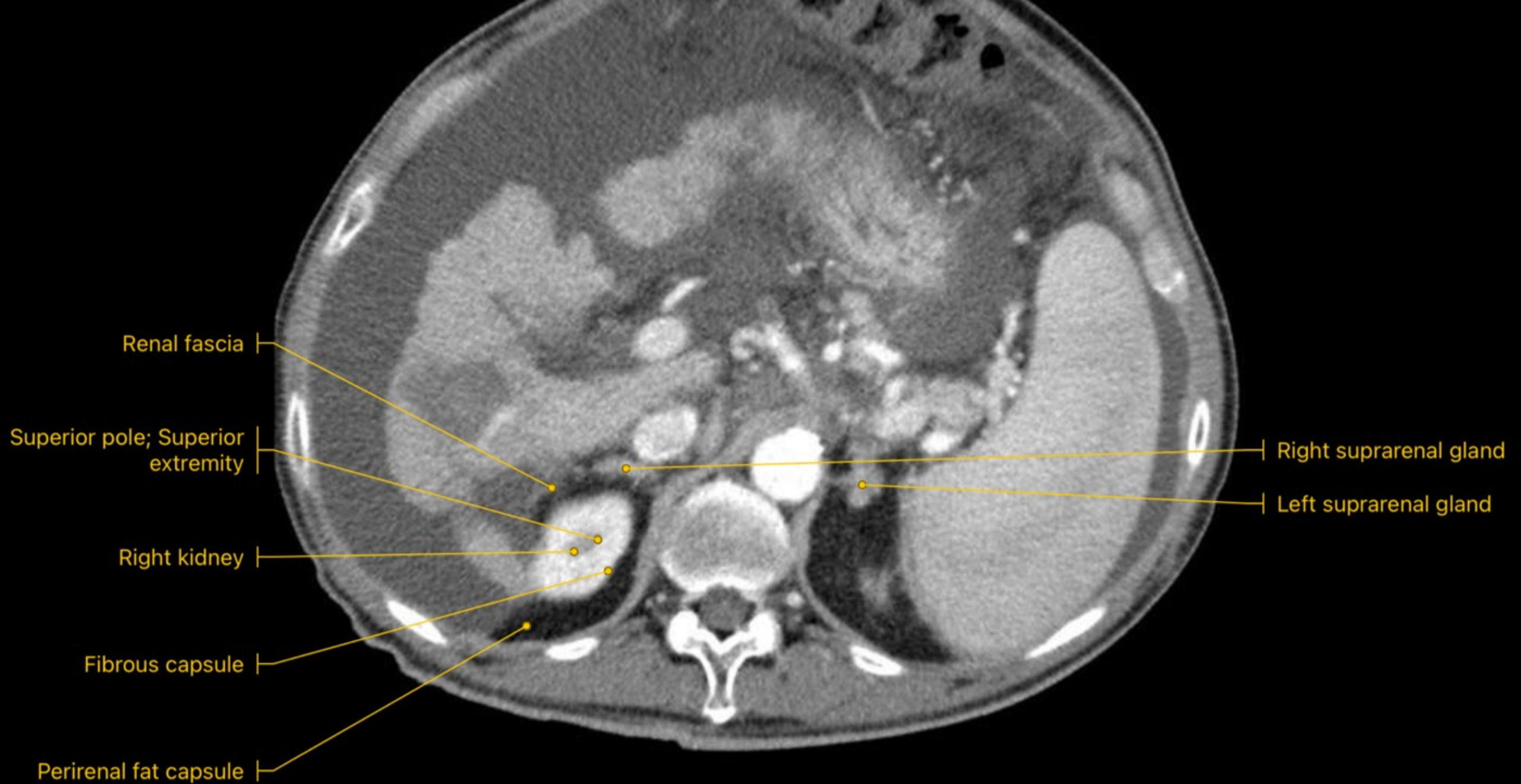


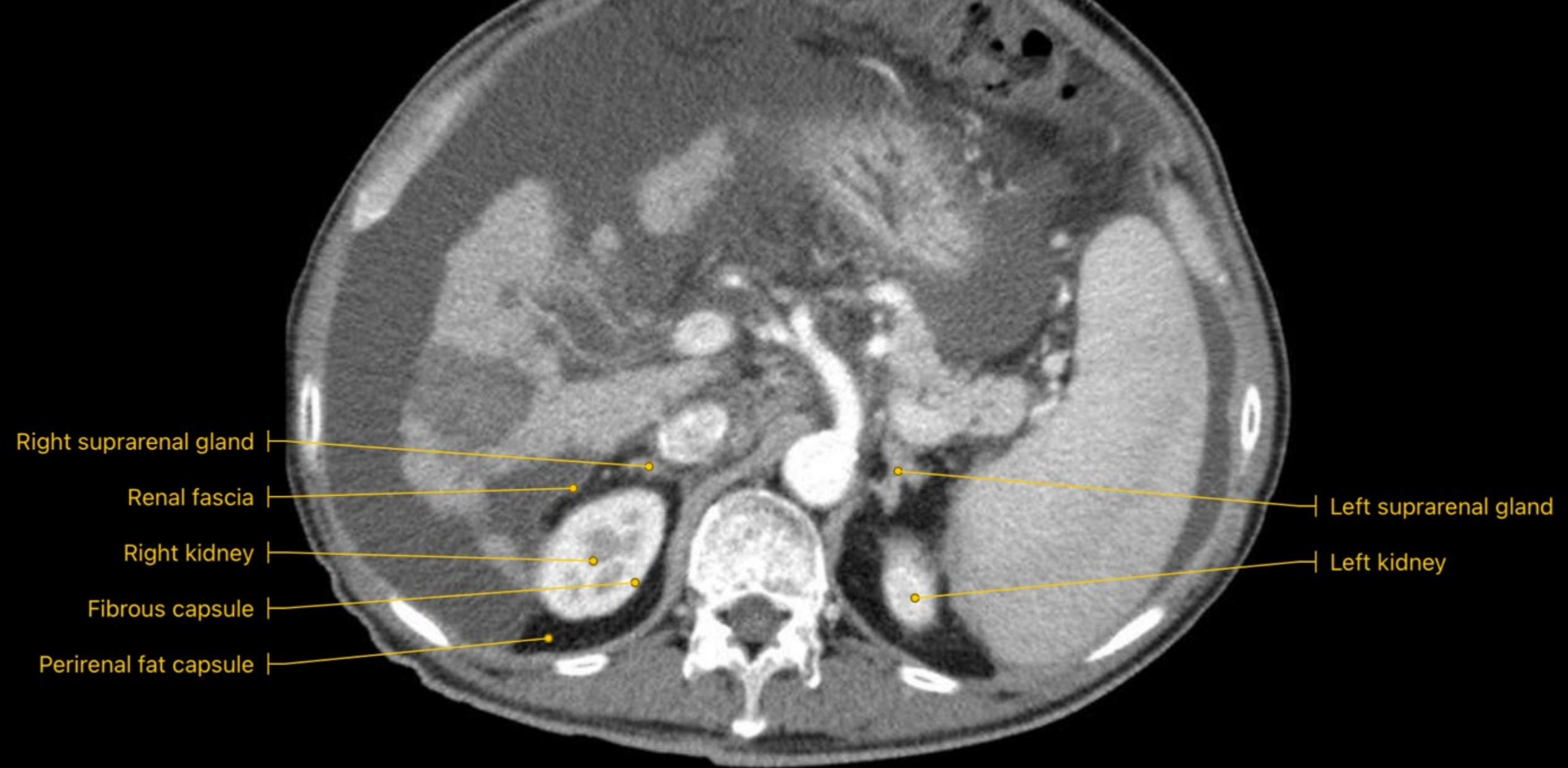
Right suprarenal gland

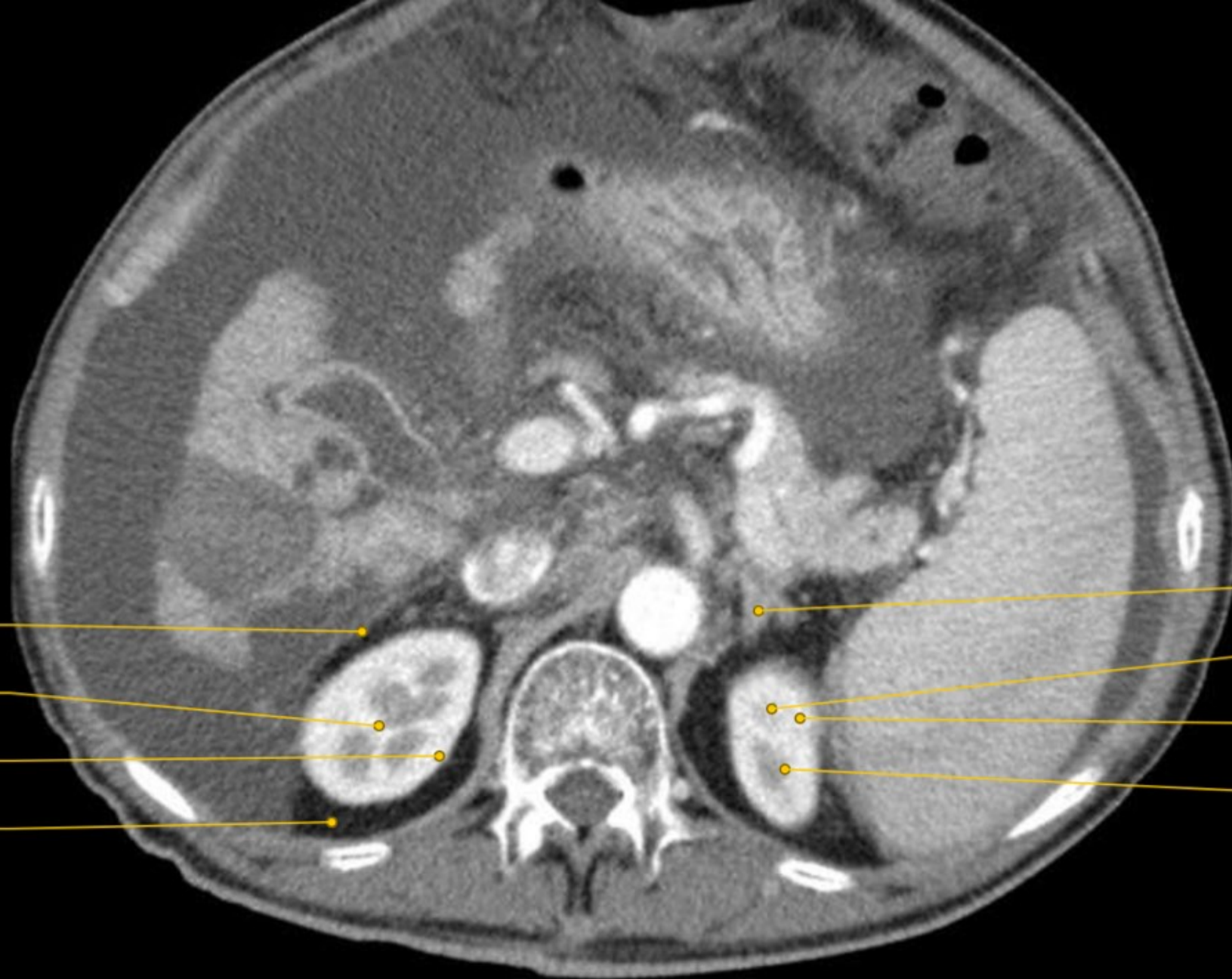
Perirenal fat capsule











Renal fascia

Right kidney

Fibrous capsule

Perirenal fat capsule

Left suprarenal gland

Renal medulla

Renal cortex

Left kidney



Renal fascia

Right kidney

Fibrous capsule

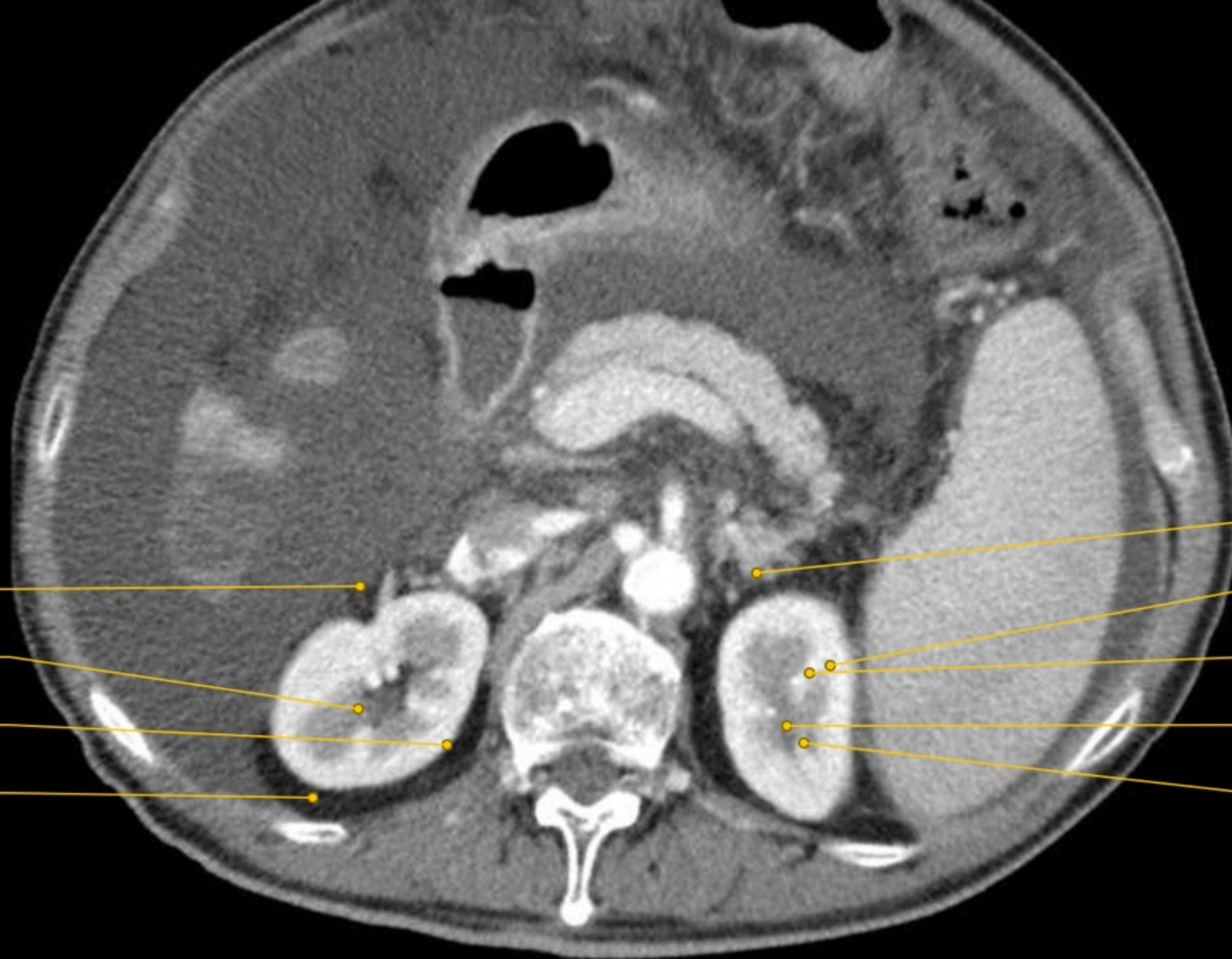
Perirenal fat capsule

Left suprarenal gland

Renal cortex

Renal medulla

Left kidney



Renal fascia

Right kidney

Fibrous capsule

Perirenal fat capsule

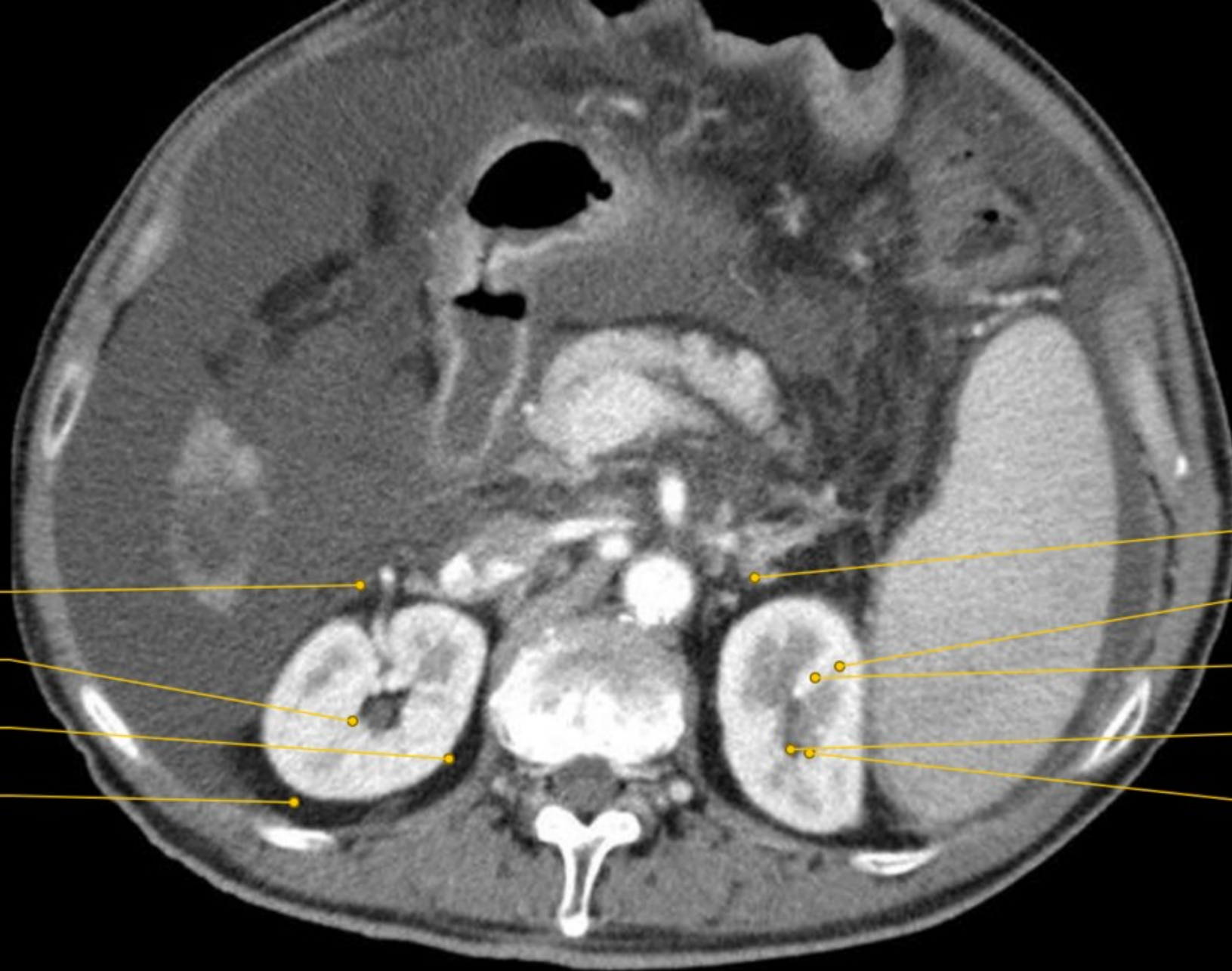
Left suprarenal gland

Renal cortex

Renal columns

Renal medulla

Left kidney



Renal fascia

Right kidney

Fibrous capsule

Perirenal fat capsule

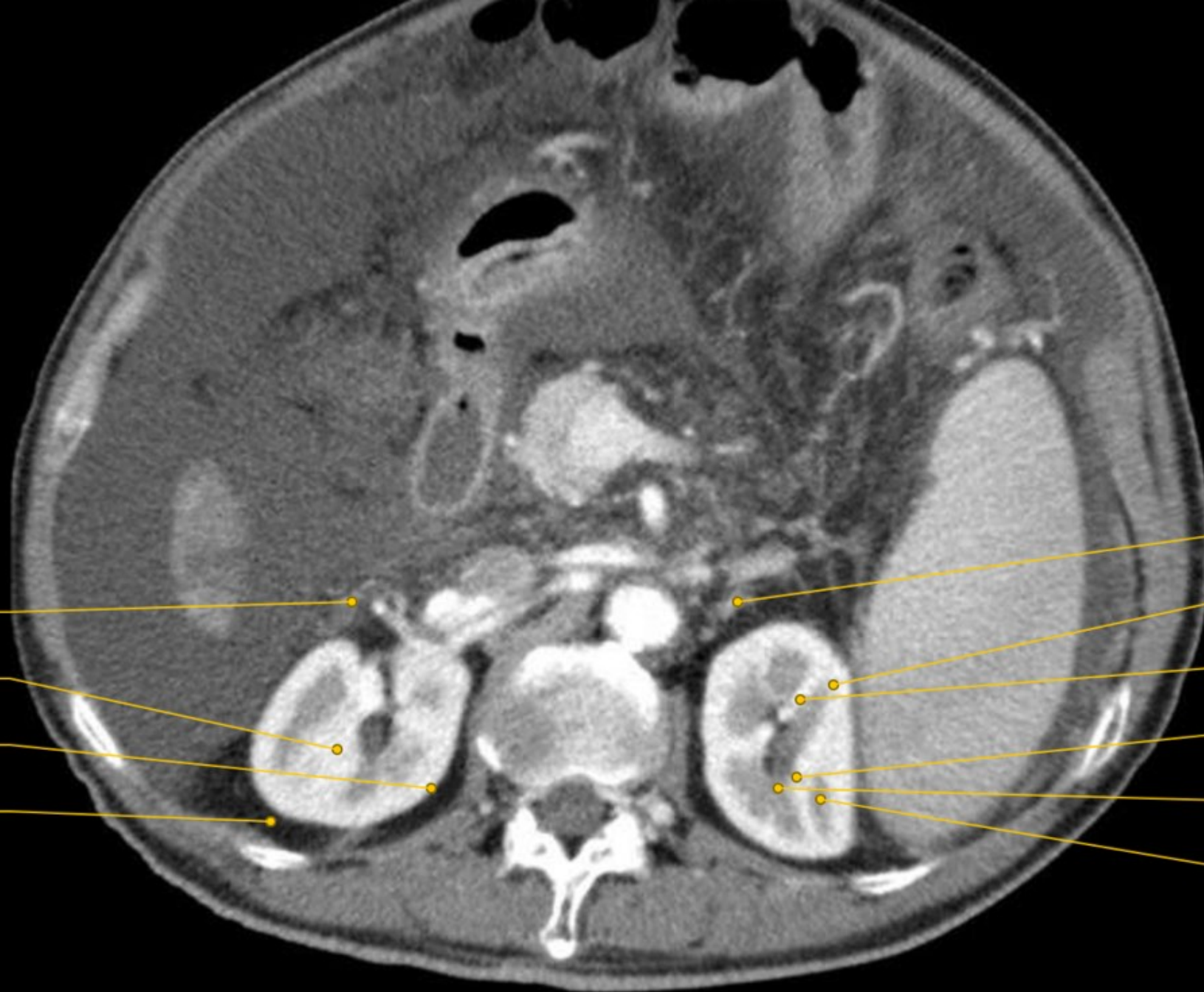
Left suprarenal gland

Renal cortex

Renal columns

Renal medulla

Left kidney



Renal fascia

Right kidney

Fibrous capsule

Perirenal fat capsule

Left suprarenal gland

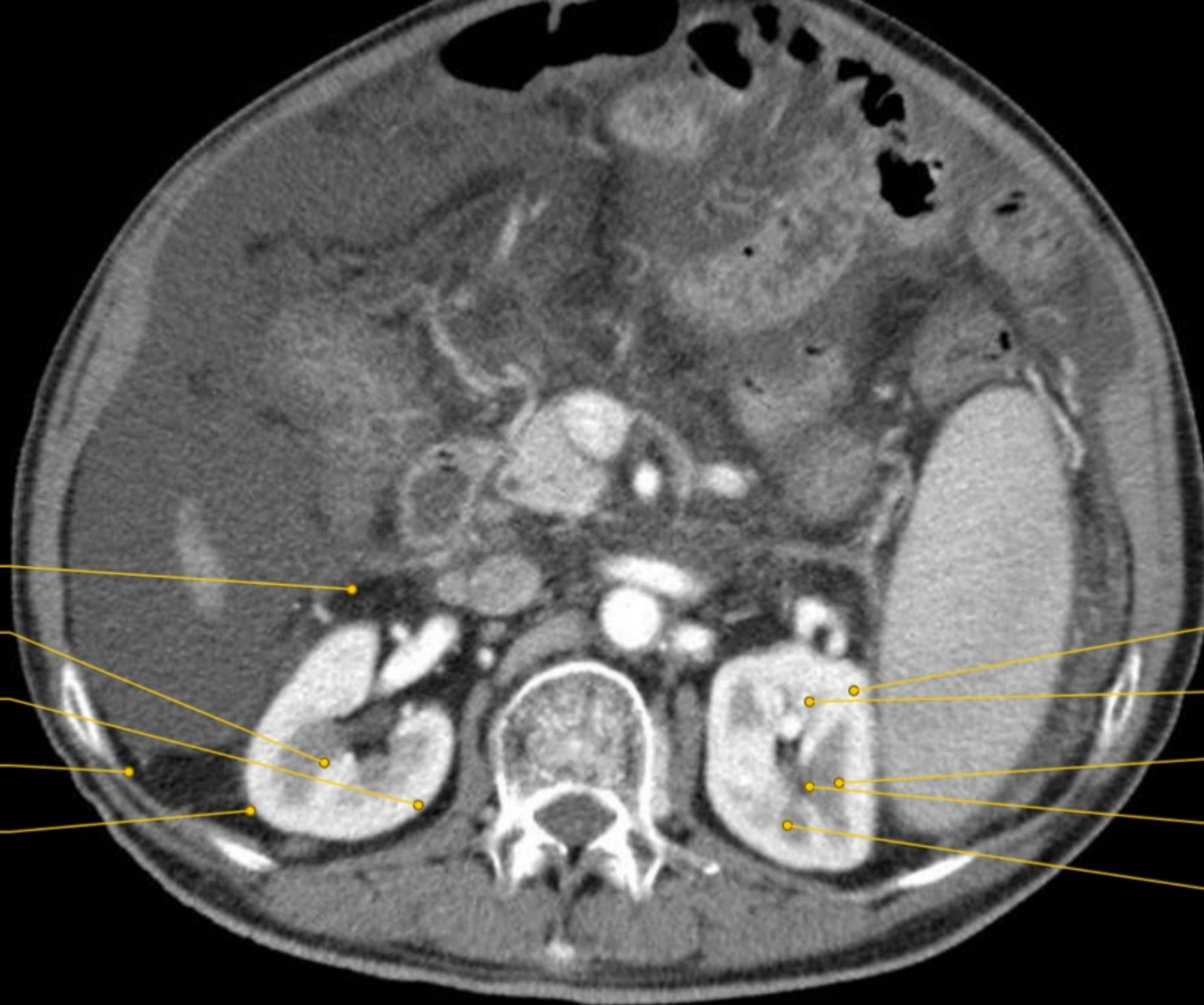
Renal cortex

Renal columns

Left kidney

Renal medulla

Renal pyramids



Renal fascia

Right kidney

Fibrous capsule

Paranephric fat

Perirenal fat capsule

Renal cortex

Renal columns

Renal pyramids

Left kidney

Renal medulla