

Inferior epigastric vein

Right testicular vein
male

External iliac vein

Superior gluteal vein

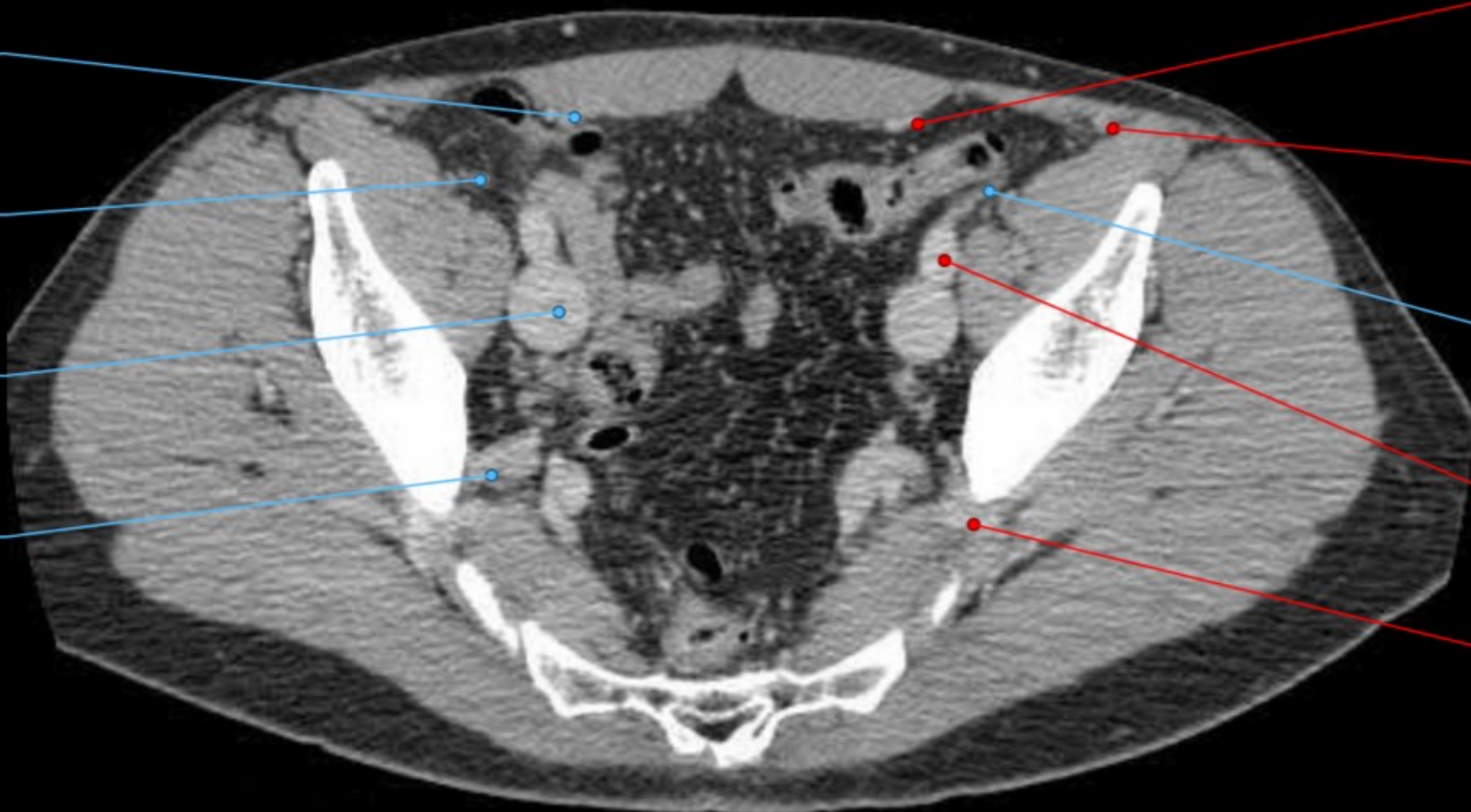
Inferior epigastric
artery

Deep circumflex iliac
artery

Left testicular vein male

External iliac artery

Superior gluteal artery





Inferior epigastric vein

Right testicular vein
male

External iliac vein

Superior gluteal vein

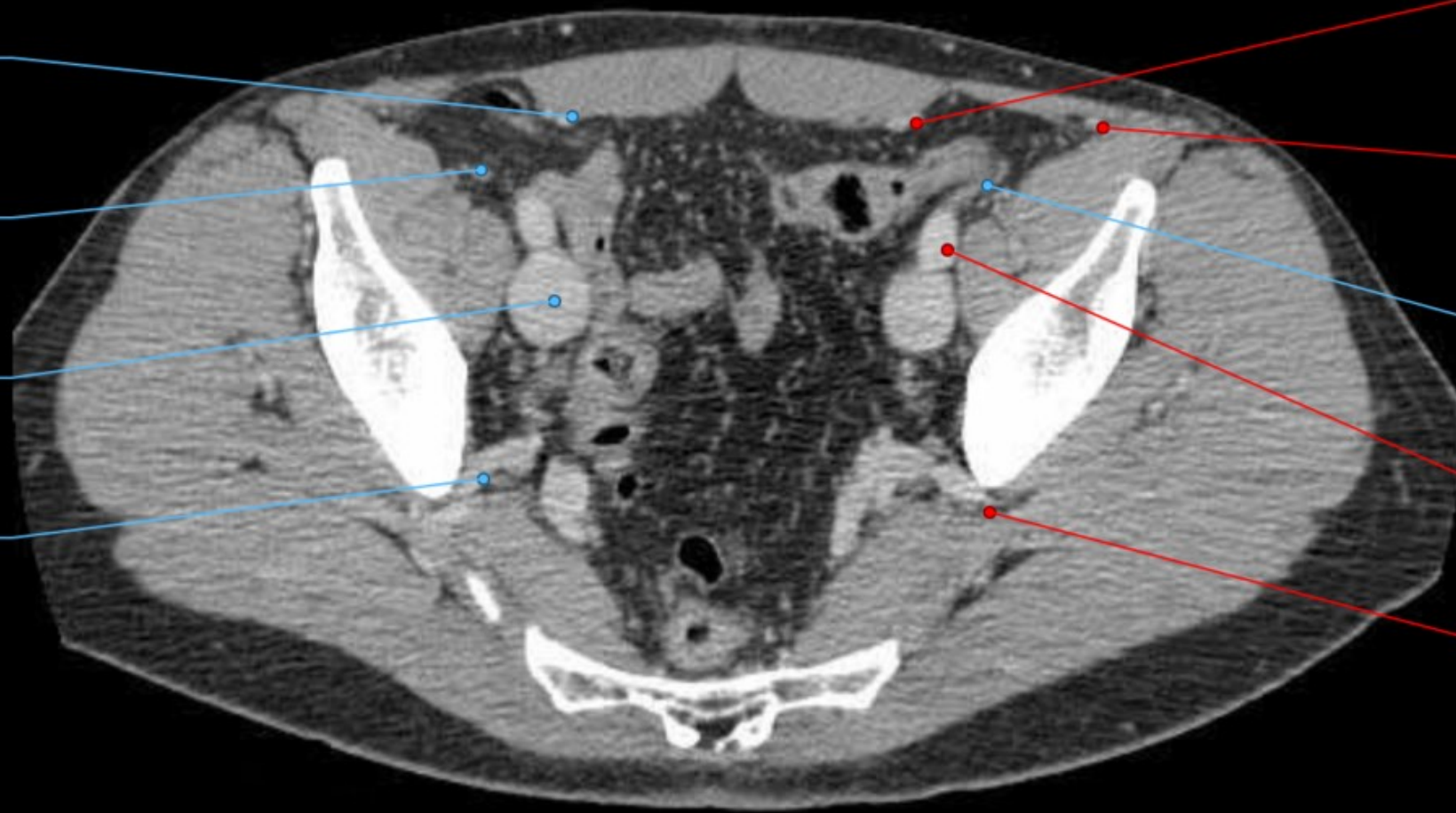
Inferior epigastric
artery

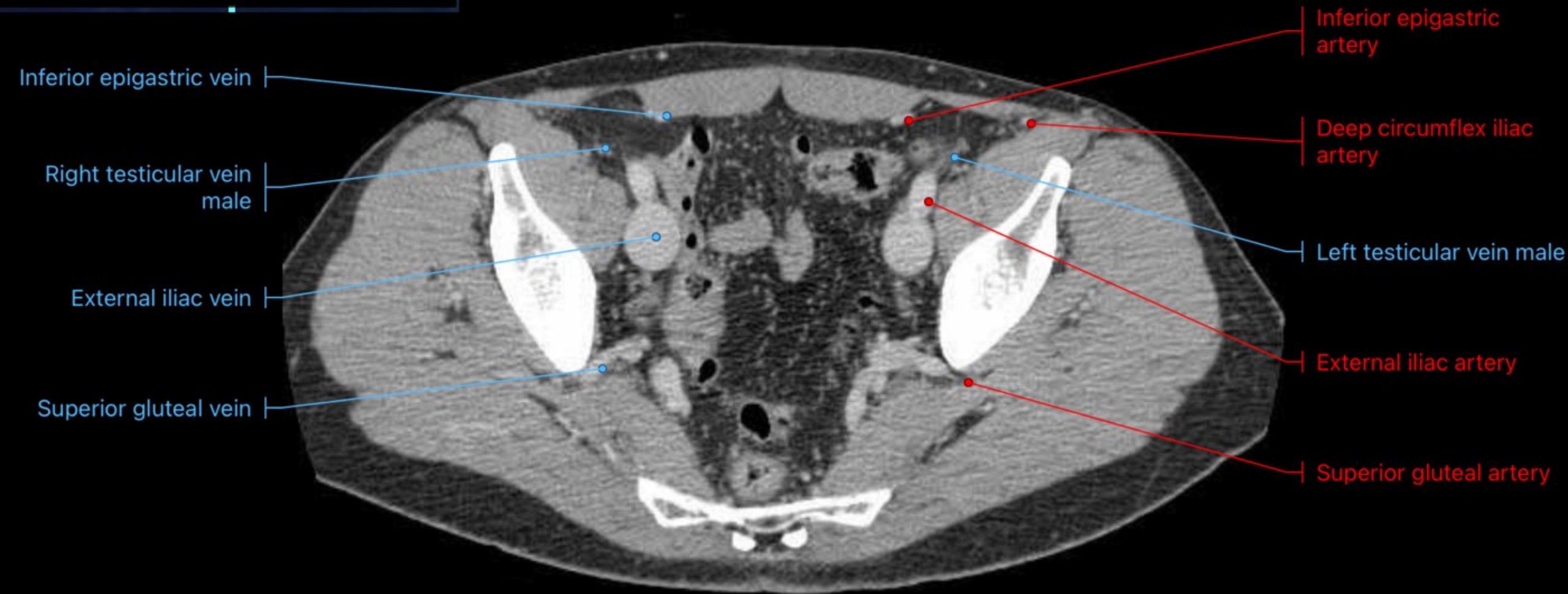
Deep circumflex iliac
artery

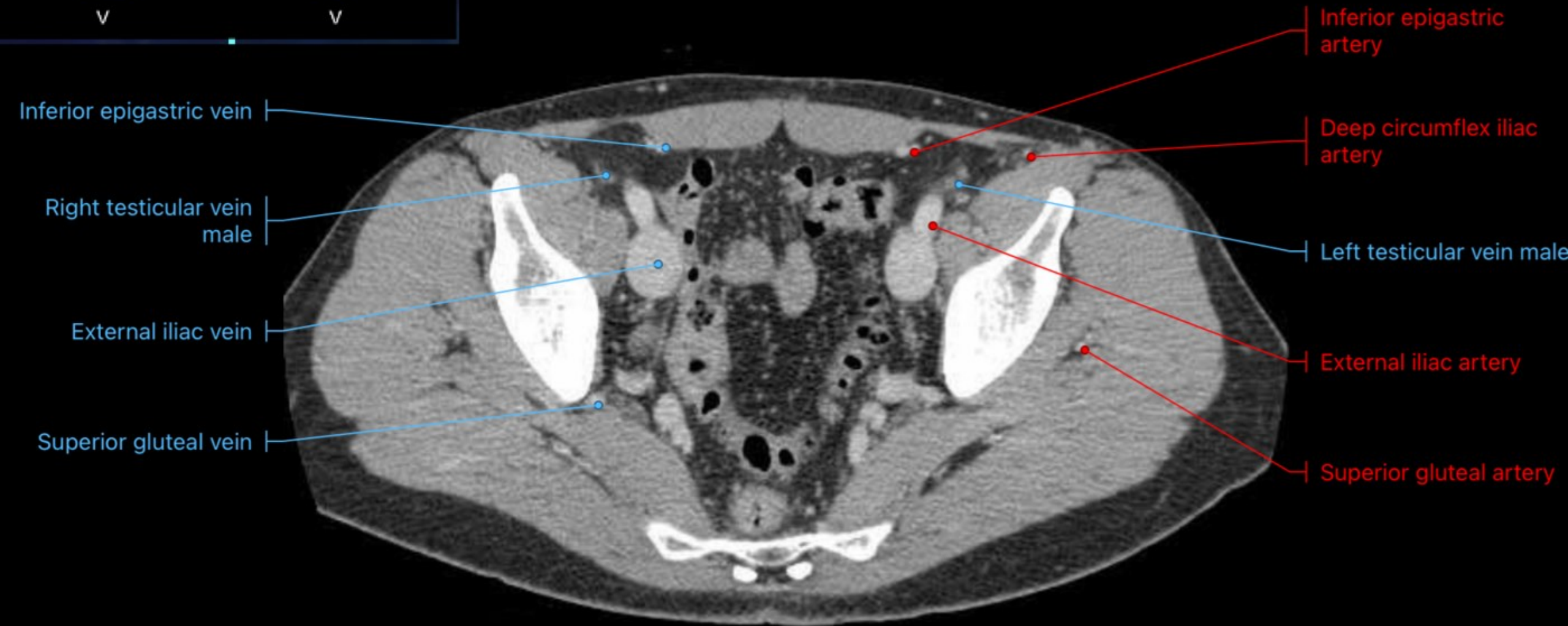
Left testicular vein male

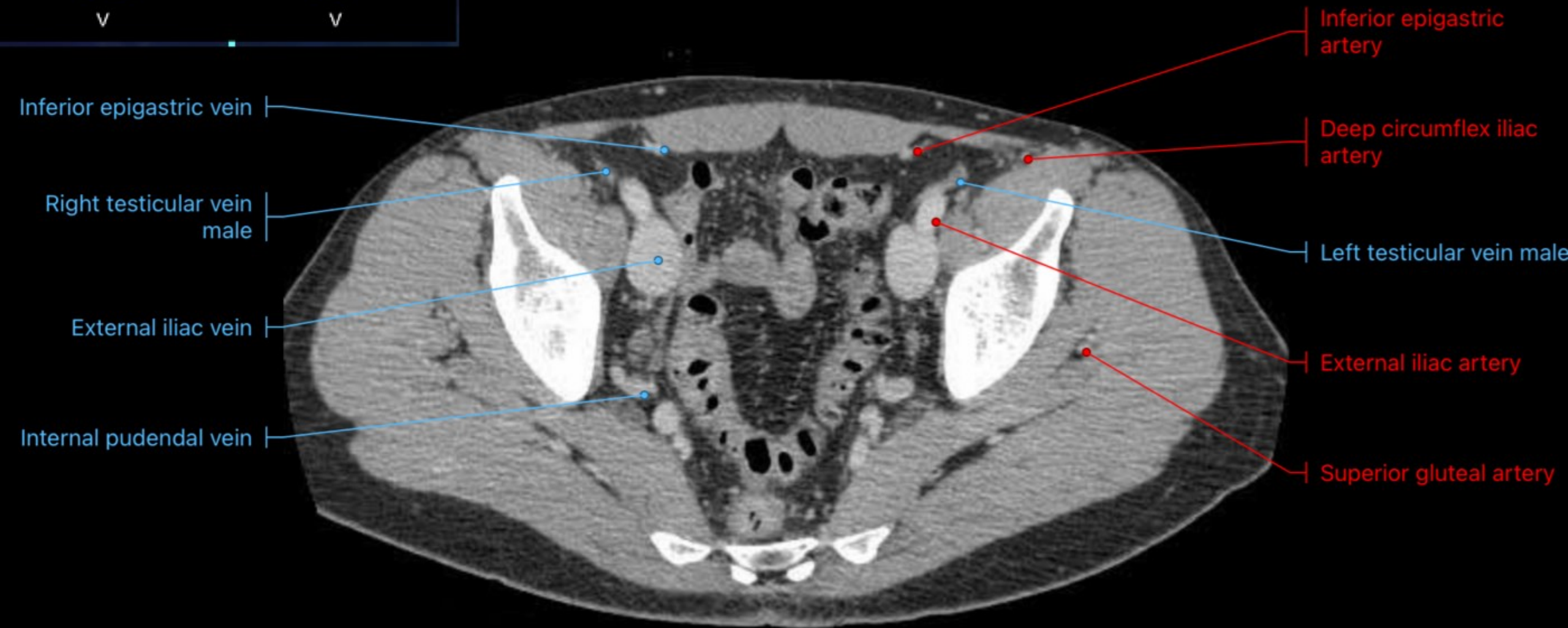
External iliac artery

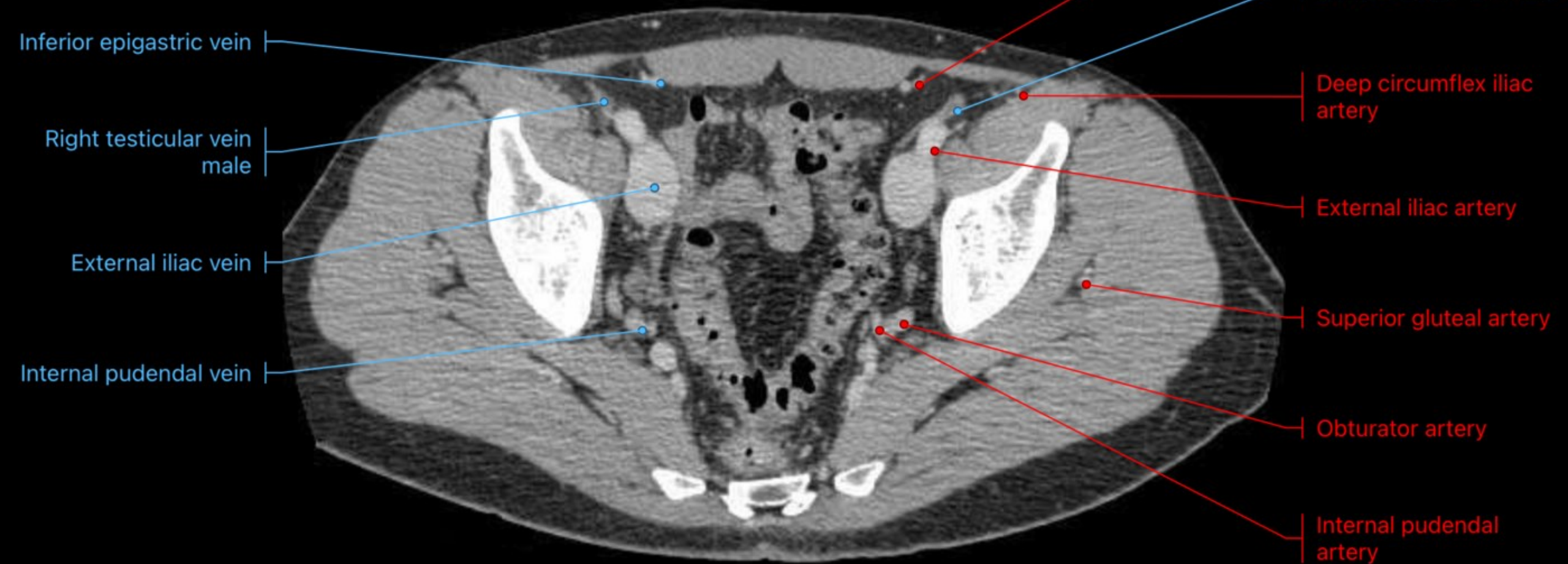
Superior gluteal artery

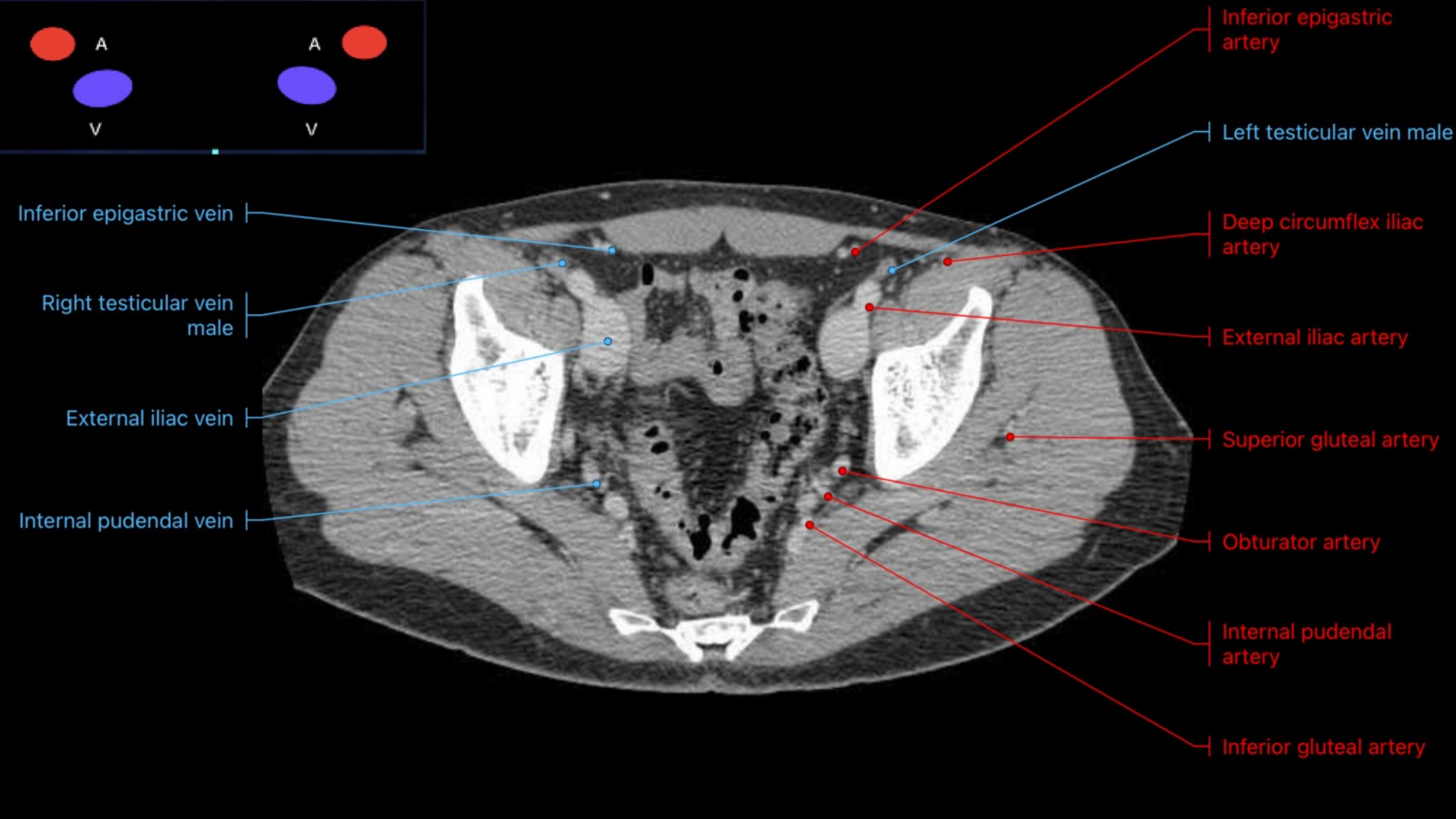


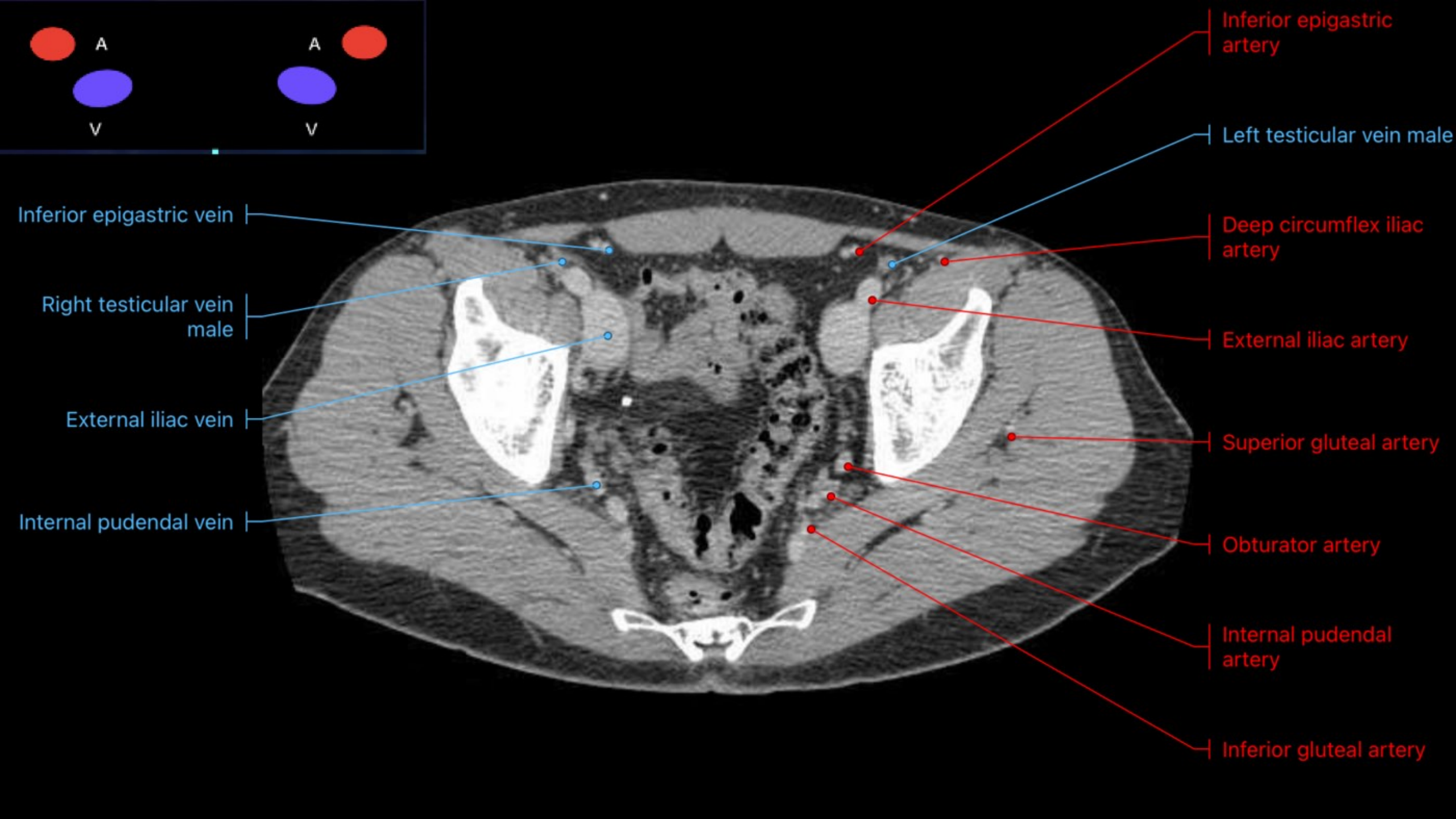


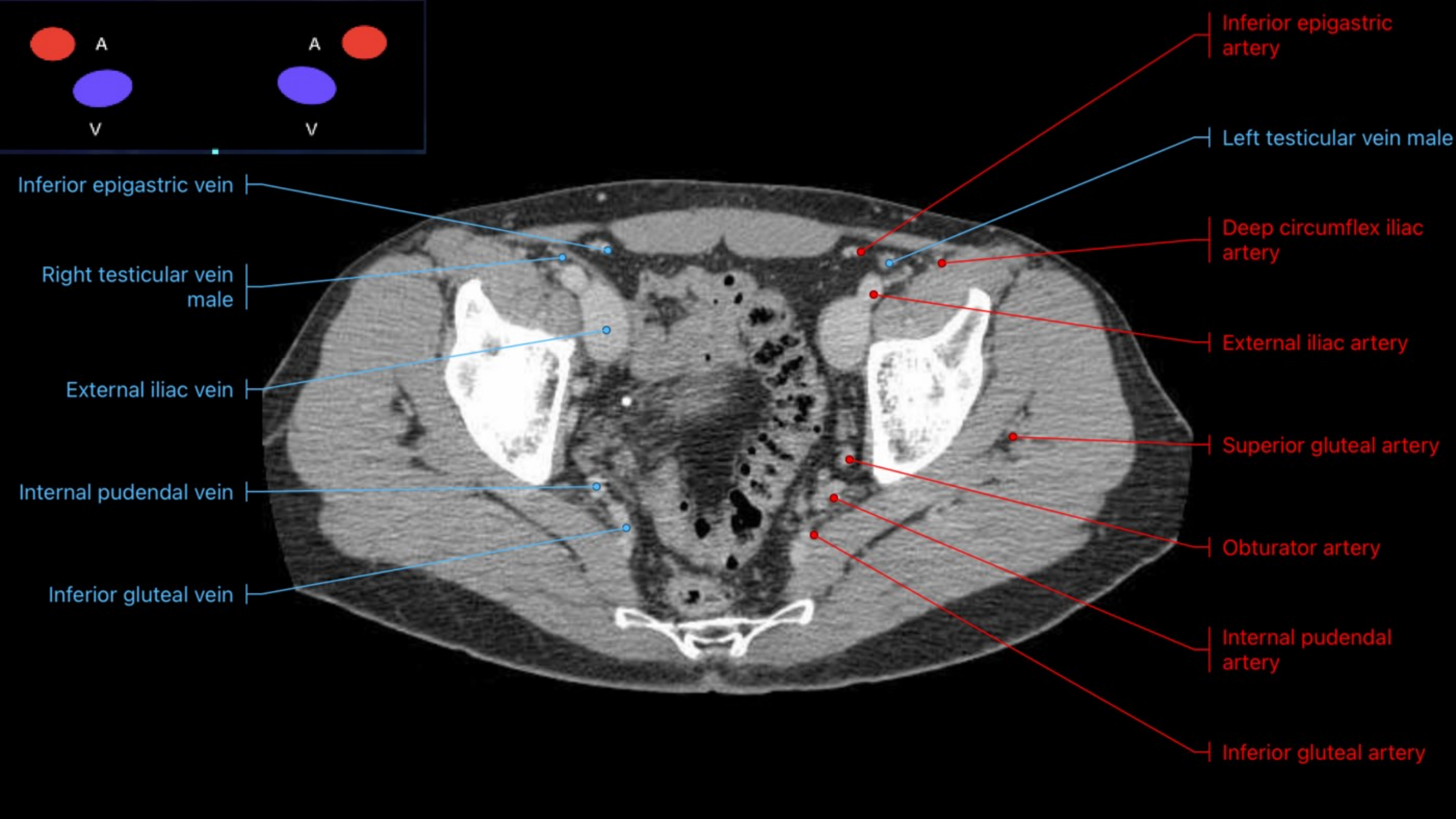


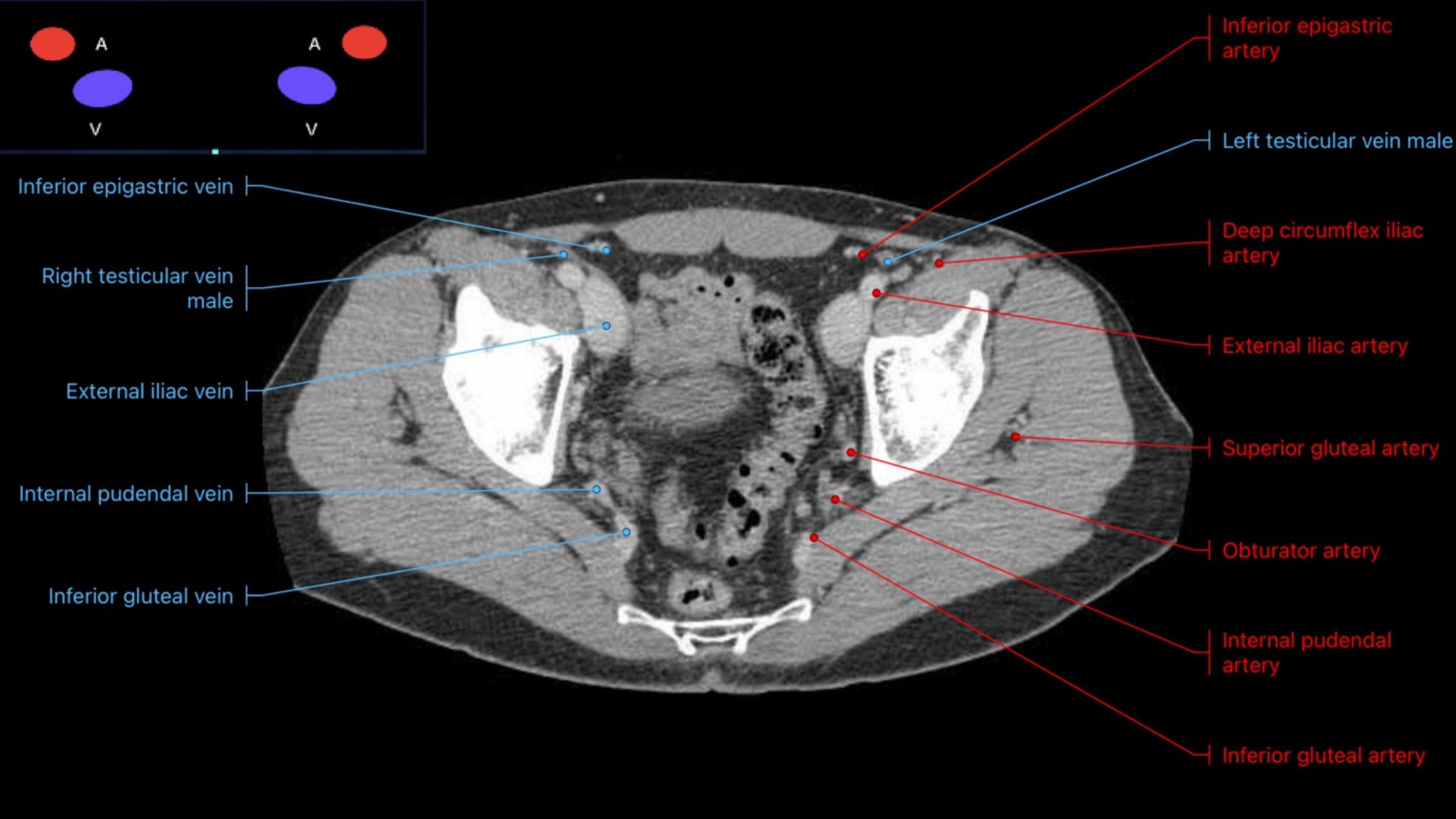


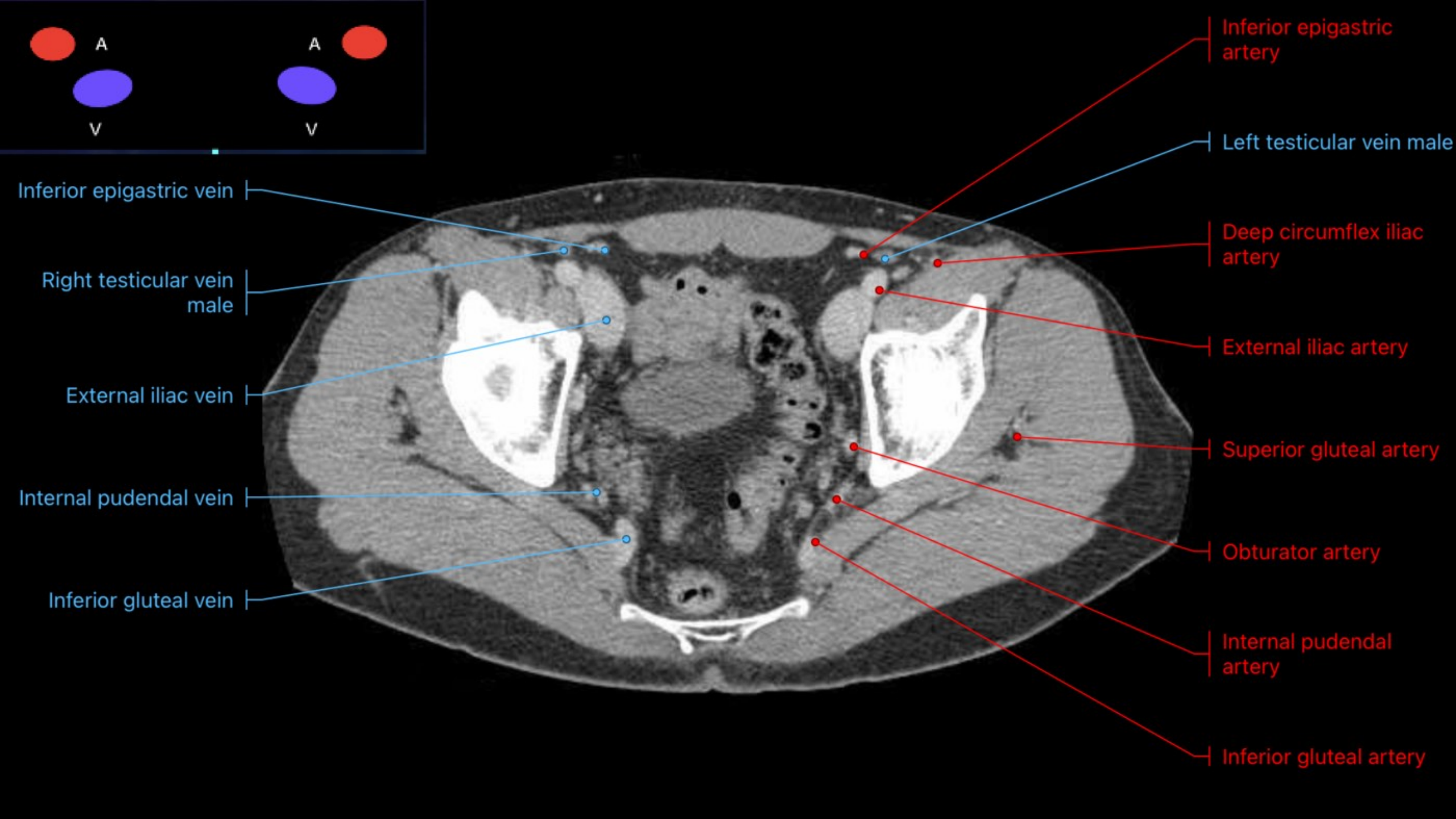














Inferior epigastric vein

Right testicular vein male

External iliac vein

Internal pudendal vein

Inferior gluteal vein

Inferior epigastric artery

Left testicular vein male

Deep circumflex iliac artery

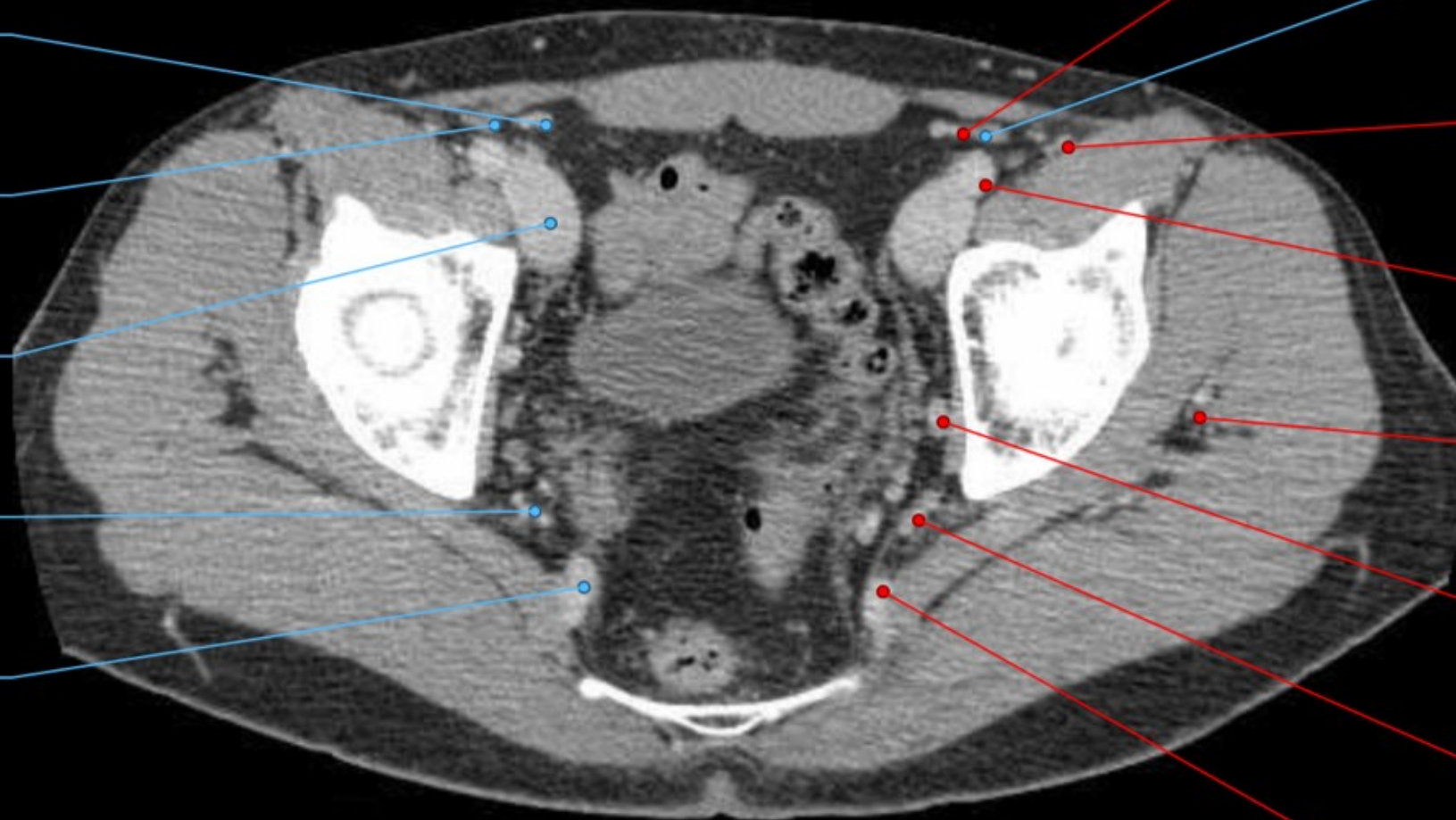
External iliac artery

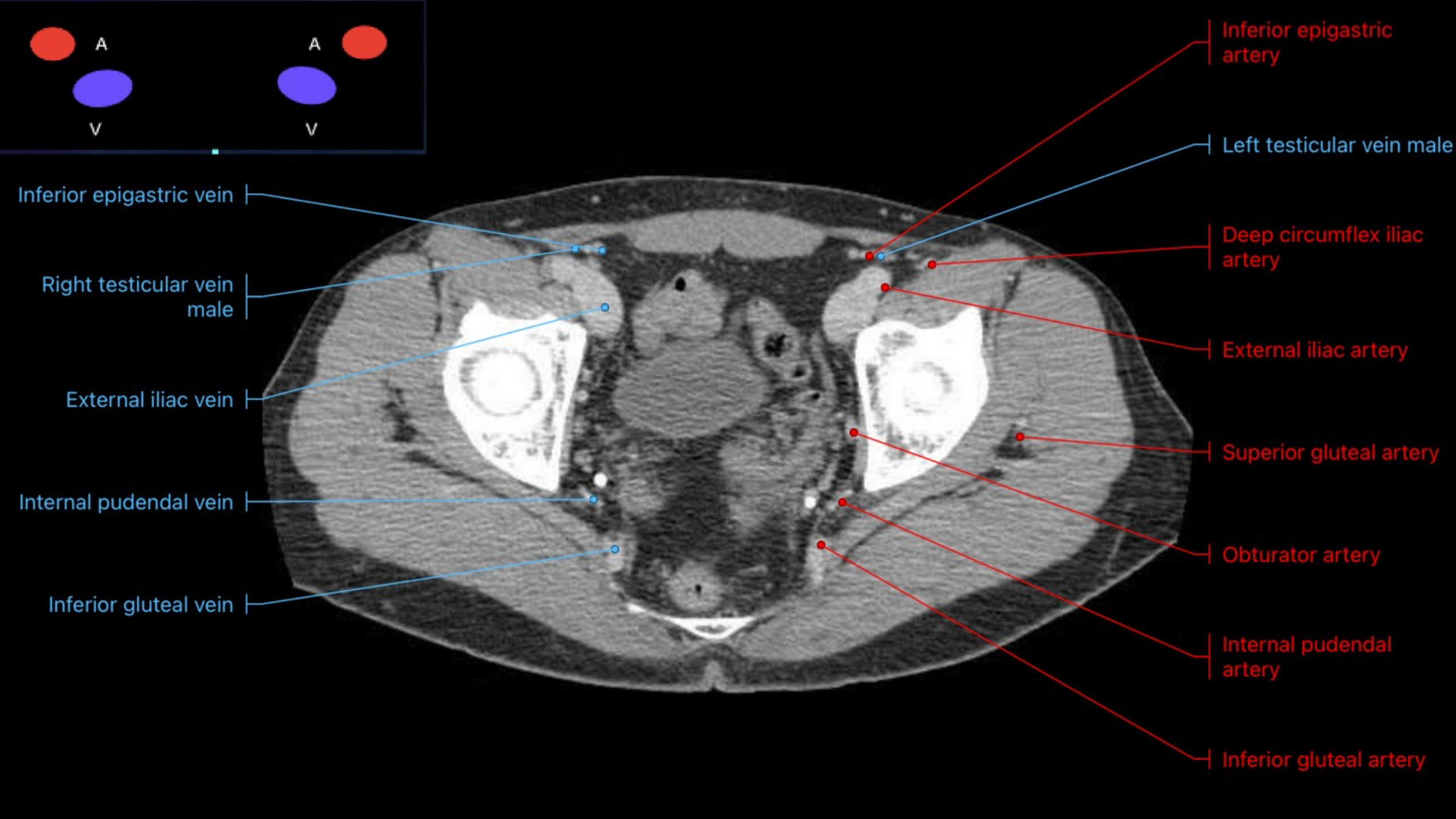
Superior gluteal artery

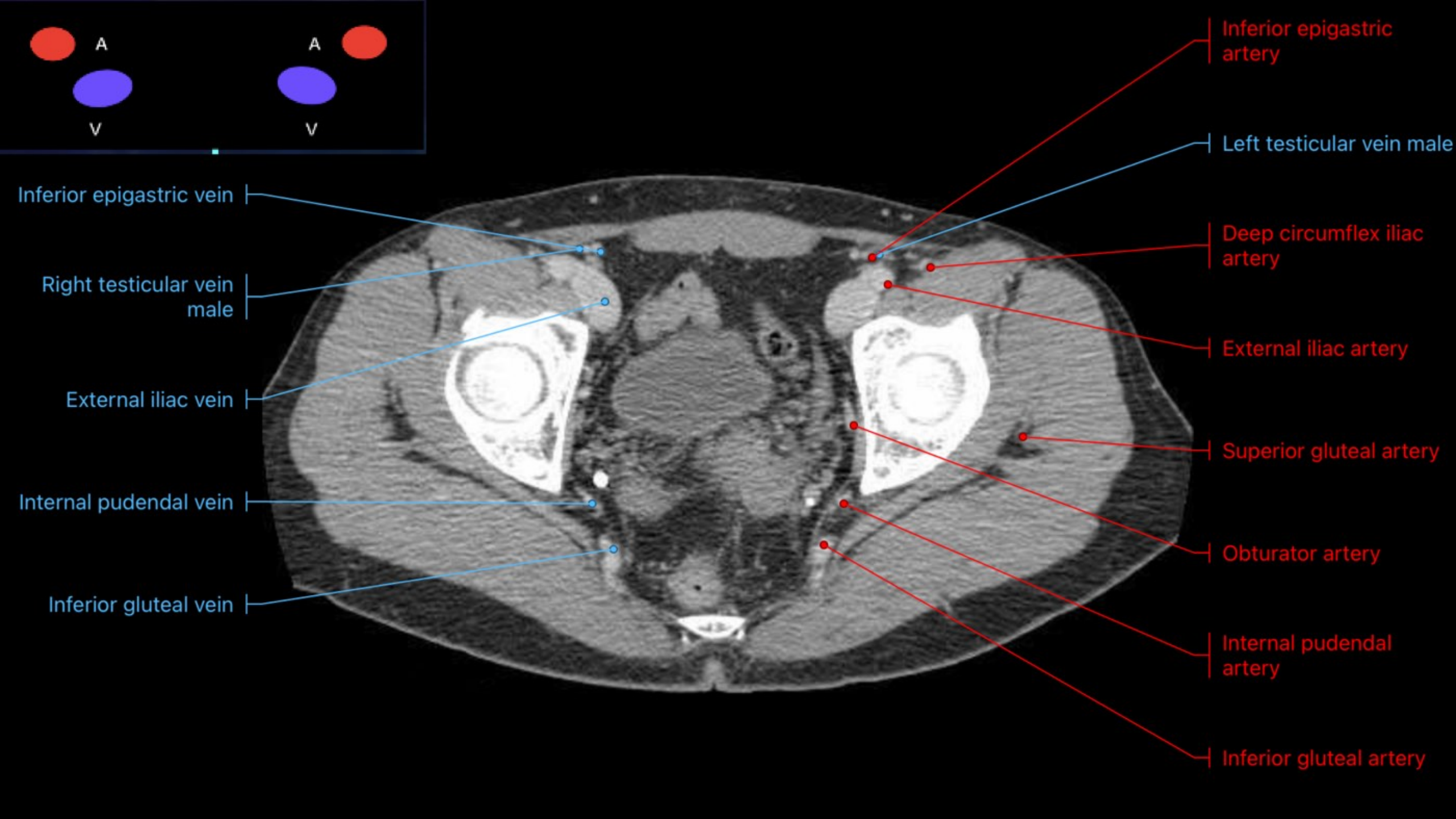
Obturator artery

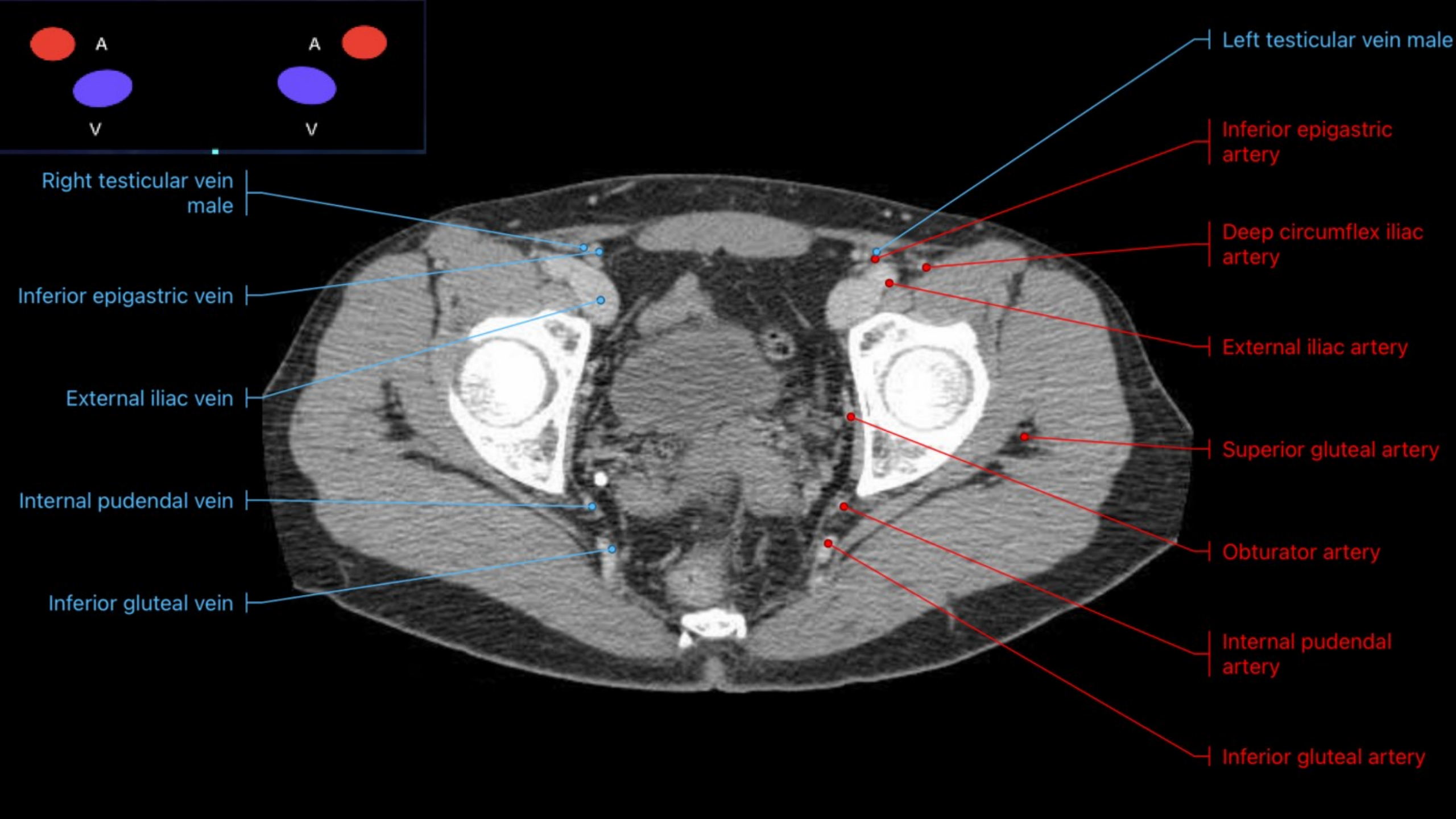
Internal pudendal artery

Inferior gluteal artery











Right testicular vein
male

Inferior epigastric vein

External iliac vein

Internal pudendal vein

Inferior gluteal vein

Left testicular vein male

Inferior epigastric
artery

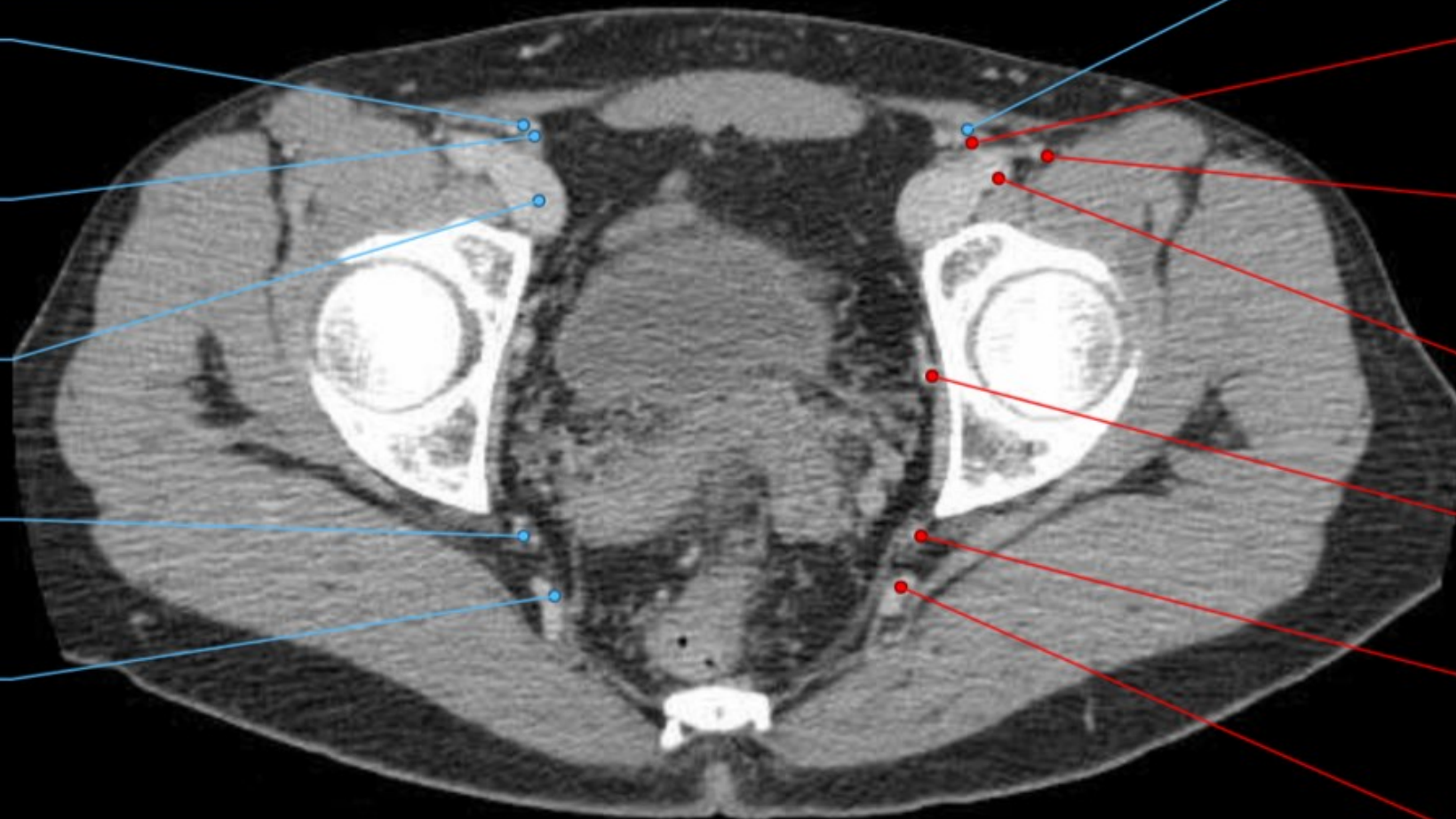
Deep circumflex iliac
artery

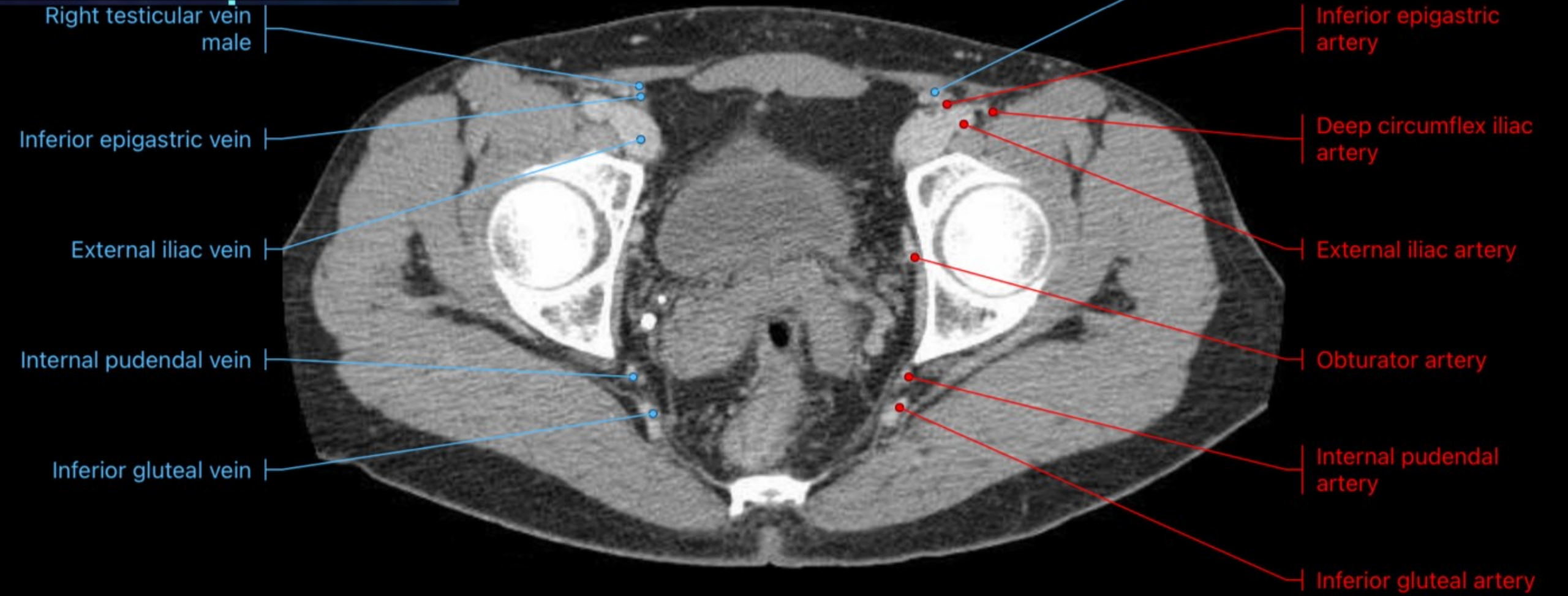
External iliac artery

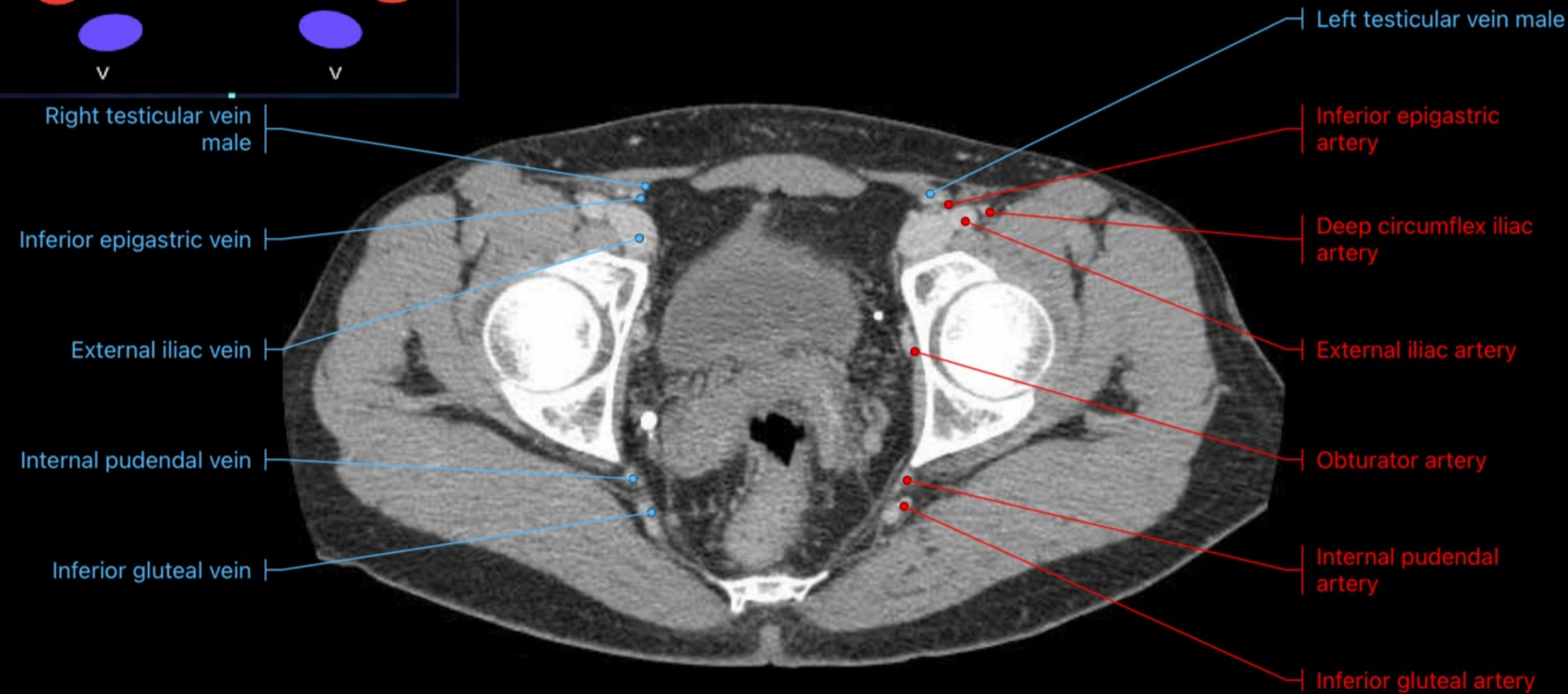
Obturator artery

Internal pudendal
artery

Inferior gluteal artery









Right testicular vein male

Inferior epigastric vein

External iliac vein

Internal pudendal vein

Inferior gluteal vein

Left testicular vein male

Inferior epigastric artery

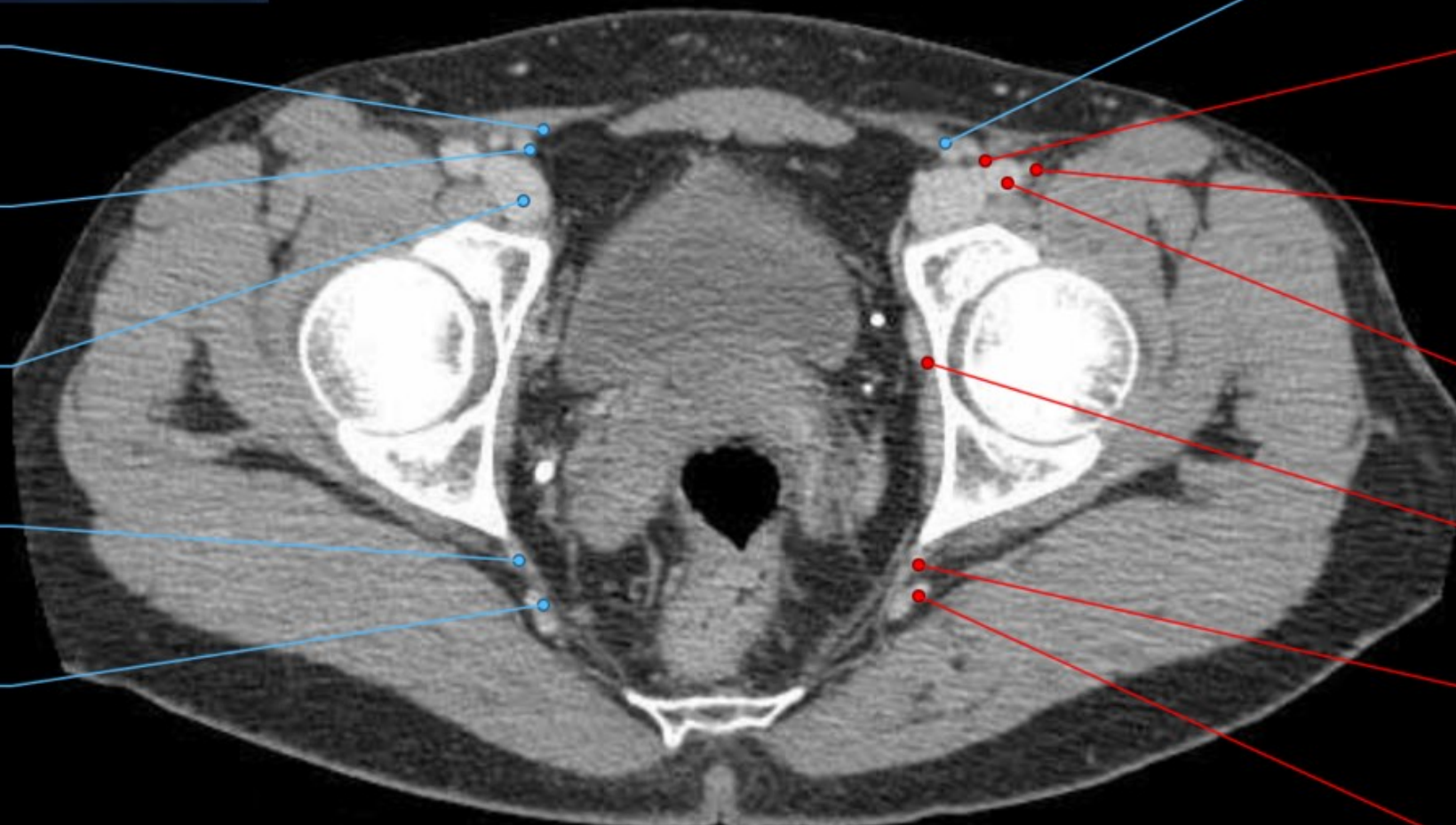
Deep circumflex iliac artery

External iliac artery

Obturator artery

Internal pudendal artery

Inferior gluteal artery



A

V

V

A

Right testicular vein male

Inferior epigastric vein

External iliac vein

Internal pudendal vein

Inferior gluteal vein

Left testicular vein male

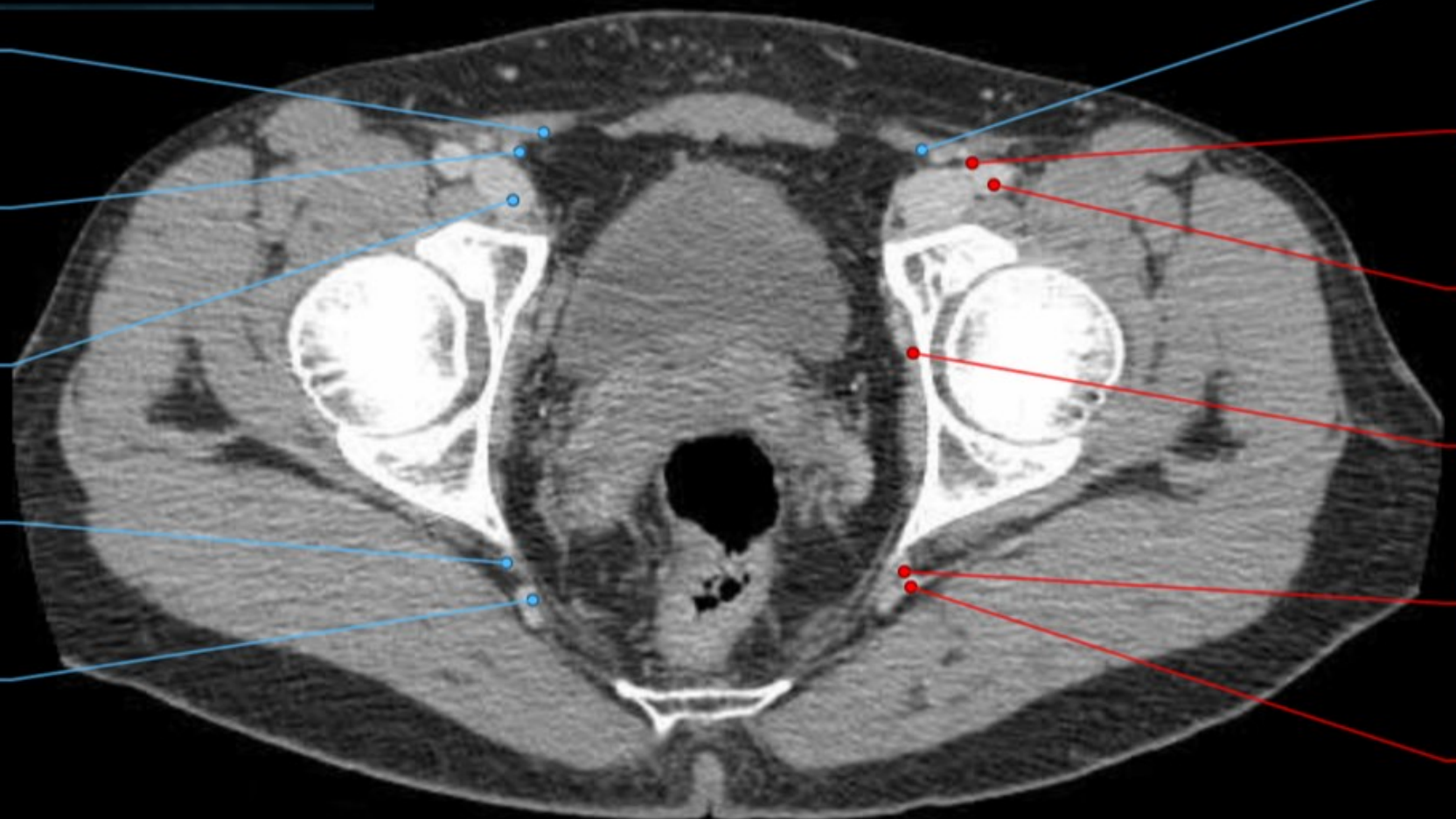
Inferior epigastric artery

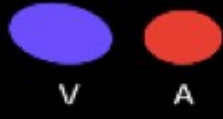
External iliac artery

Obturator artery

Internal pudendal artery

Inferior gluteal artery





Right testicular vein male

Inferior epigastric vein

External iliac vein

Internal pudendal vein

Inferior gluteal vein

Left testicular vein male

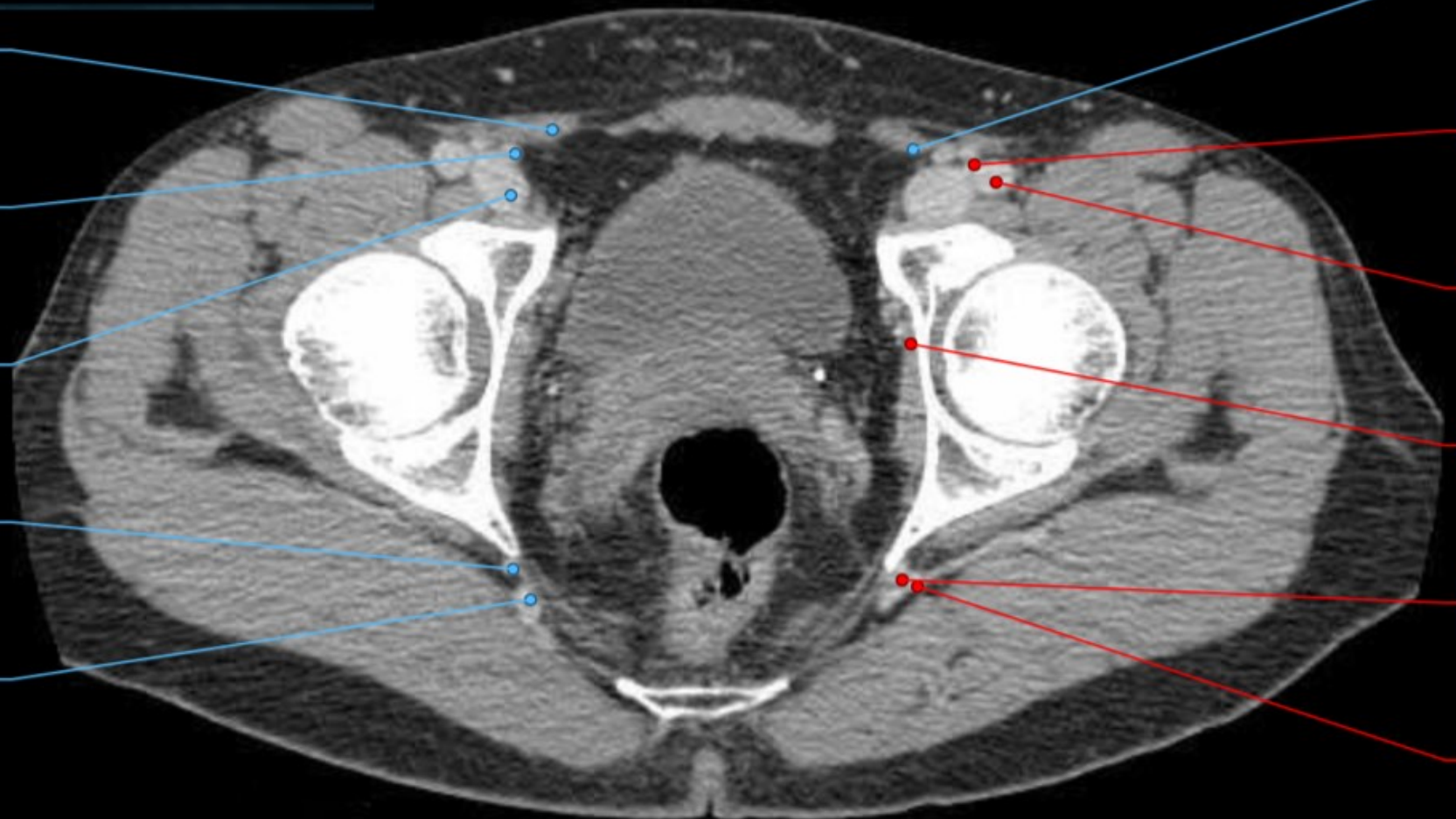
Inferior epigastric artery

External iliac artery

Obturator artery

Internal pudendal artery

Inferior gluteal artery





Right testicular vein
male

External iliac vein

Internal pudendal vein

Inferior gluteal vein

Left testicular vein male

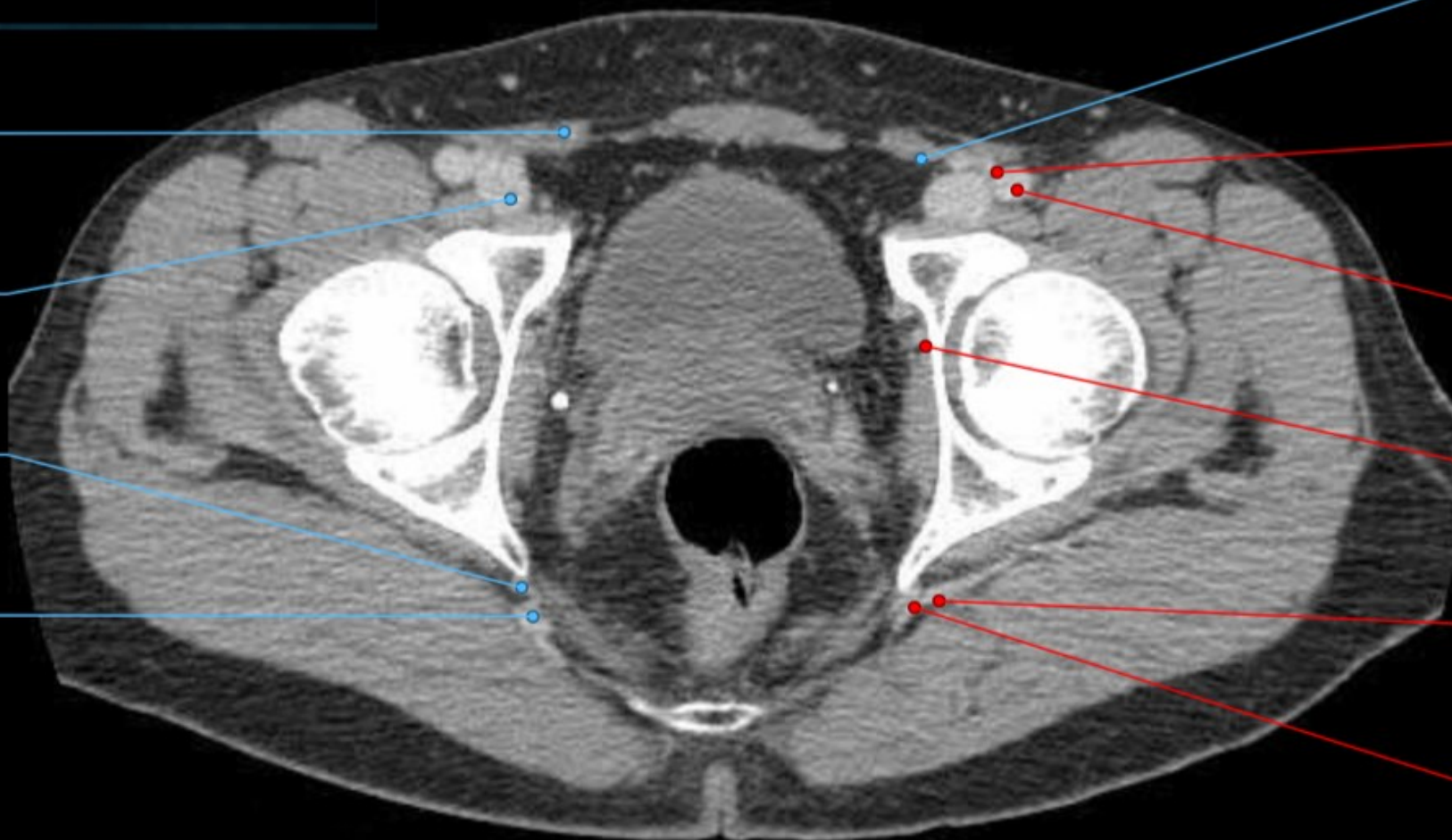
Inferior epigastric
artery

External iliac artery

Obturator artery

Inferior gluteal artery

Internal pudendal
artery





Right testicular vein
male

External iliac vein

Internal pudendal vein

Inferior gluteal vein

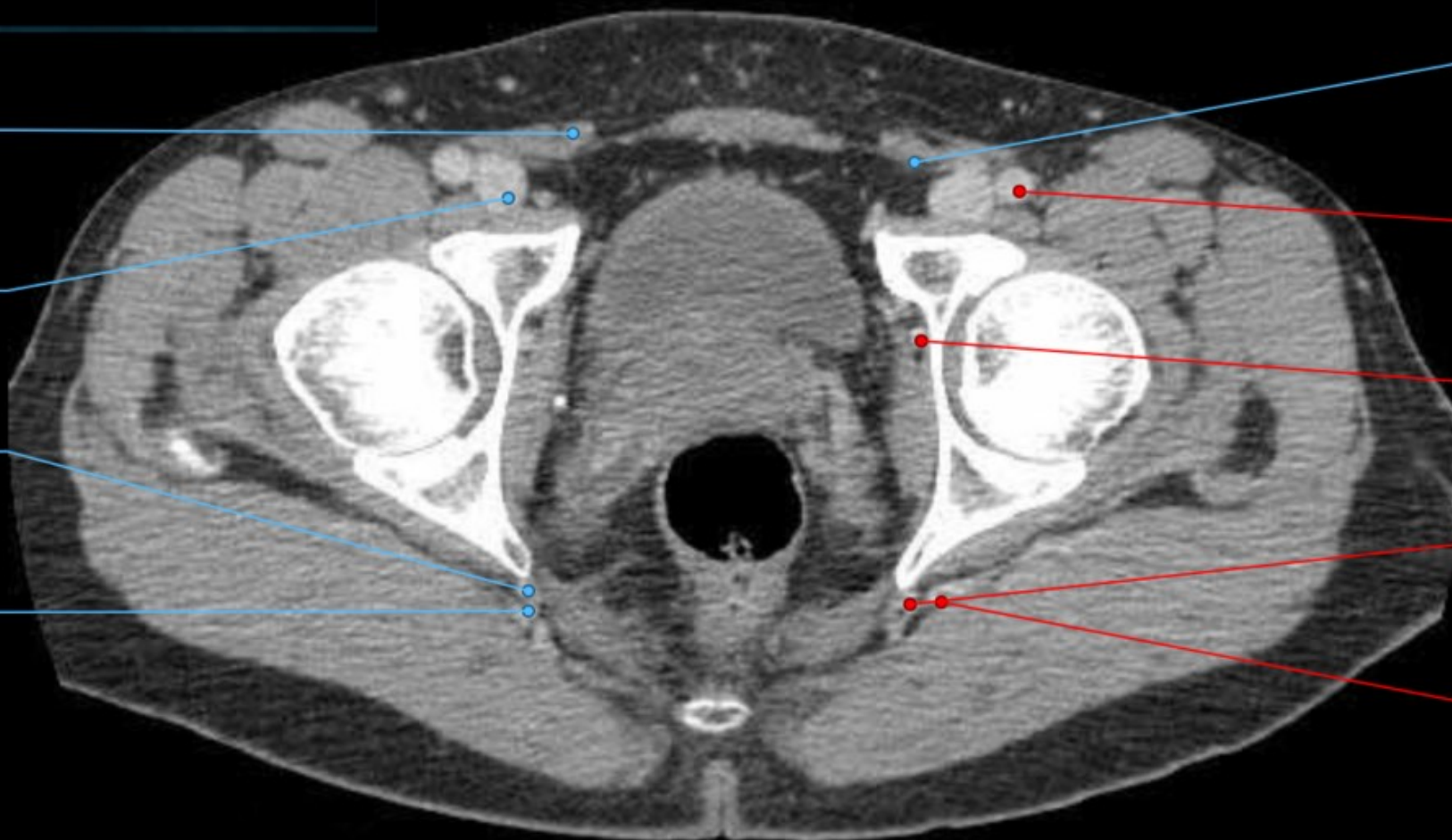
Left testicular vein male

External iliac artery

Obturator artery

Internal pudendal
artery

Inferior gluteal artery





Right testicular vein
male

External iliac vein

Internal pudendal vein

Inferior gluteal vein

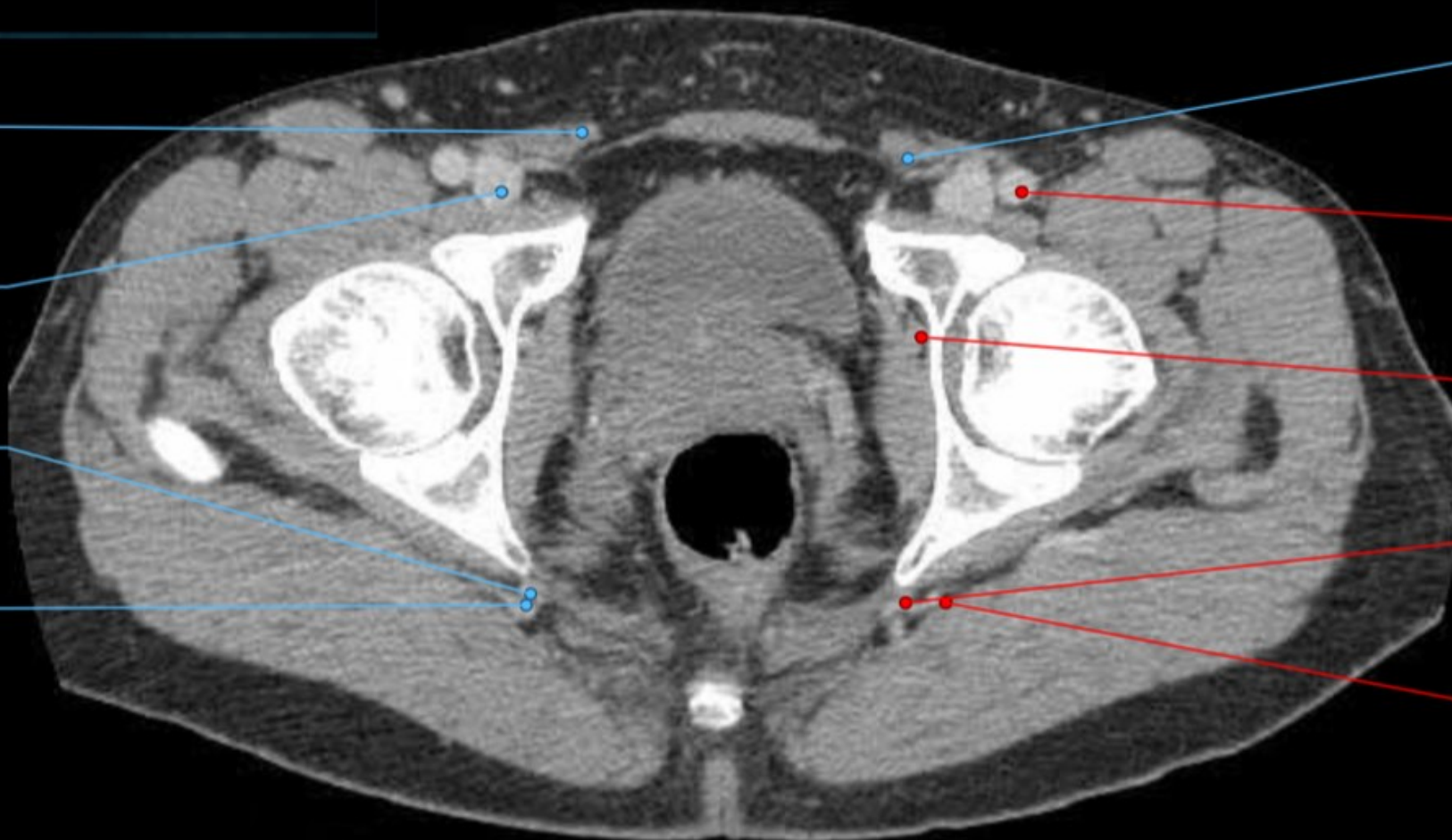
Left testicular vein male

External iliac artery

Obturator artery

Internal pudendal
artery

Inferior gluteal artery





Right testicular vein
male

External iliac vein

Internal pudendal vein

Inferior gluteal vein

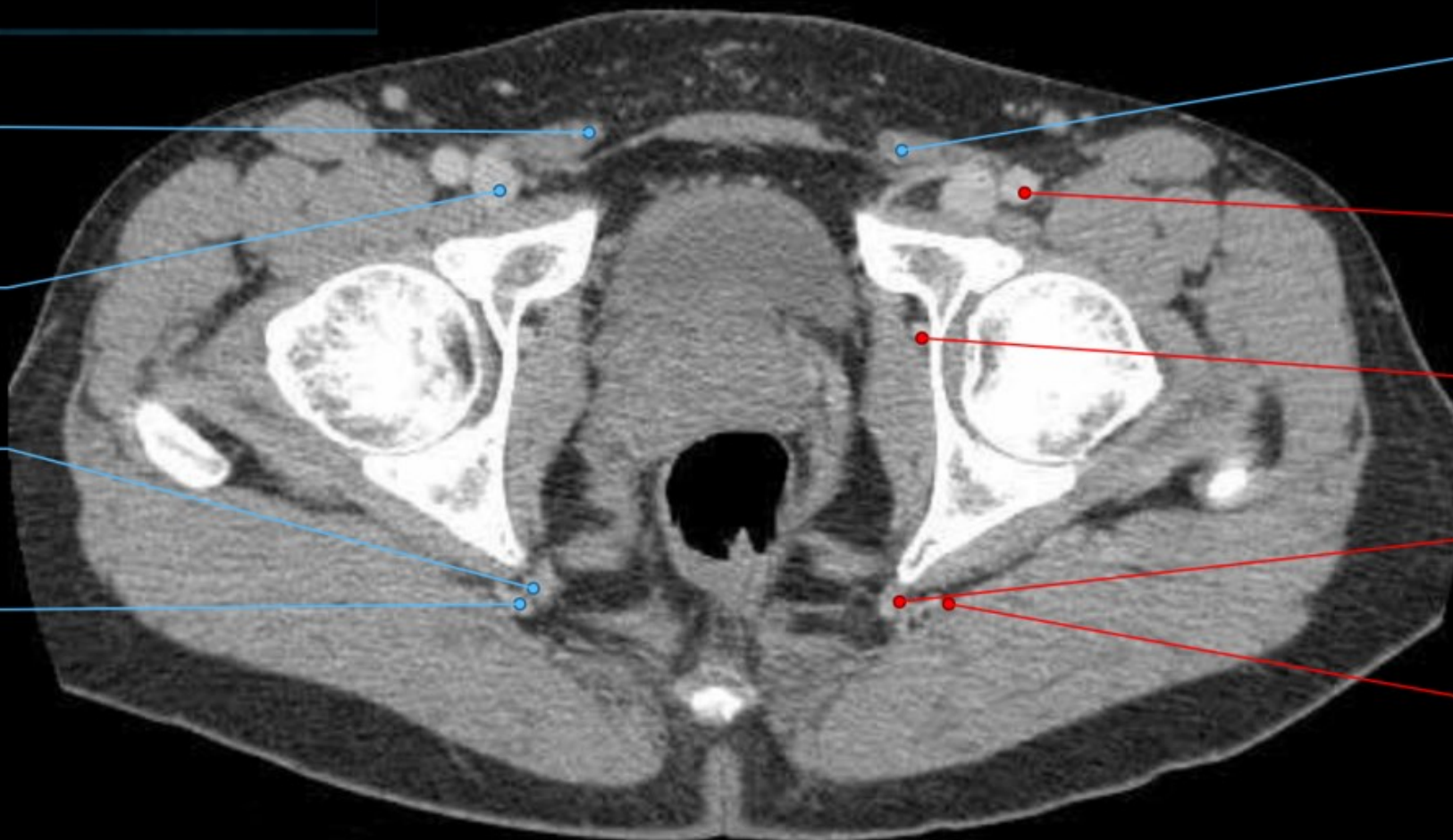
Left testicular vein male

External iliac artery

Obturator artery

Internal pudendal
artery

Inferior gluteal artery





Right testicular vein
male

External iliac vein

Internal pudendal vein

Inferior gluteal vein

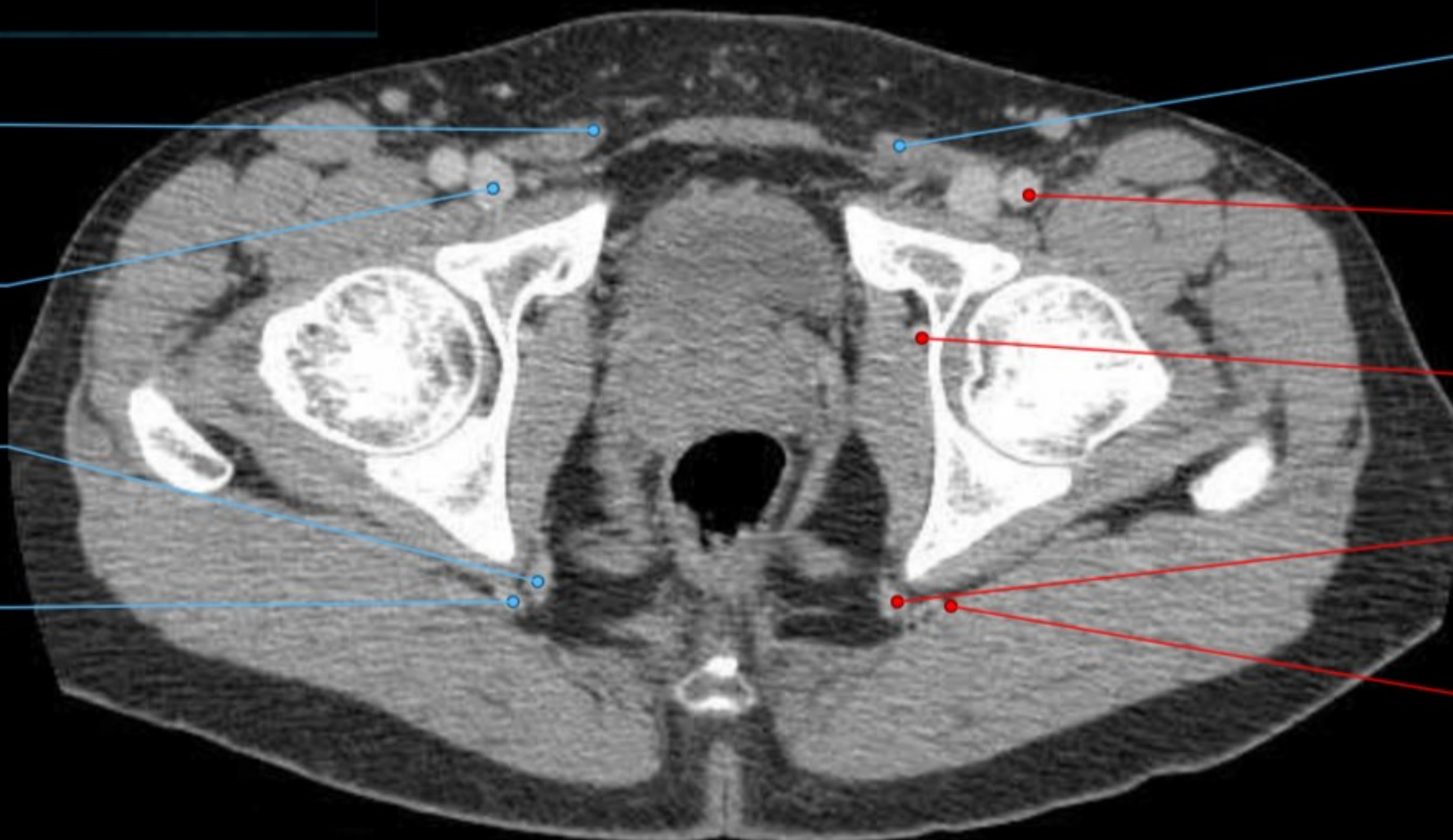
Left testicular vein male

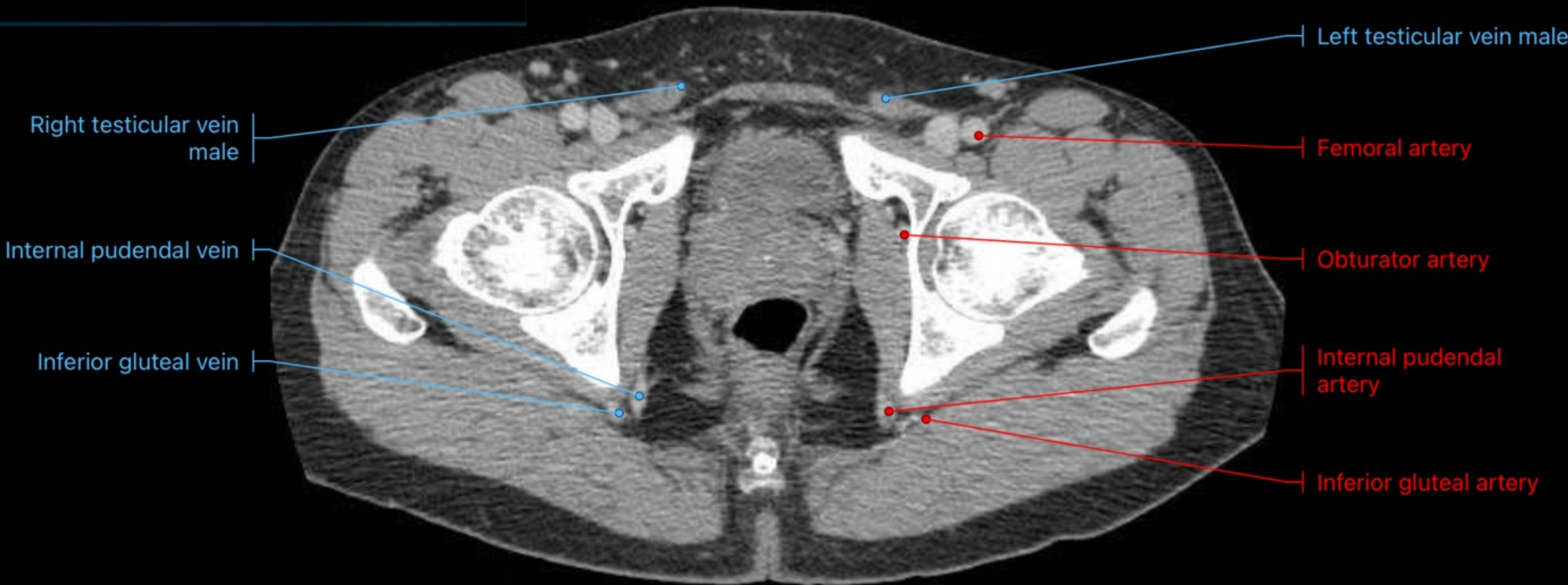
External iliac artery

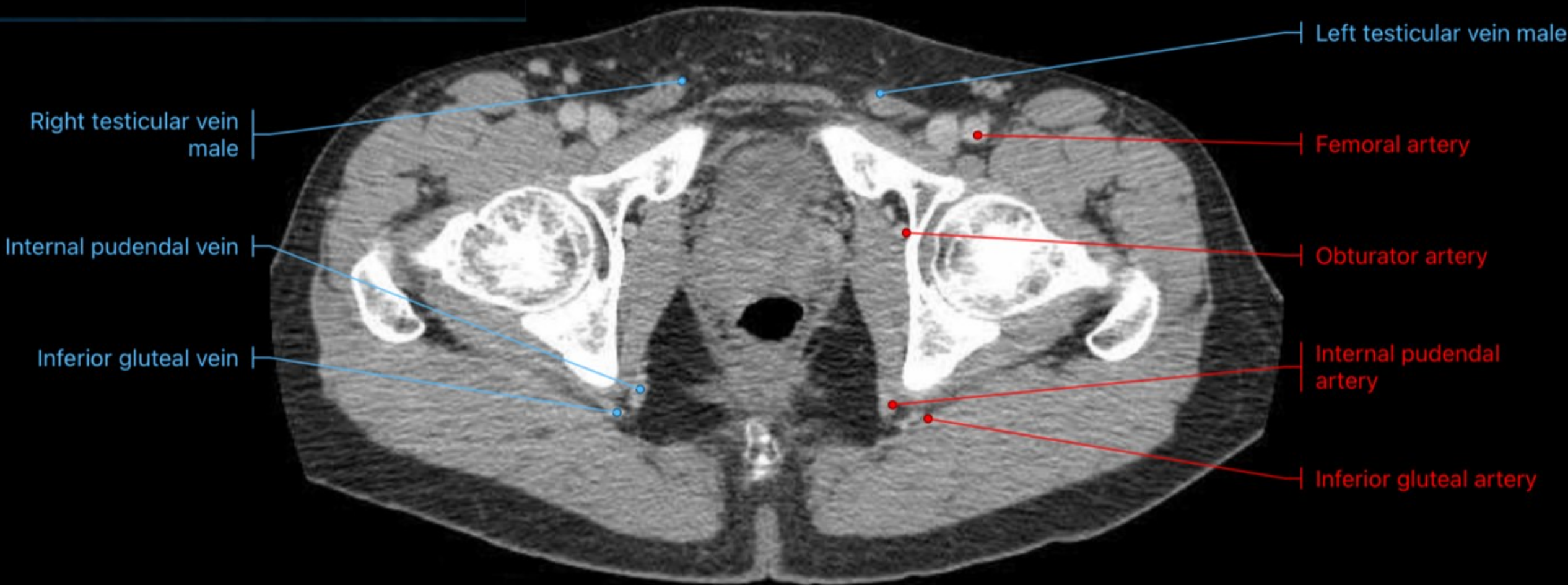
Obturator artery

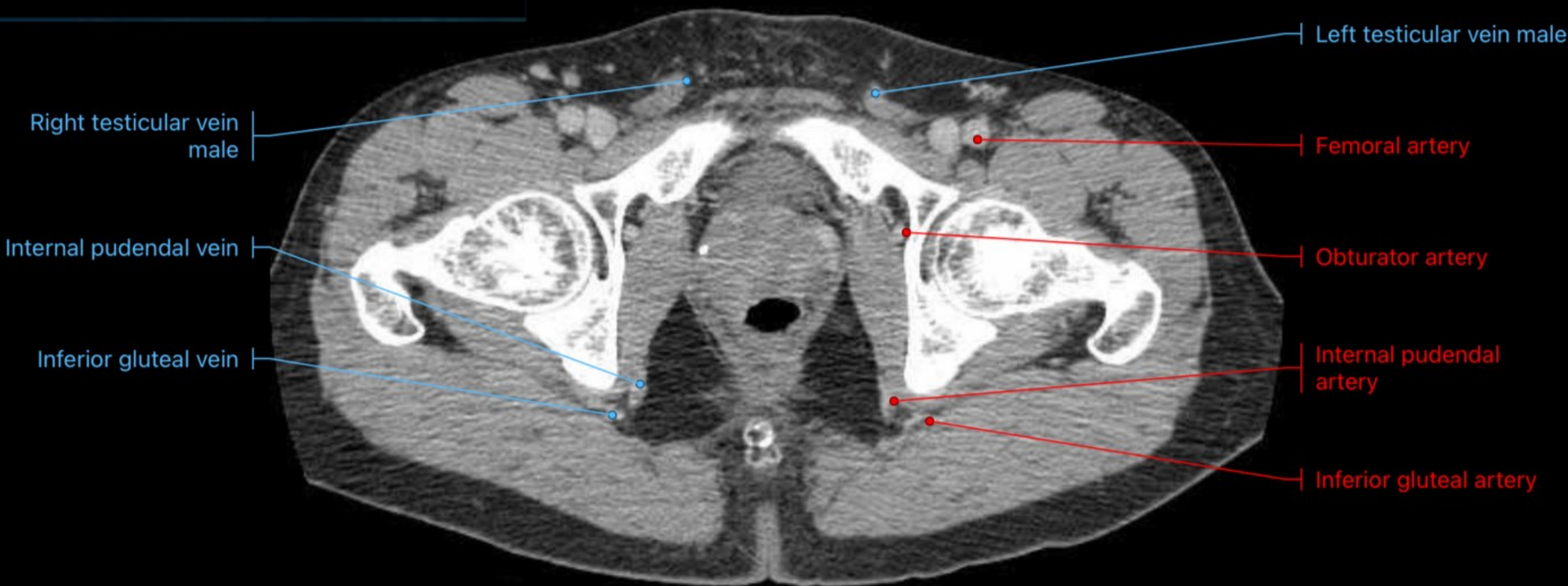
Internal pudendal
artery

Inferior gluteal artery











Right testicular vein
male

Left testicular vein male

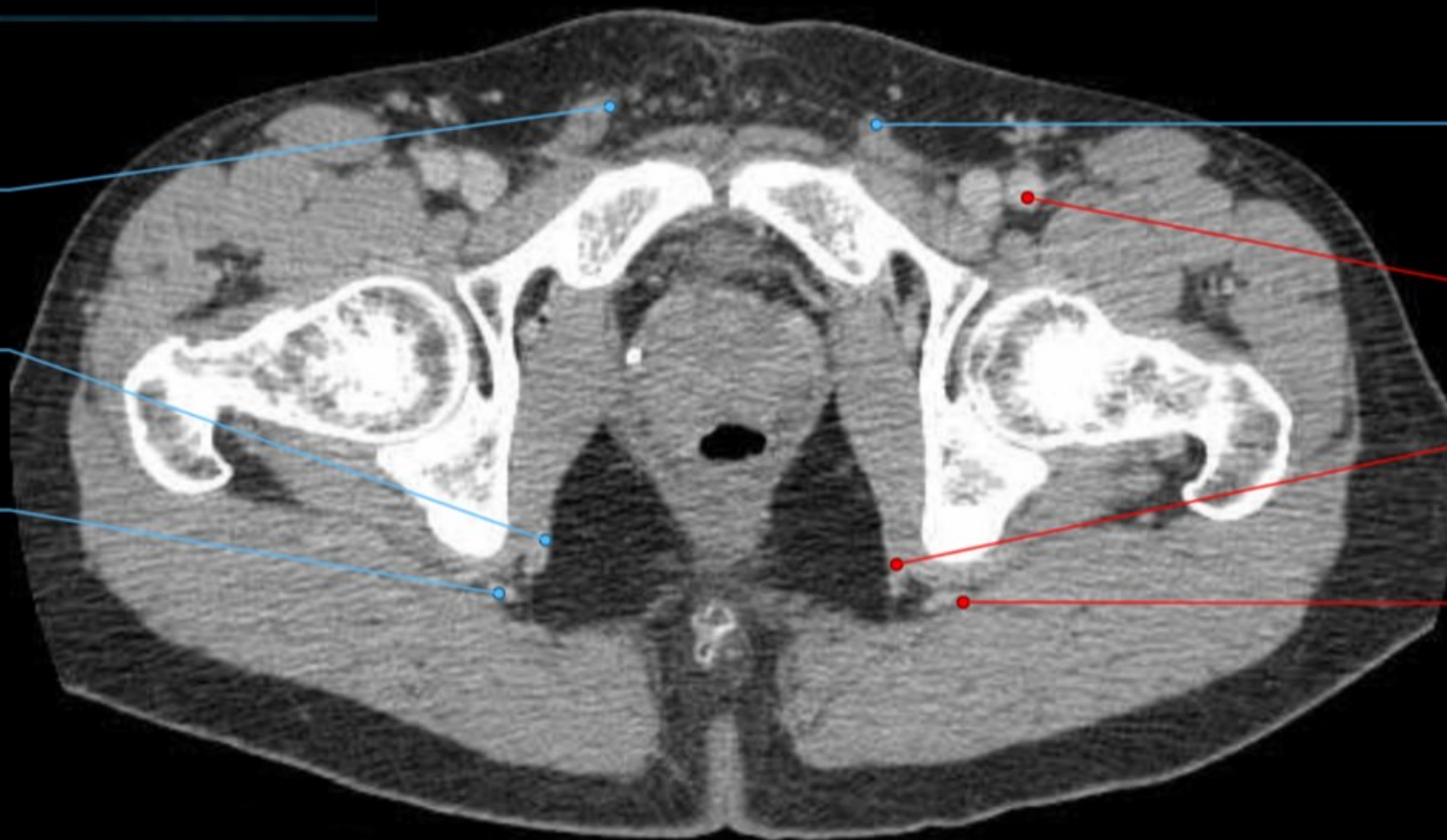
Femoral artery

Internal pudendal
artery

Inferior gluteal artery

Internal pudendal vein

Inferior gluteal vein





Right testicular vein
male

Left testicular vein male

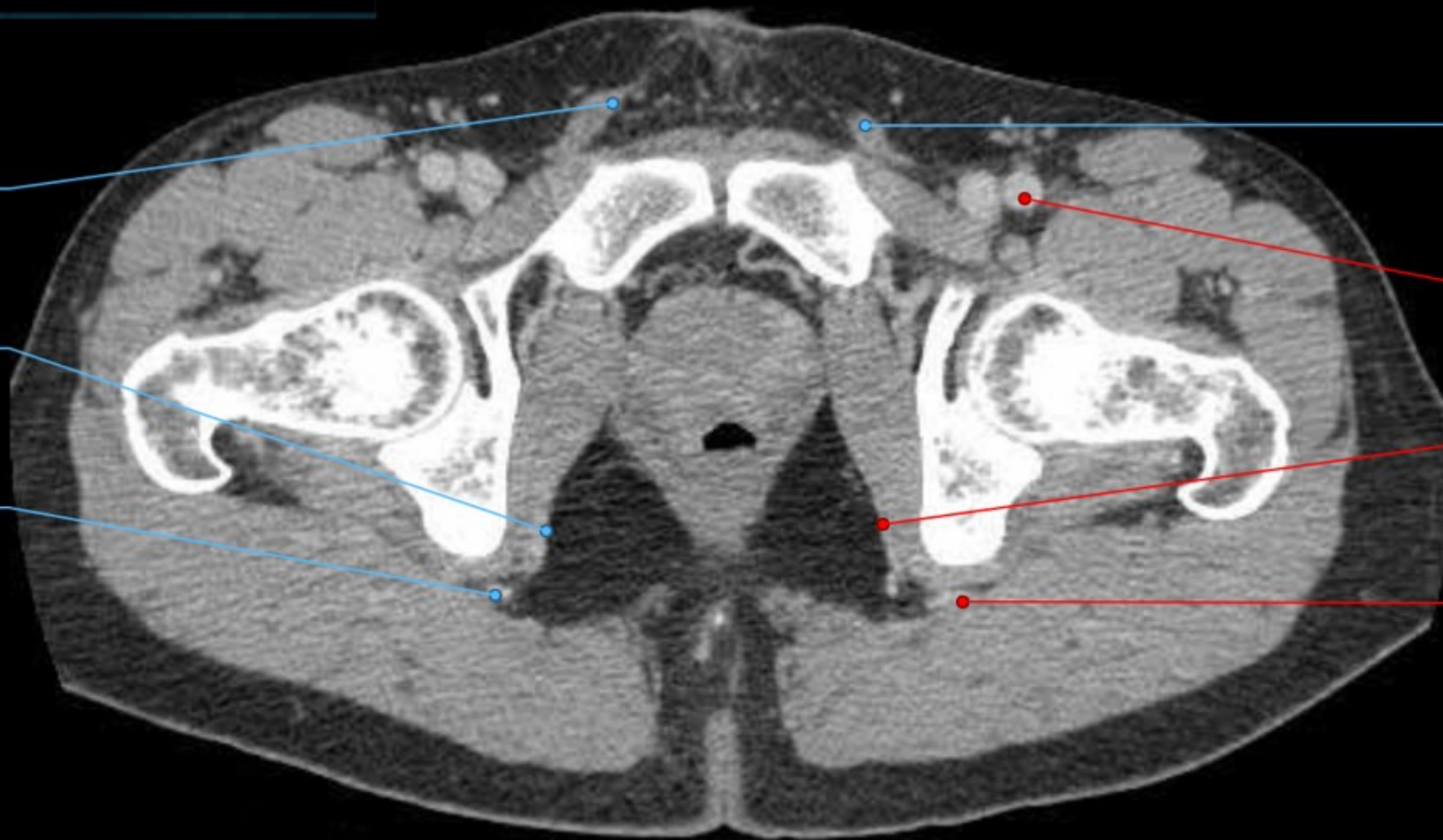
Femoral artery

Internal pudendal
artery

Inferior gluteal artery

Internal pudendal vein

Inferior gluteal vein





Right testicular vein
male

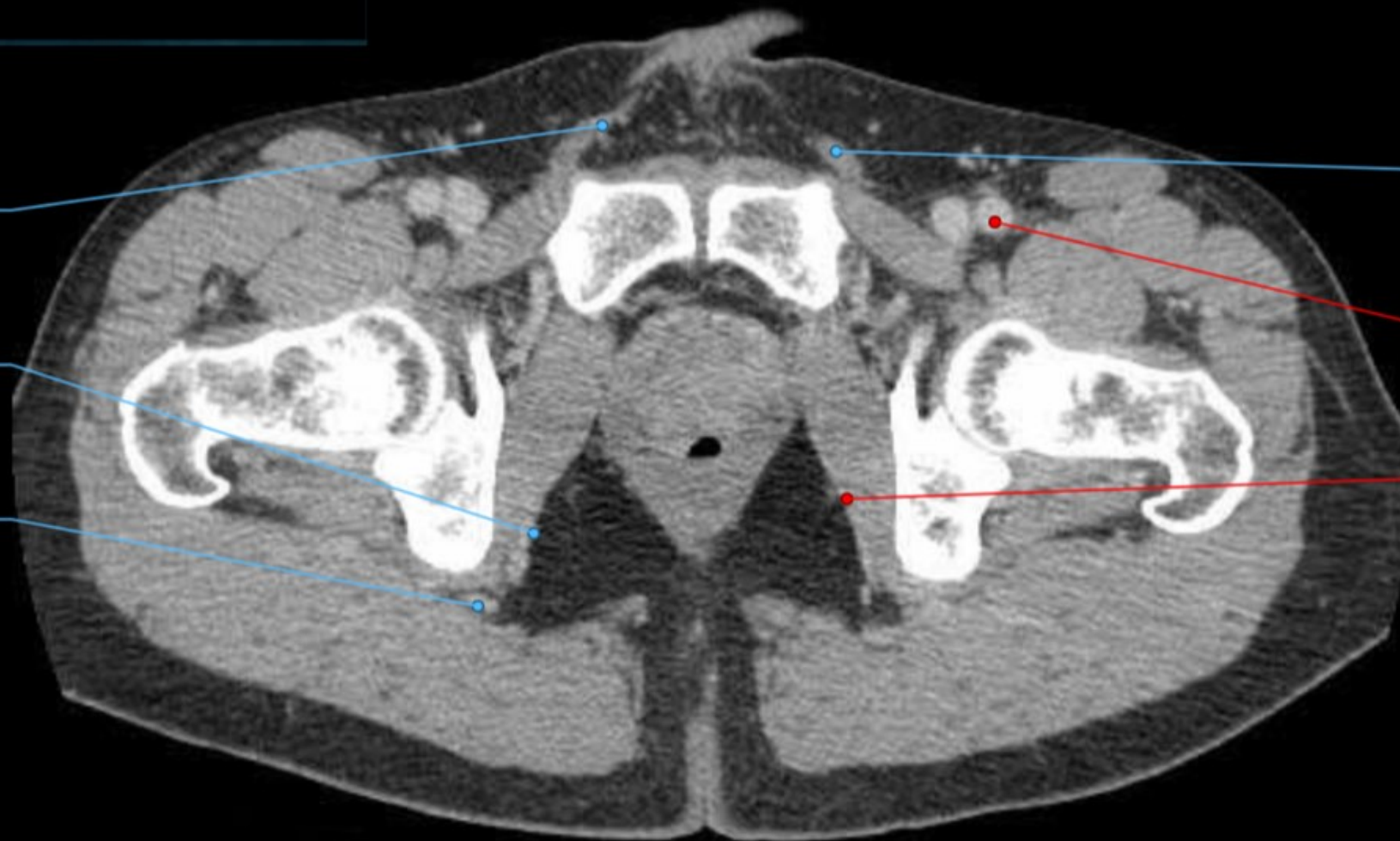
Left testicular vein male

Internal pudendal vein

Femoral artery

Inferior gluteal vein

Internal pudendal
artery





Right testicular vein male

Left testicular vein male

Femoral artery

Internal pudendal vein

Inferior gluteal vein





Right testicular vein male

Left testicular vein male

Femoral artery

Internal pudendal vein

Inferior gluteal vein





Right testicular vein
male

Left testicular vein male

Femoral artery

Internal pudendal vein





Right testicular vein male

Left testicular vein male

Femoral artery

Internal pudendal vein





Right testicular vein male

Left testicular vein male

Femoral artery

Internal pudendal vein





Right testicular vein male

Left testicular vein male

Femoral artery

Internal pudendal vein





Right testicular vein male

Left testicular vein male

Femoral artery

Internal pudendal vein





Right testicular vein
male

Left testicular vein male

Femoral artery

Internal pudendal vein

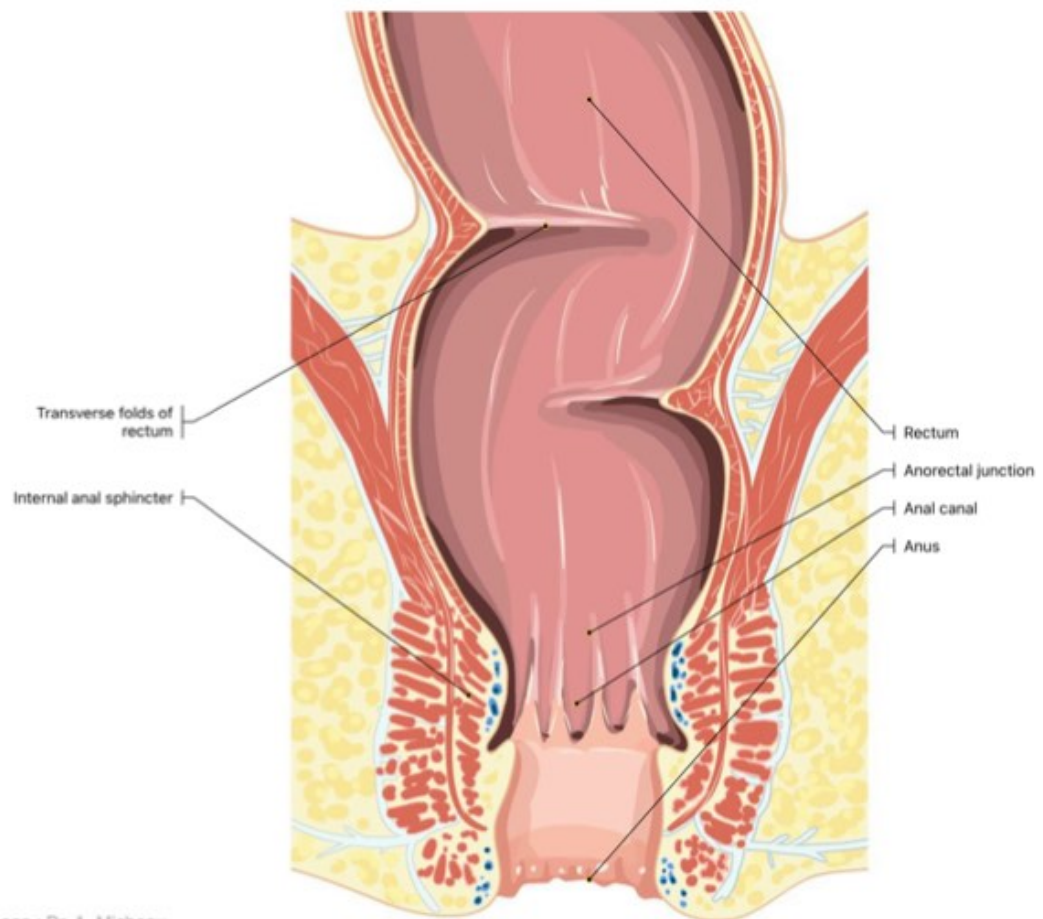
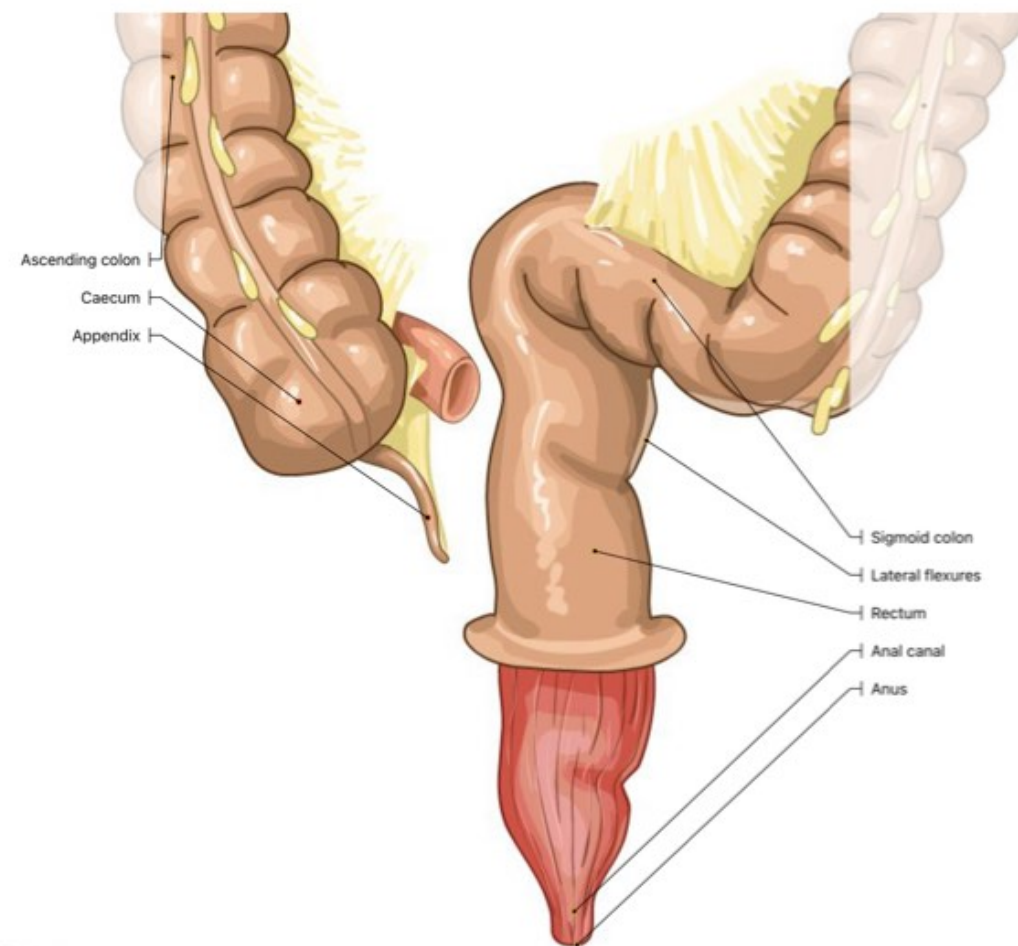




Left testicular vein male

Femoral artery

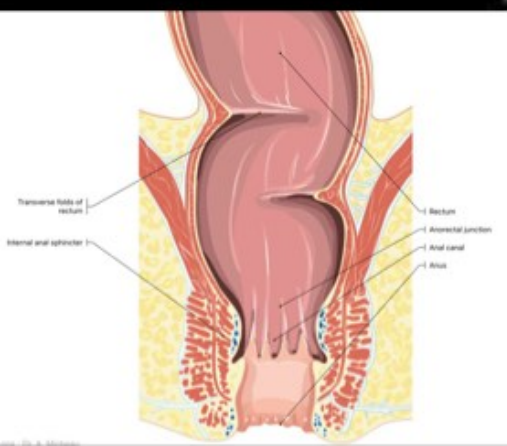
Internal pudendal vein

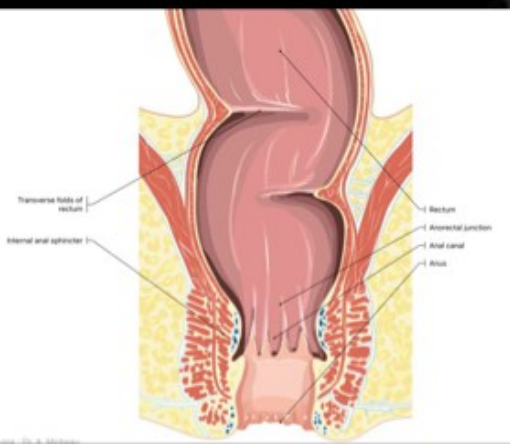


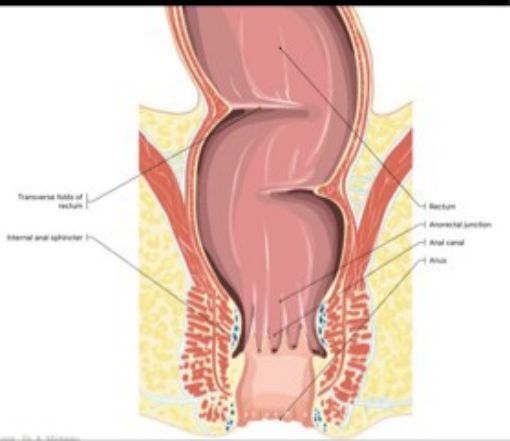


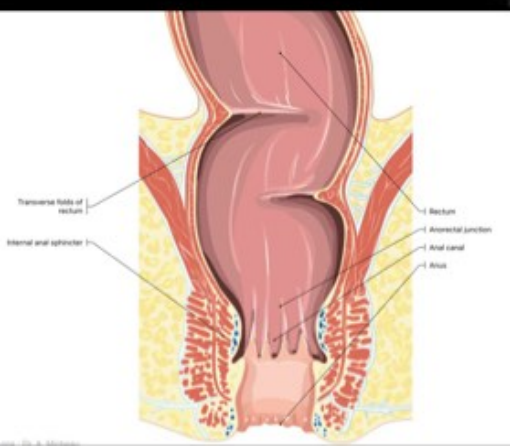
Anal canal

4cm long





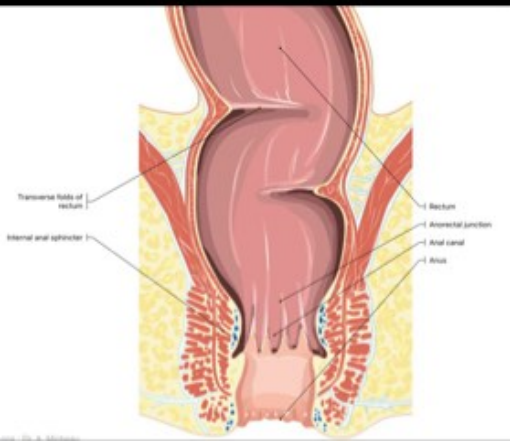






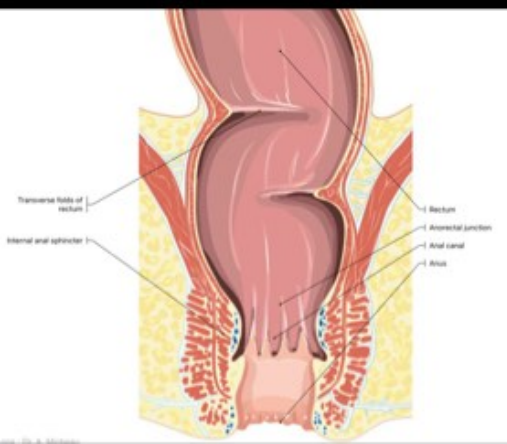
Rectum

Occyx tip till S3
15cm long





Rectum





Rectum

