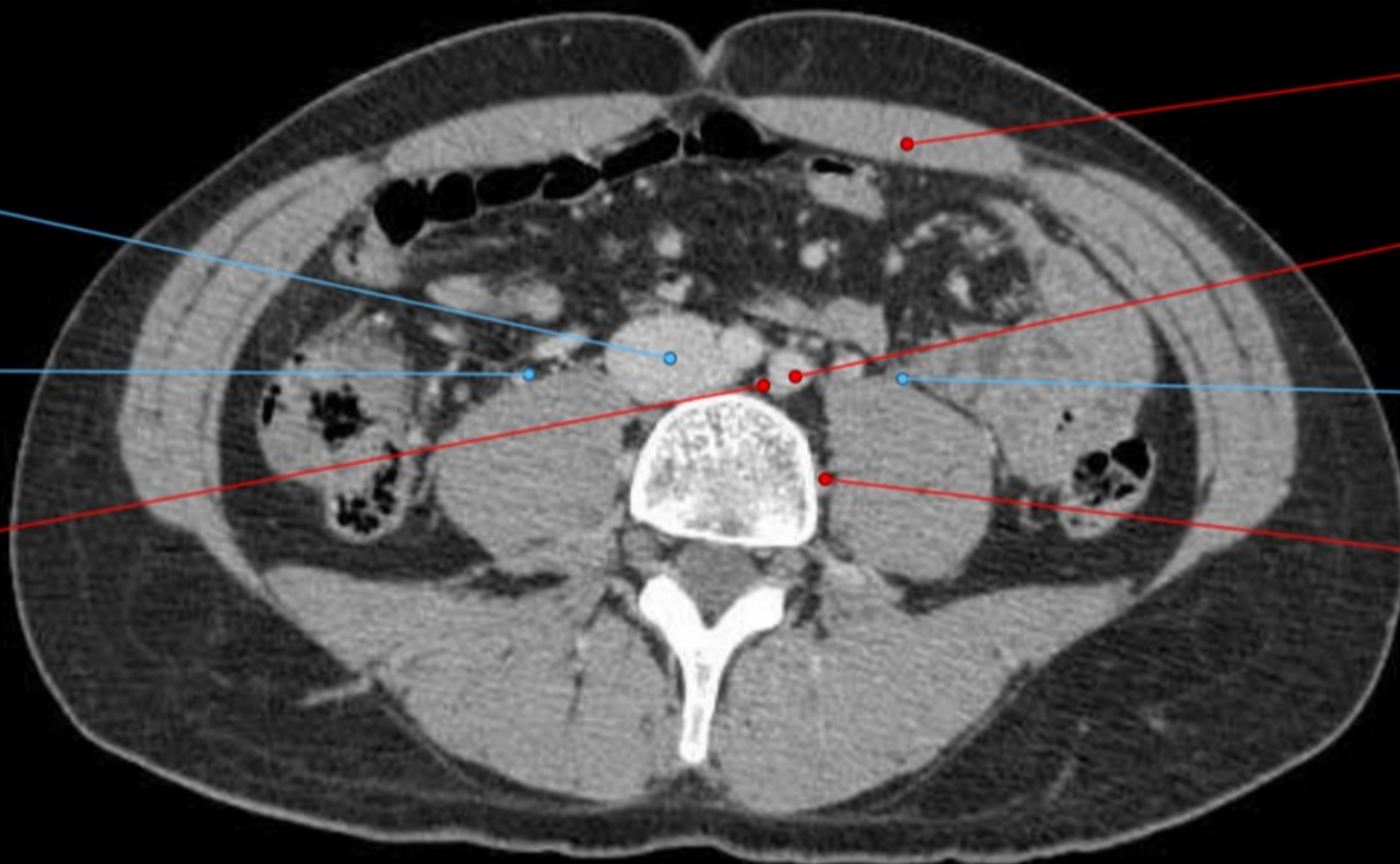


IVC



CIA Rt & Lt



Inferior vena cava

Right testicular vein
male

Median sacral artery

Inferior epigastric
artery

Common iliac artery

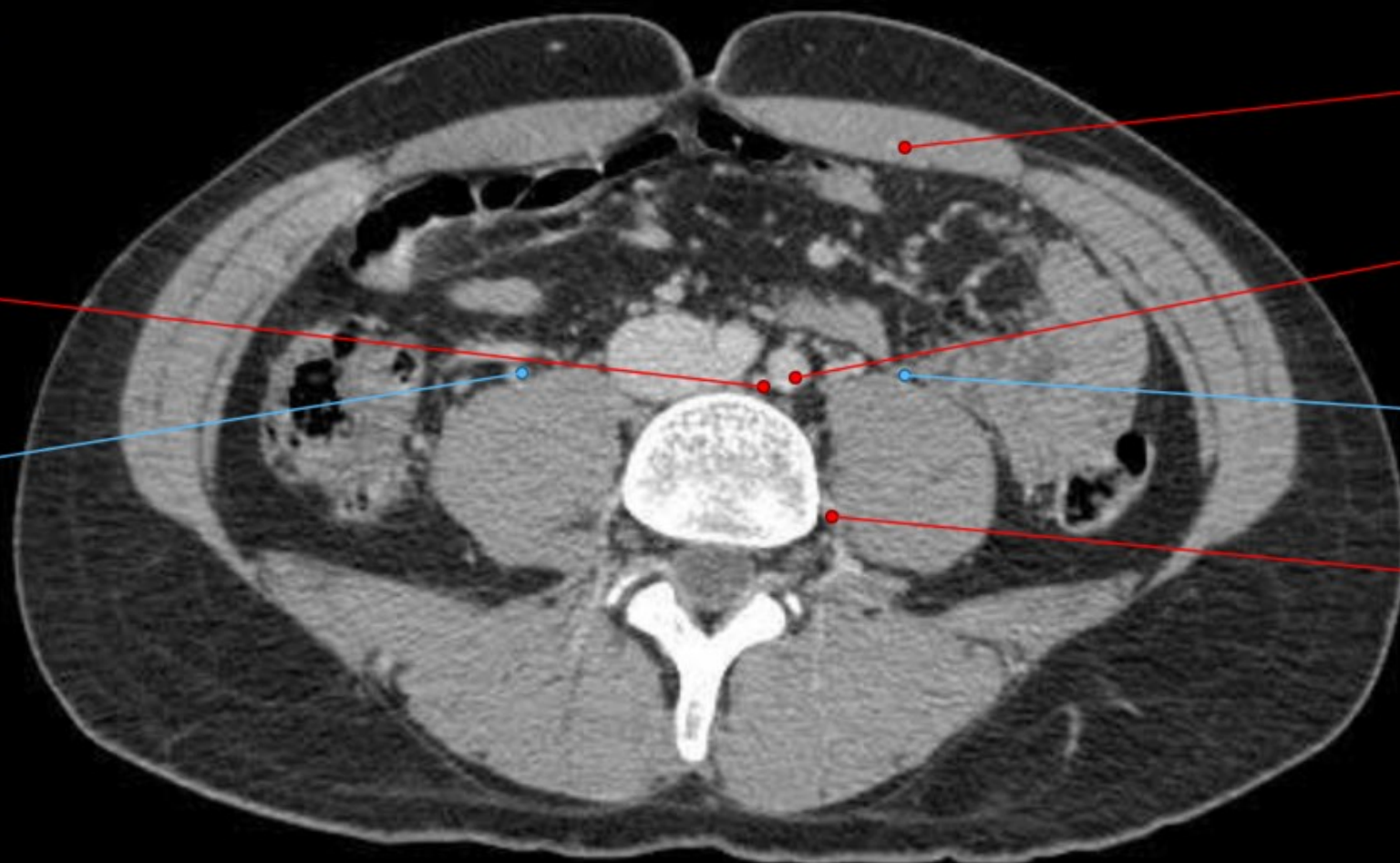
Left testicular vein male

Lumbar arteries

IVC



CIA Rt & Lt



Inferior epigastric artery

Common iliac artery

Left testicular vein male

Lumbar arteries

Median sacral artery

Right testicular vein male

IVC



CIA Rt & Lt

Median sacral artery

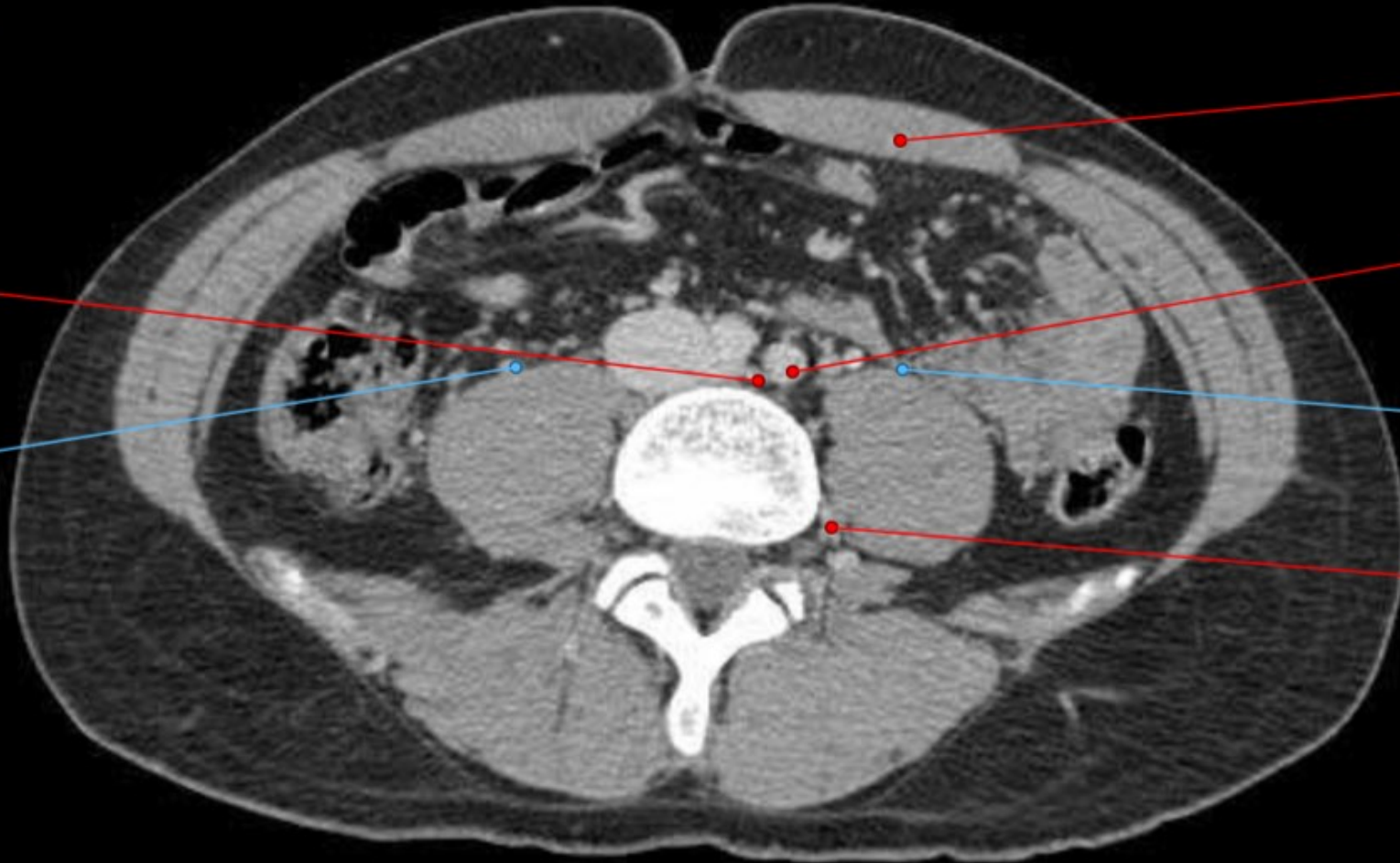
Right testicular vein
male

Inferior epigastric
artery

Common iliac artery

Left testicular vein male

Lumbar arteries



IVC



CIA Rt & Lt

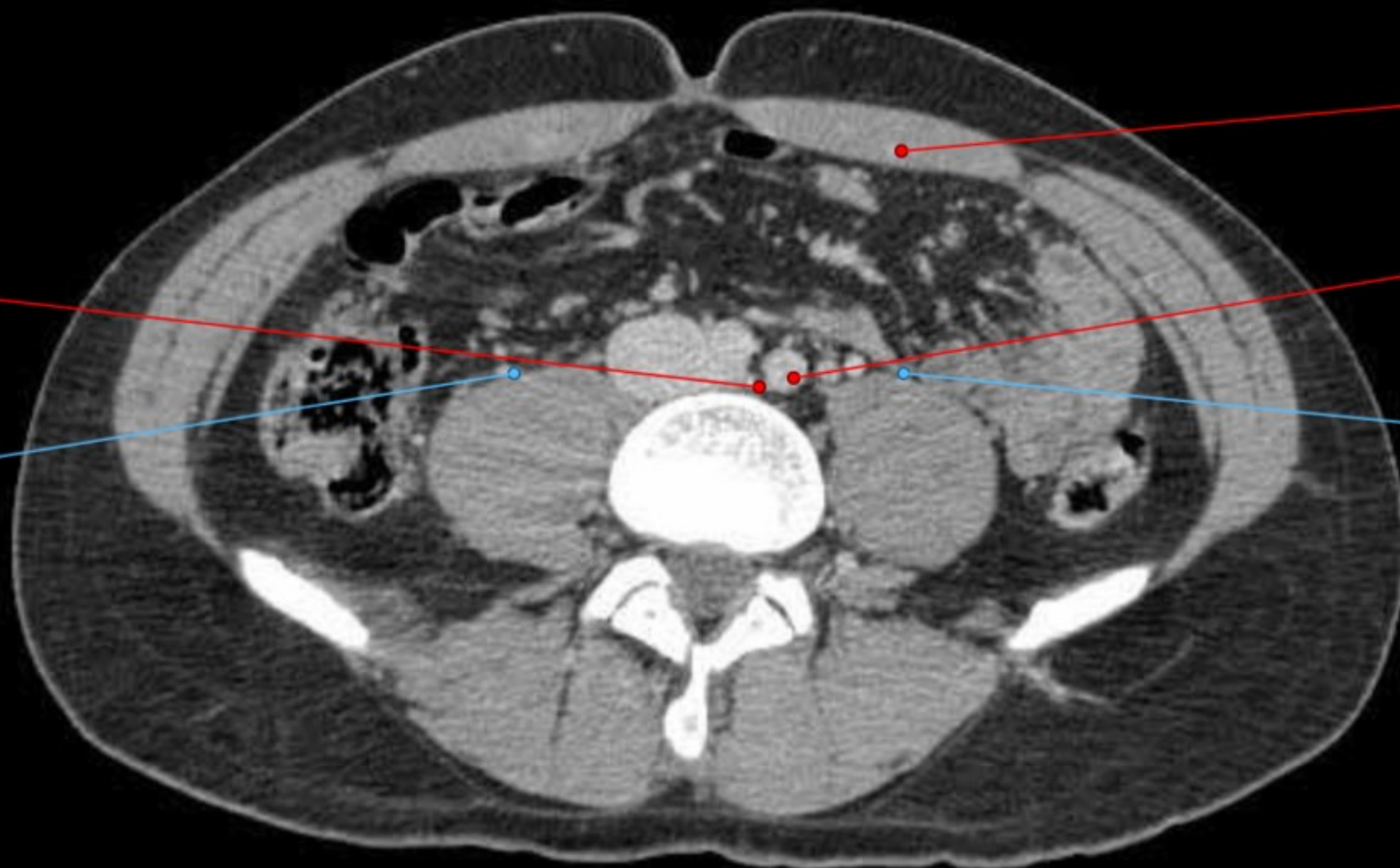
Median sacral artery

Right testicular vein
male

Inferior epigastric
artery

Common iliac artery

Left testicular vein male



IVC



CIA Rt & Lt

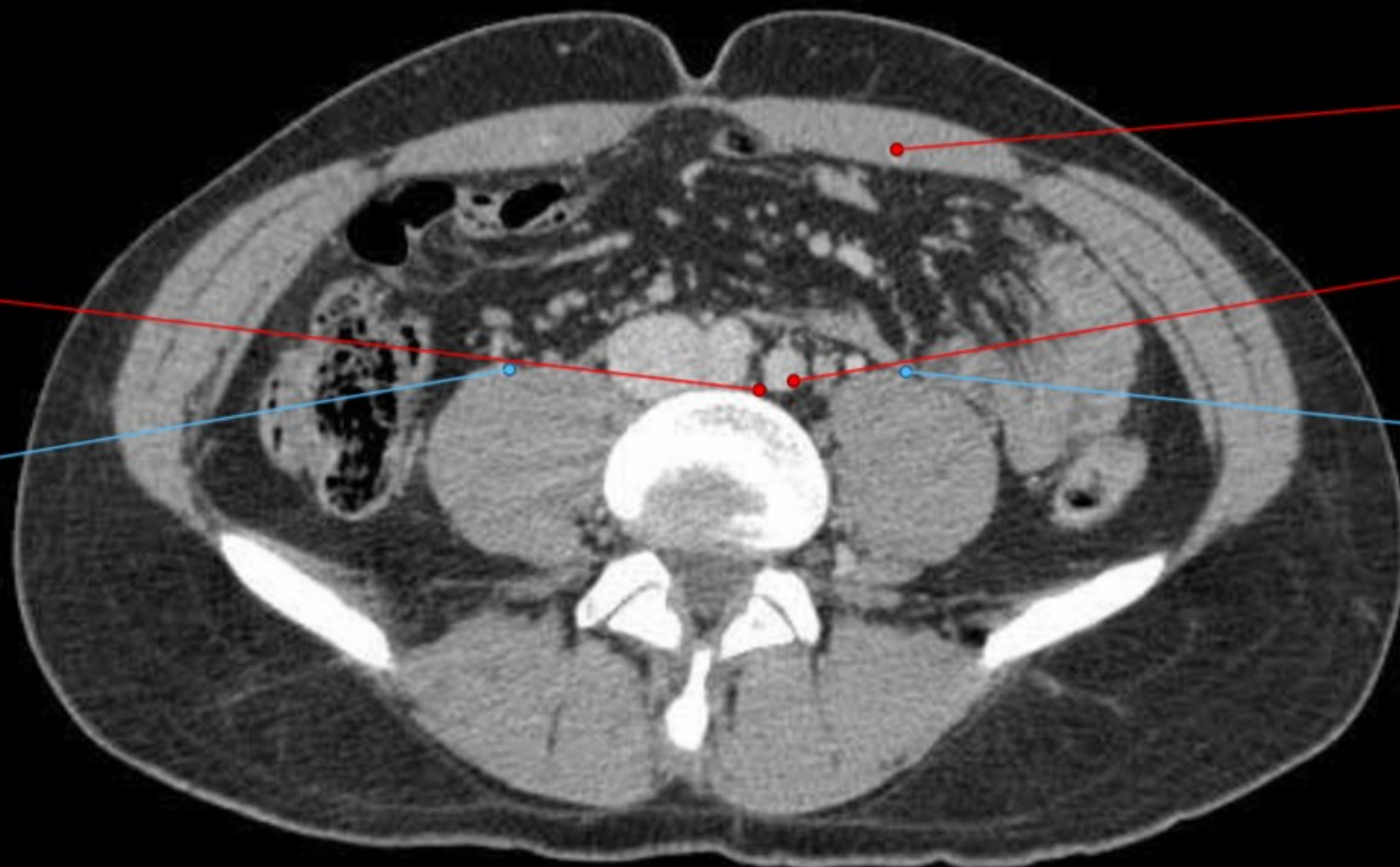
Median sacral artery

Right testicular vein male

Inferior epigastric artery

Common iliac artery

Left testicular vein male



IVC



CIA Rt & Lt

Right testicular vein male



Inferior epigastric artery

Common iliac artery

Left testicular vein male

IVC



CIA Rt & Lt

Inferior epigastric artery

Common iliac artery

Left testicular vein male

Inferior epigastric vein

Right testicular vein male



IVC



CIA Rt & Lt

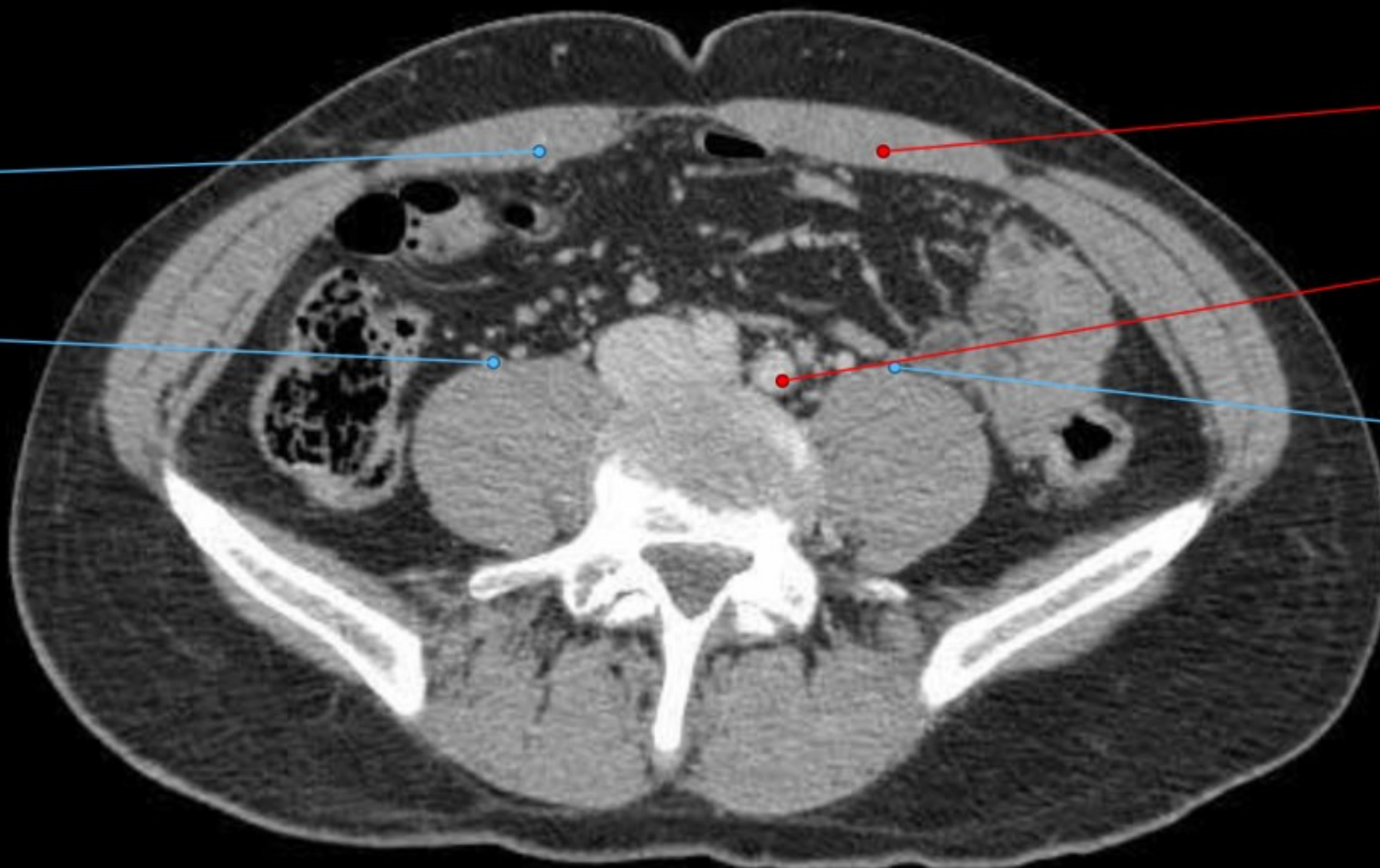
Inferior epigastric artery

Common iliac artery

Left testicular vein male

Inferior epigastric vein

Right testicular vein male



IVC



CIA Rt & Lt

Inferior epigastric artery

Left testicular vein male

Common iliac artery

Inferior epigastric vein

Right testicular vein male



IVC



CIA Rt & Lt

Inferior epigastric artery

Left testicular vein male

Common iliac artery

Inferior epigastric vein

Right testicular vein male





Inferior epigastric vein

Right testicular vein
male

Inferior epigastric
artery

Left testicular vein male

Common iliac artery







Inferior epigastric vein

Right testicular vein
male

Inferior epigastric
artery

Left testicular vein male

Common iliac artery



Inferior epigastric vein

Right testicular vein
male

Common iliac vein

Inferior epigastric
artery

Left testicular vein male

Common iliac artery





Inferior epigastric vein

Right testicular vein
male

Common iliac vein

Inferior epigastric
artery

Left testicular vein male

Common iliac artery





Inferior epigastric vein

Right testicular vein
male

Common iliac vein

Inferior epigastric
artery

Left testicular vein male

Common iliac artery





Inferior epigastric vein

Right testicular vein
male

Common iliac vein

Inferior epigastric
artery

Left testicular vein male

Common iliac artery



Inferior epigastric vein

Right testicular vein
male

Common iliac vein

Inferior epigastric
artery

Left testicular vein male

Common iliac artery





Inferior epigastric vein

Right testicular vein male

Common iliac vein

Inferior epigastric artery

Left testicular vein male

Common iliac artery





Inferior epigastric vein

Right testicular vein
male

Common iliac vein

Inferior epigastric
artery

Left testicular vein male

Common iliac artery





Inferior epigastric vein

Right testicular vein male

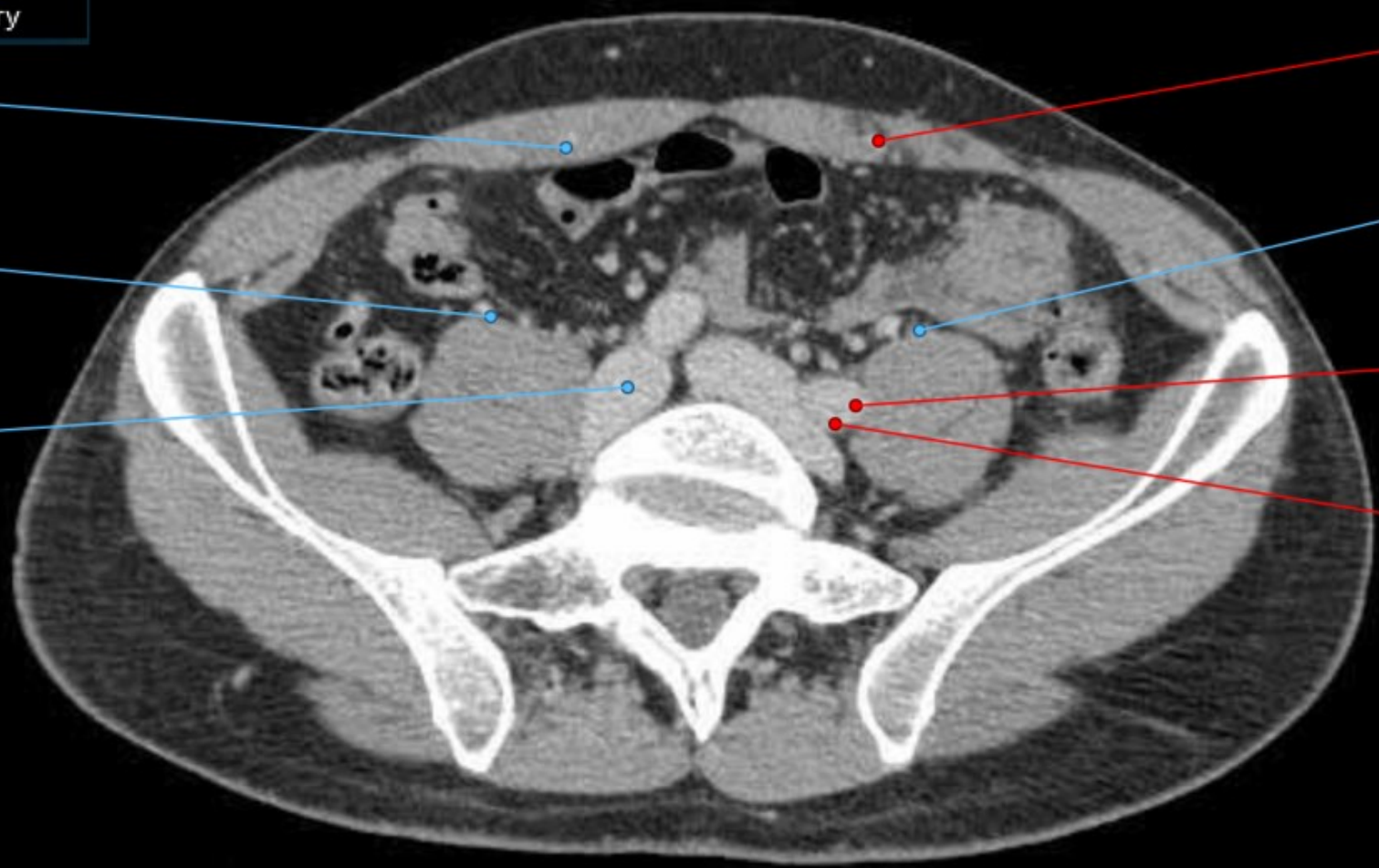
Common iliac vein

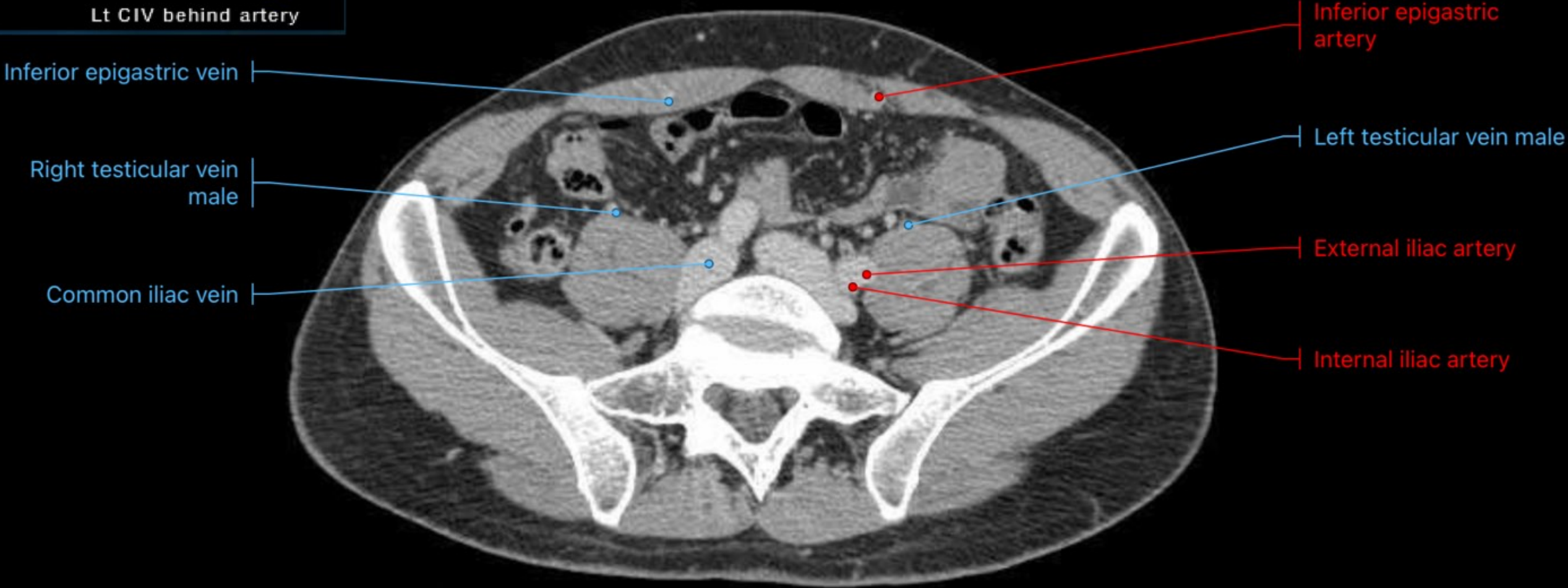
Inferior epigastric artery

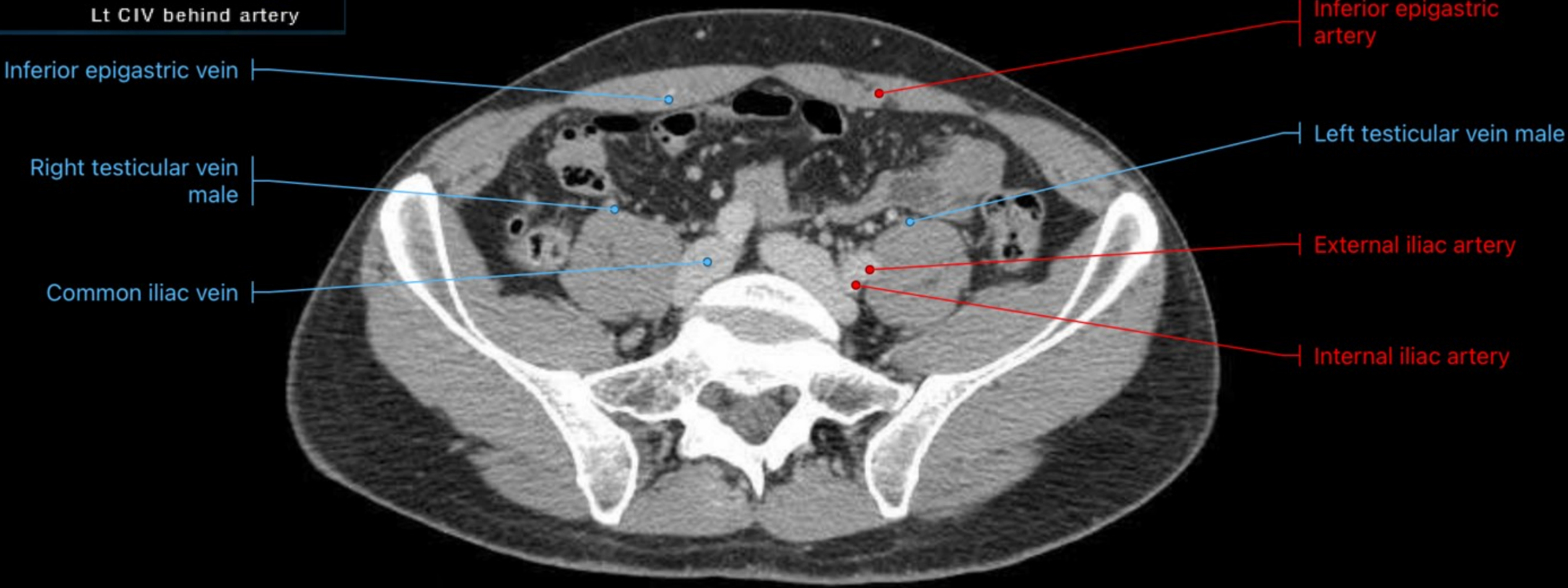
Left testicular vein male

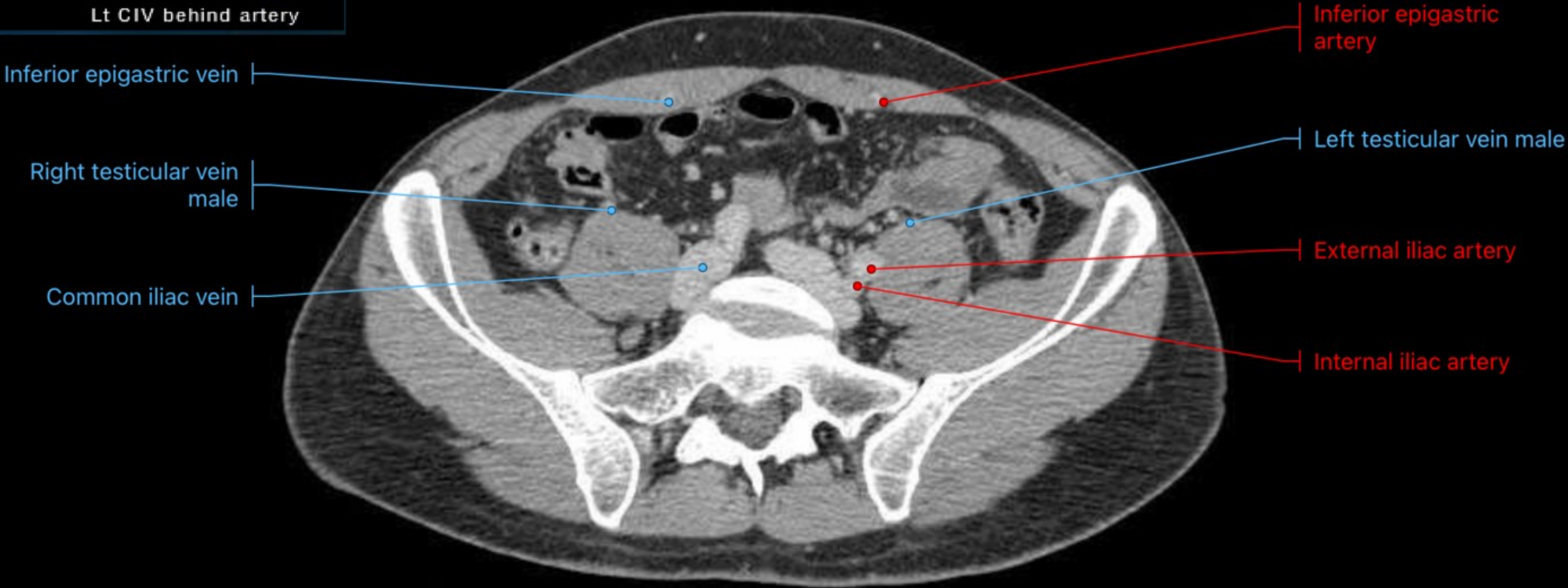
External iliac artery

Internal iliac artery











Inferior epigastric vein

Right testicular vein male

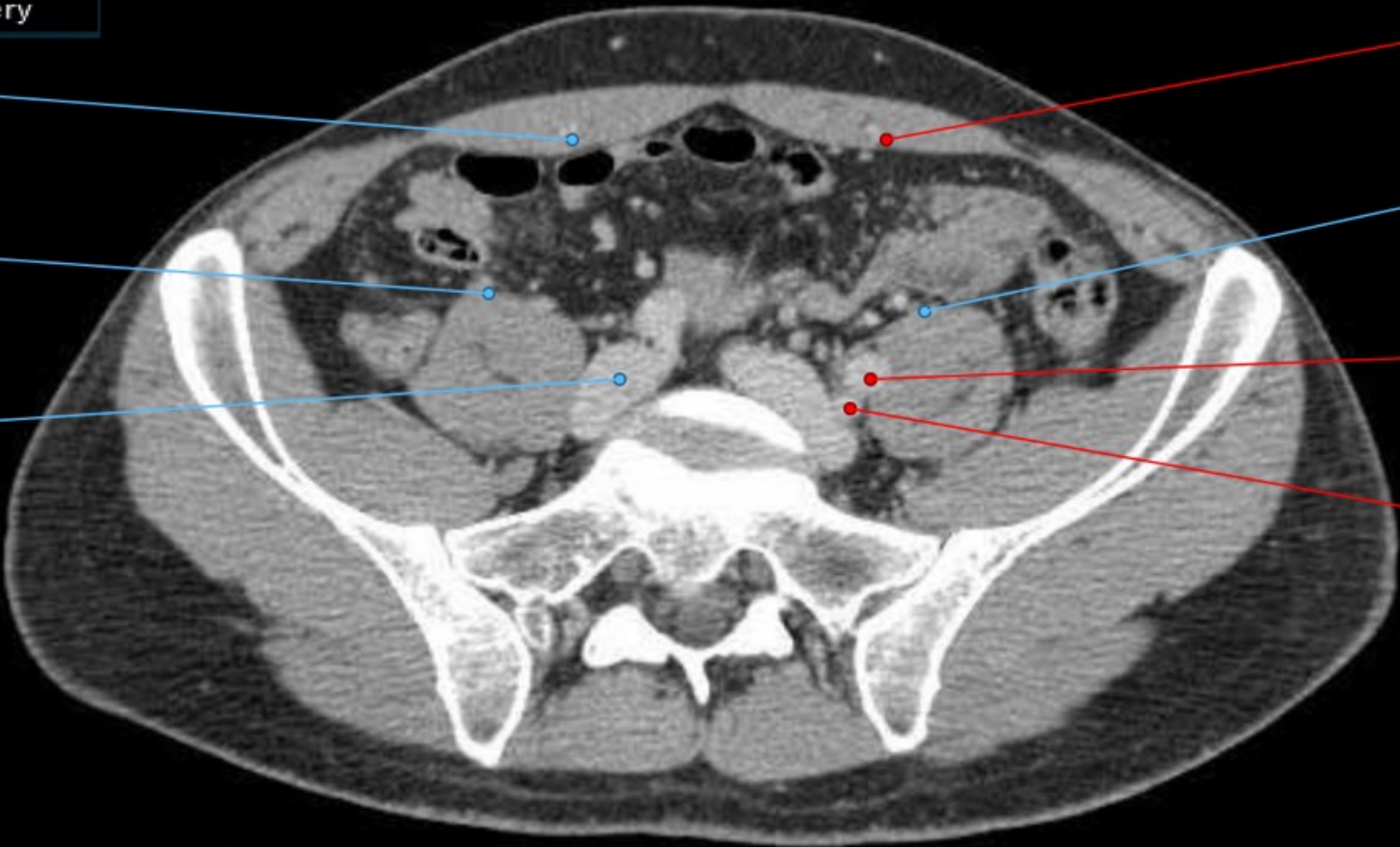
Common iliac vein

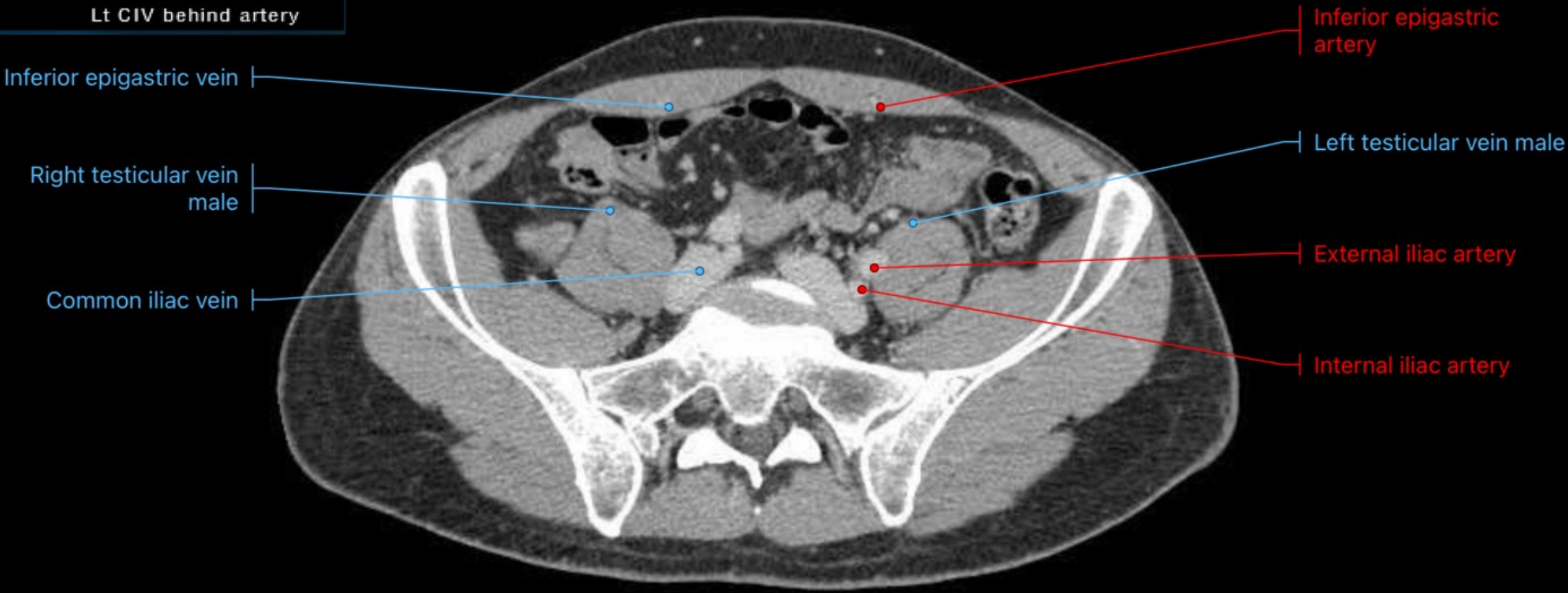
Inferior epigastric artery

Left testicular vein male

External iliac artery

Internal iliac artery







Lt CIV behind artery

Inferior epigastric vein

Right testicular vein male

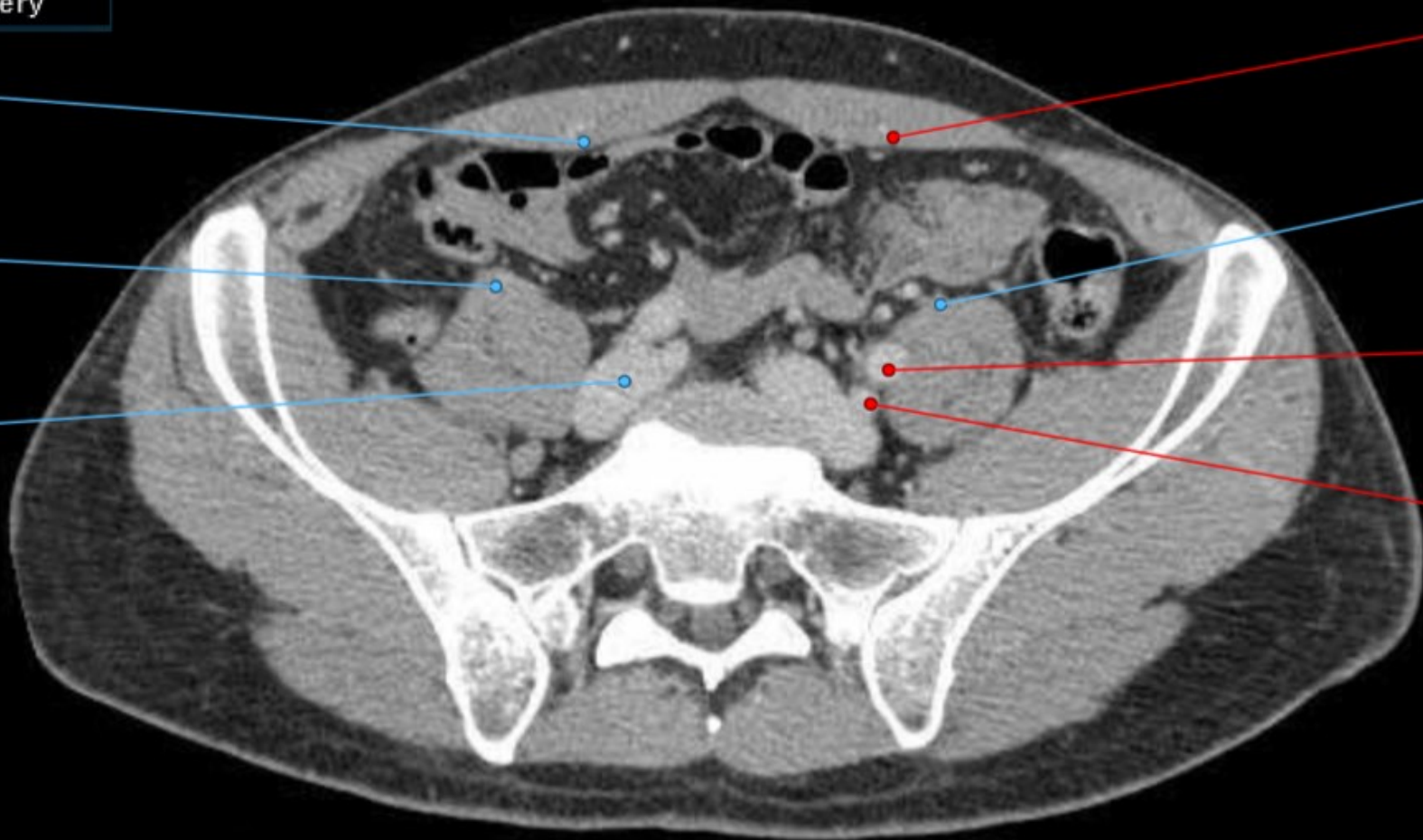
Common iliac vein

Inferior epigastric artery

Left testicular vein male

External iliac artery

Internal iliac artery





Lt CIV behind artery

Inferior epigastric vein

Right testicular vein male

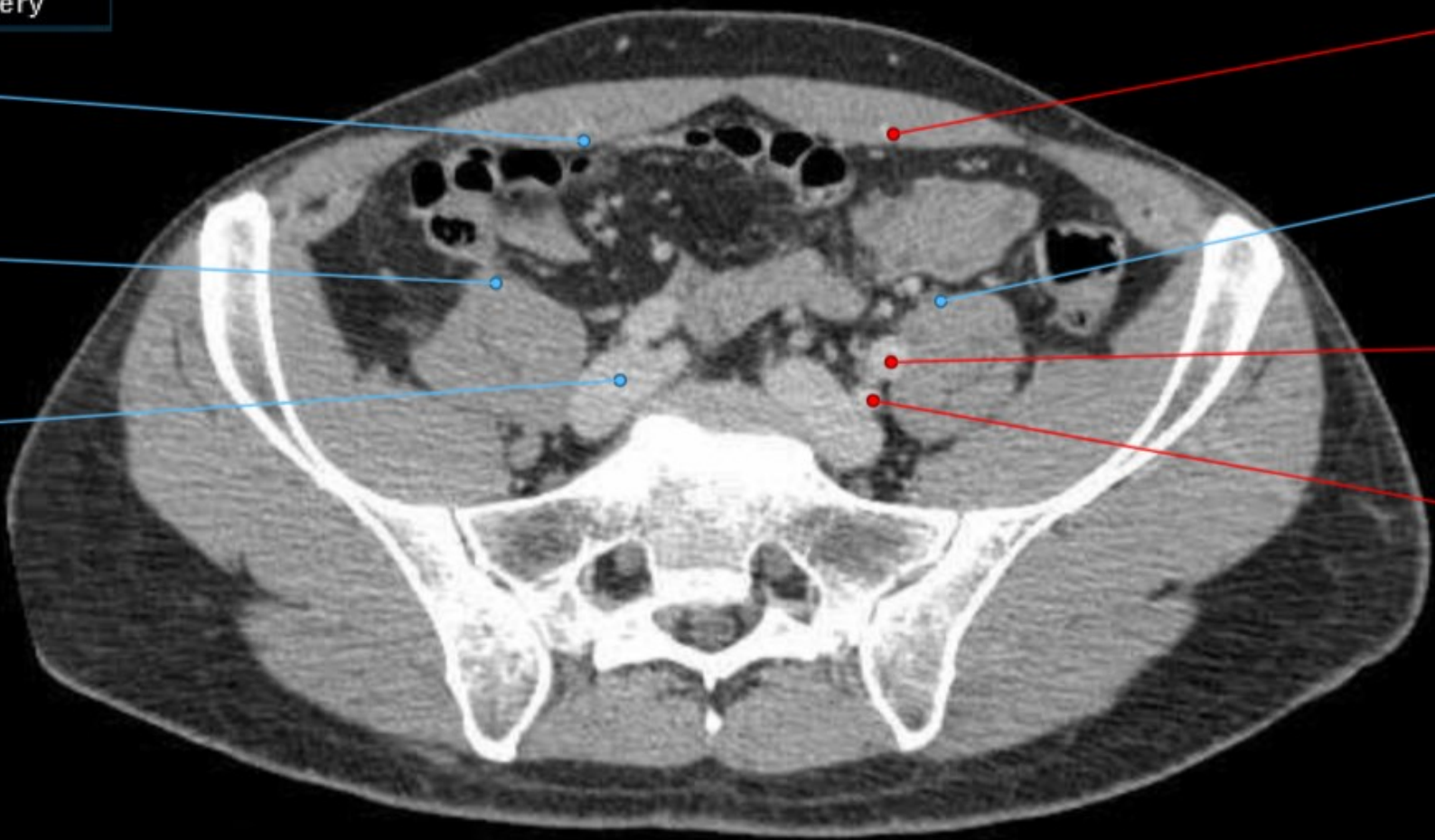
Common iliac vein

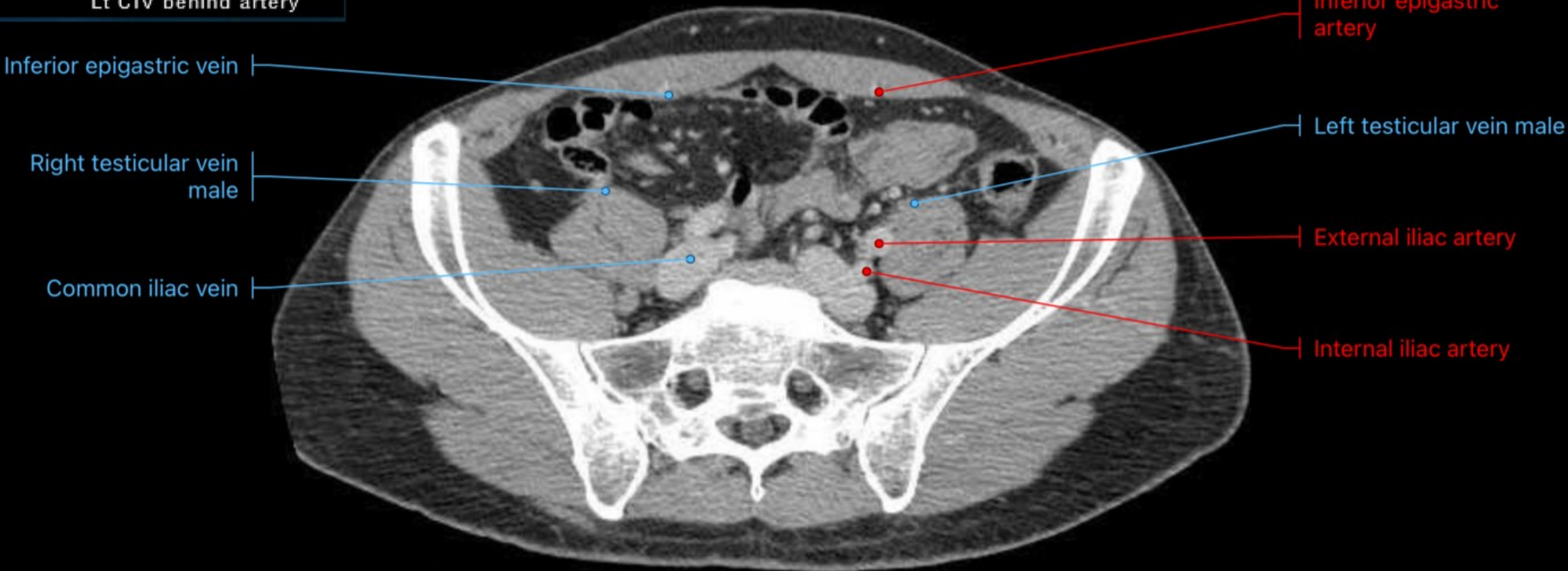
Inferior epigastric artery

Left testicular vein male

External iliac artery

Internal iliac artery









Inferior epigastric vein

Right testicular vein male

Common iliac vein

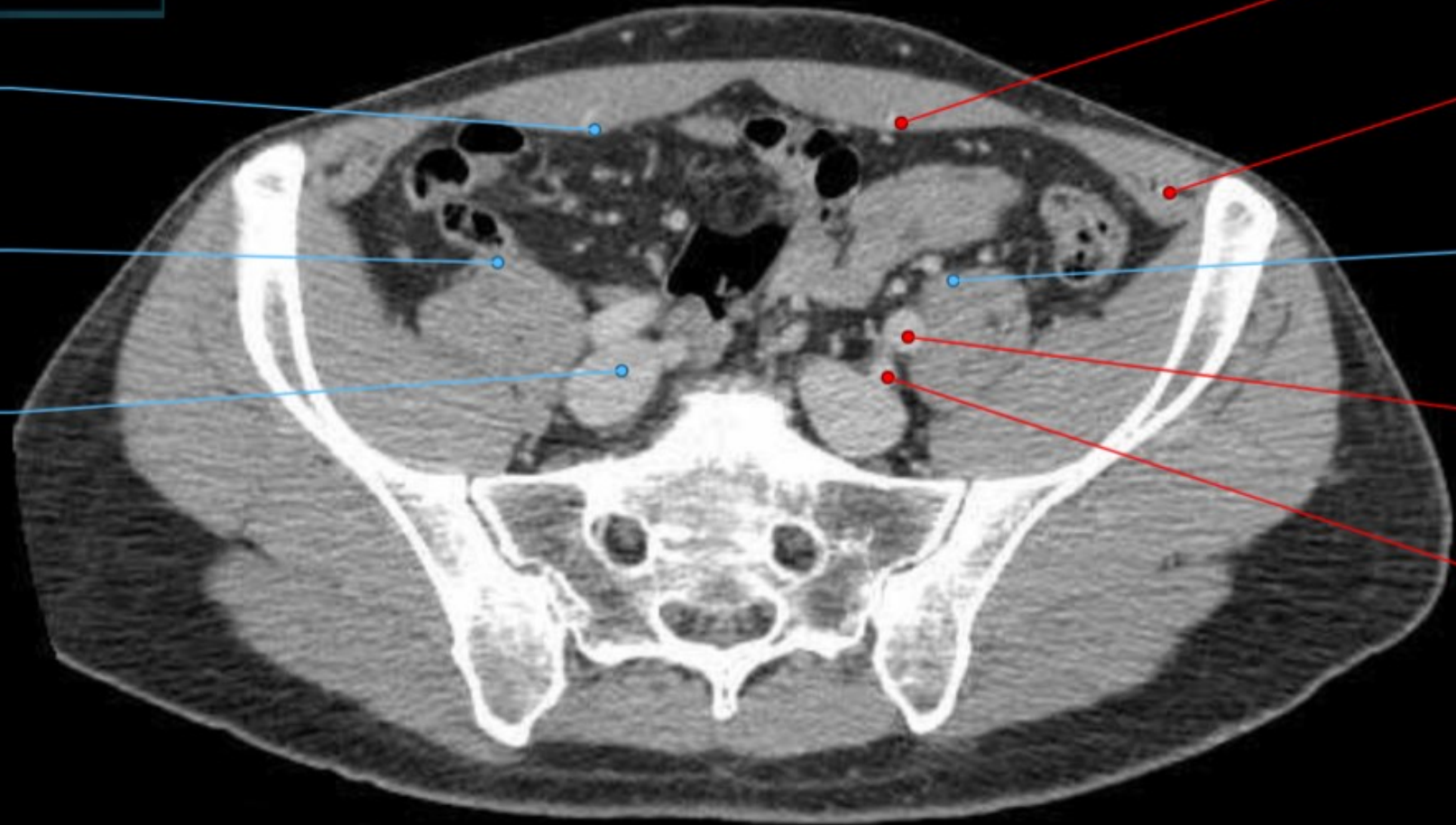
Inferior epigastric artery

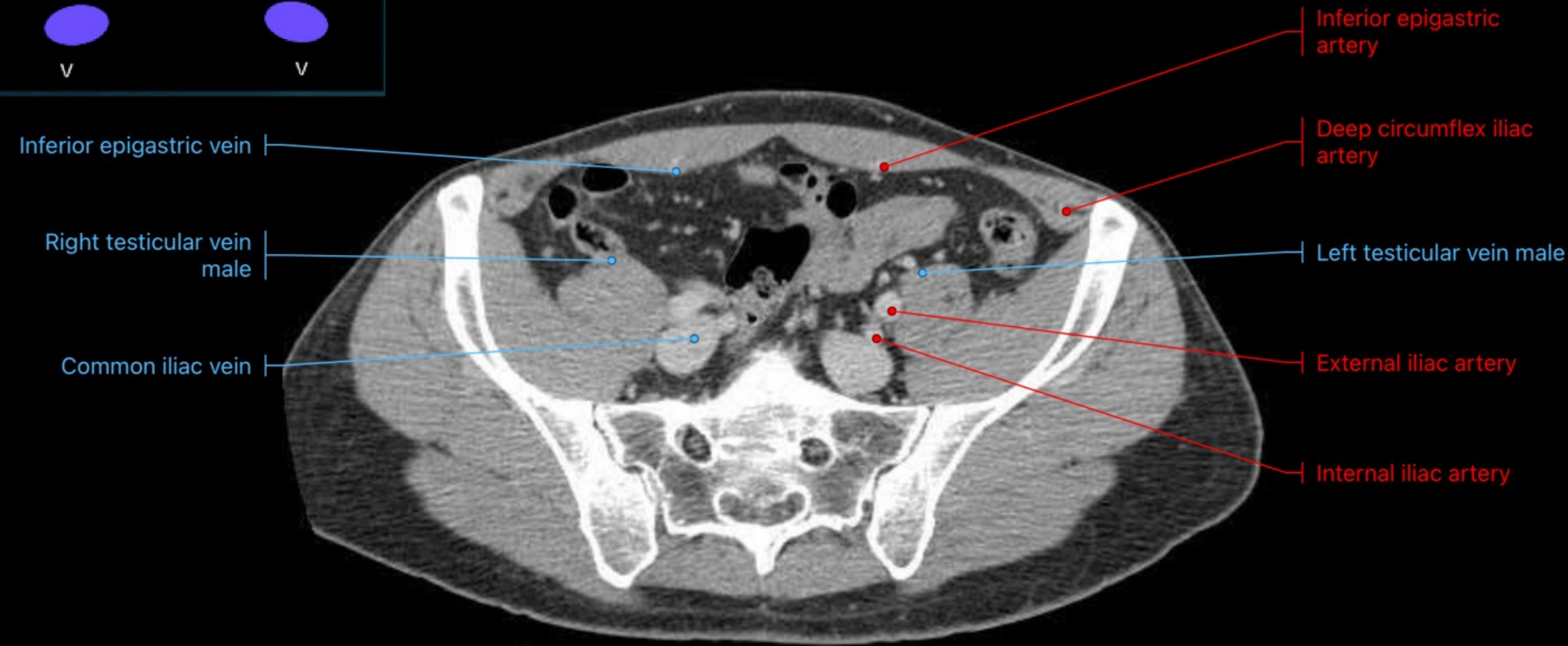
Deep circumflex iliac artery

Left testicular vein male

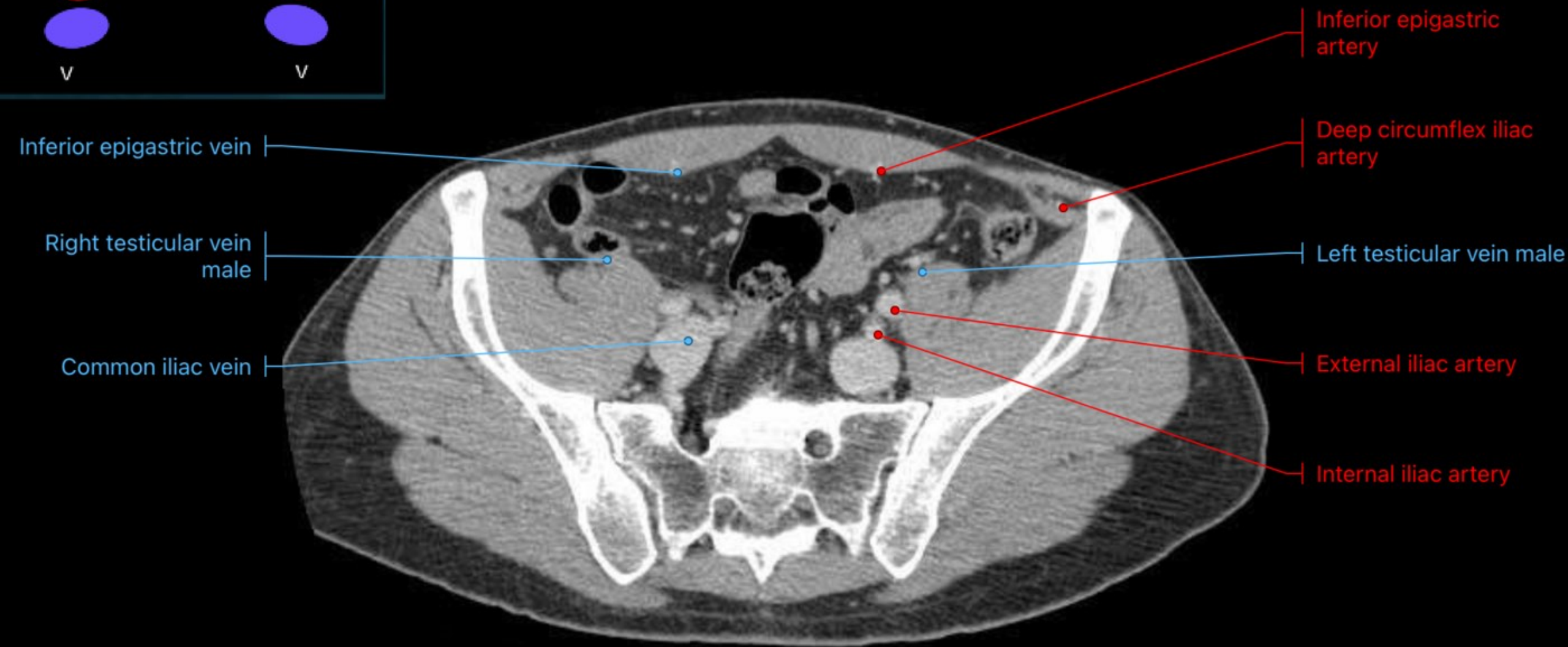
External iliac artery

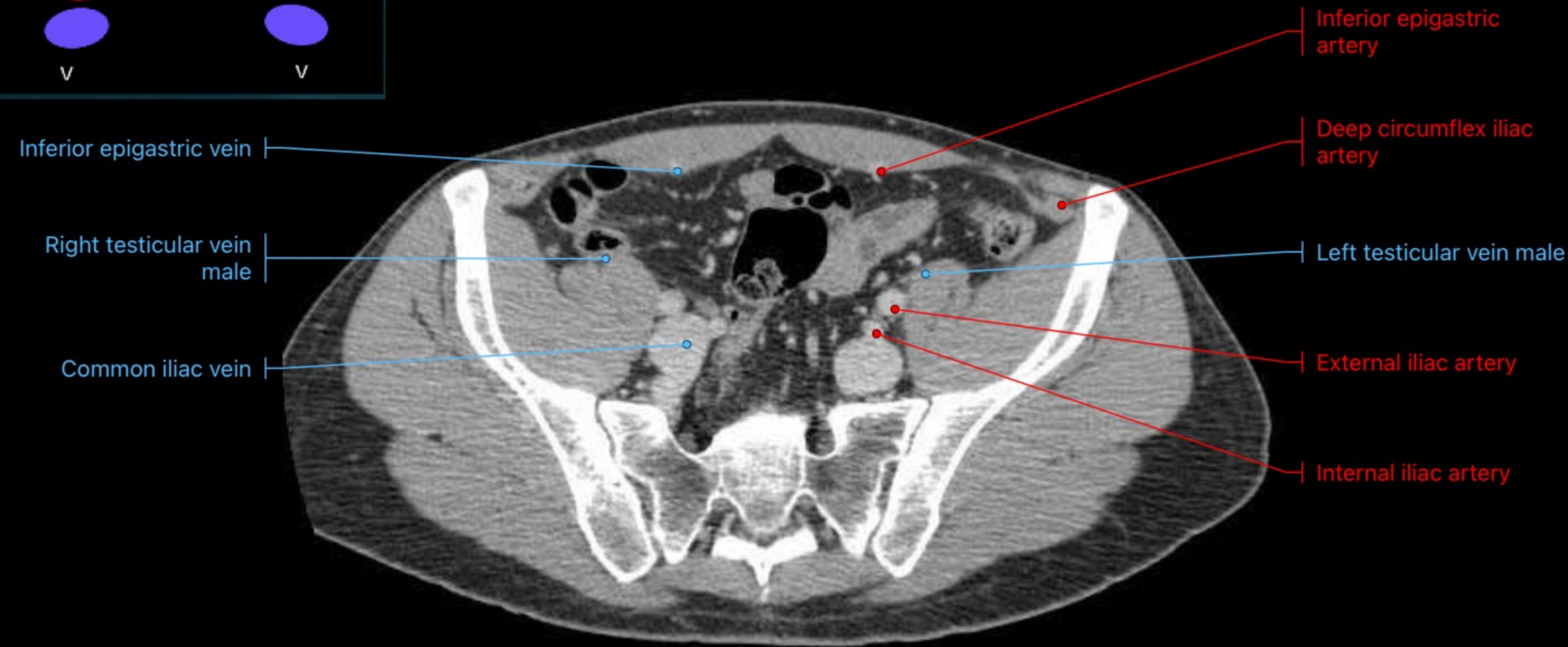
Internal iliac artery

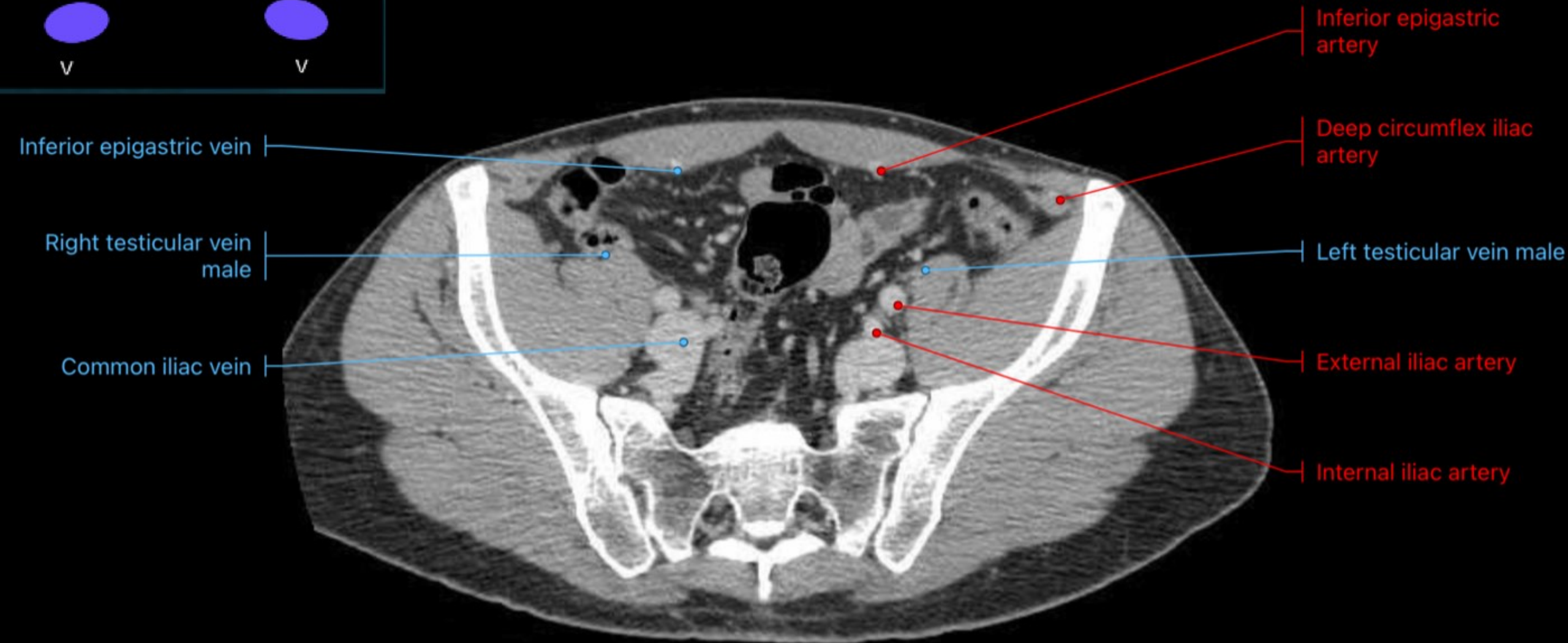


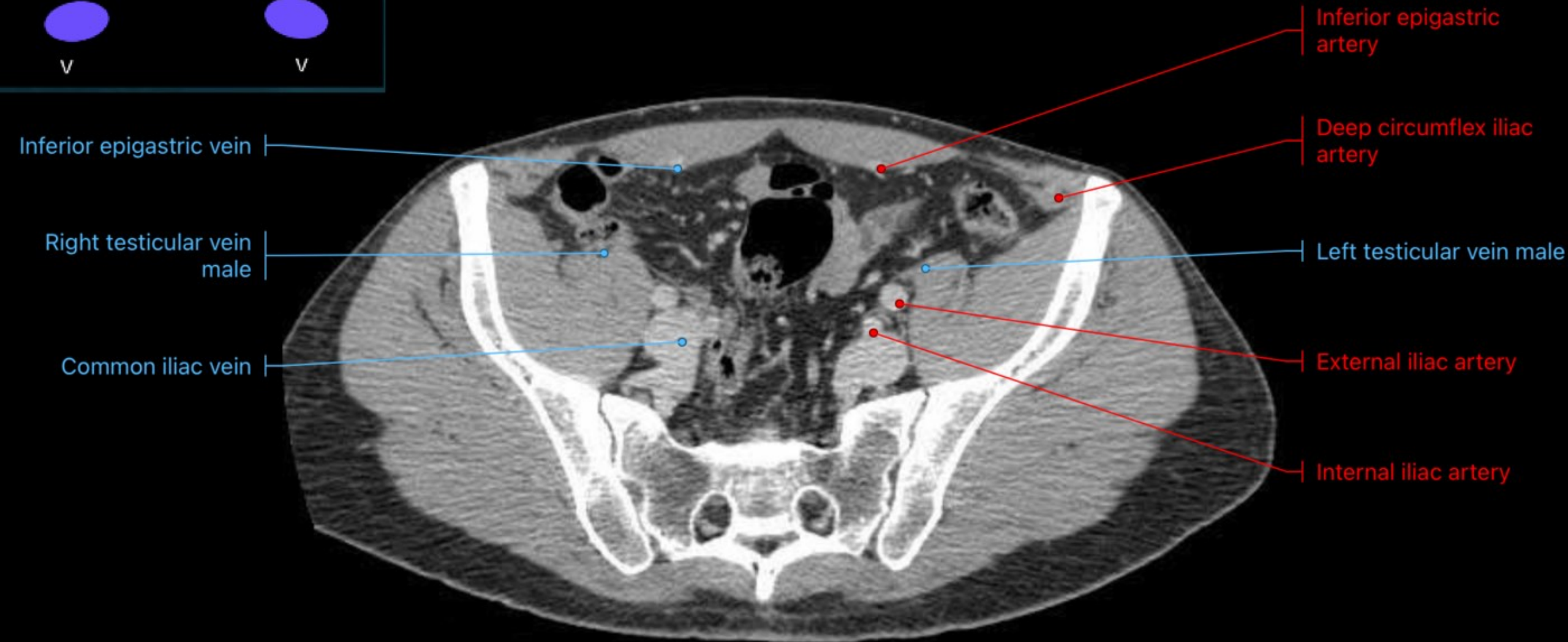














Inferior epigastric vein

Right testicular vein male

External iliac vein

Internal iliac vein

Inferior epigastric artery

Deep circumflex iliac artery

Left testicular vein male

External iliac artery

Internal iliac artery





Inferior epigastric vein

Right testicular vein male

External iliac vein

Internal iliac vein



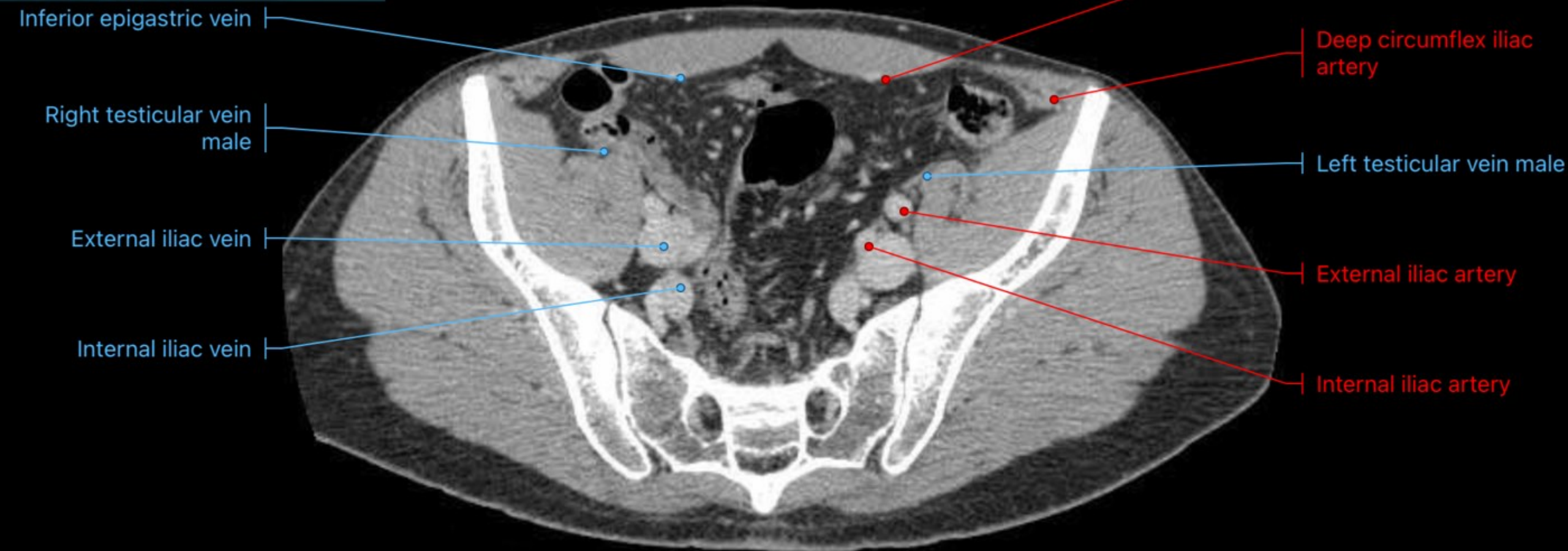
Inferior epigastric artery

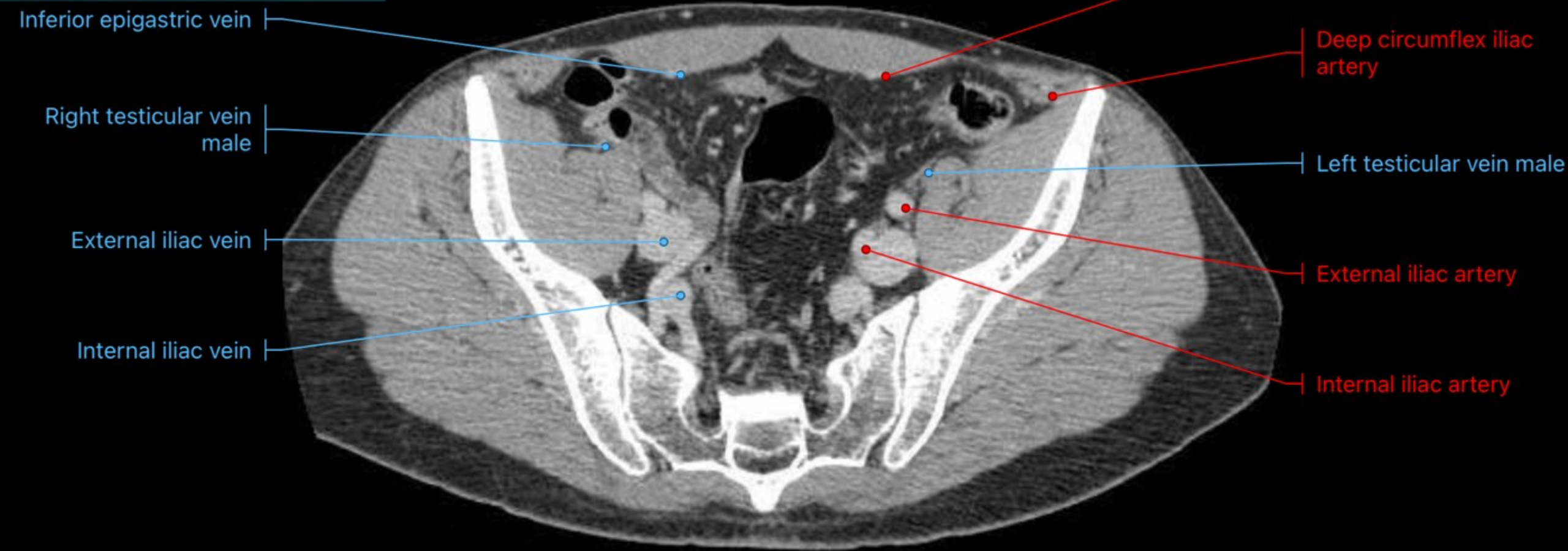
Deep circumflex iliac artery

Left testicular vein male

External iliac artery

Internal iliac artery





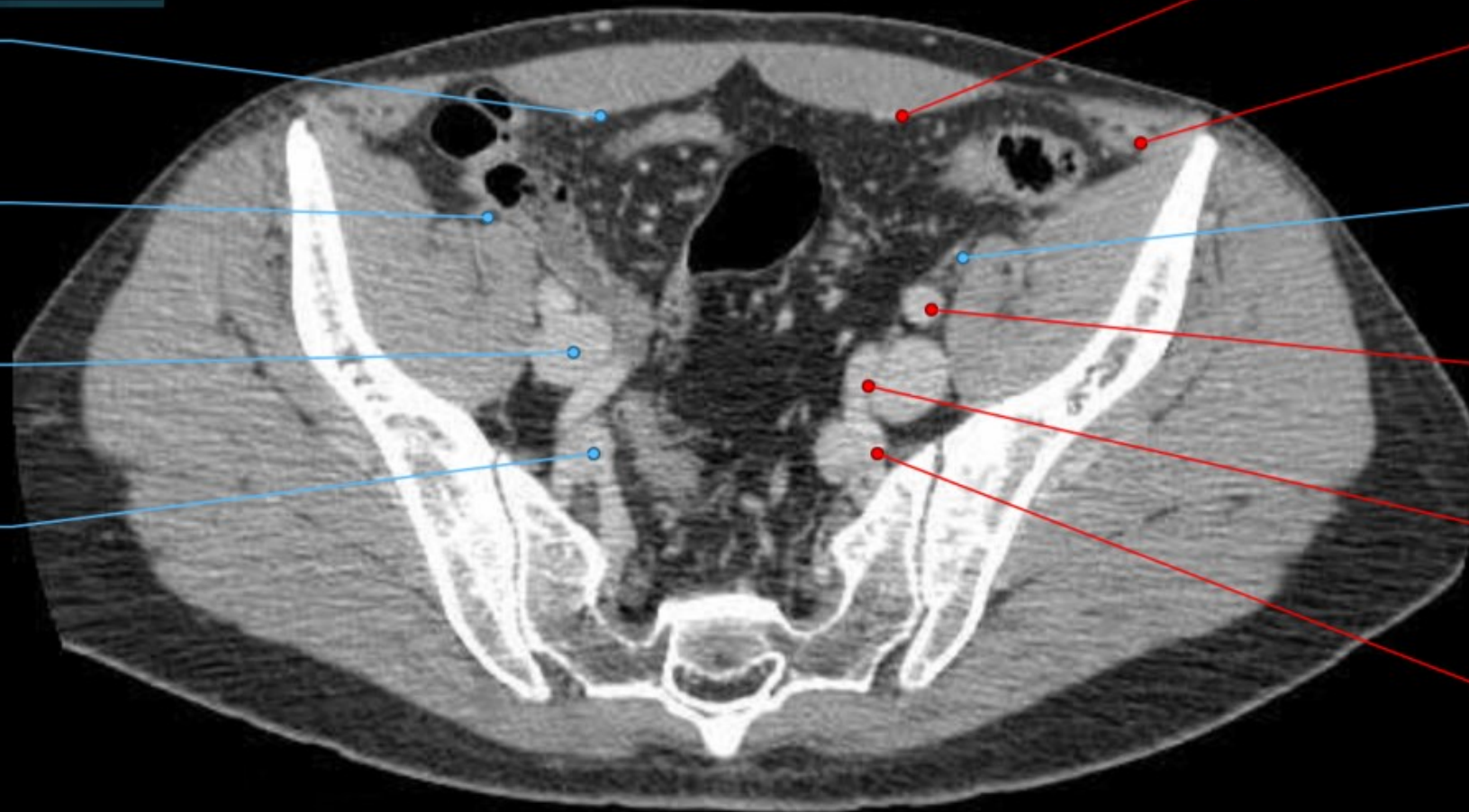


Inferior epigastric vein

Right testicular vein
male

External iliac vein

Internal iliac vein



Inferior epigastric
artery

Deep circumflex iliac
artery

Left testicular vein male

External iliac artery

Internal iliac artery

Superior gluteal artery

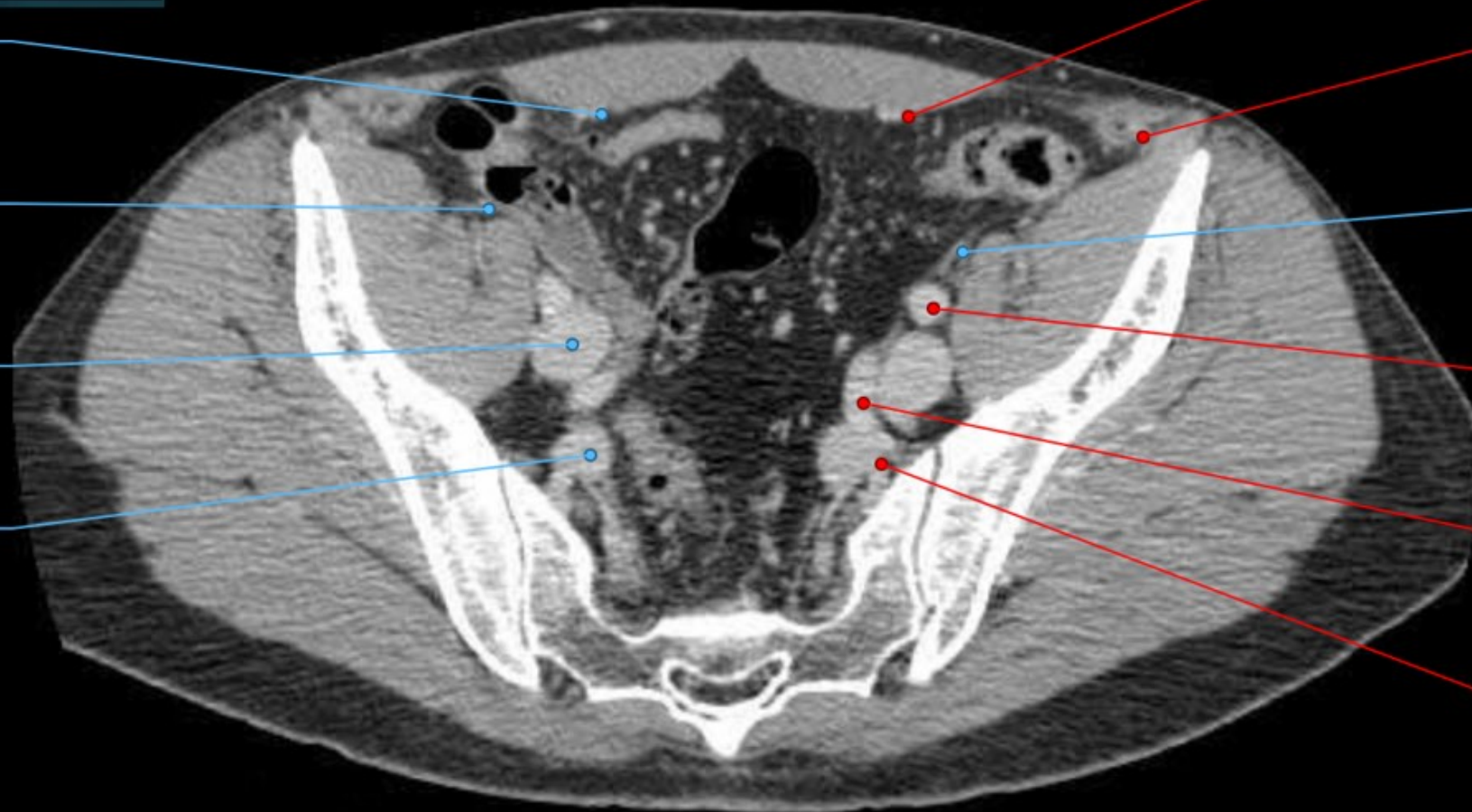


Inferior epigastric vein

Right testicular vein
male

External iliac vein

Internal iliac vein



Inferior epigastric
artery

Deep circumflex iliac
artery

Left testicular vein male

External iliac artery

Internal iliac artery

Superior gluteal artery

