

Pecten pubis; Pectineal line

Superior pubic ramus

Pubis

Obturator groove

Femur; Thigh bone

Head of femur

Ischium

Body of ischium

Ischial spine

Obturator foramen

Acetabular margin

Acetabular fossa

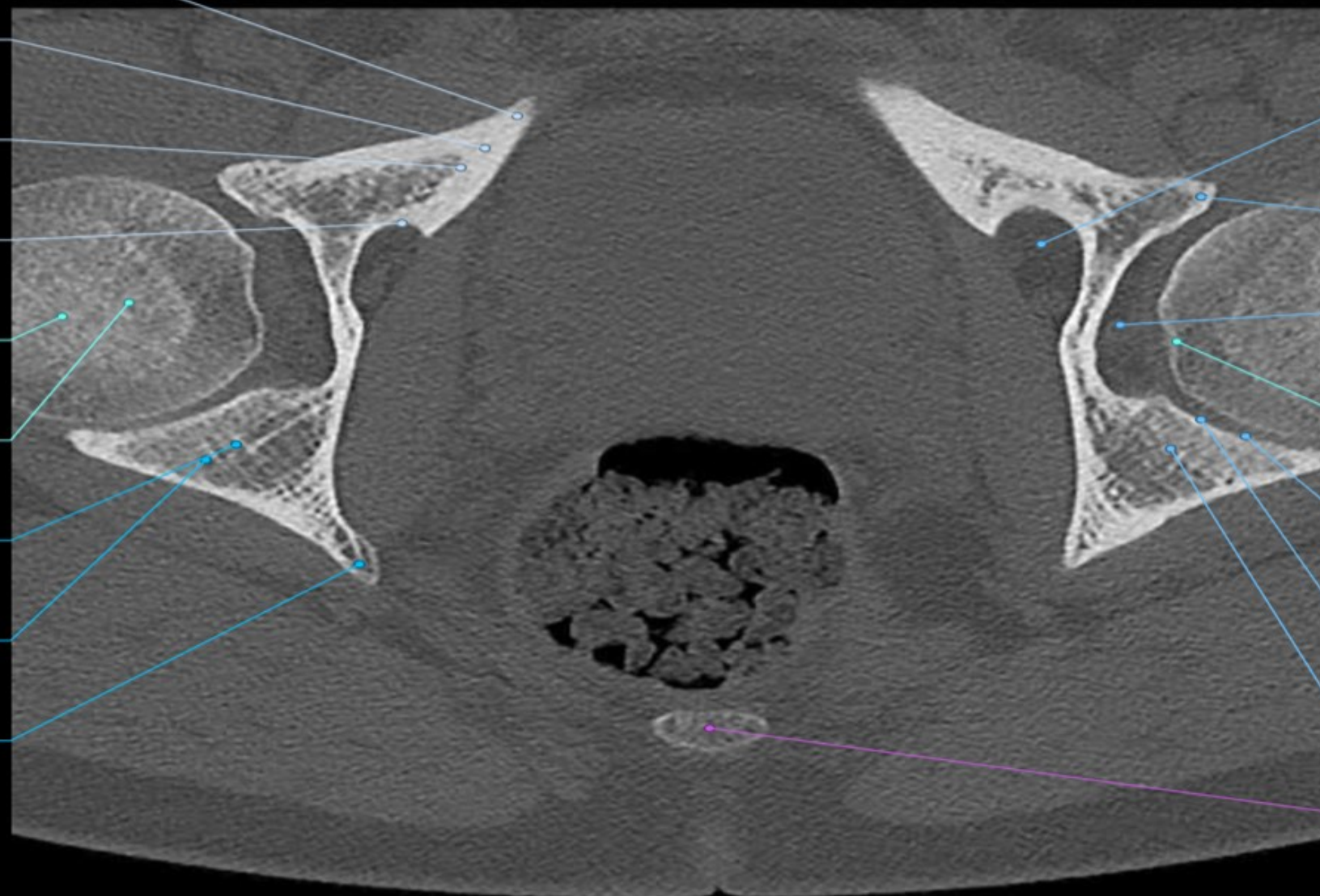
Fovea for ligament of head

Acetabulum

Lunate surface

Hip bone; Coxal bone; Pelvic bone

Coccyx; coccygeal vertebrae [I-IV]



Pecten pubis; Pectineal line

Superior pubic ramus

Pubis

Obturator groove

Femur; Thigh bone

Head of femur

Ischium

Body of ischium

Ischial spine

Acetabular margin

Obturator foramen

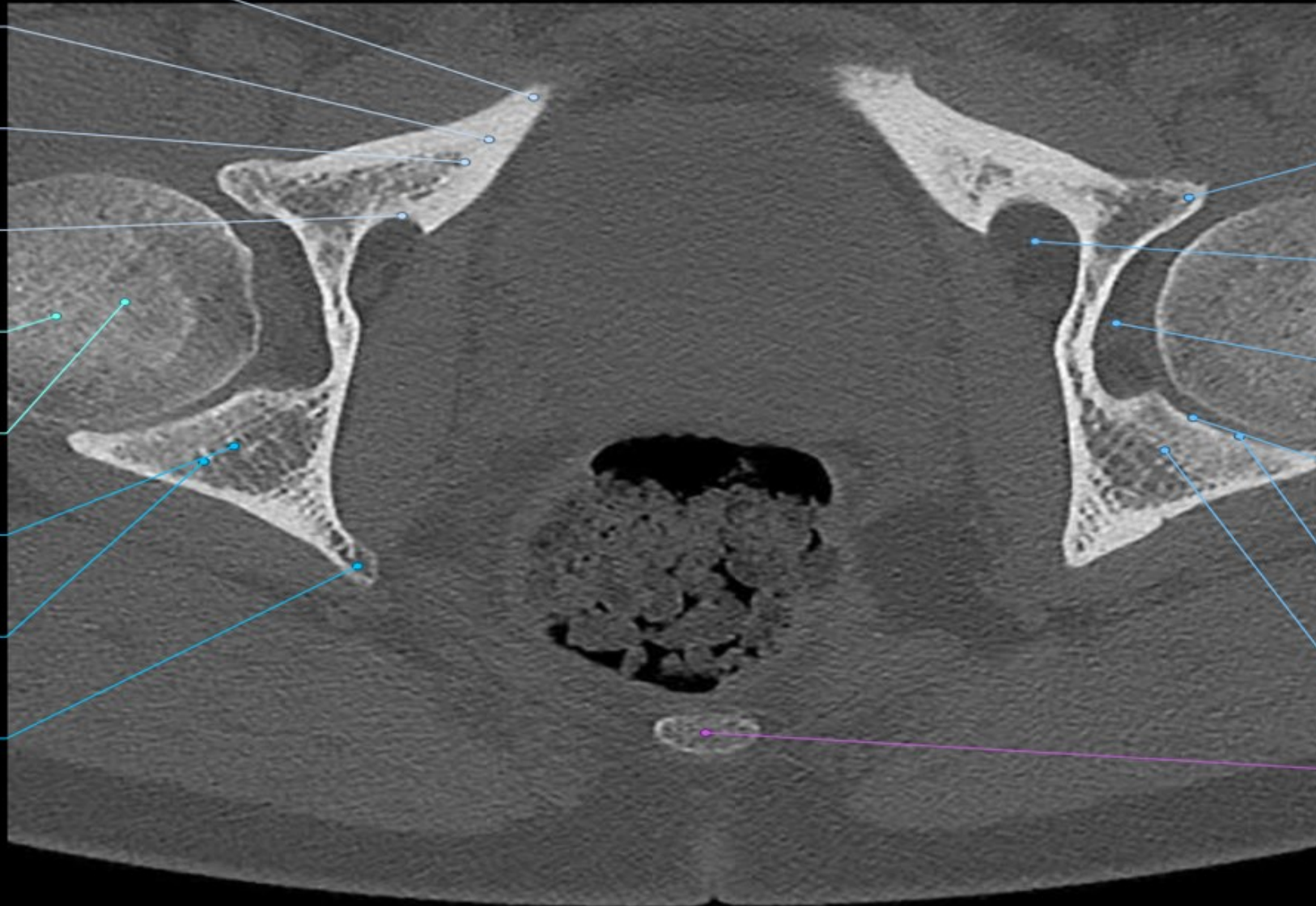
Acetabular fossa

Lunate surface

Acetabulum

Hip bone; Coxal bone;
Pelvic bone

Coccyx; coccygeal
vertebrae [I-IV]



Pecten pubis; Pectineal line

Superior pubic ramus

Pubis

Obturator groove

Femur; Thigh bone

Head of femur

Ischium

Body of ischium

Ischial spine

Acetabular margin

Obturator foramen

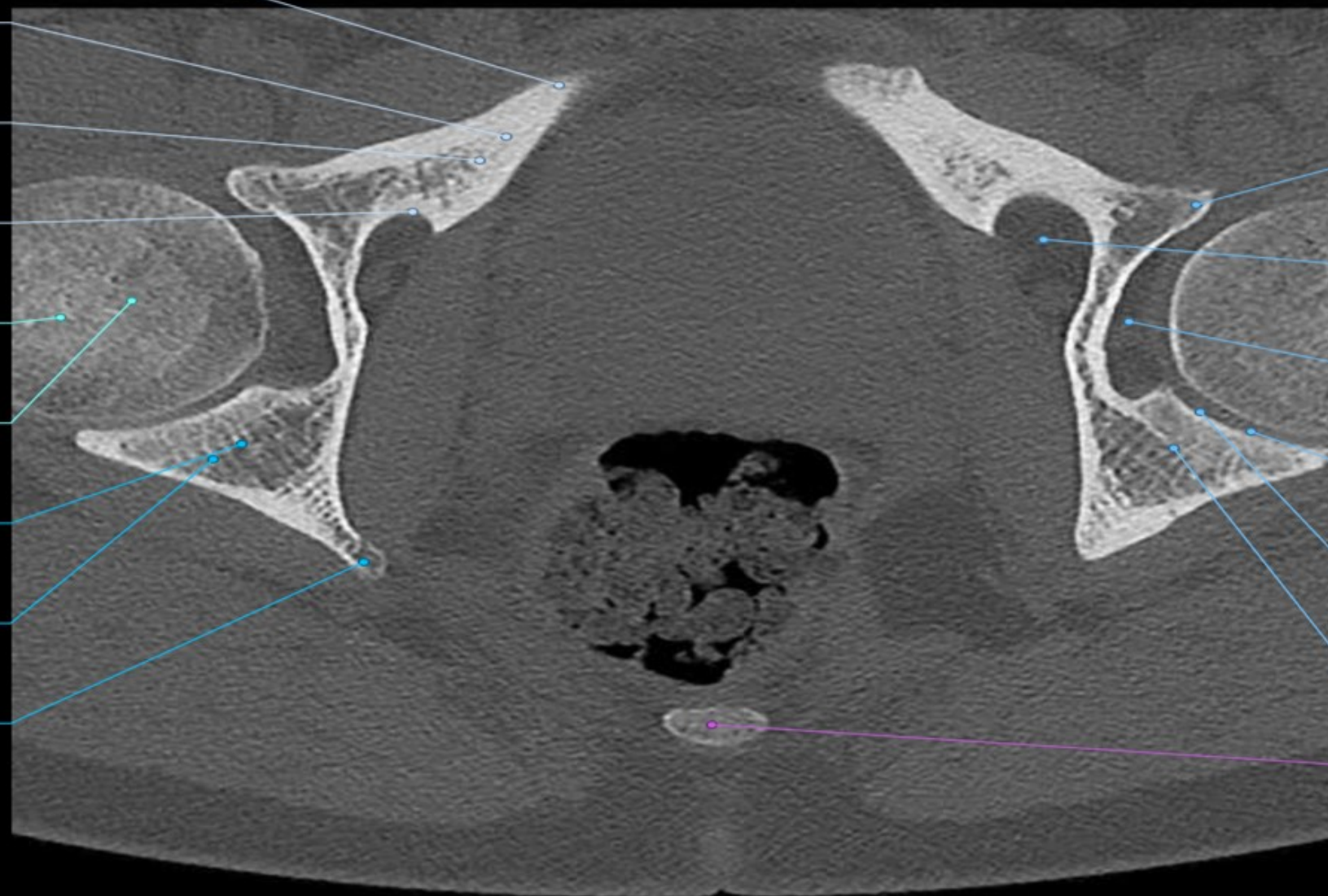
Acetabular fossa

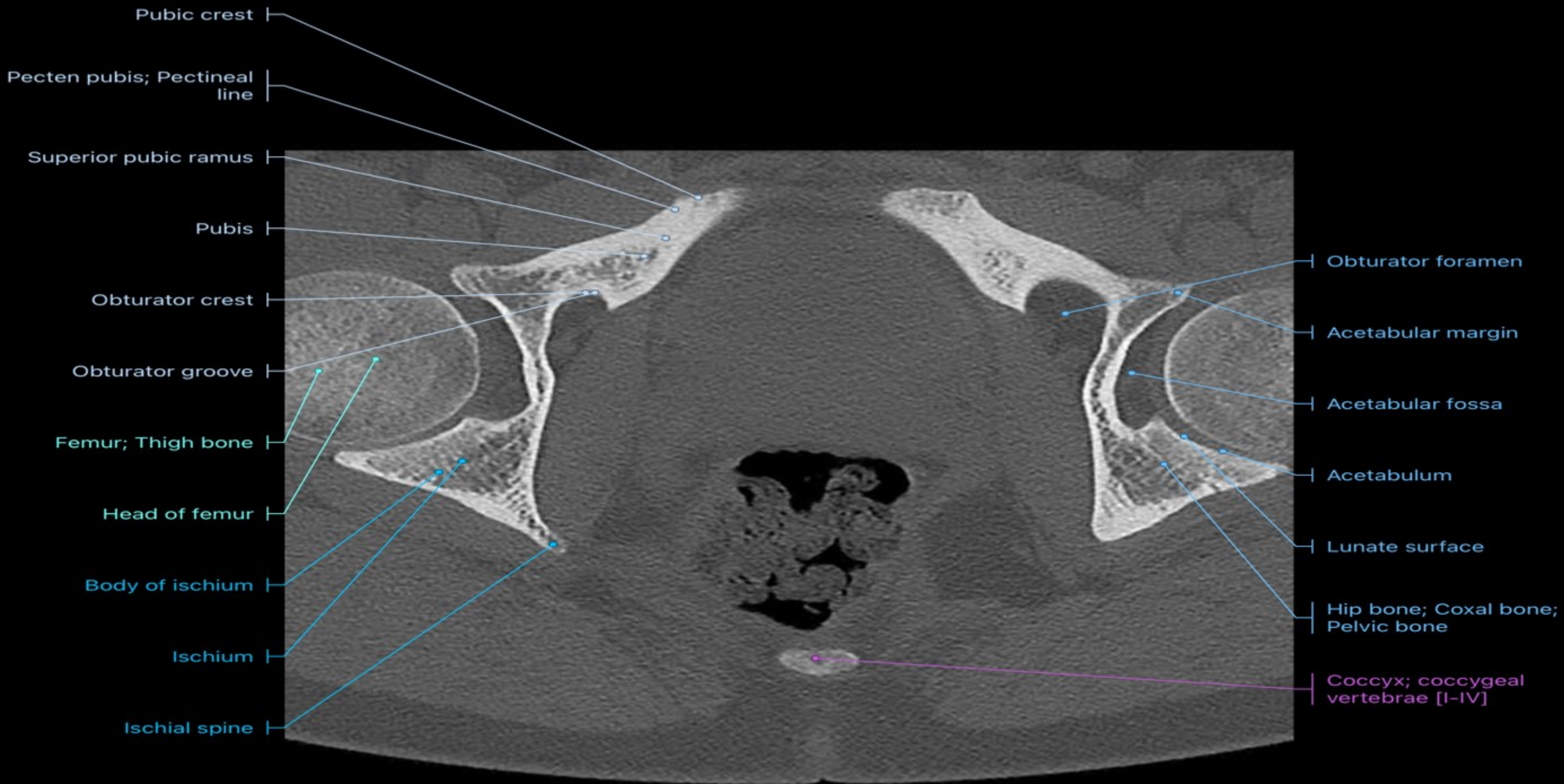
Acetabulum

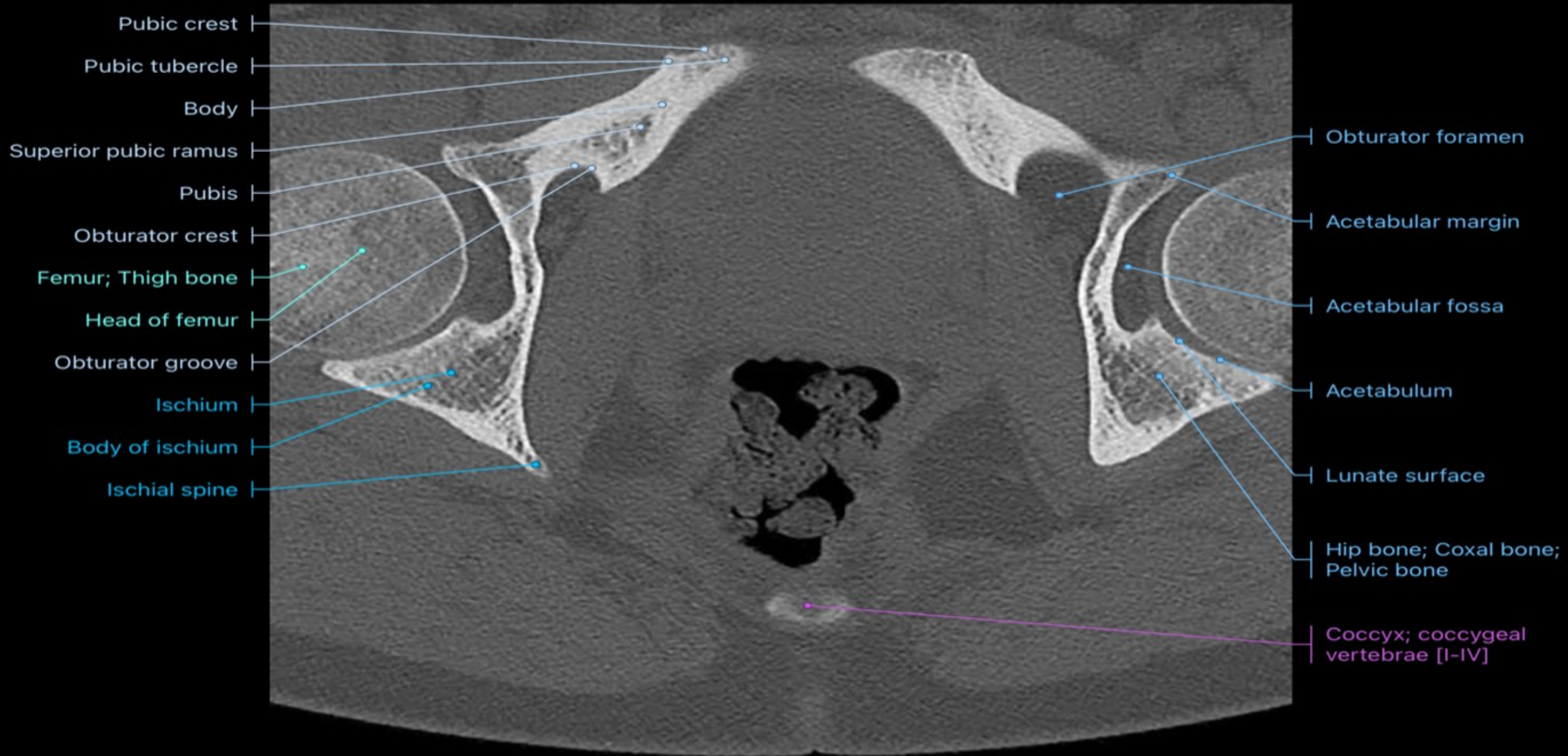
Lunate surface

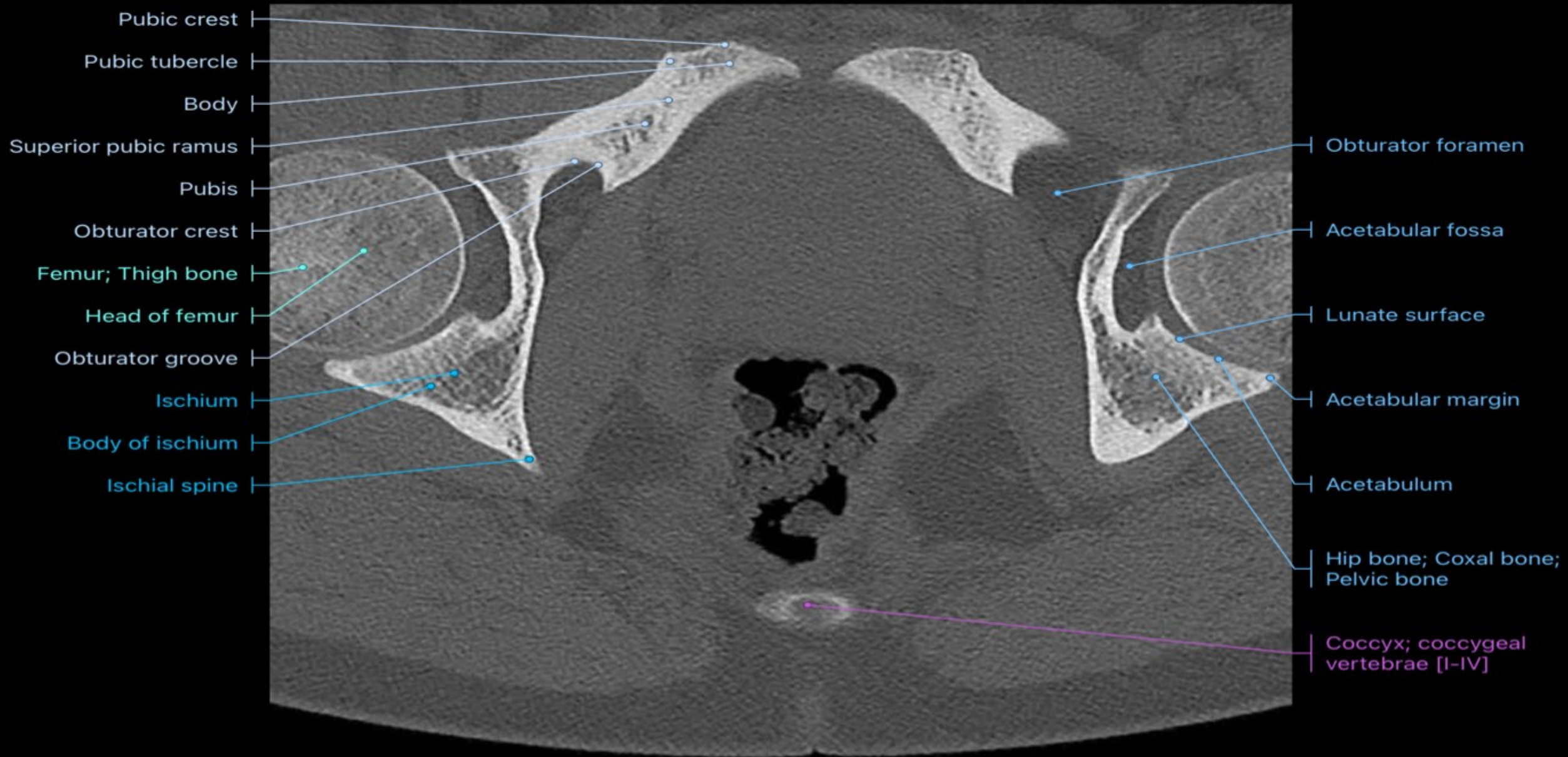
Hip bone; Coxal bone;
Pelvic bone

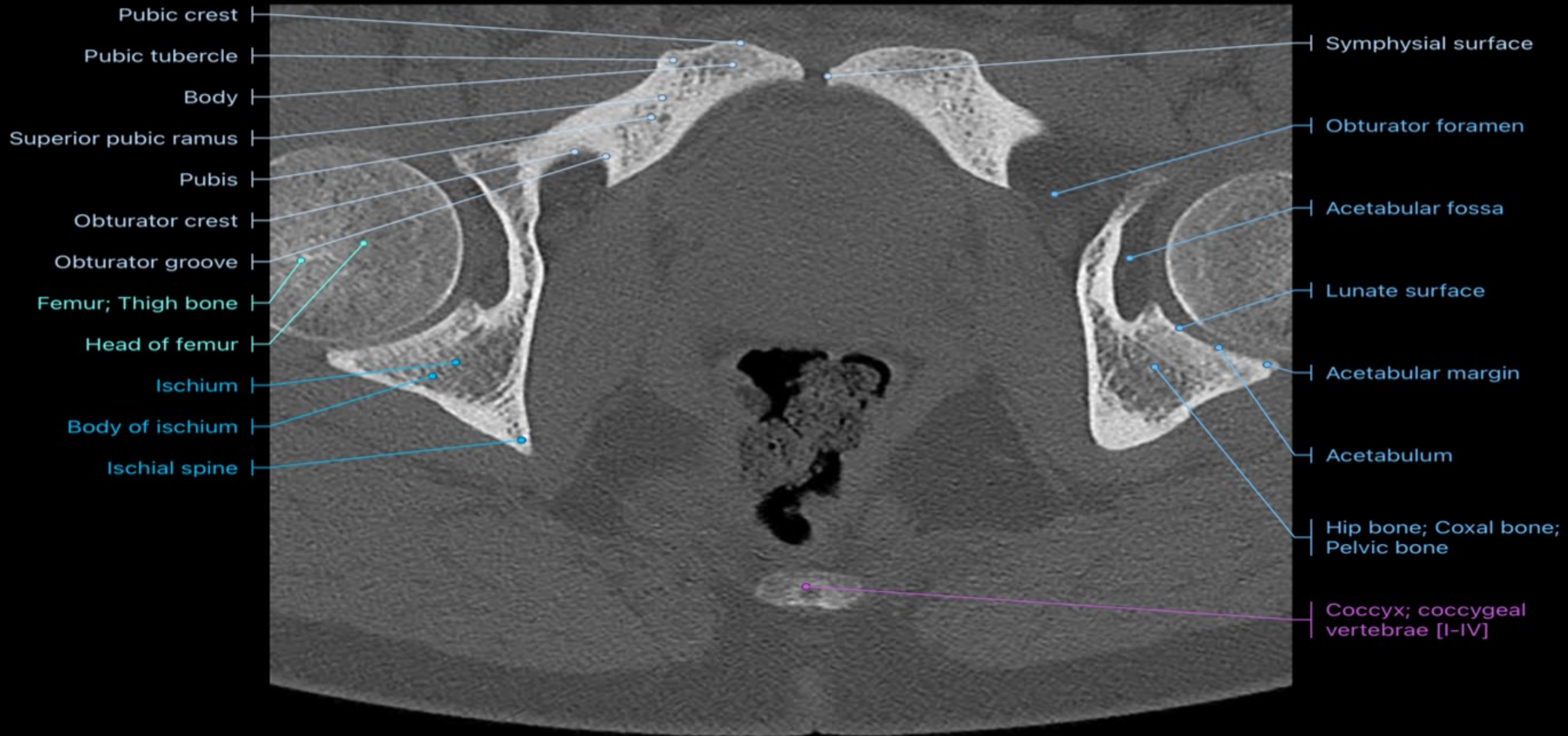
Coccyx; coccygeal
vertebrae [I-IV]

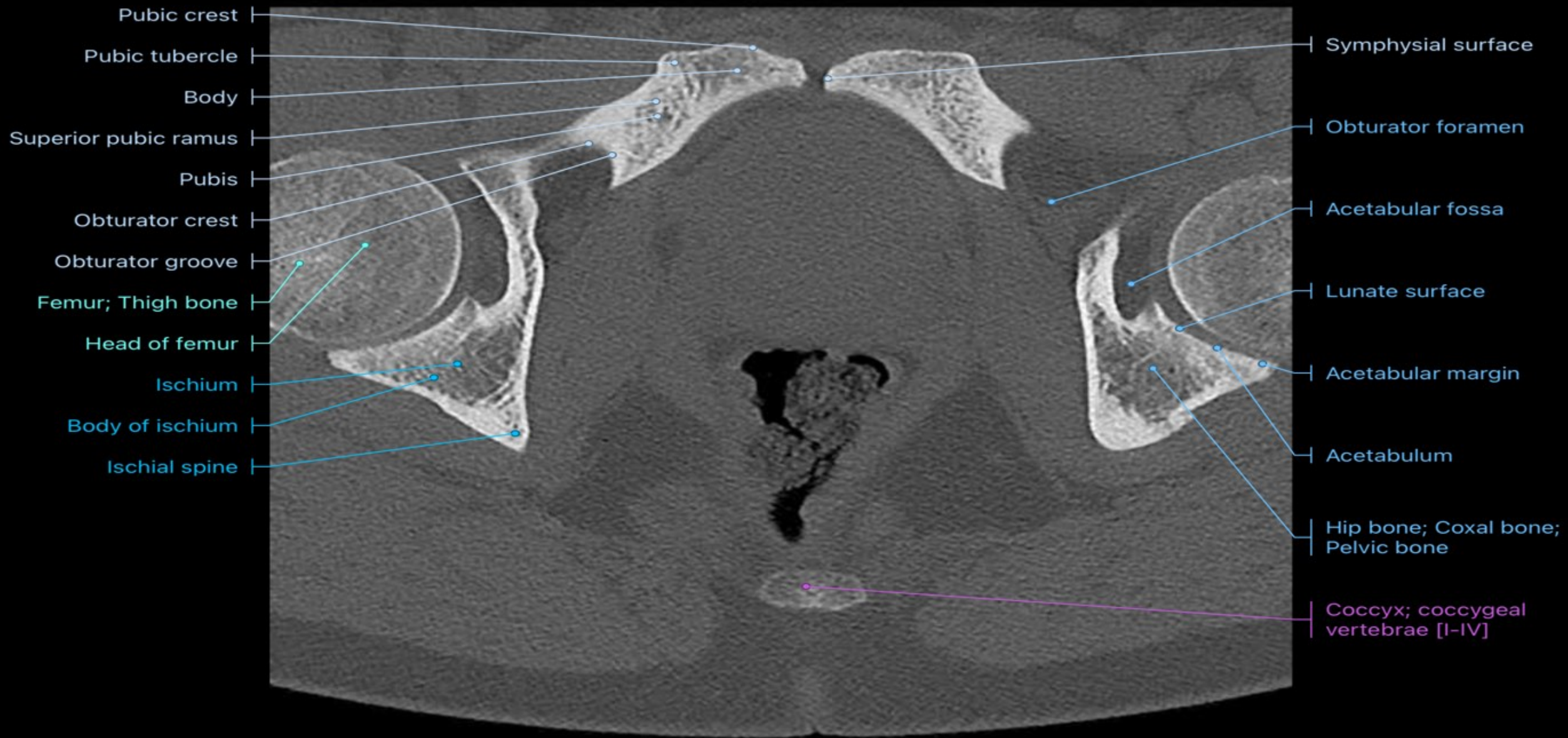


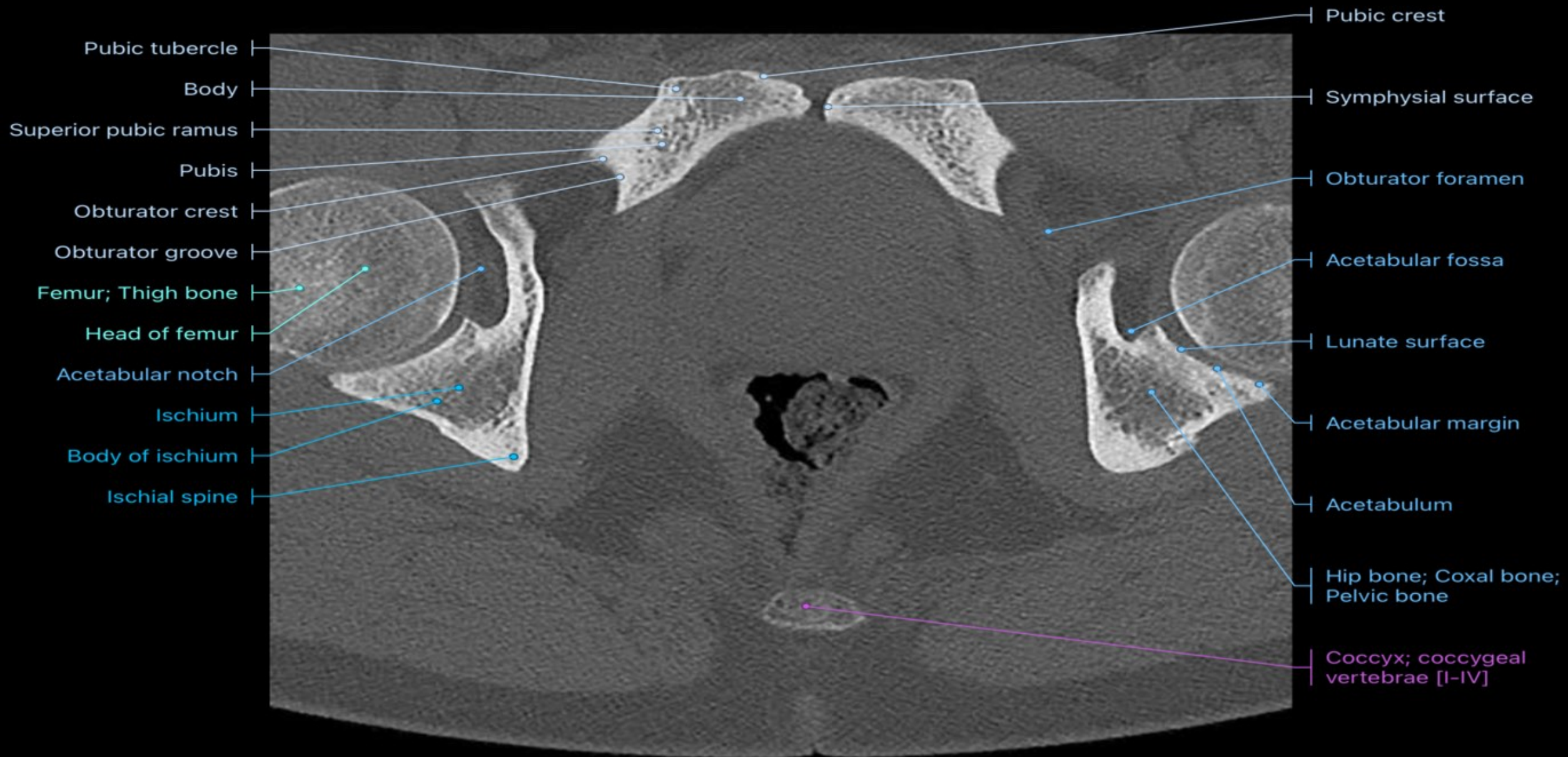


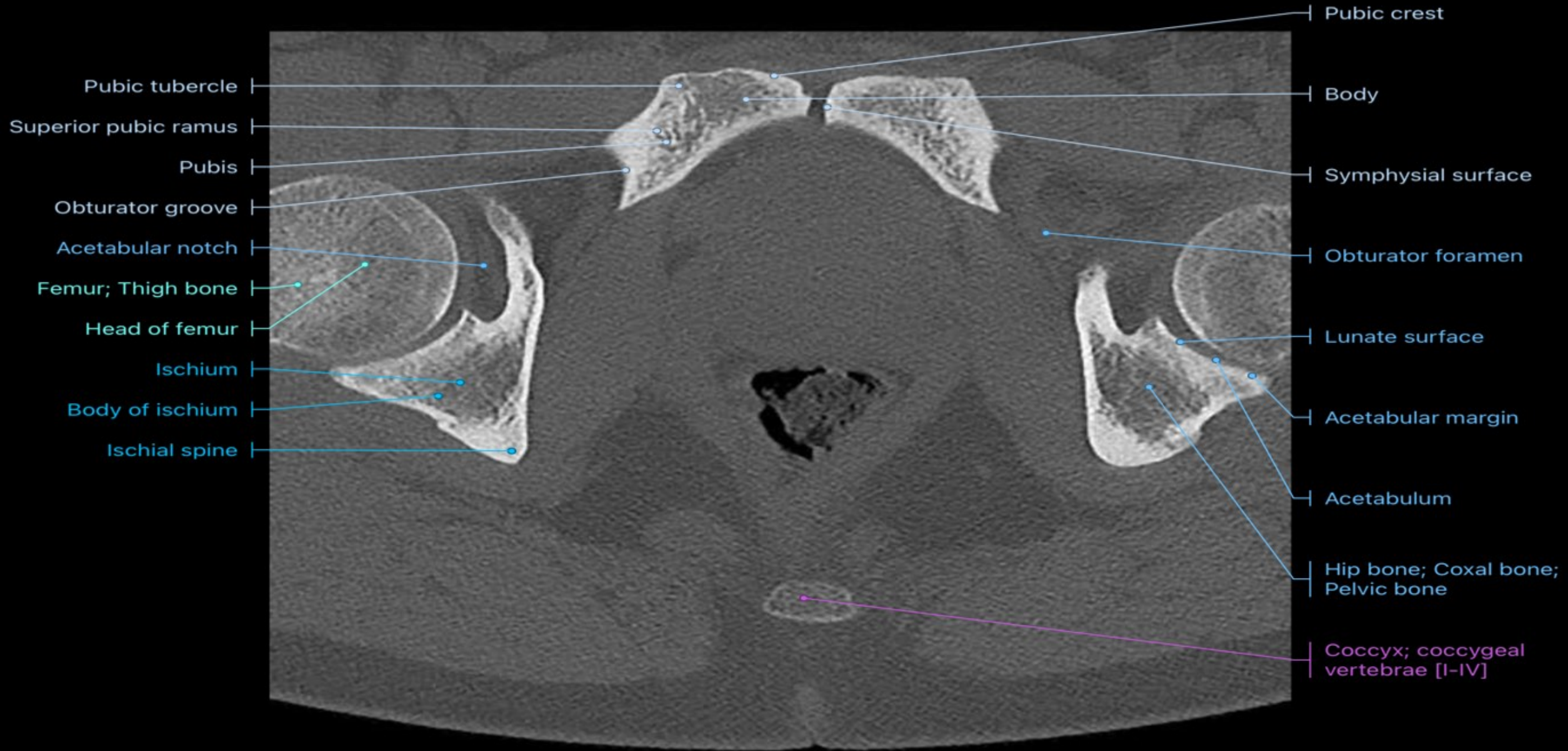


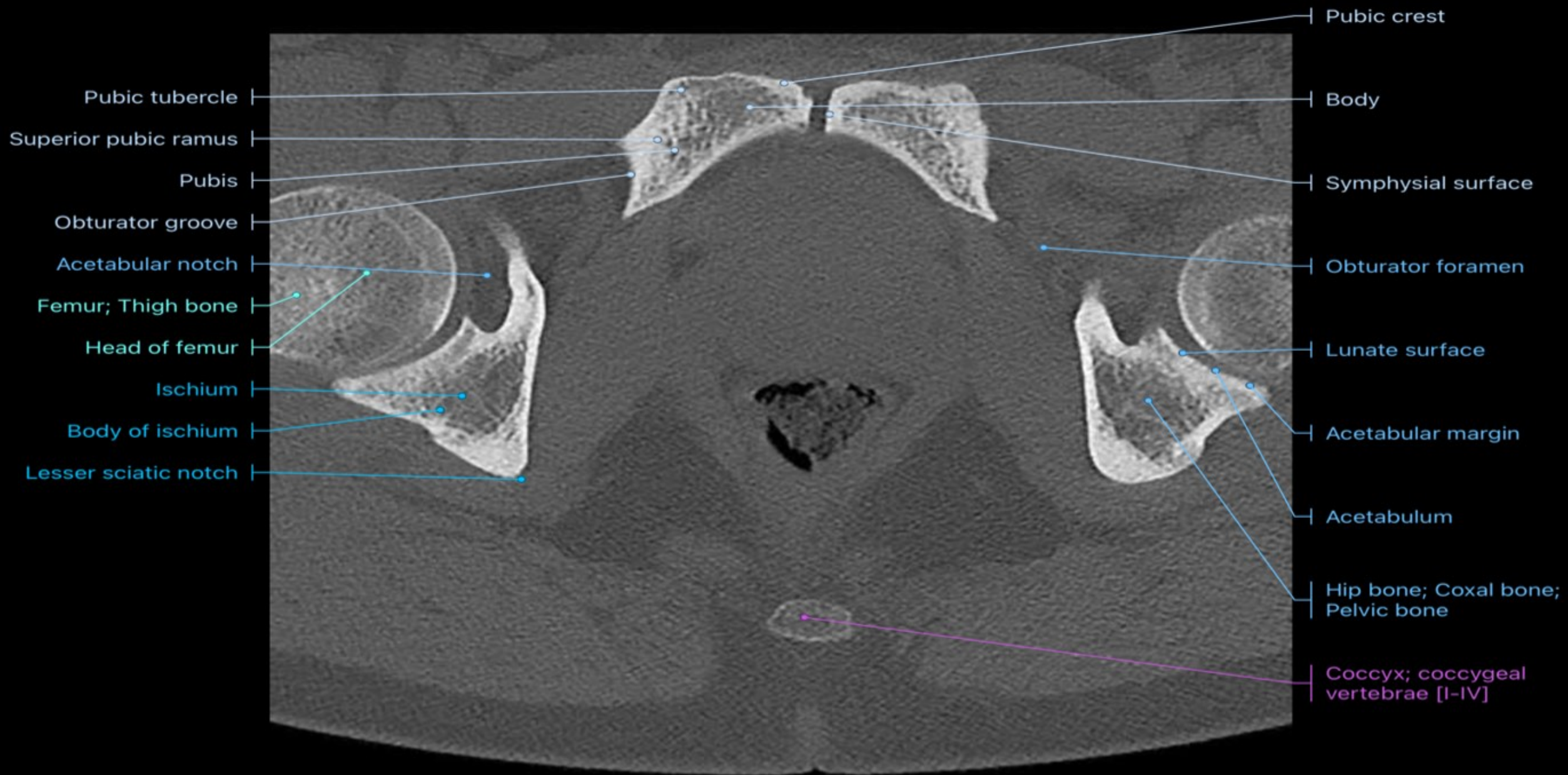


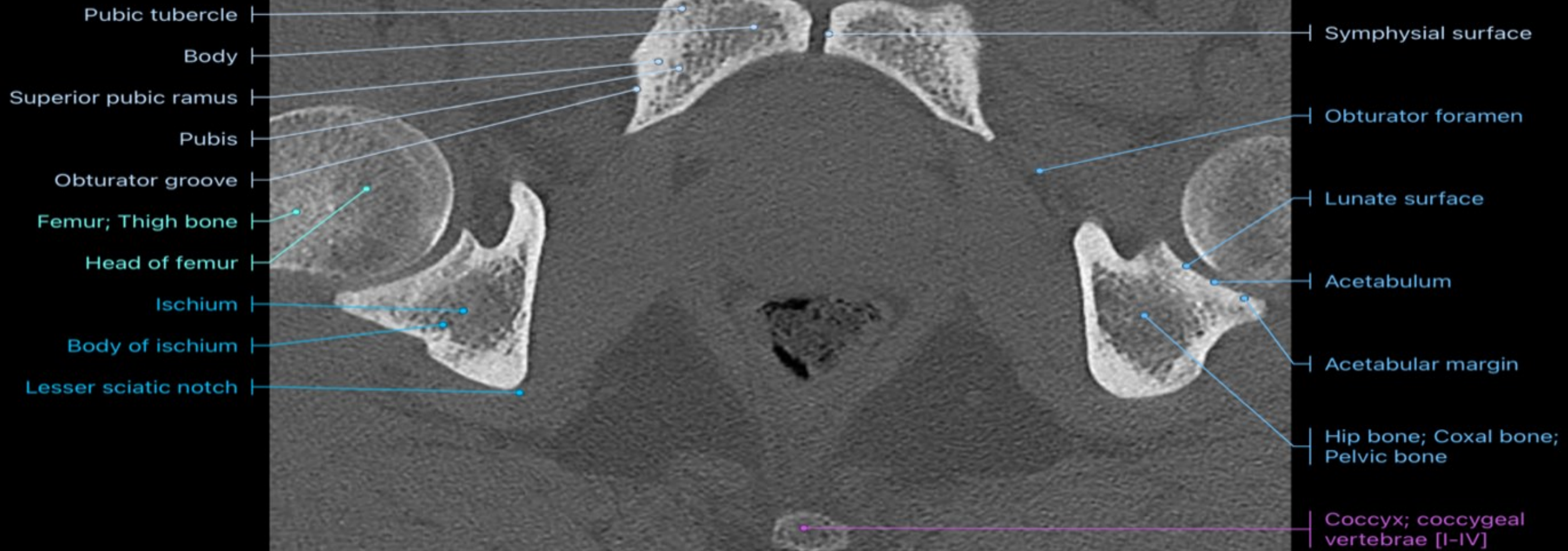


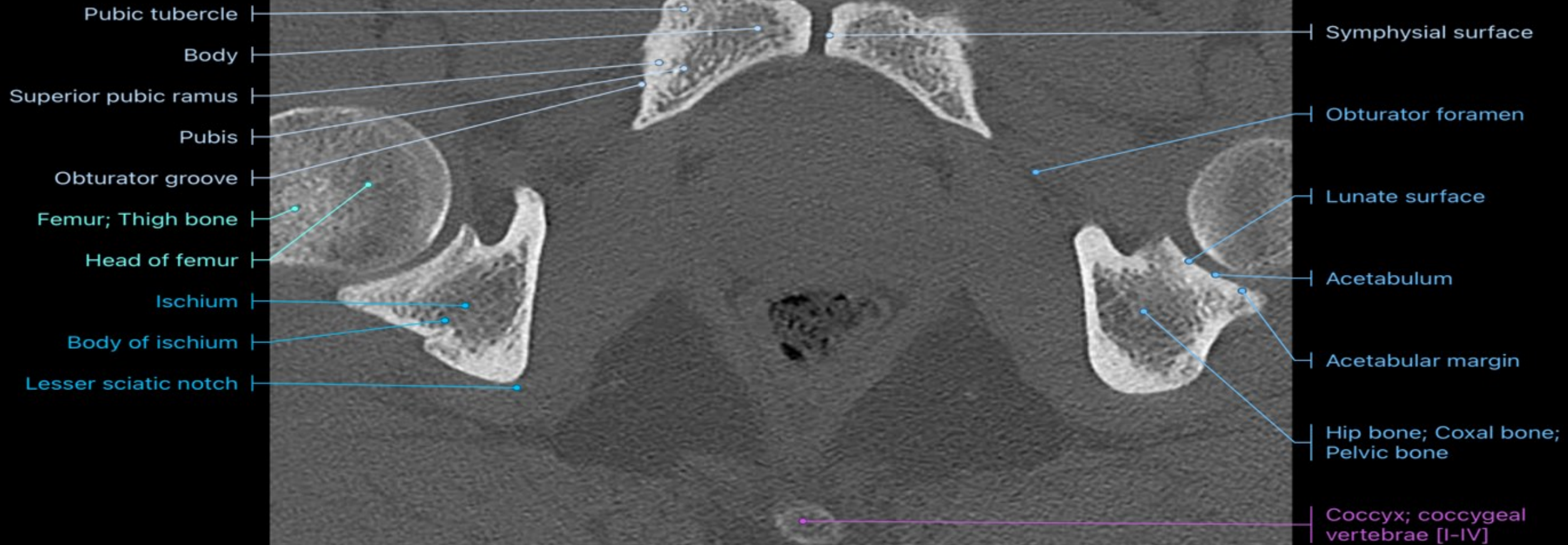


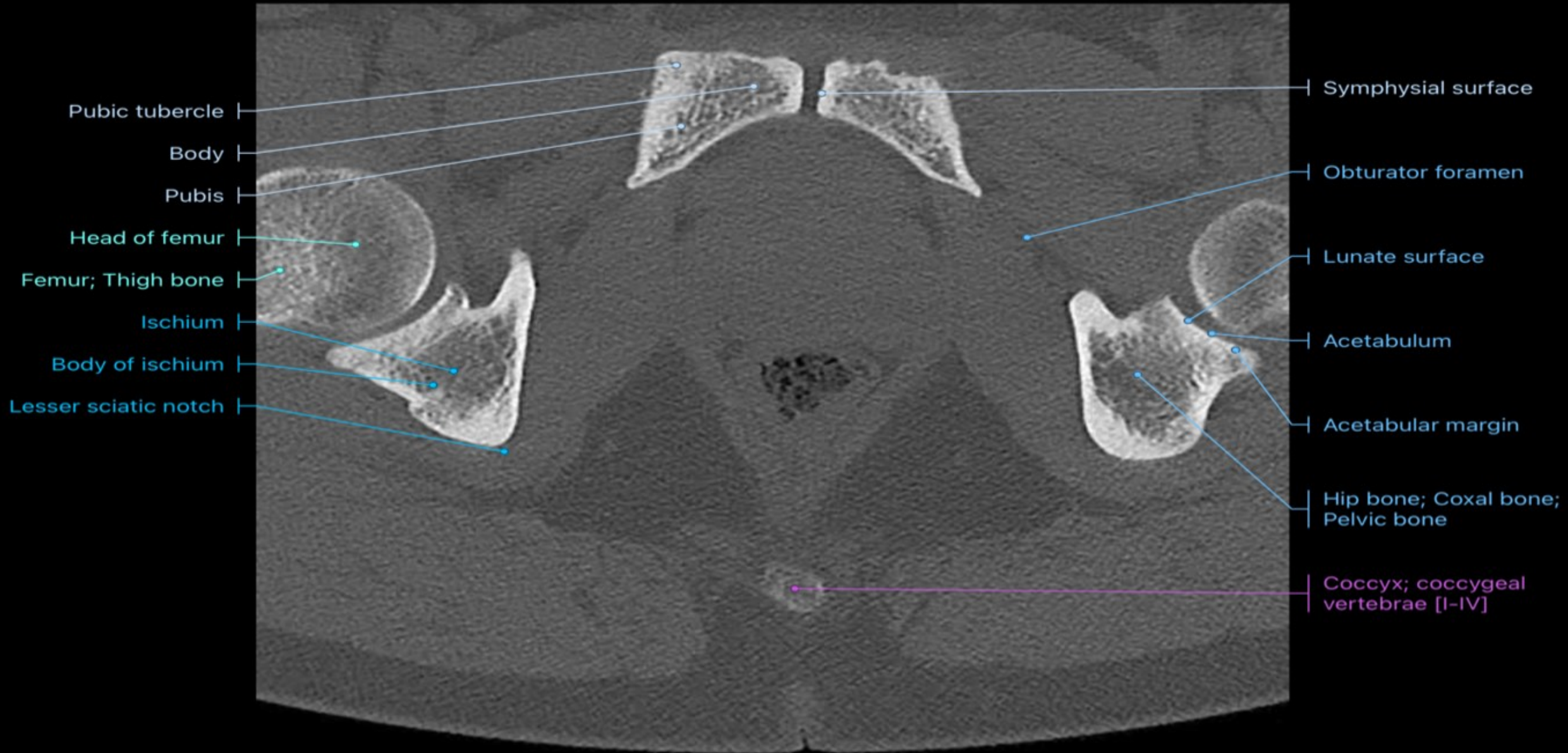


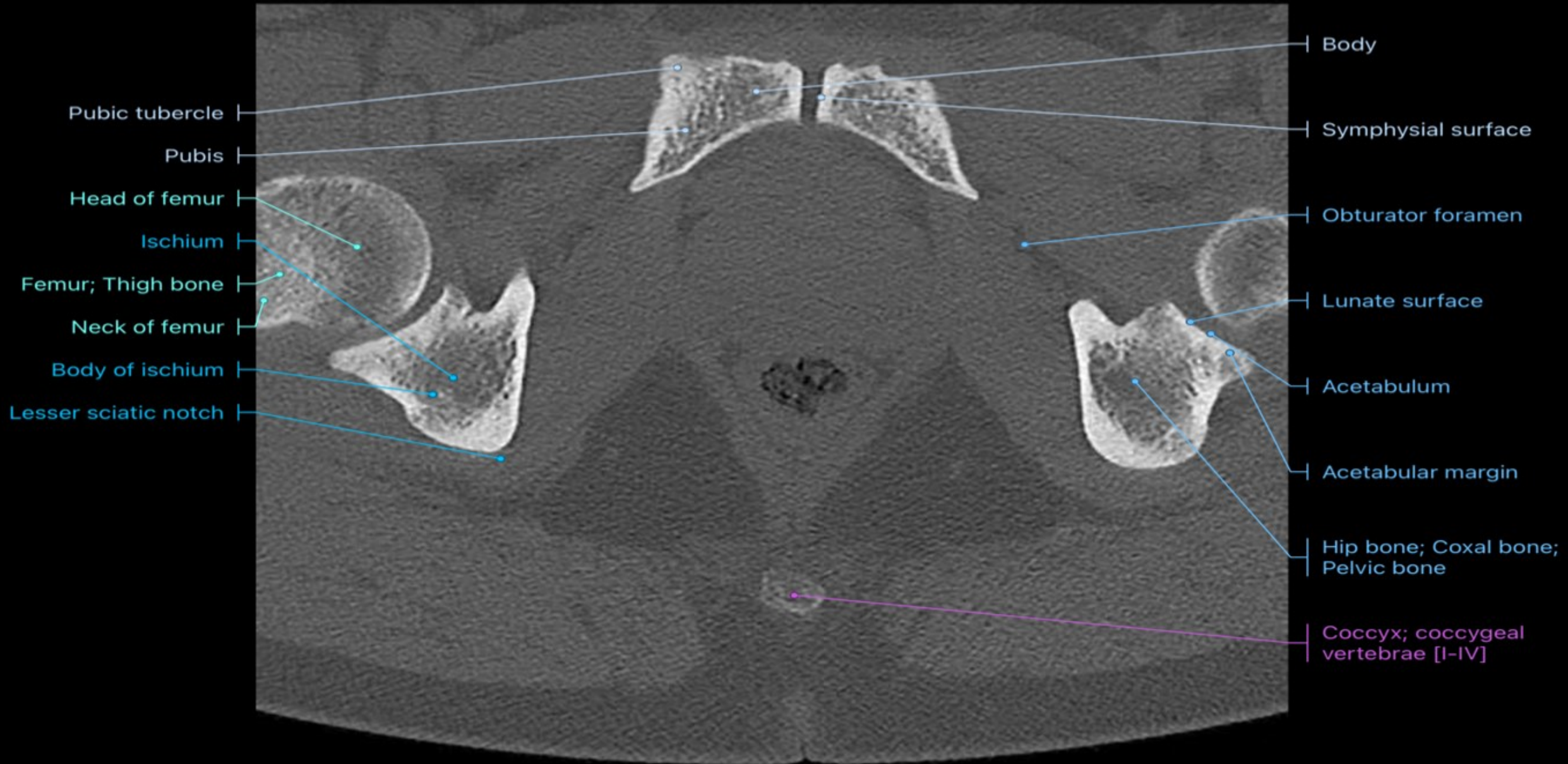


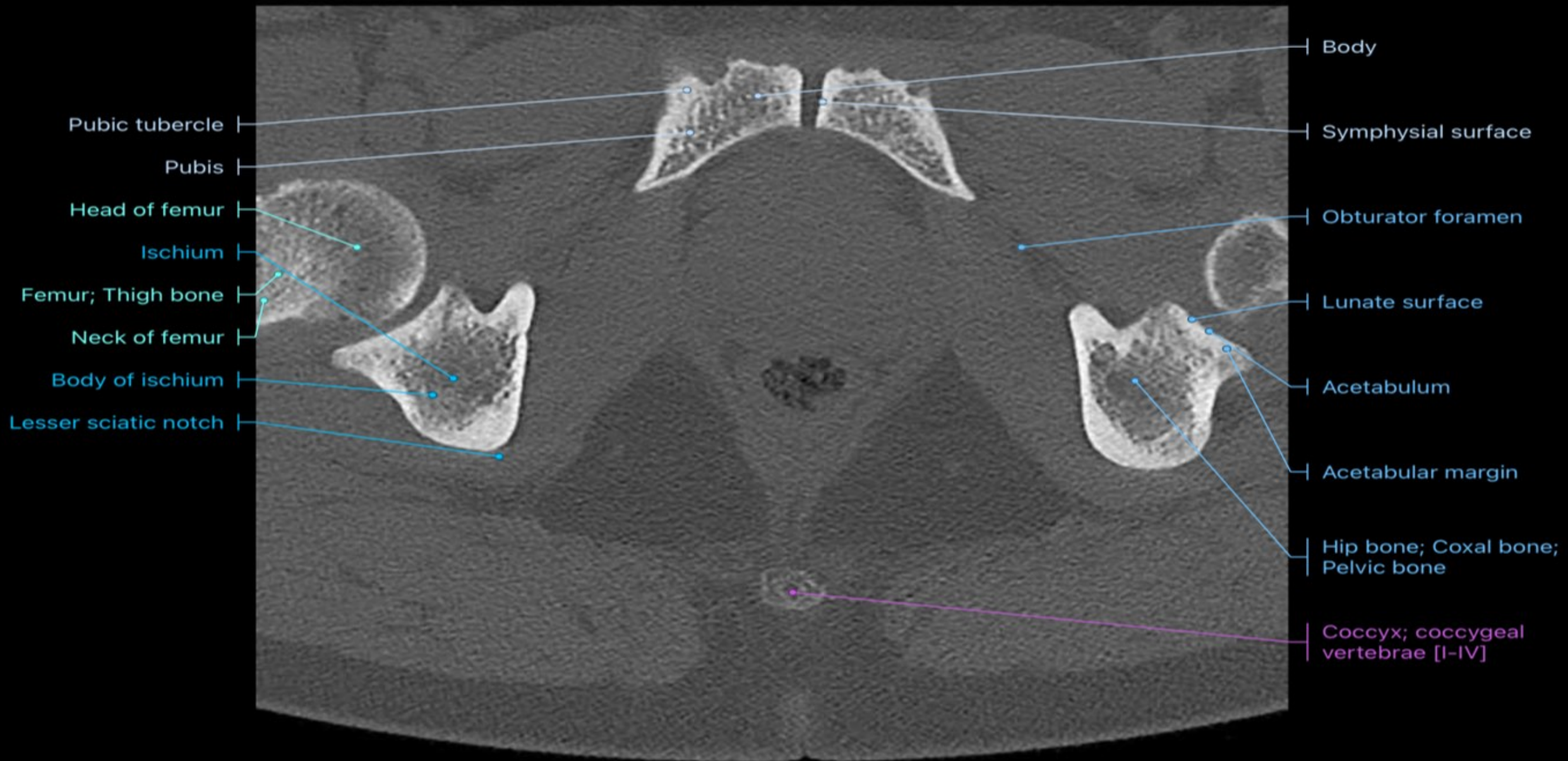


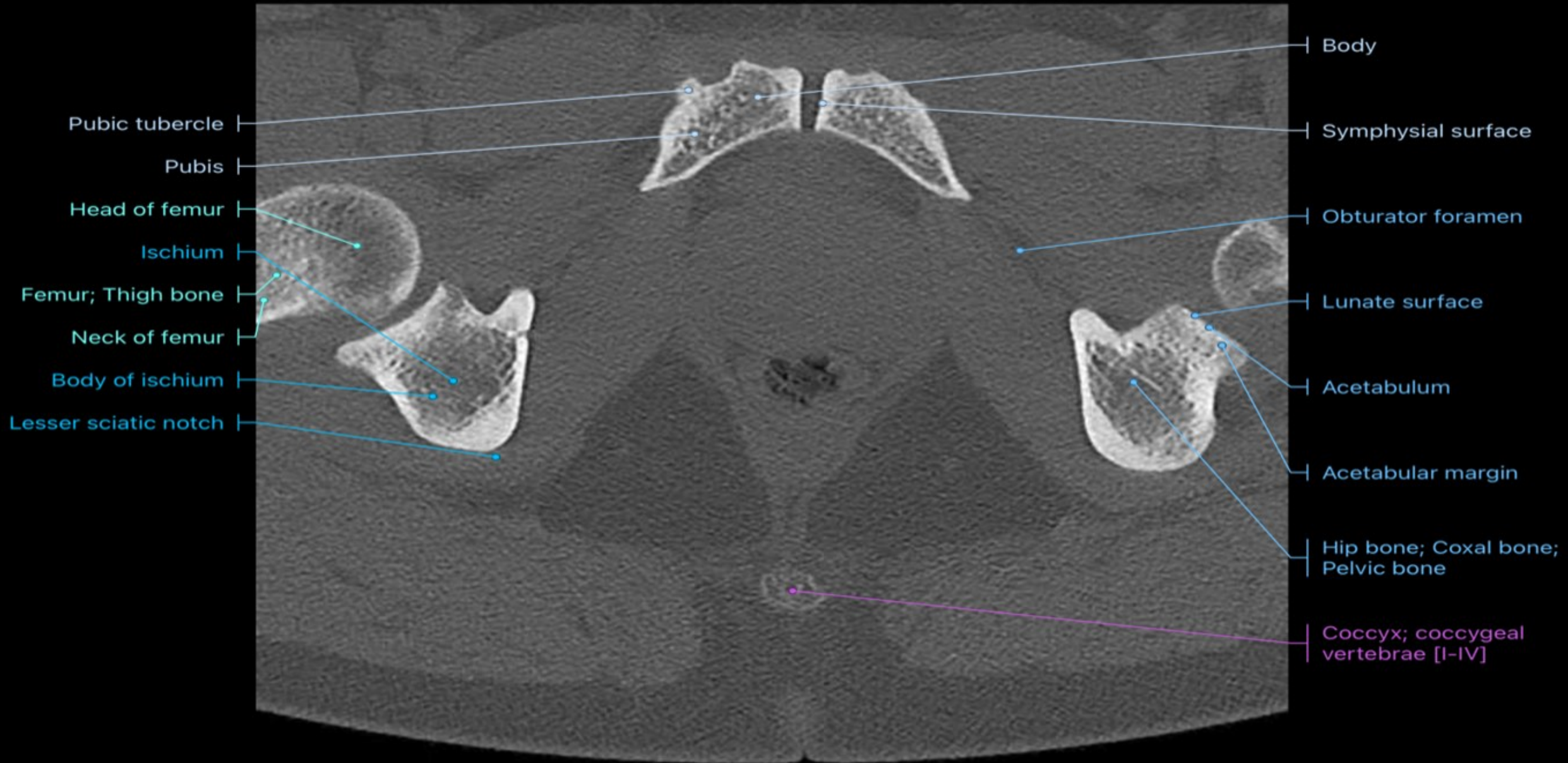


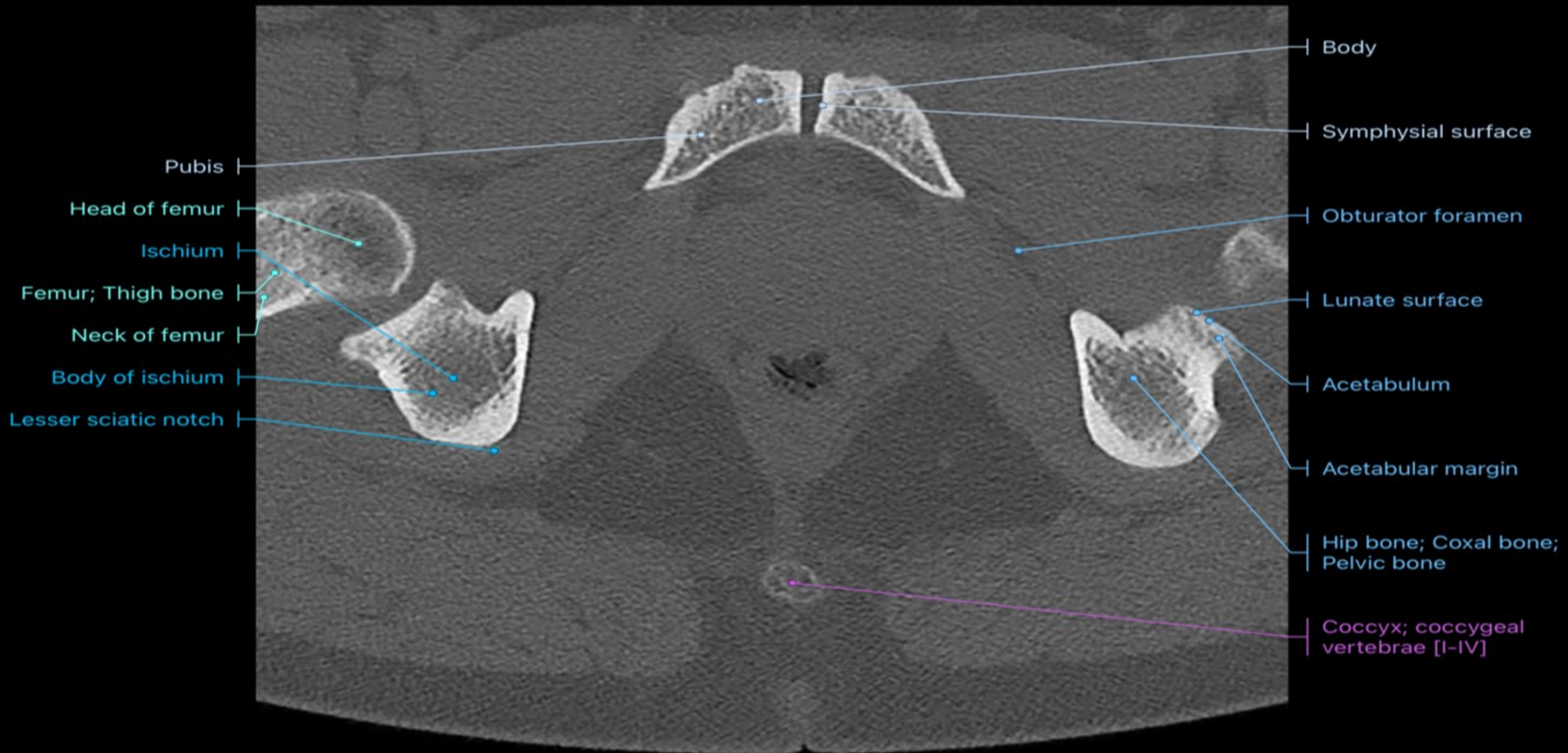


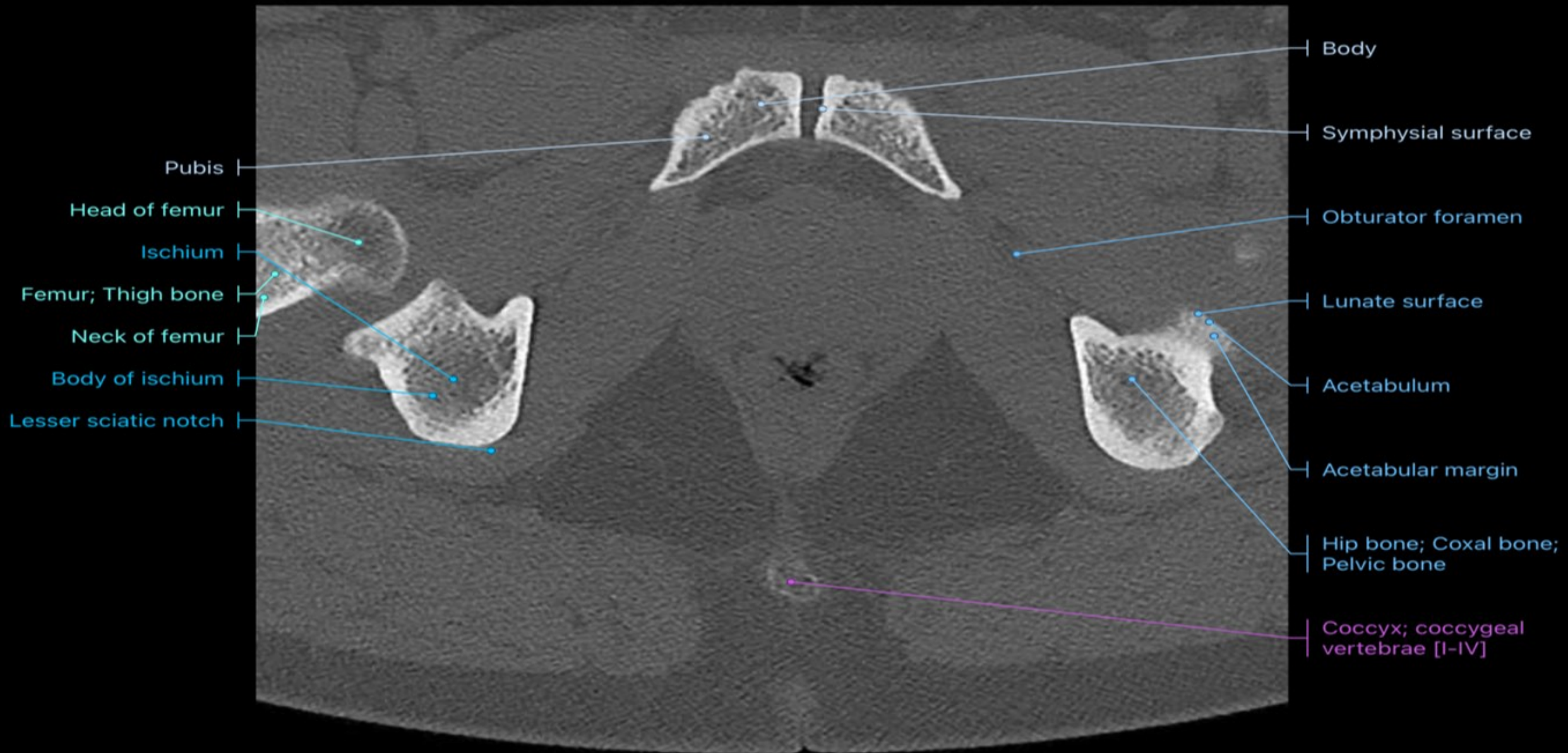


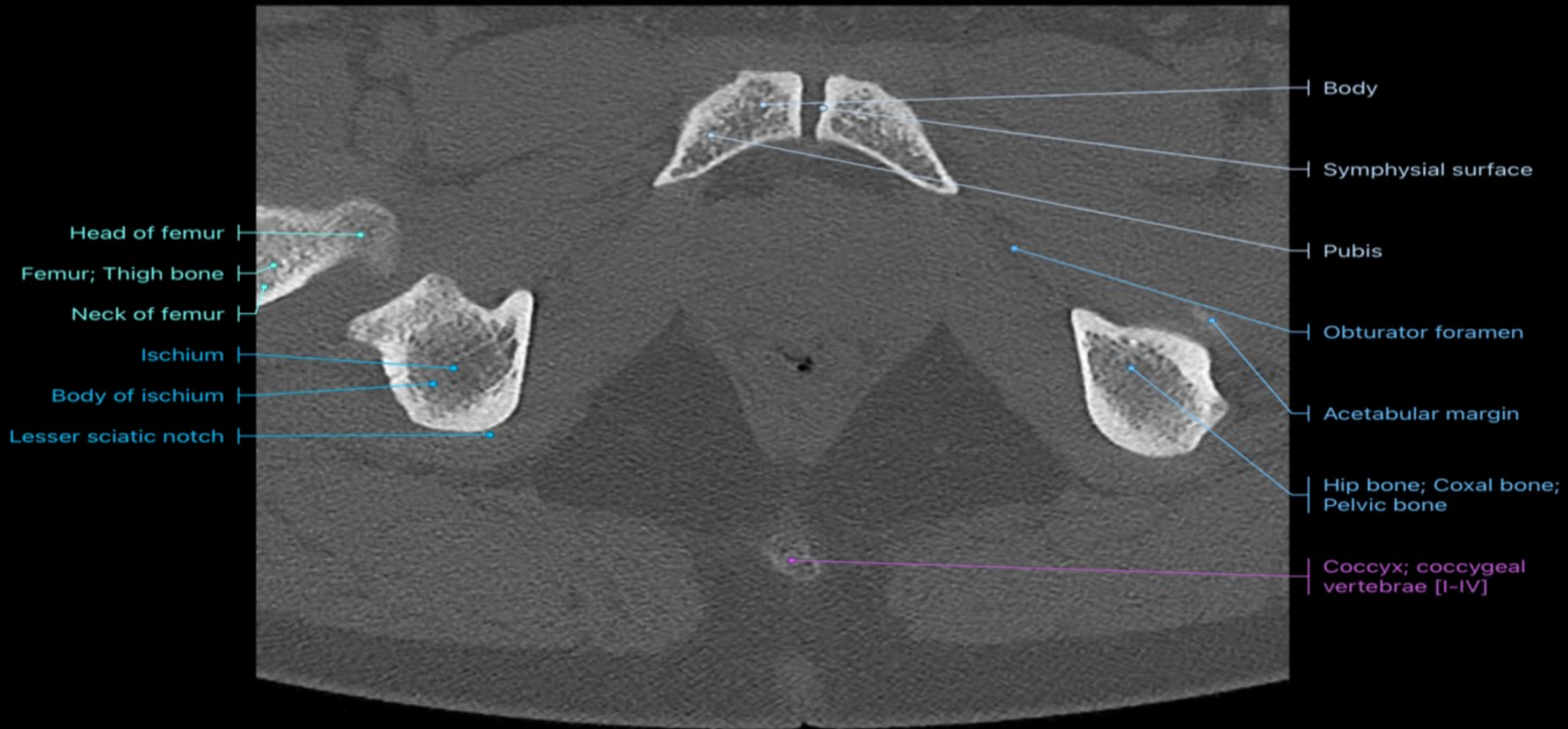


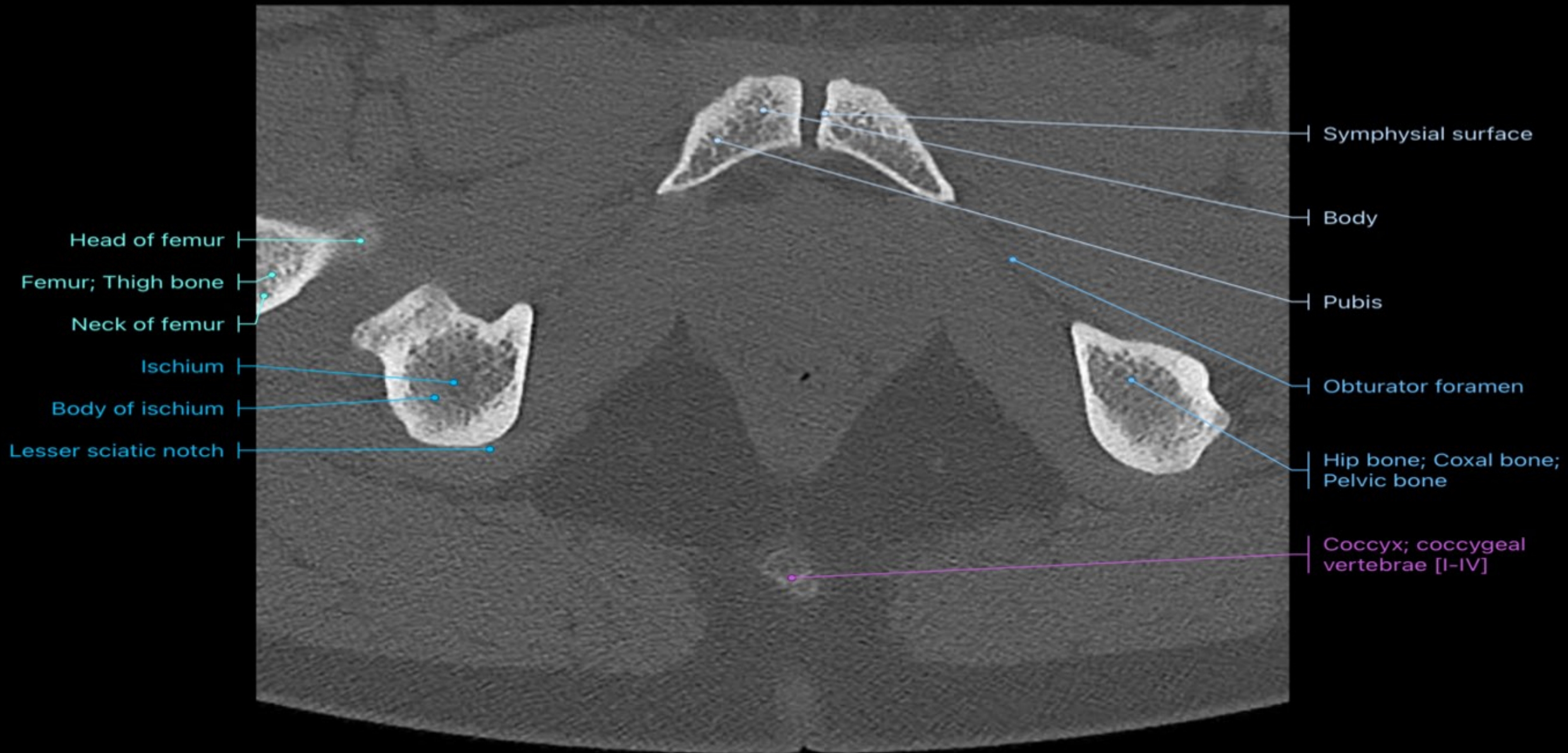


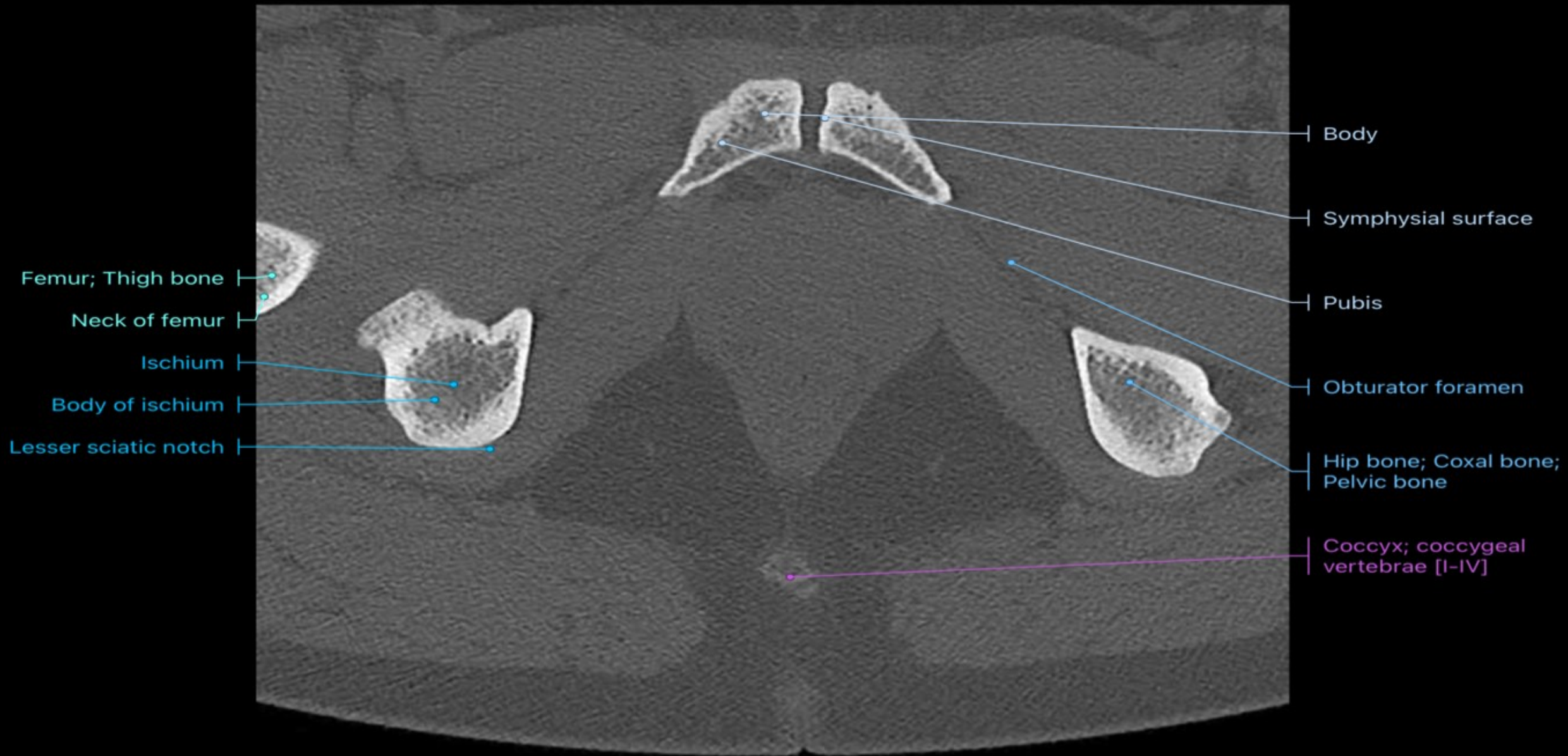


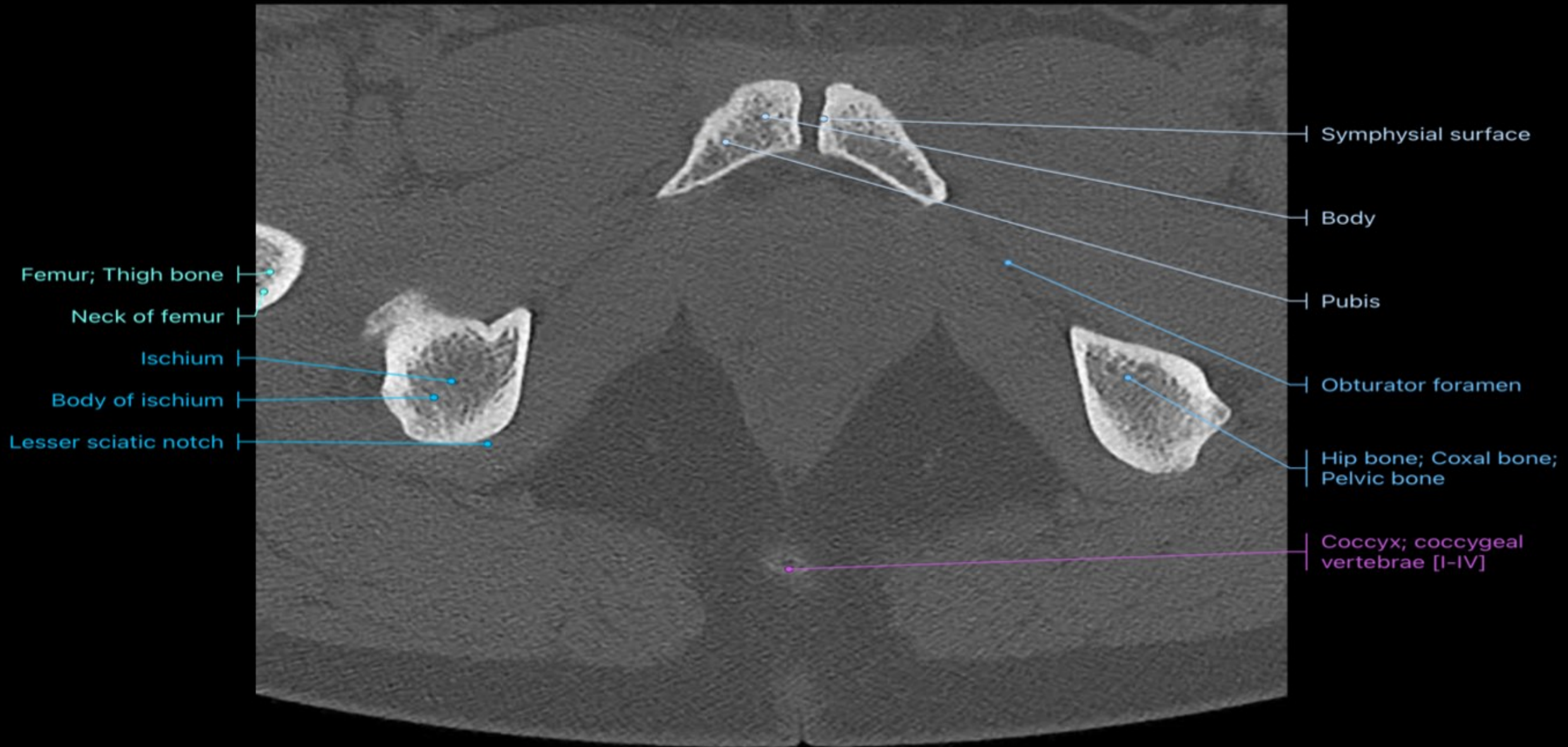


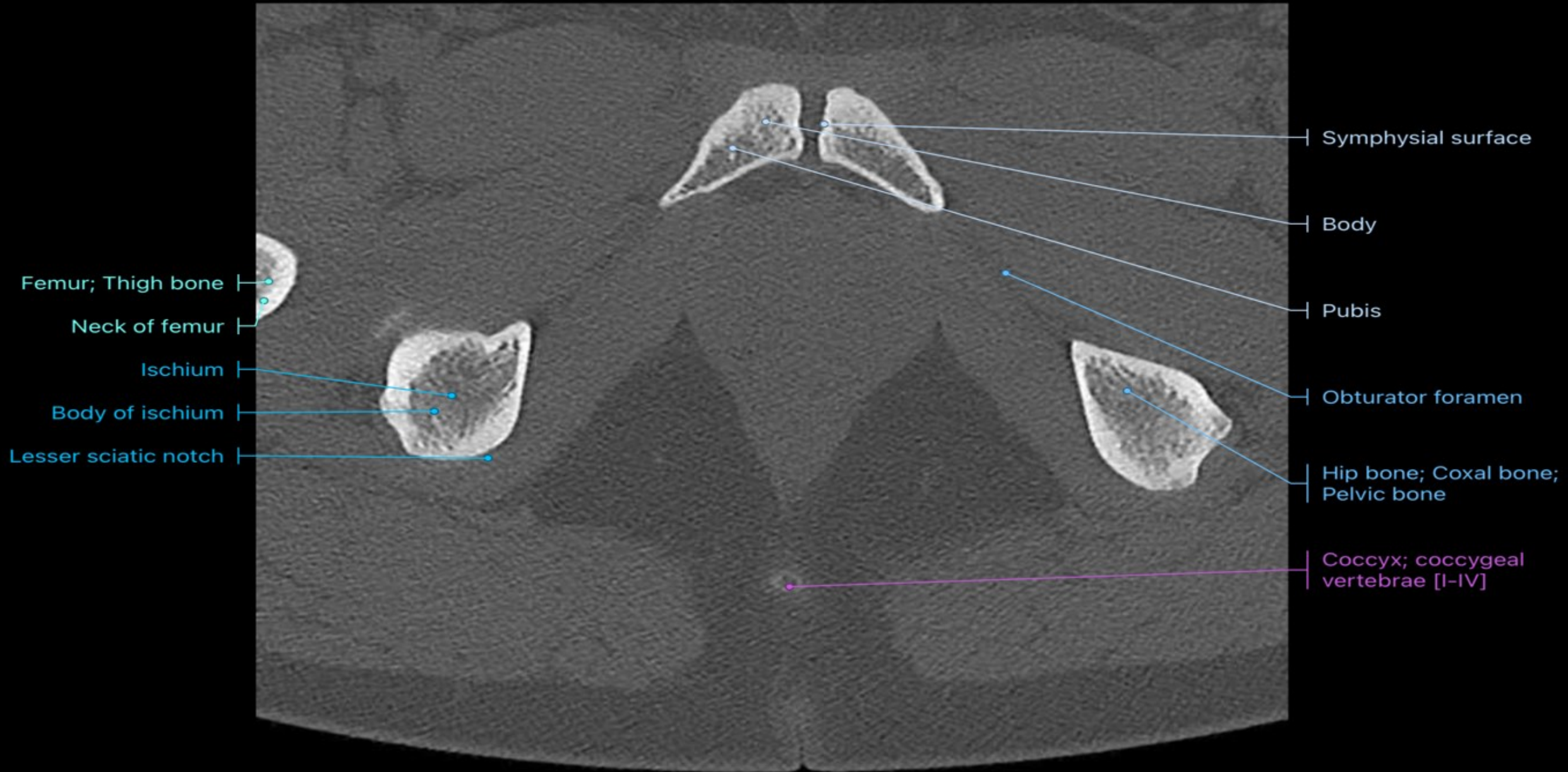


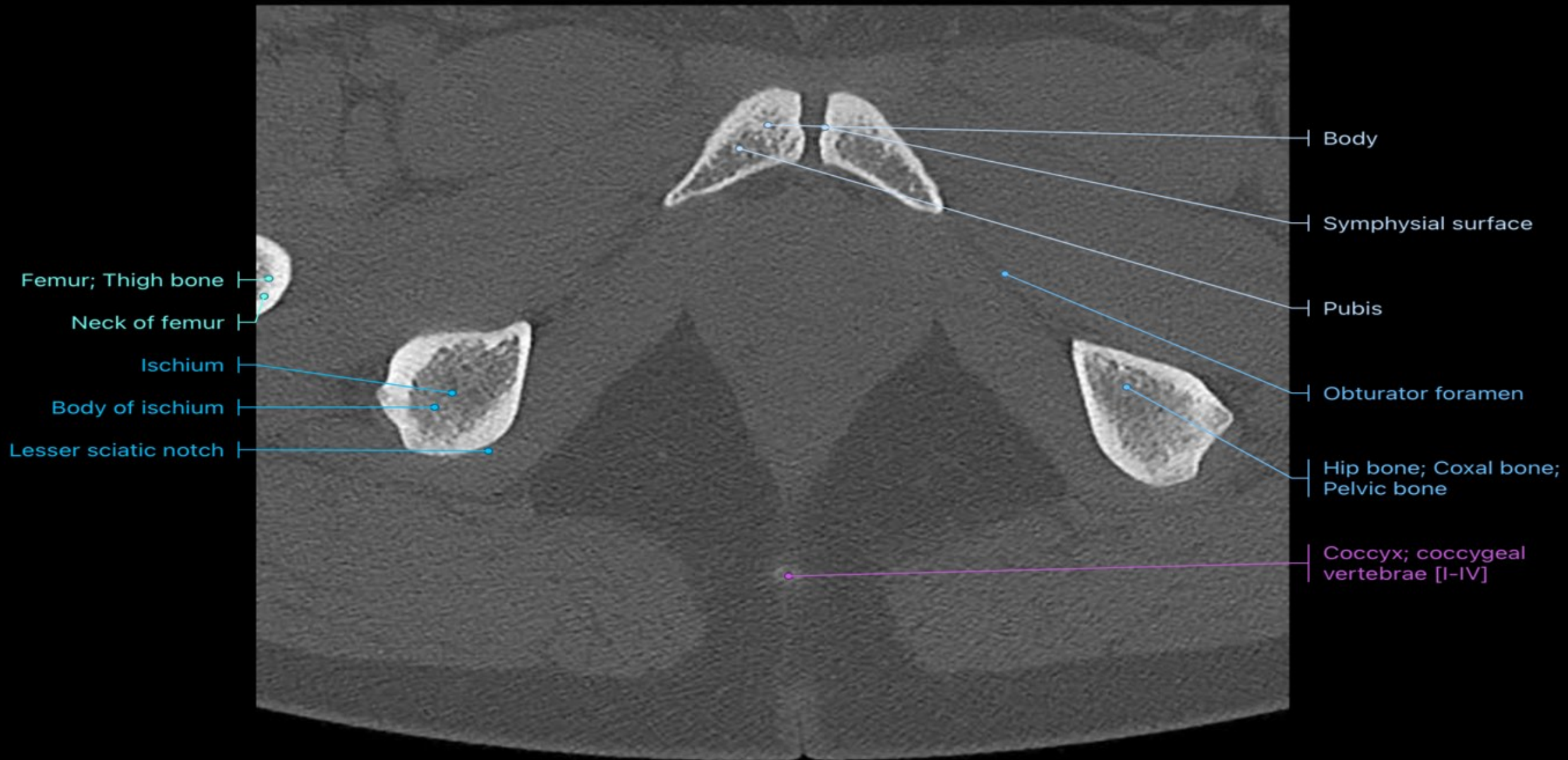


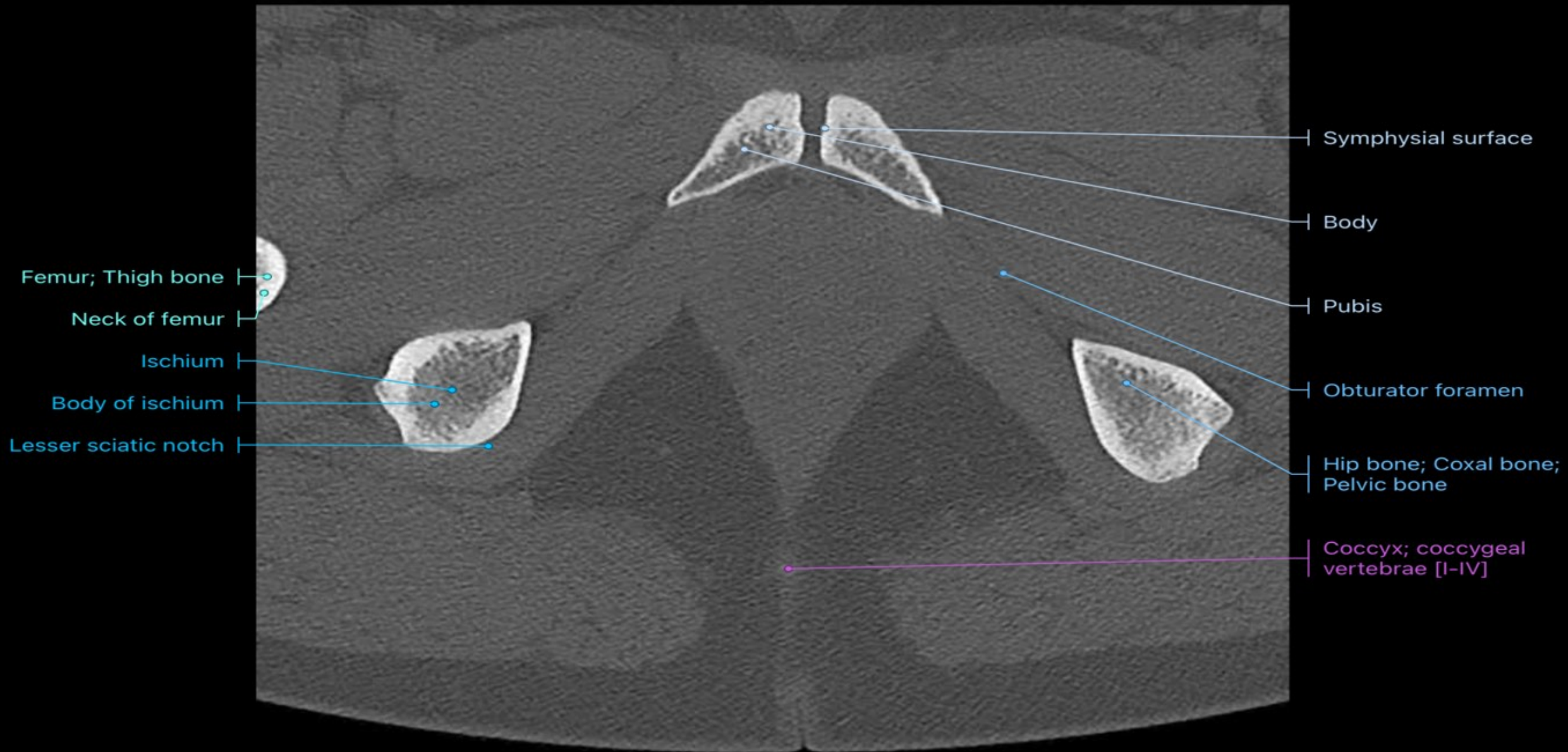


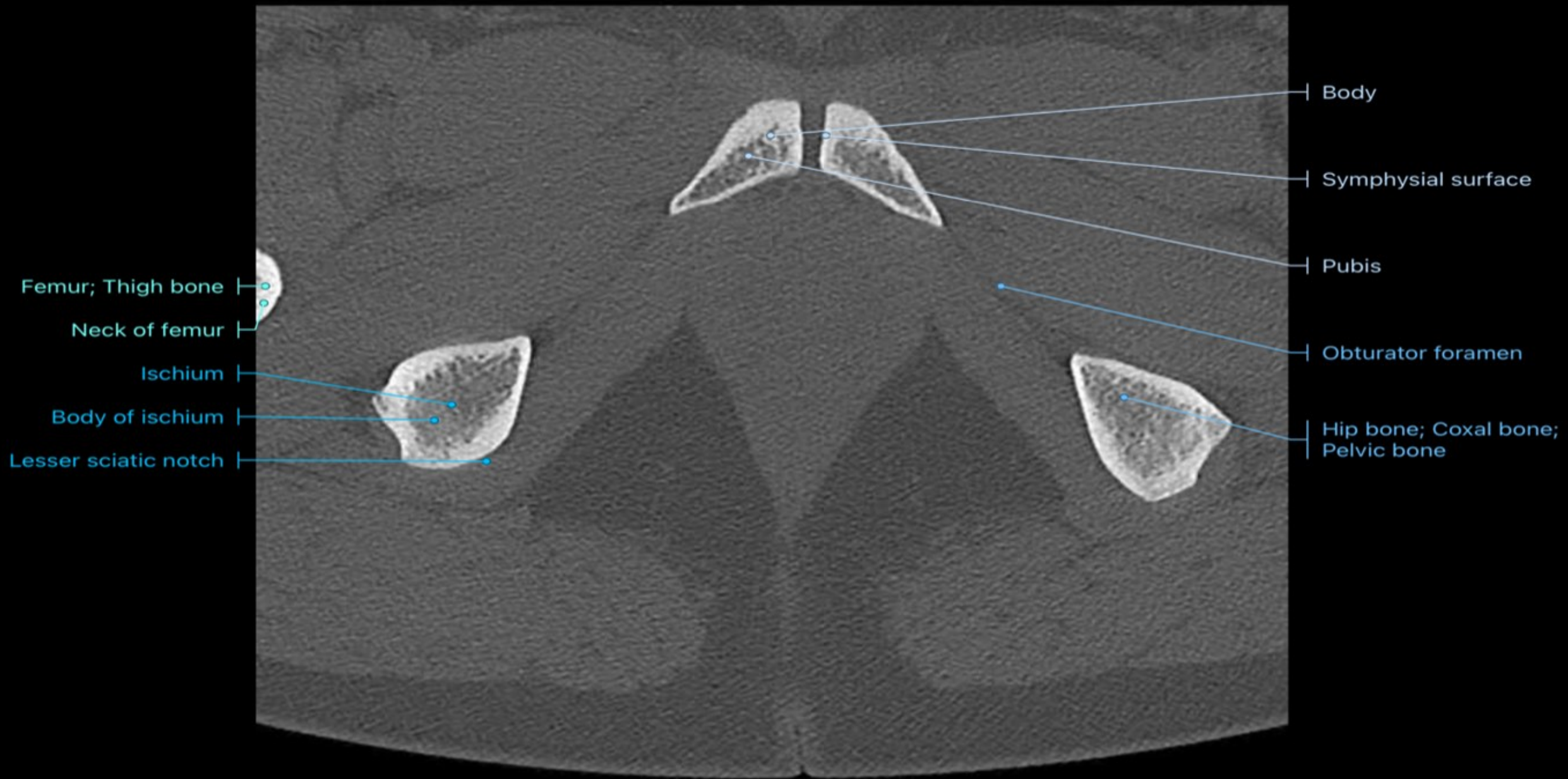


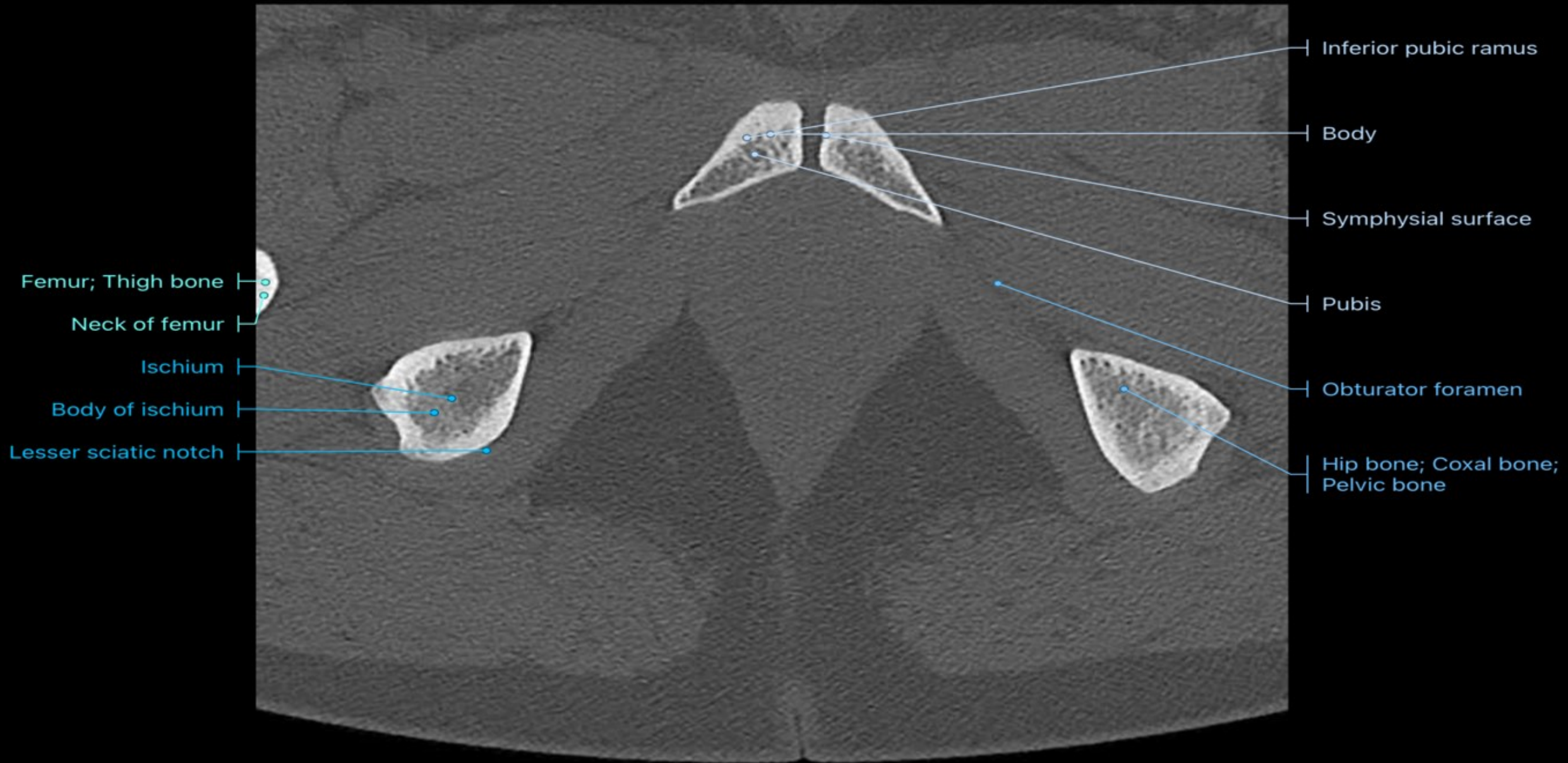


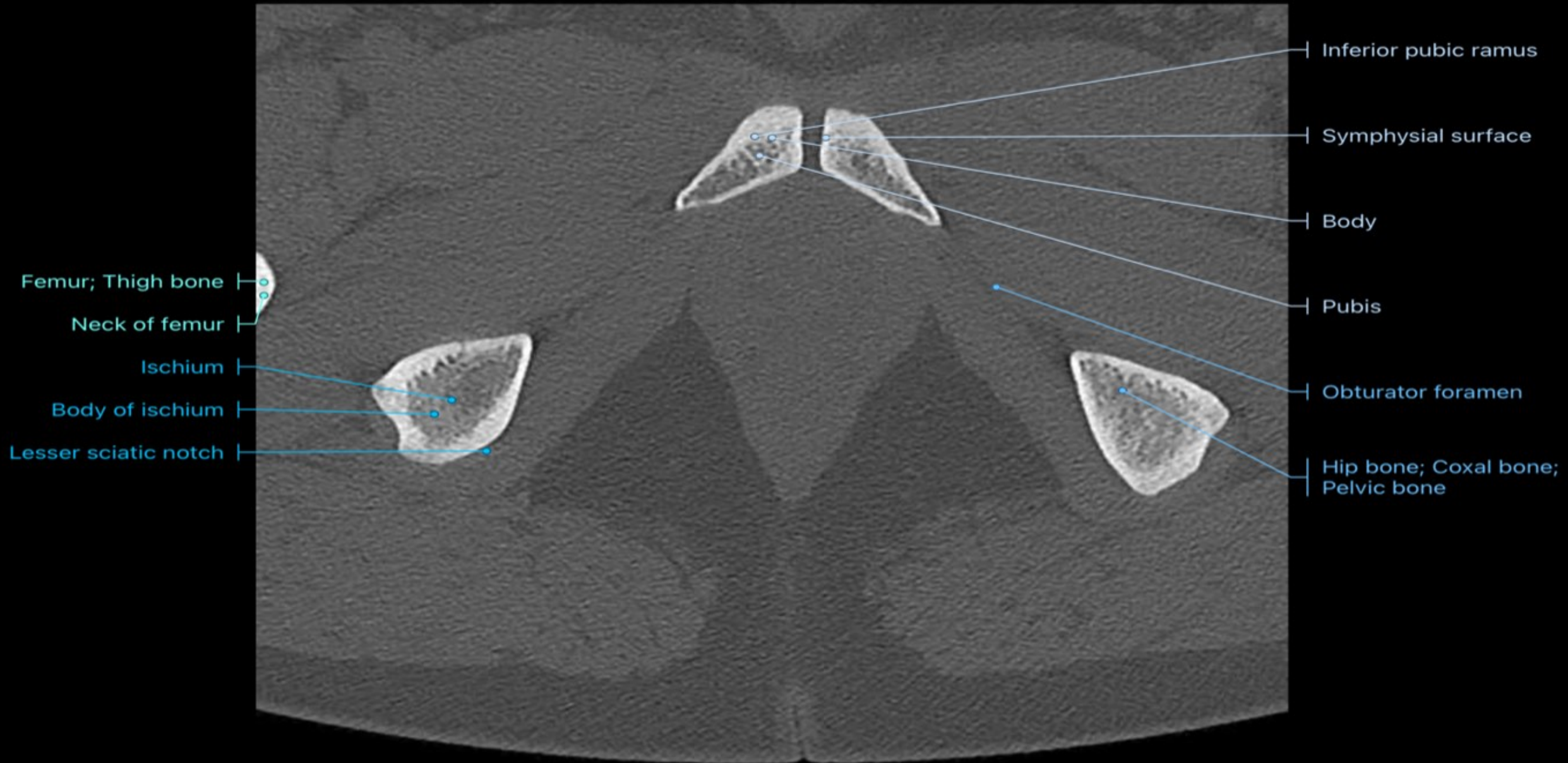












Thank you