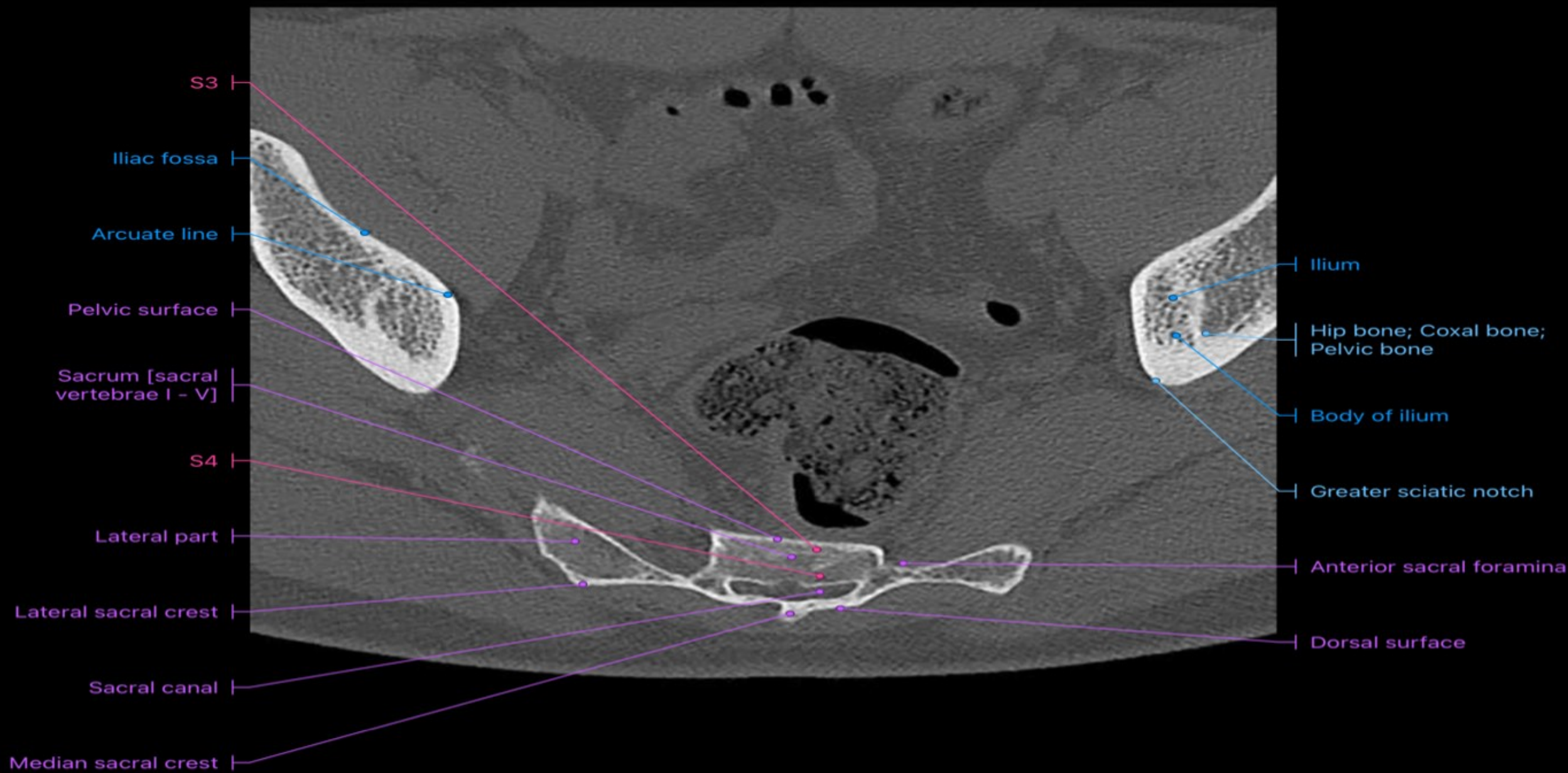
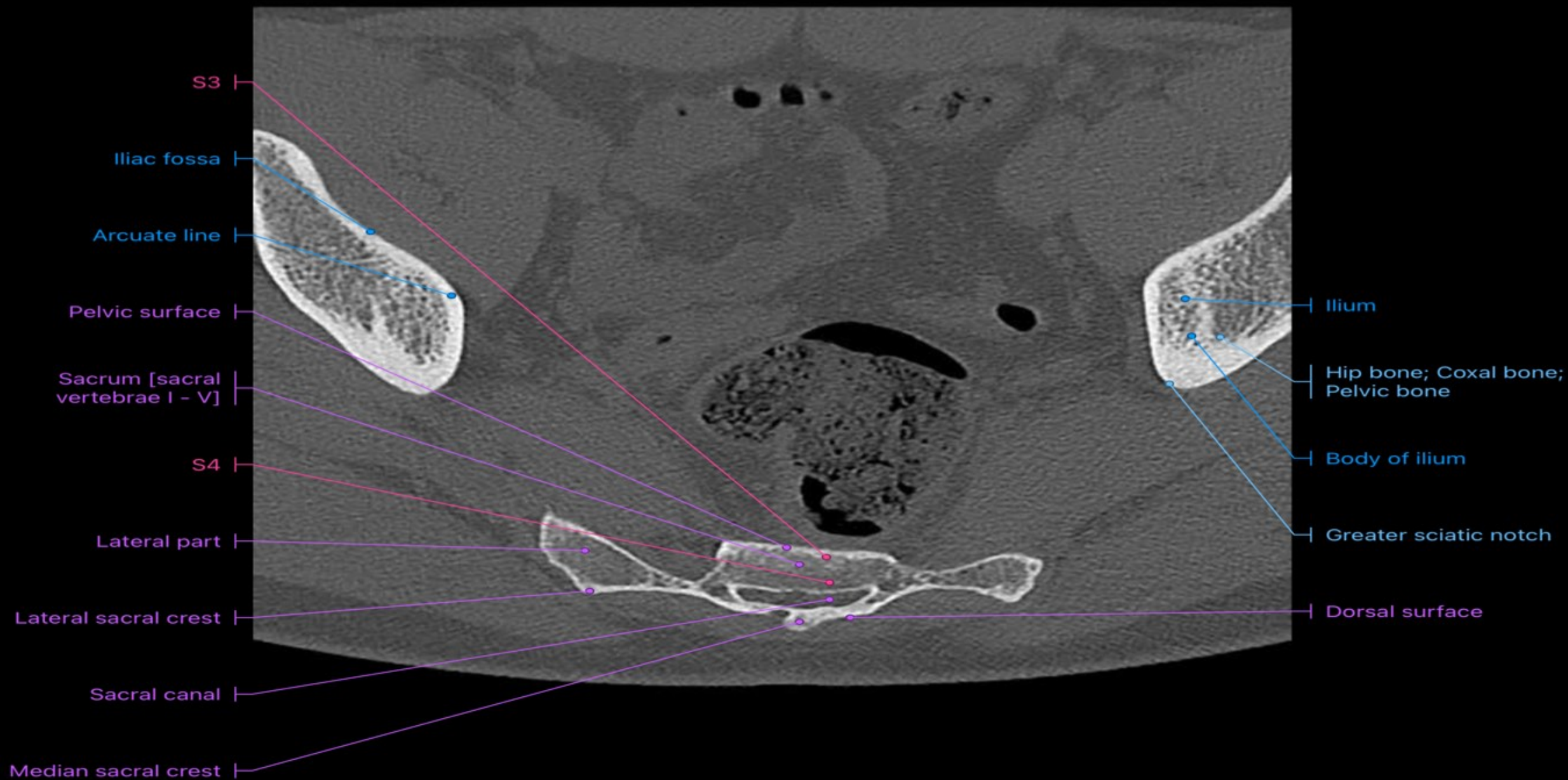
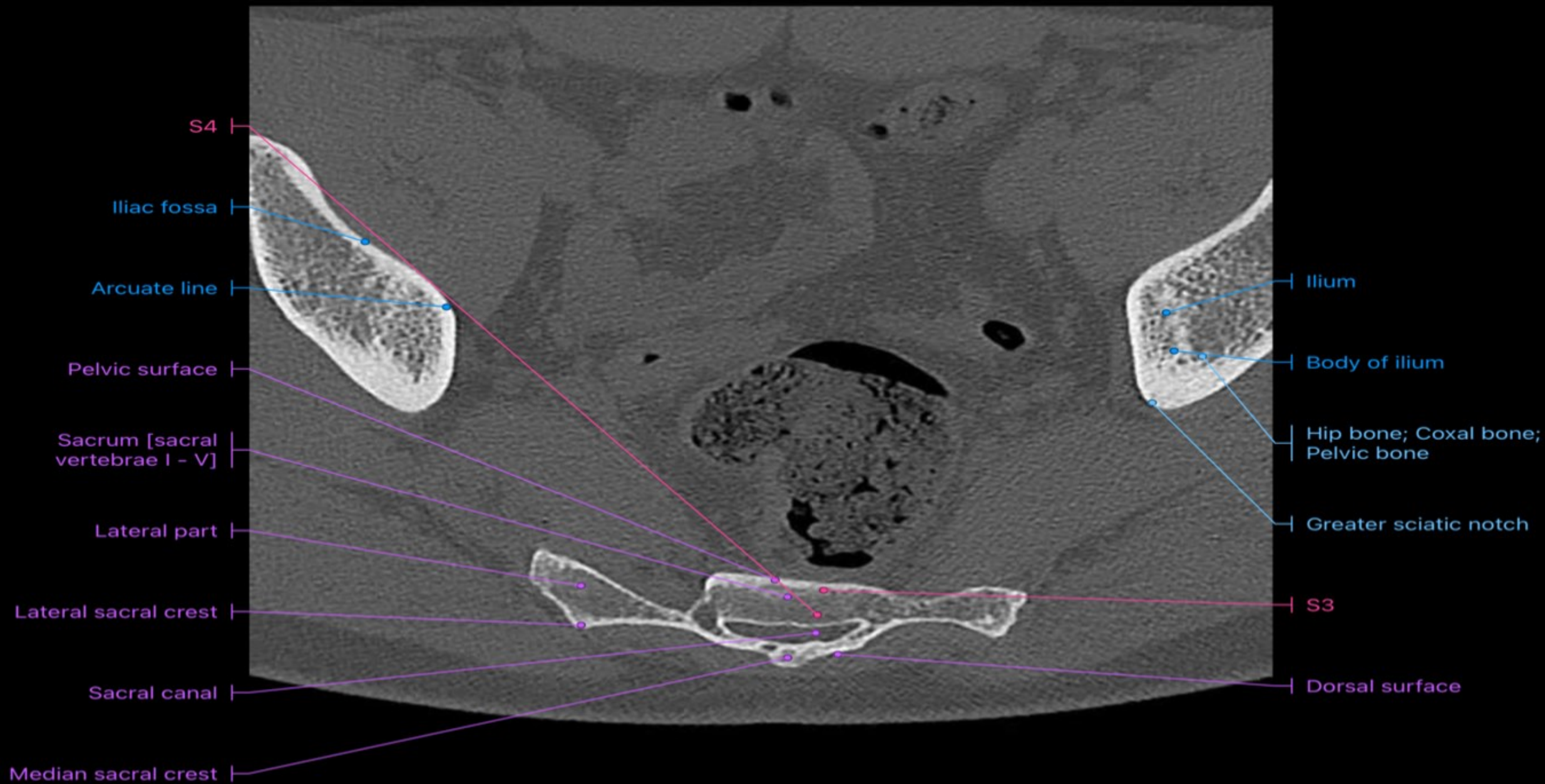
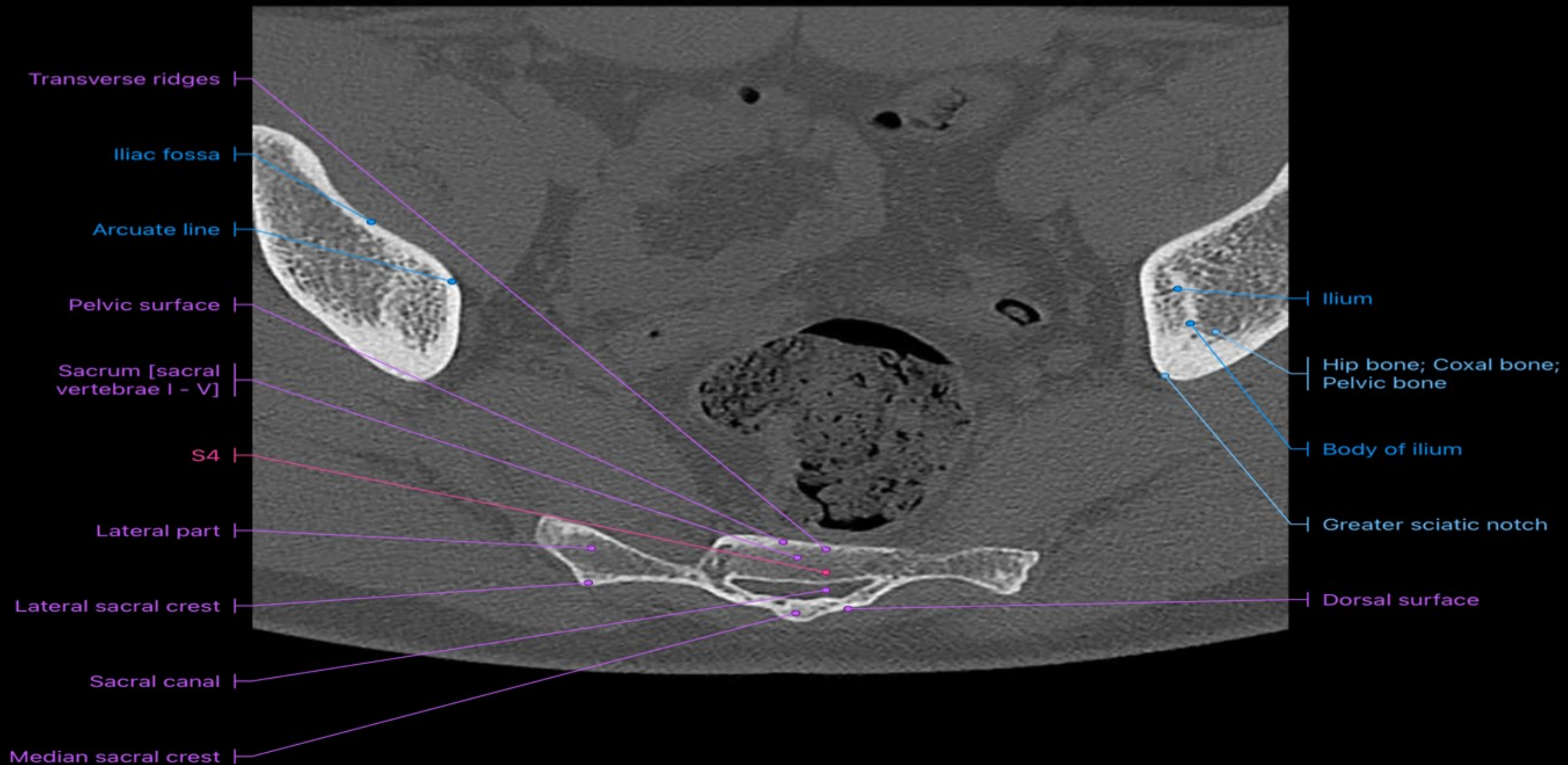
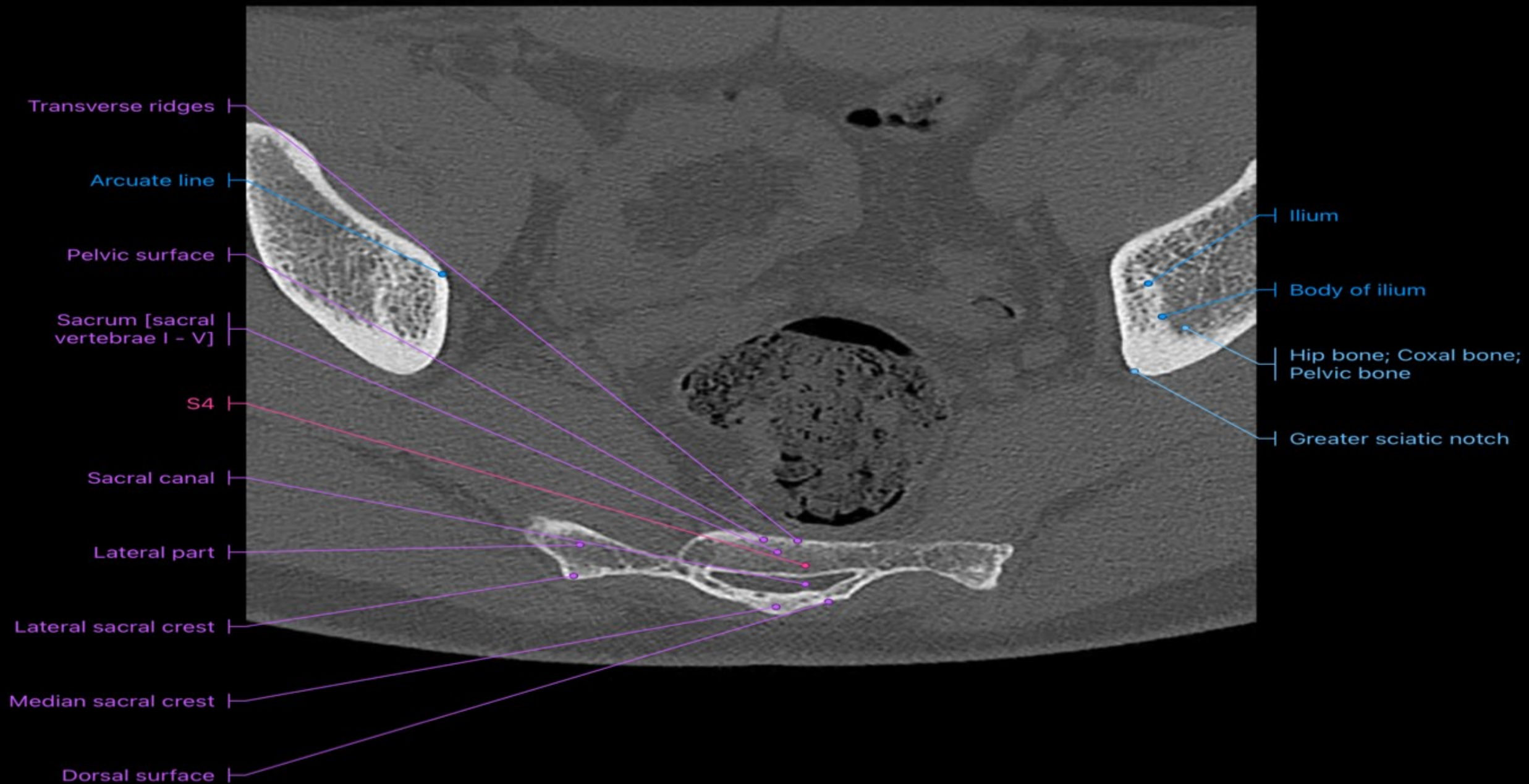


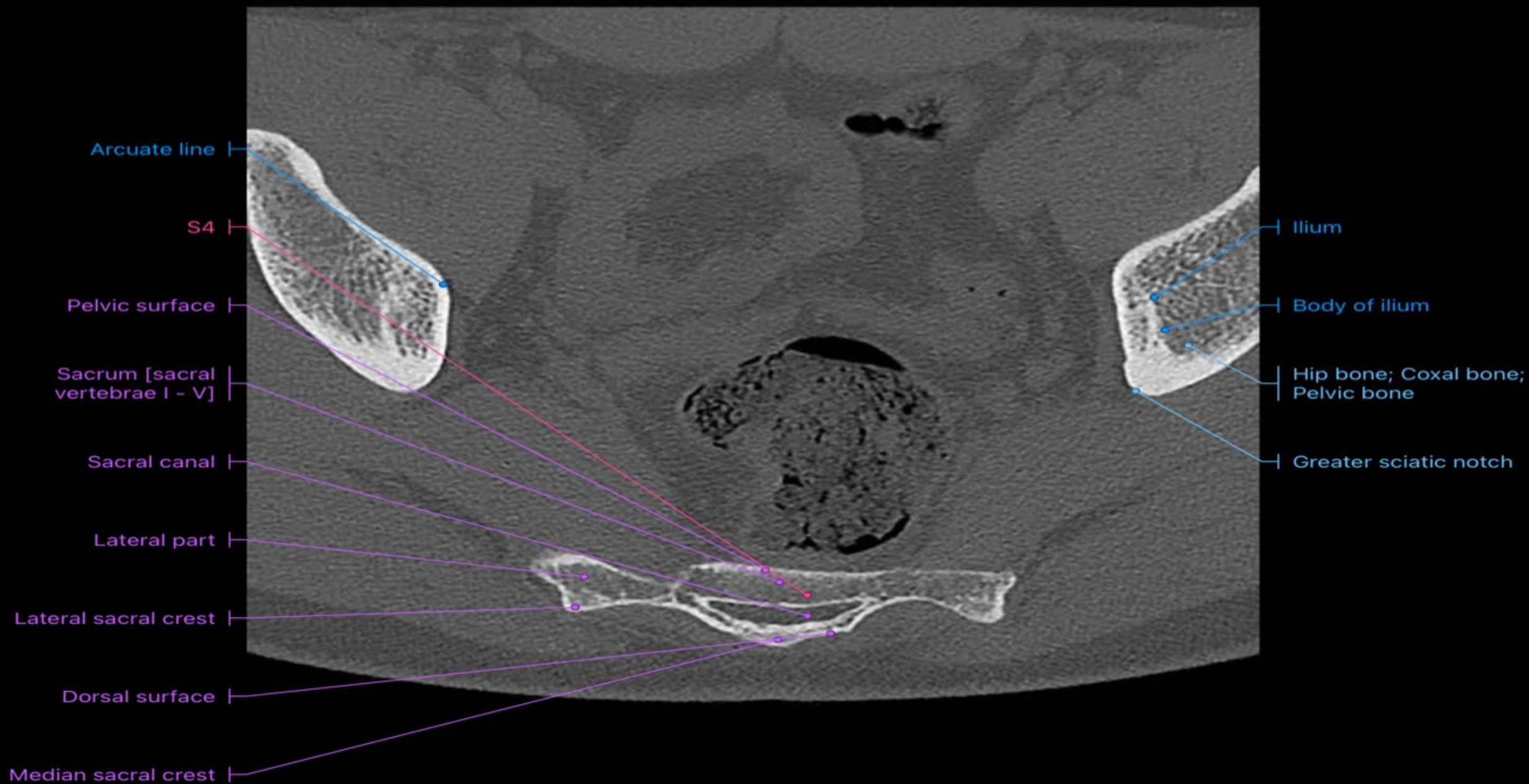


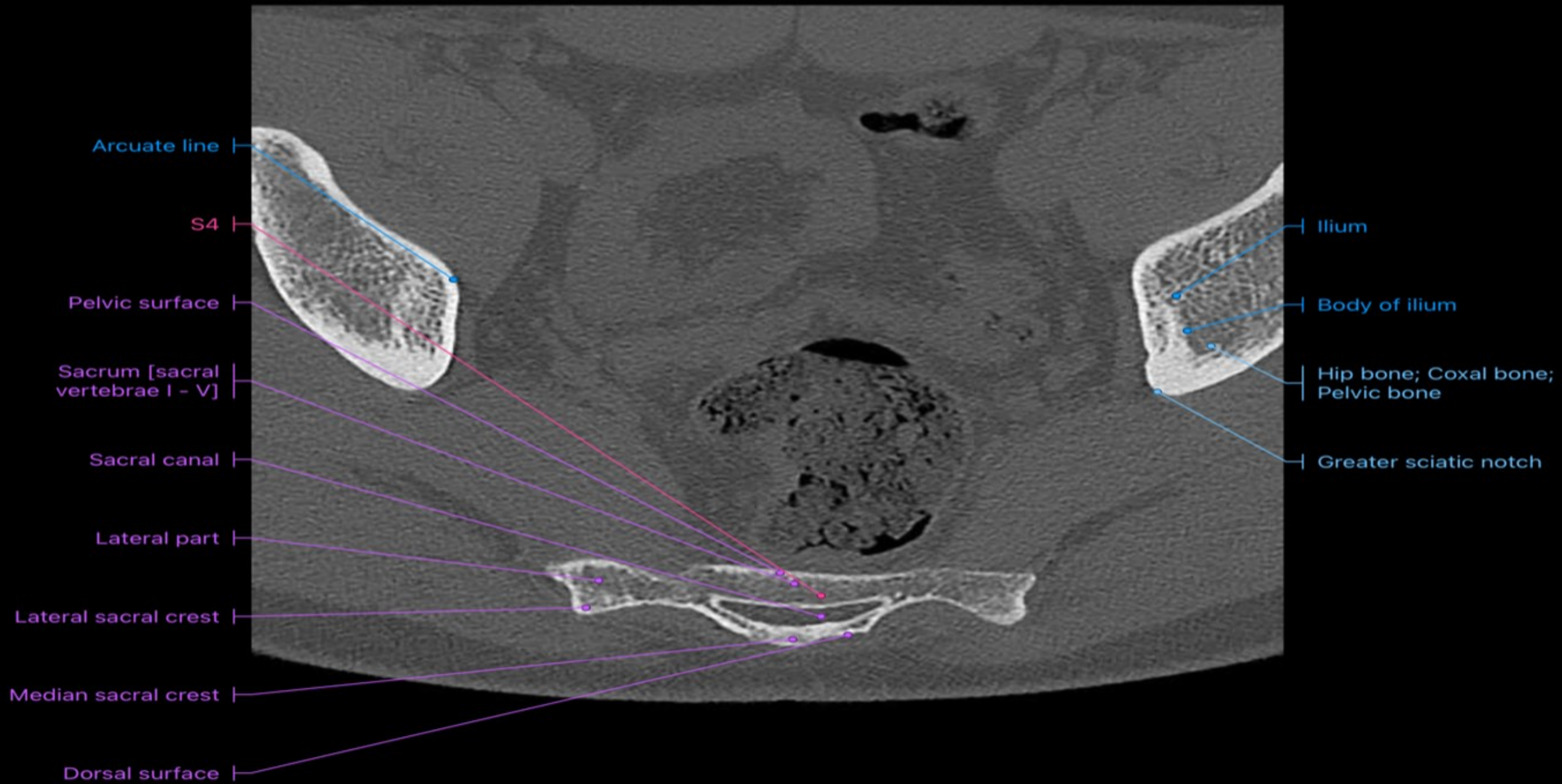


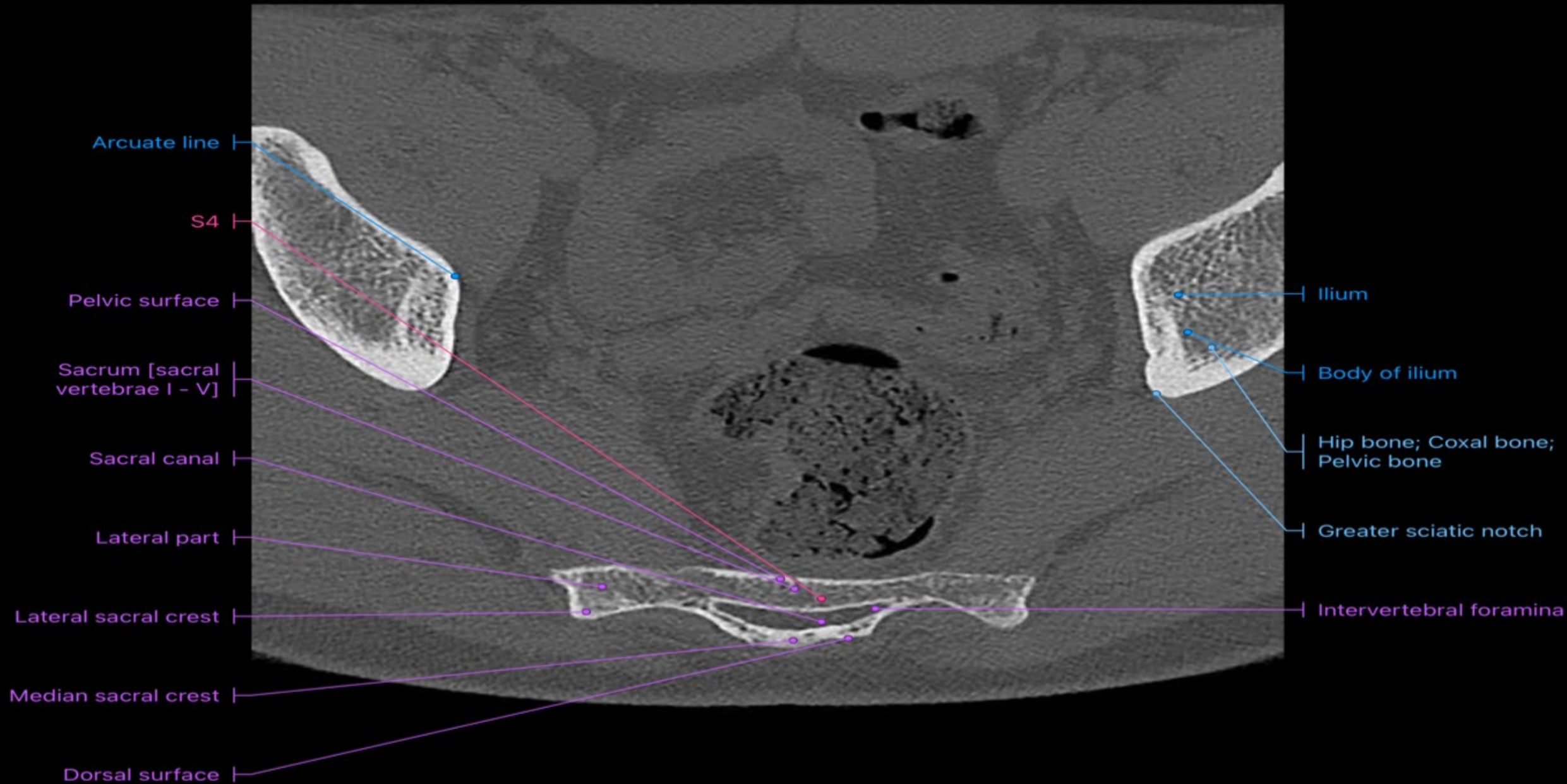


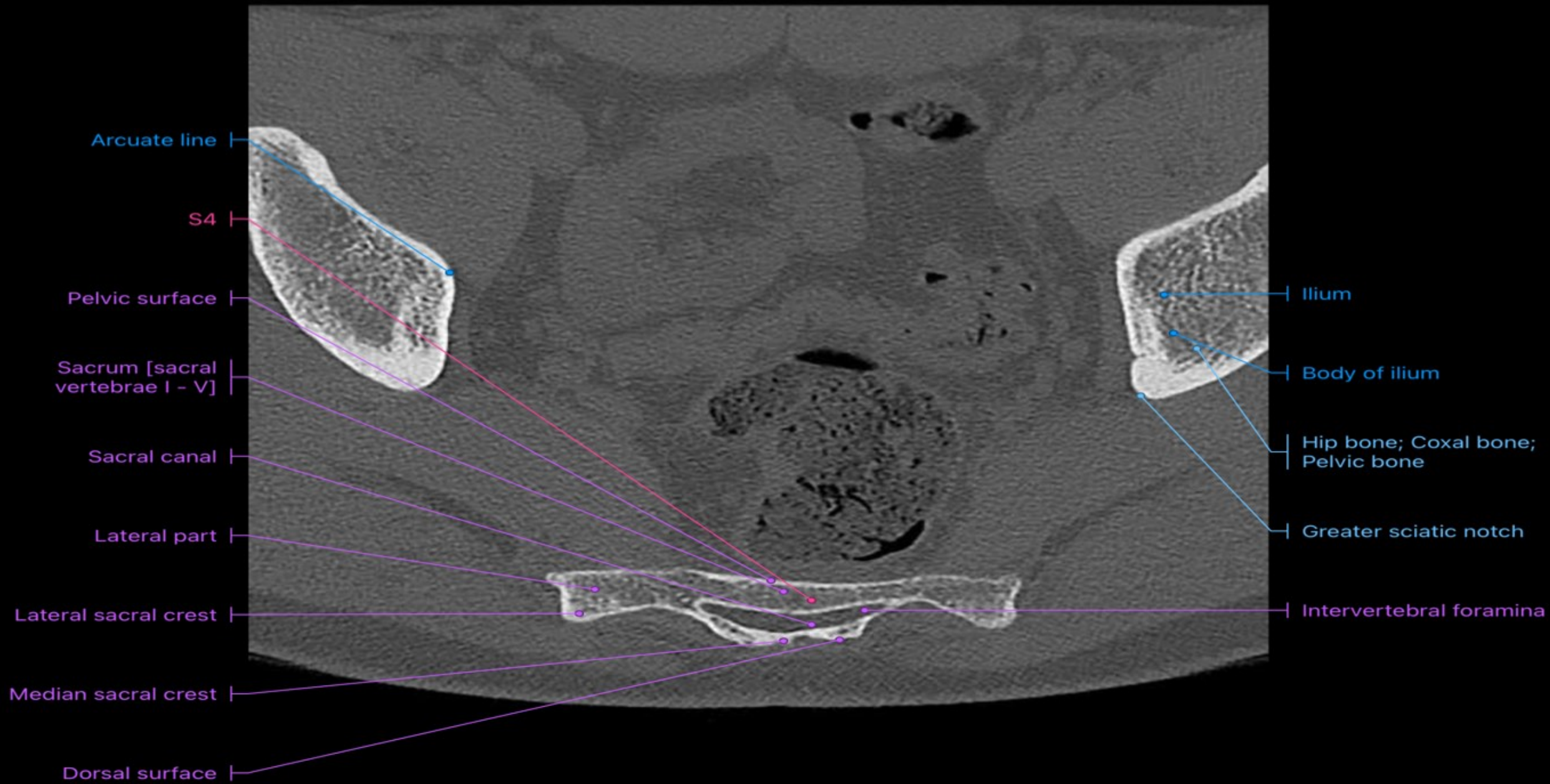


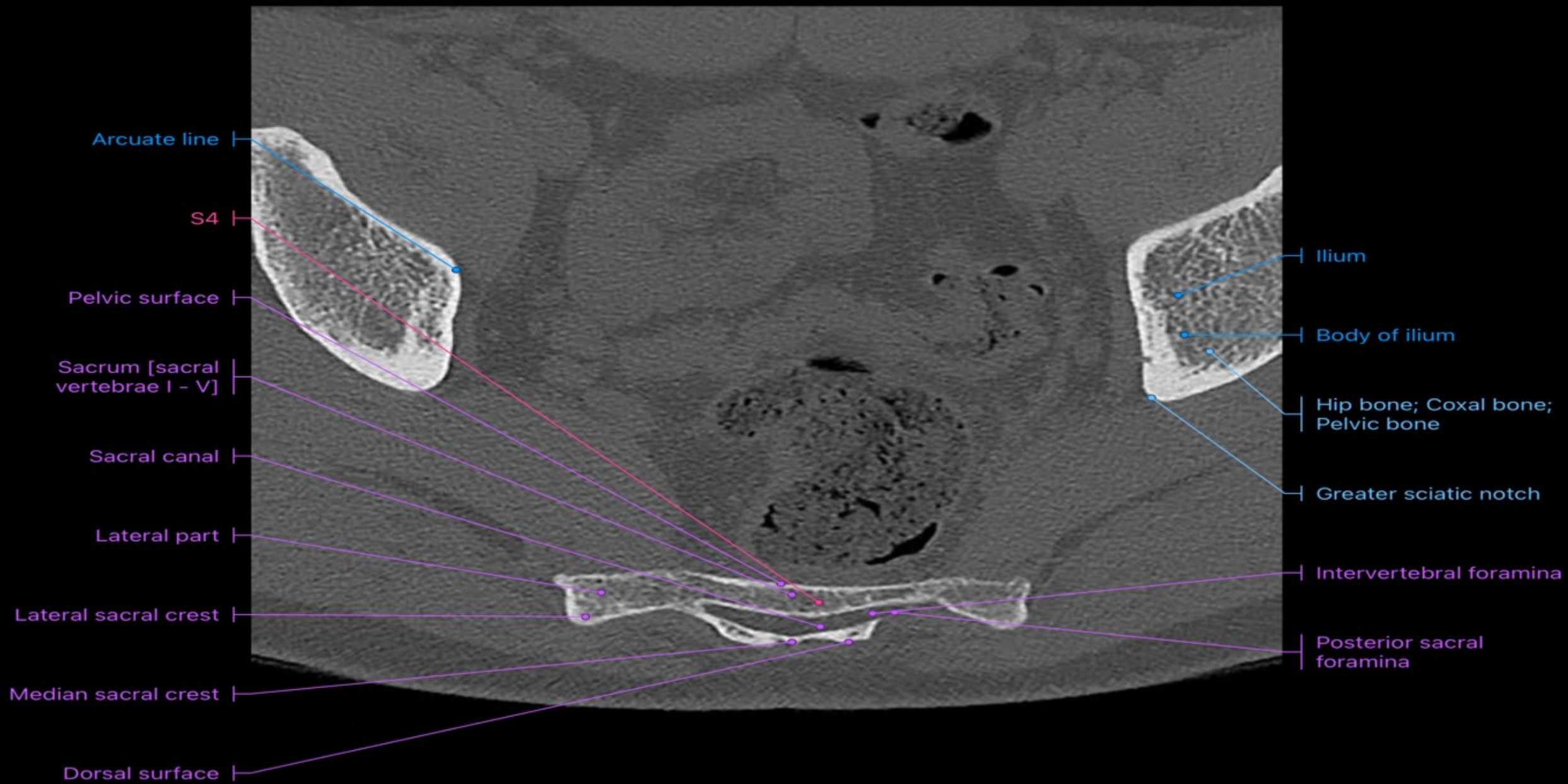


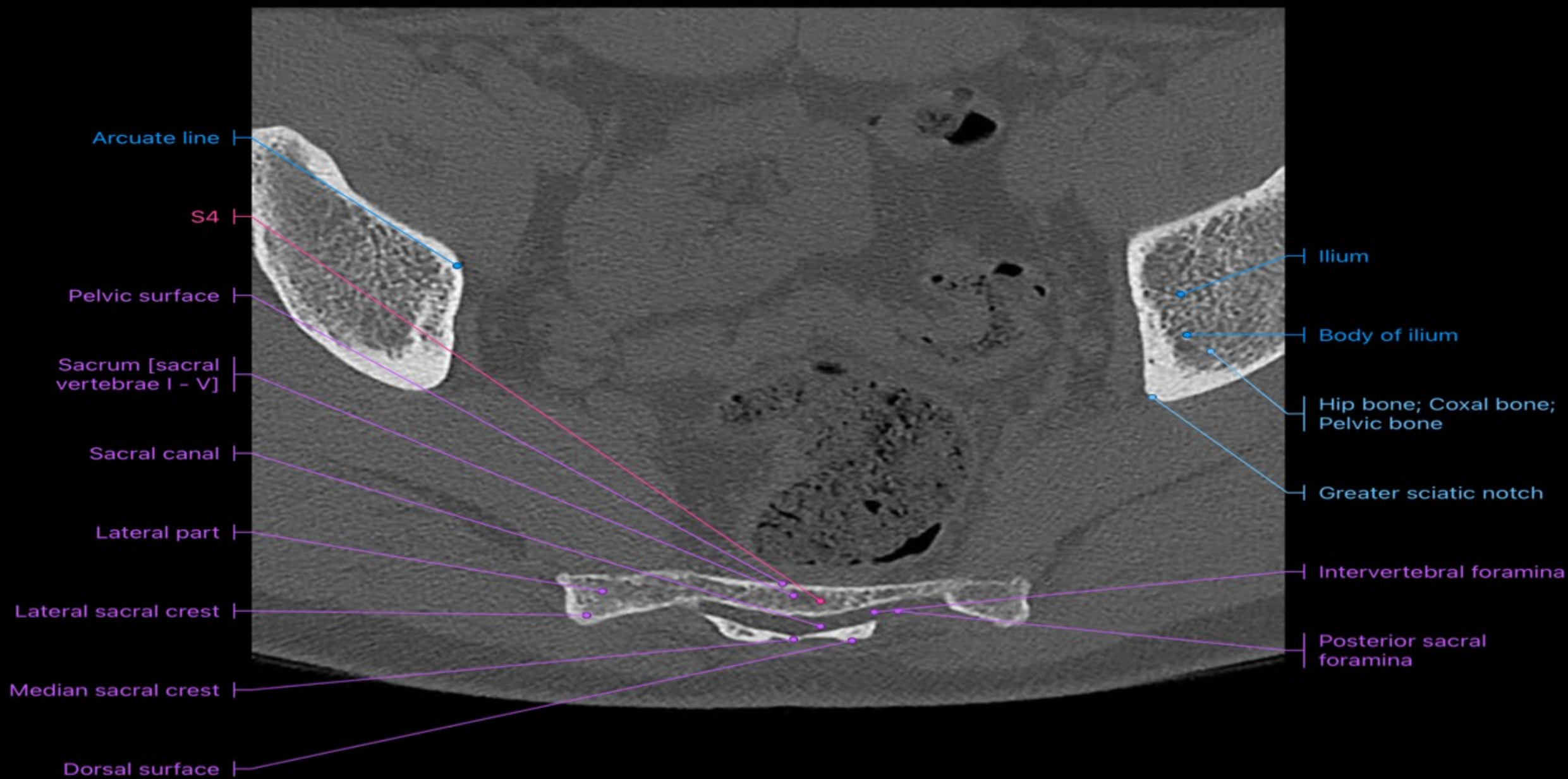


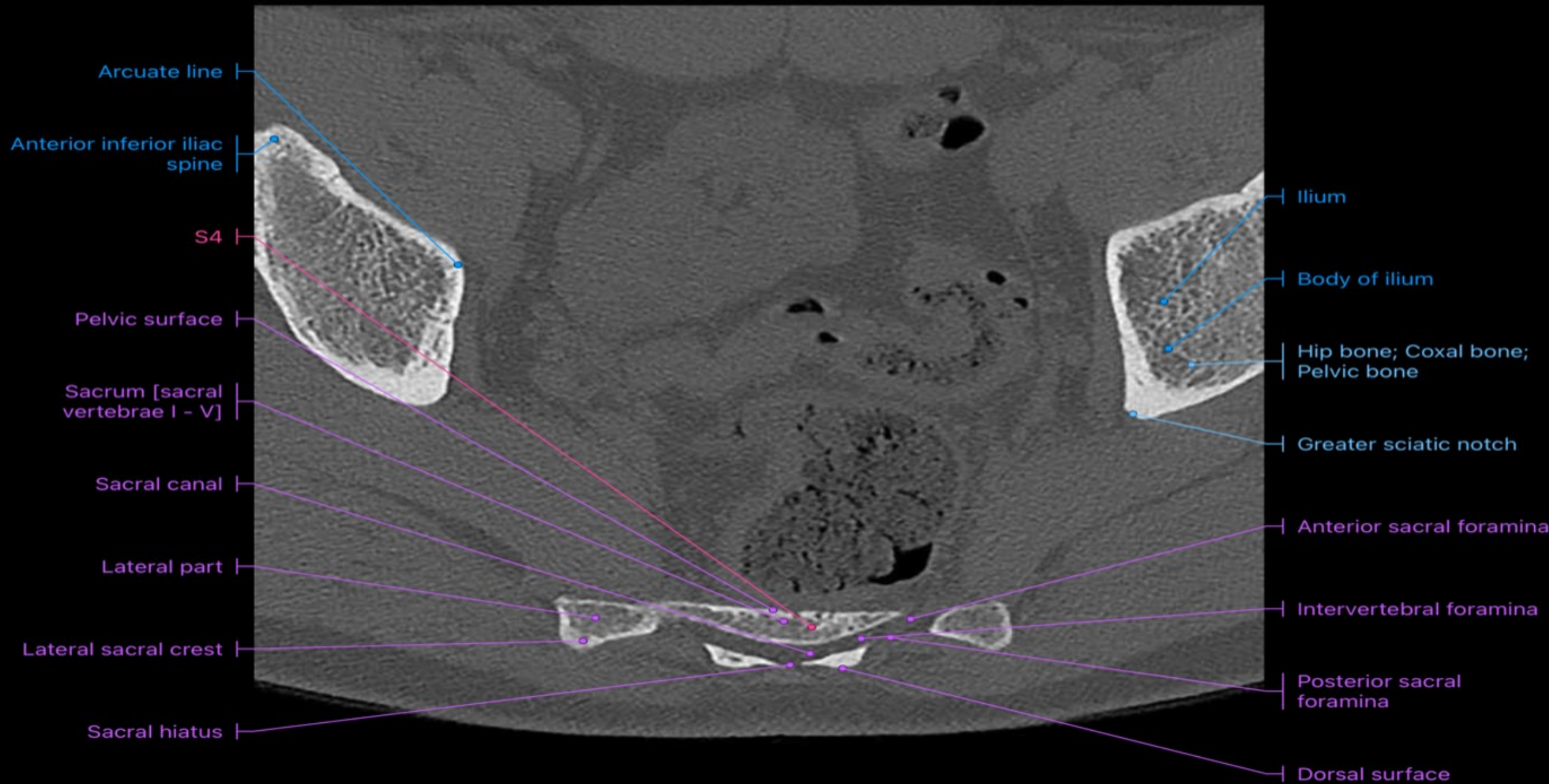


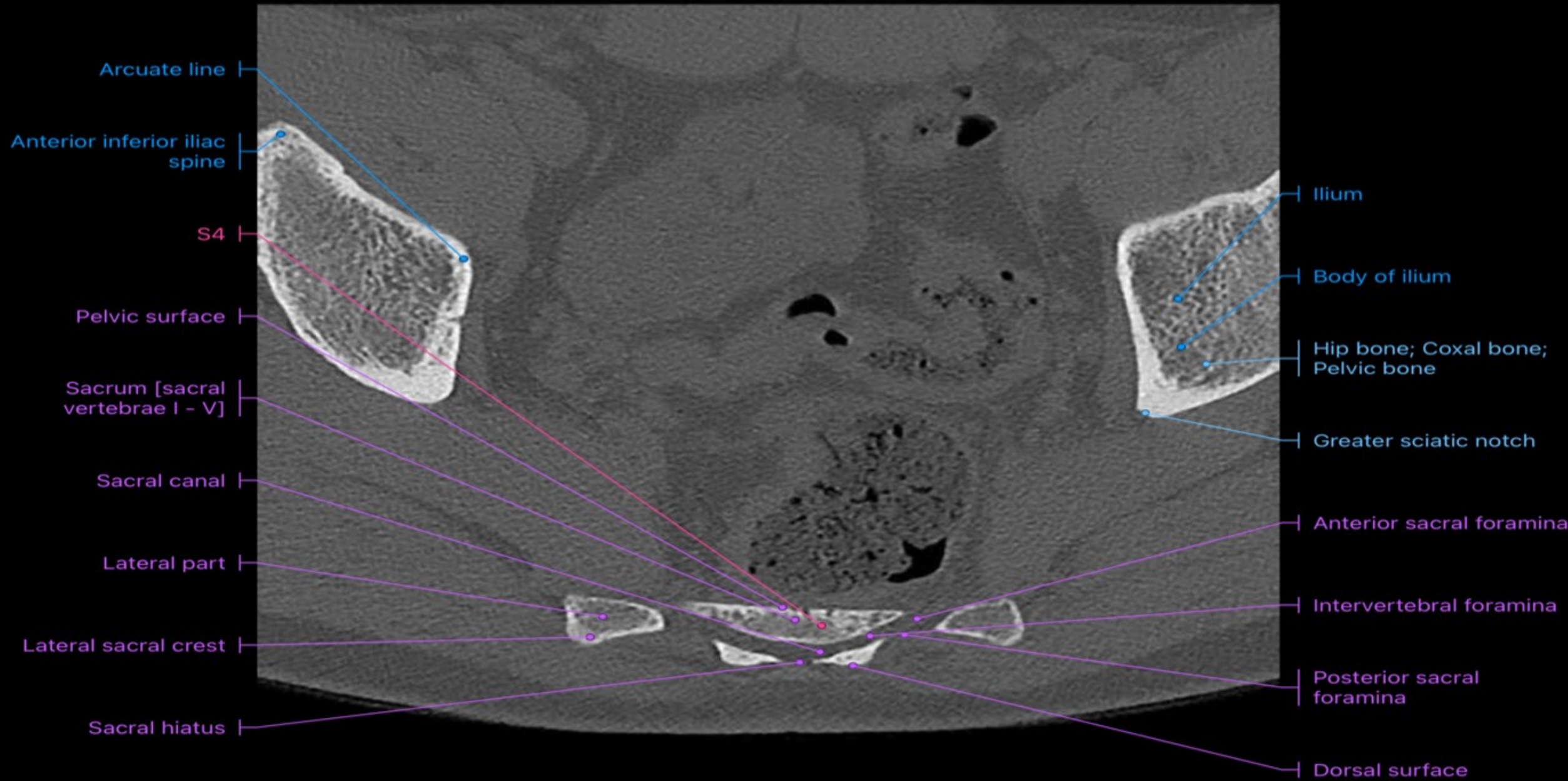


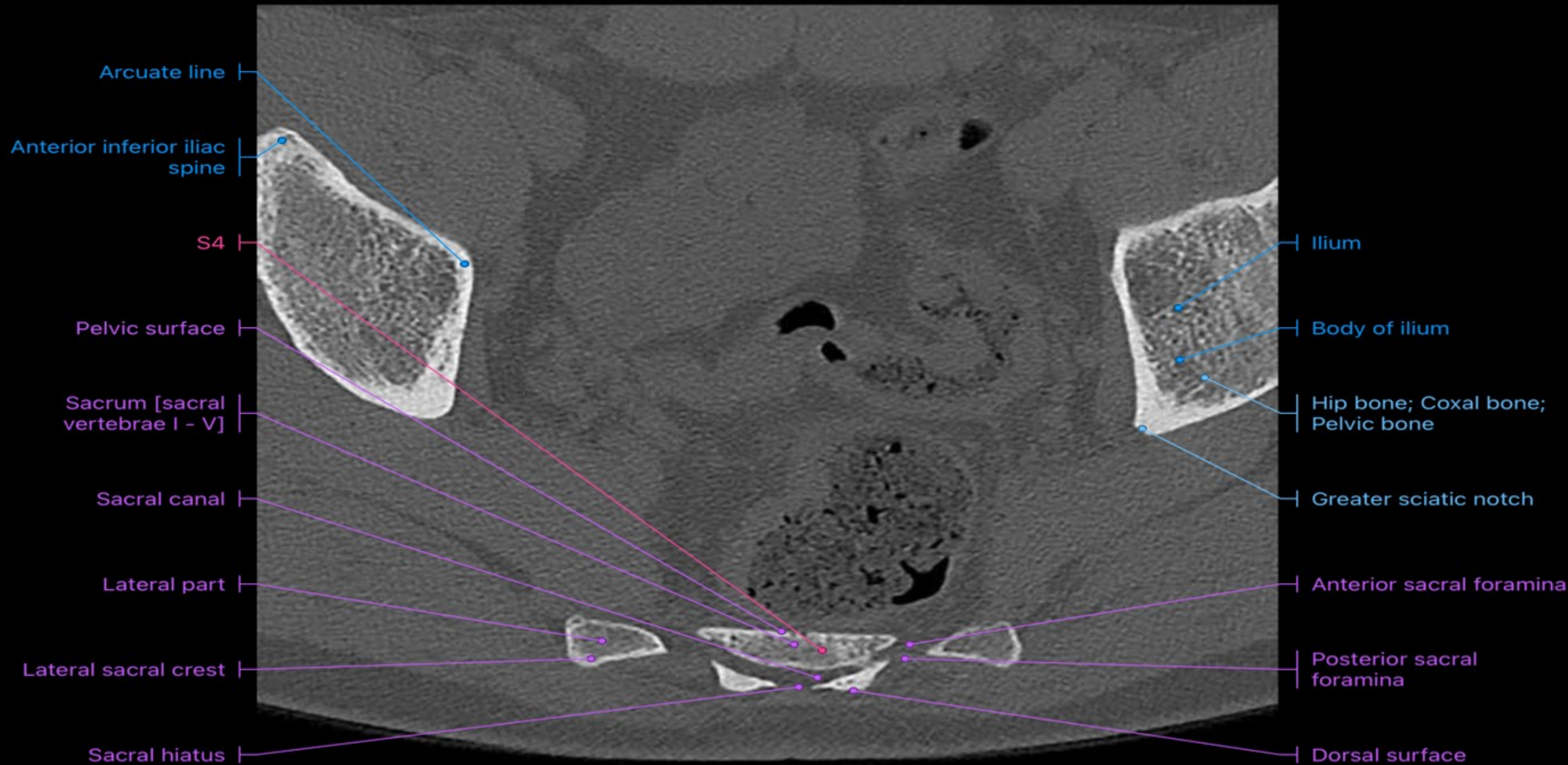


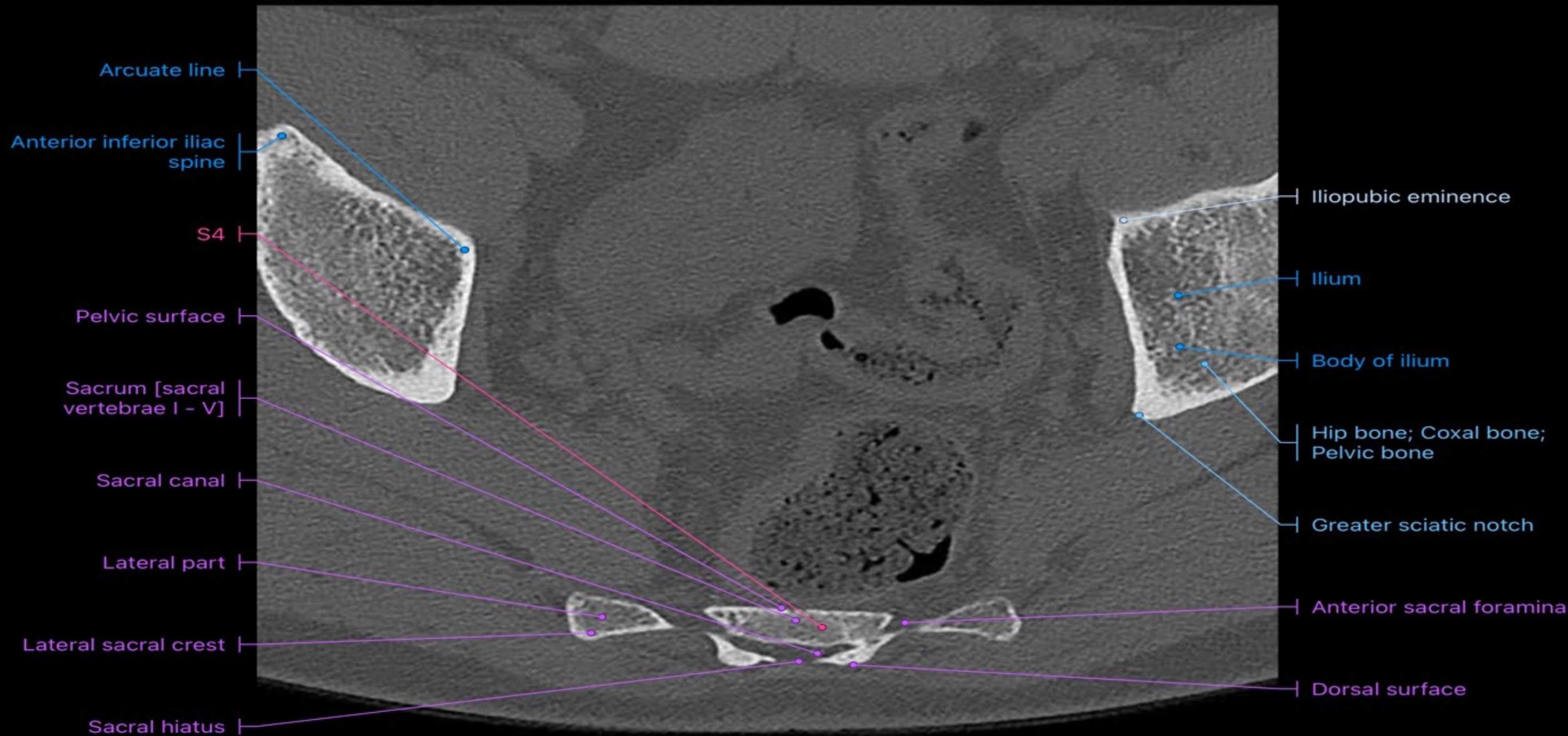


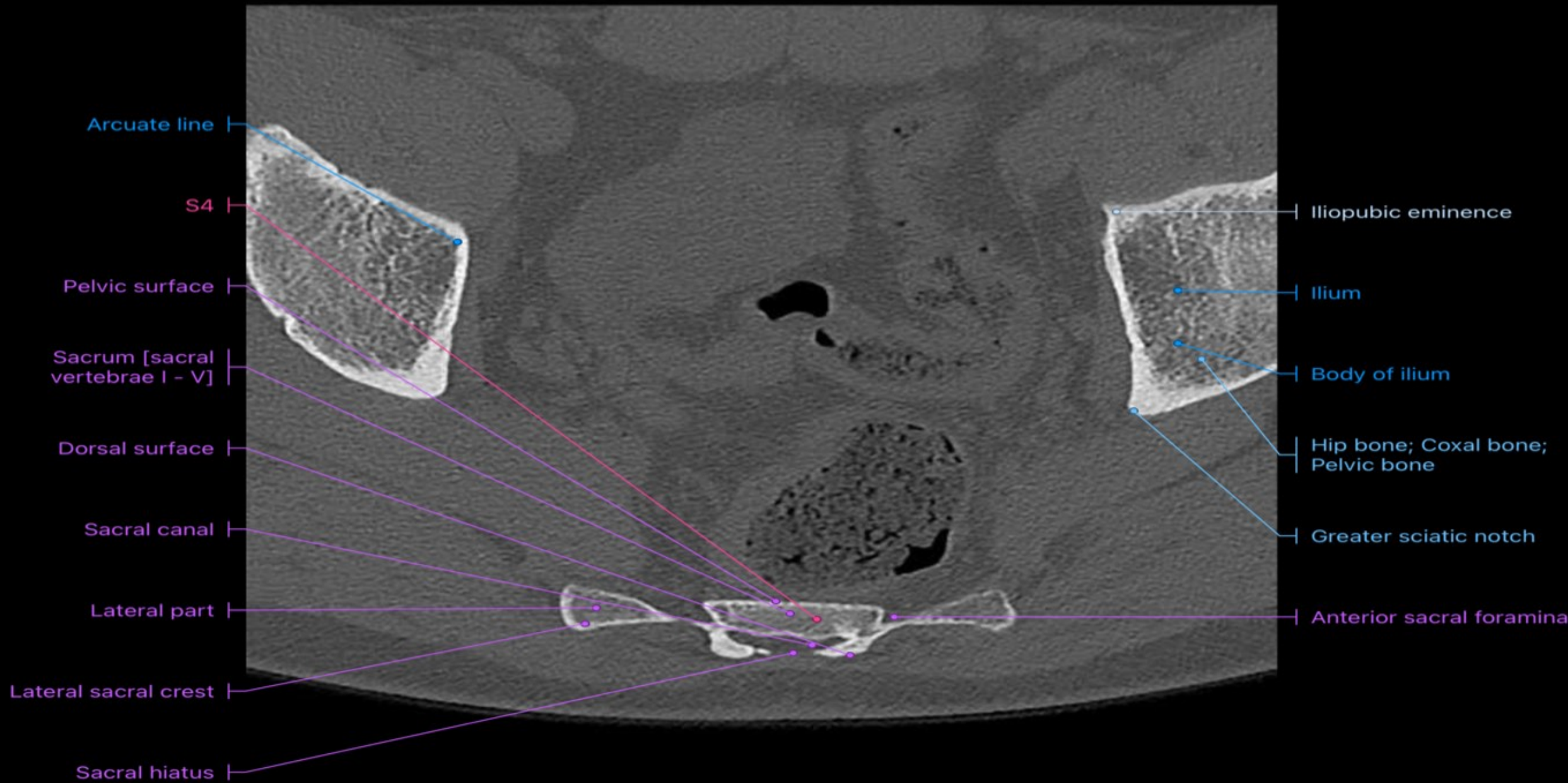


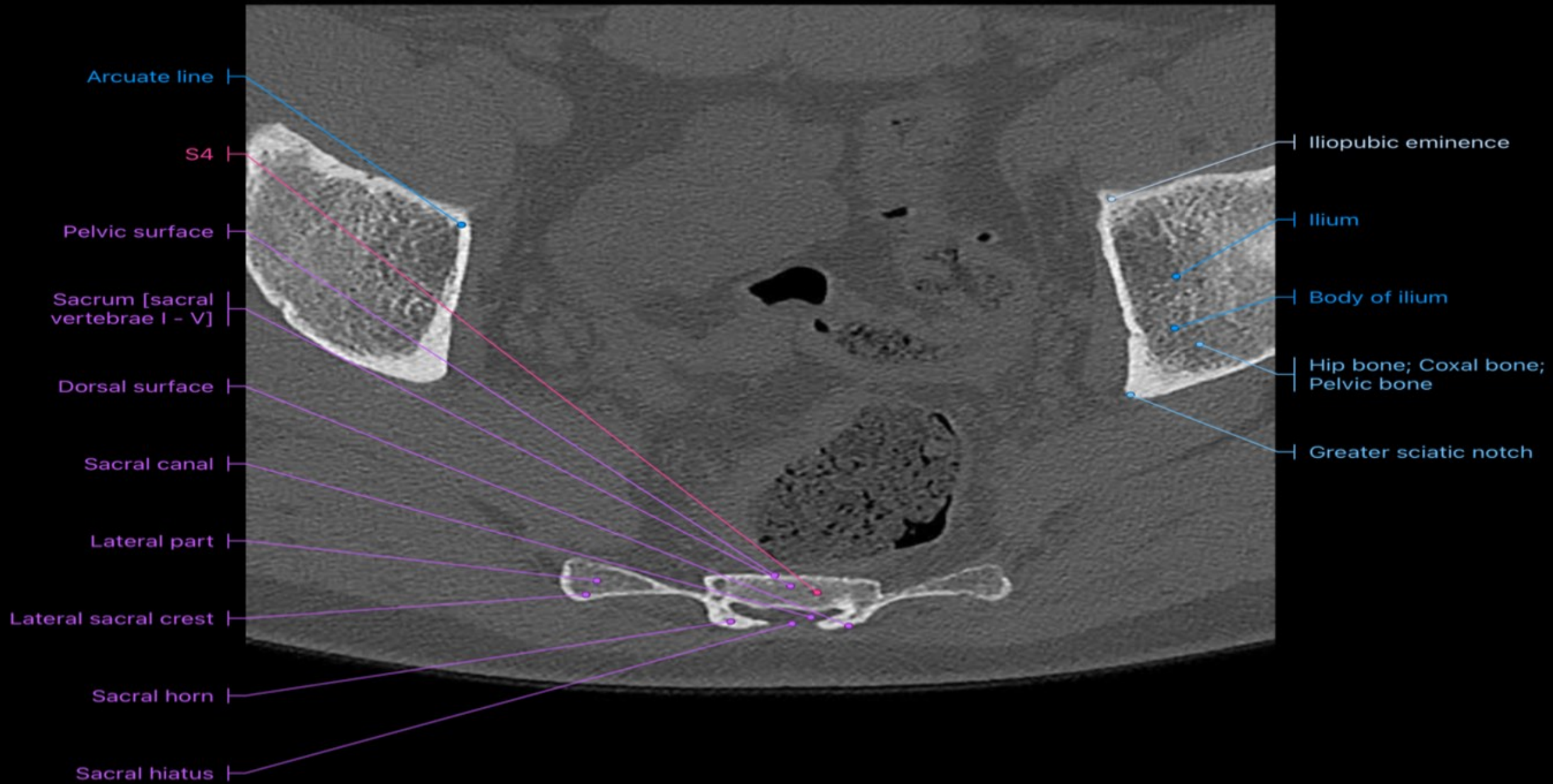


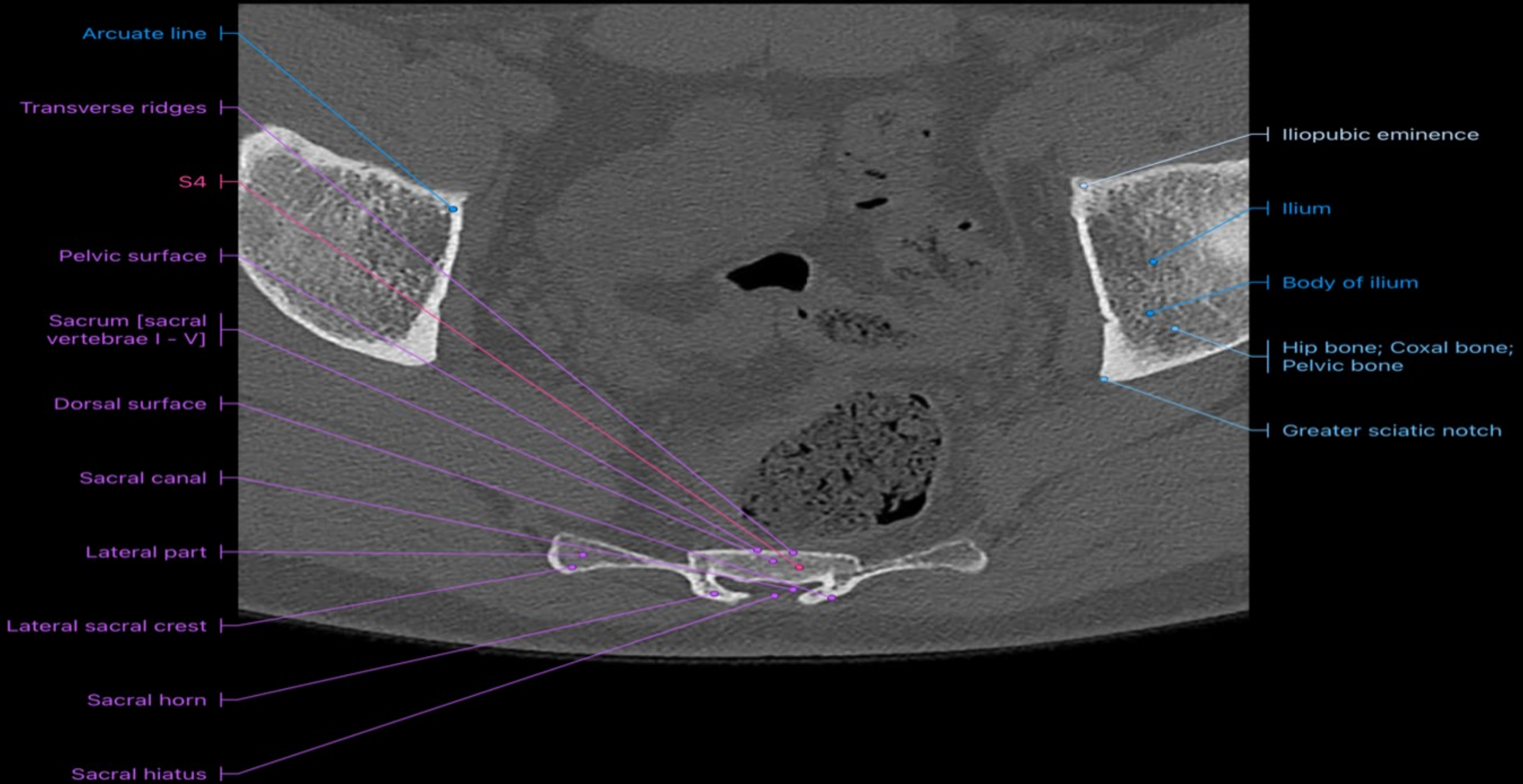


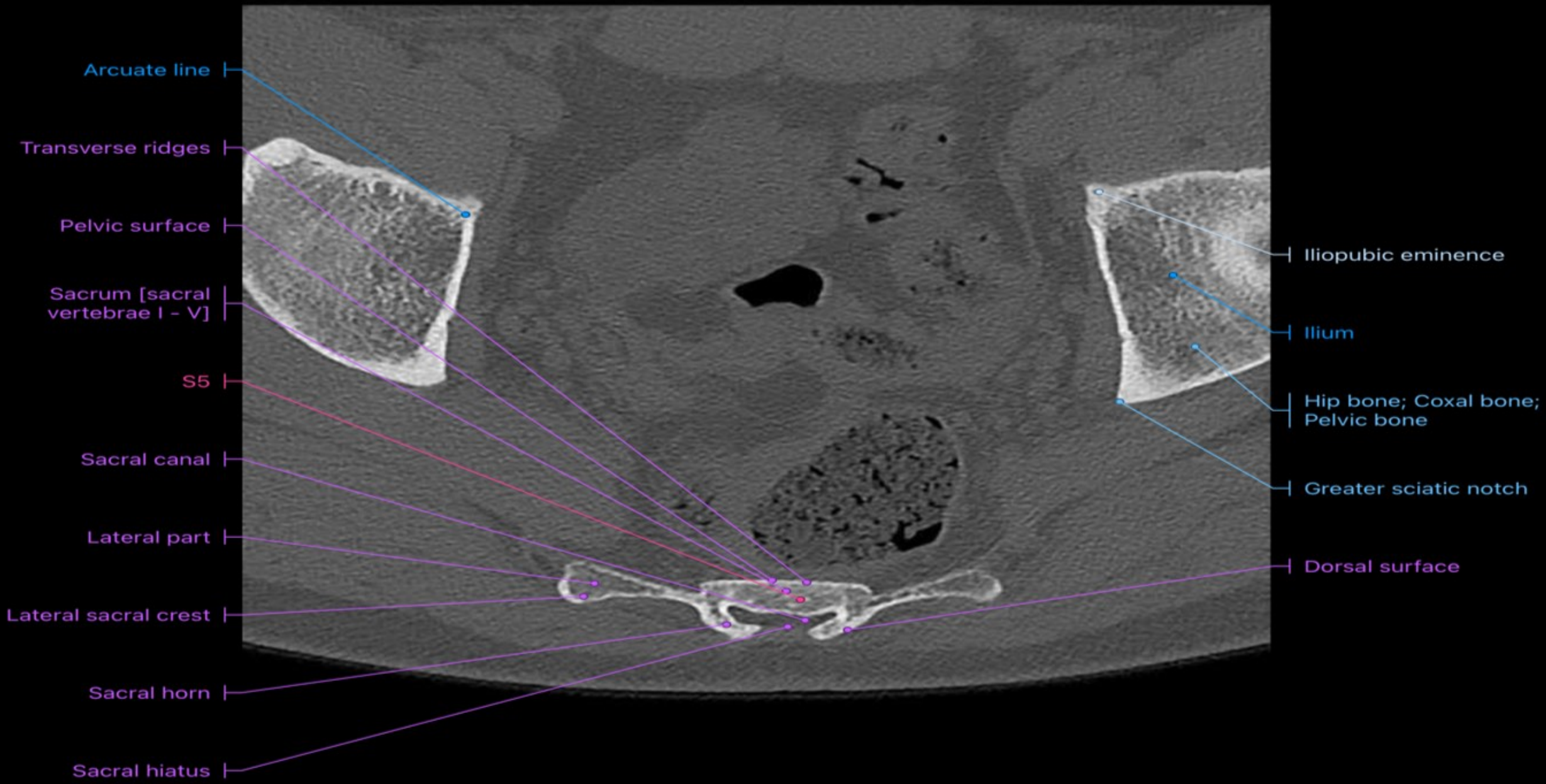


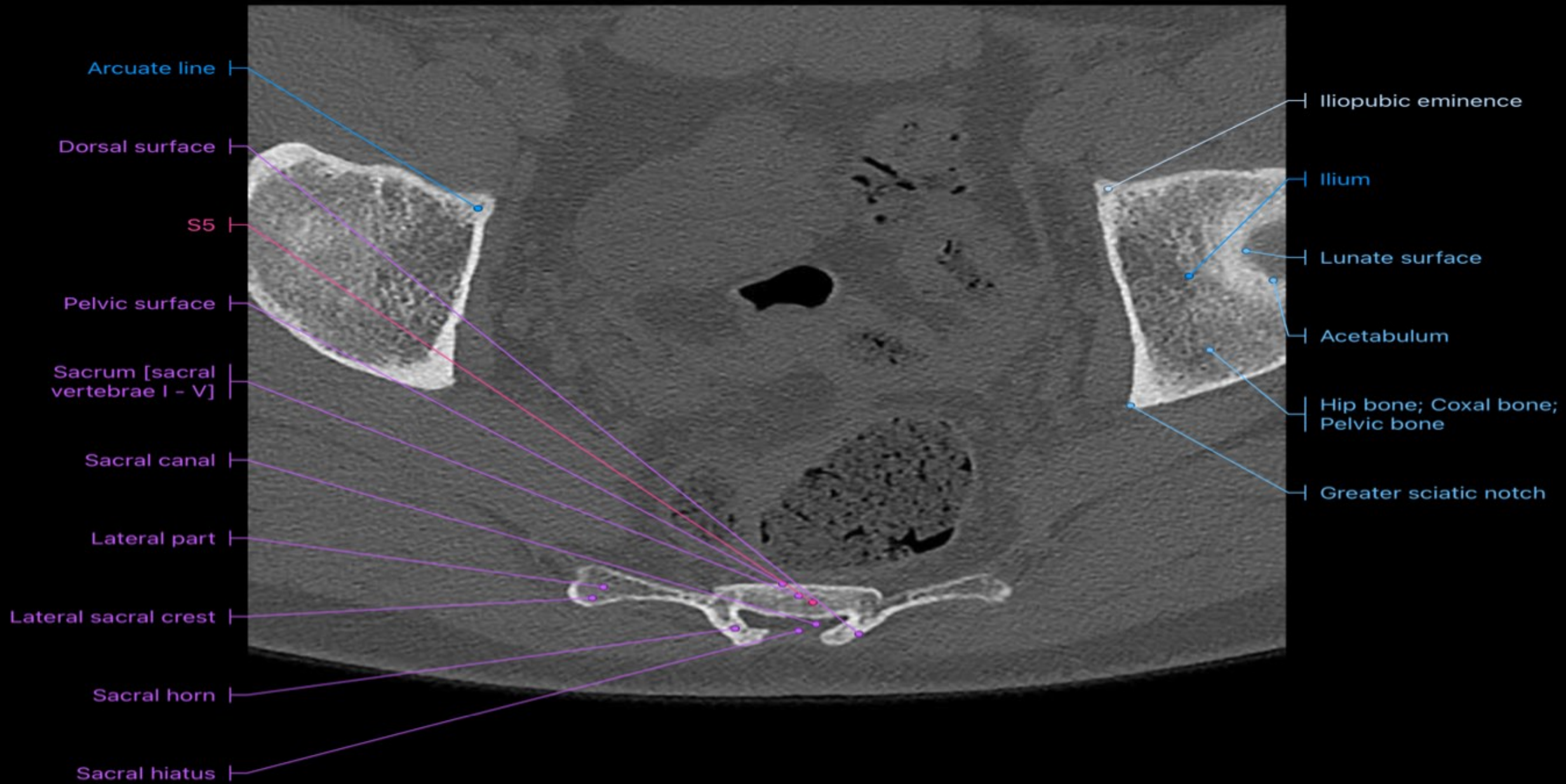


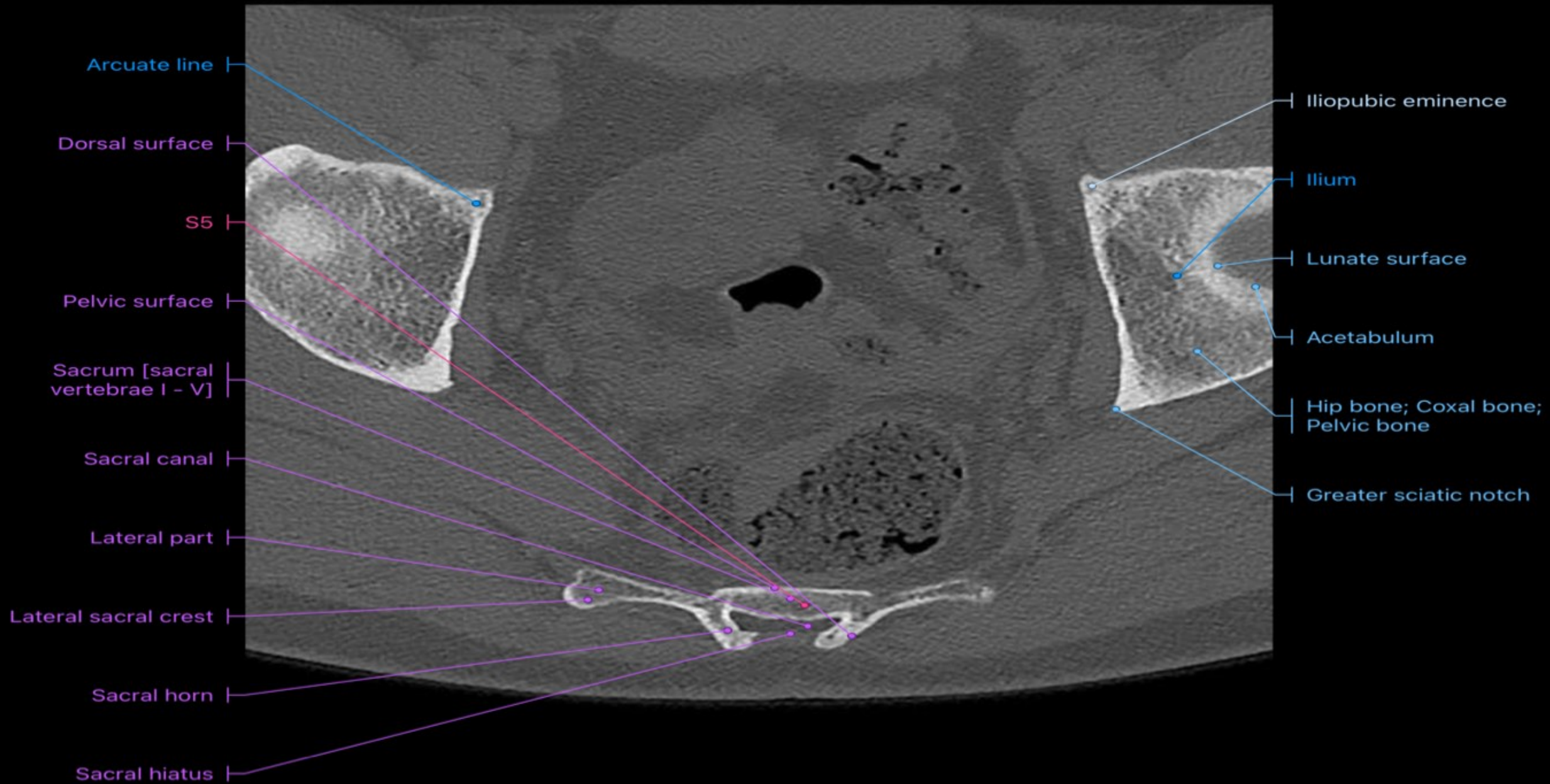


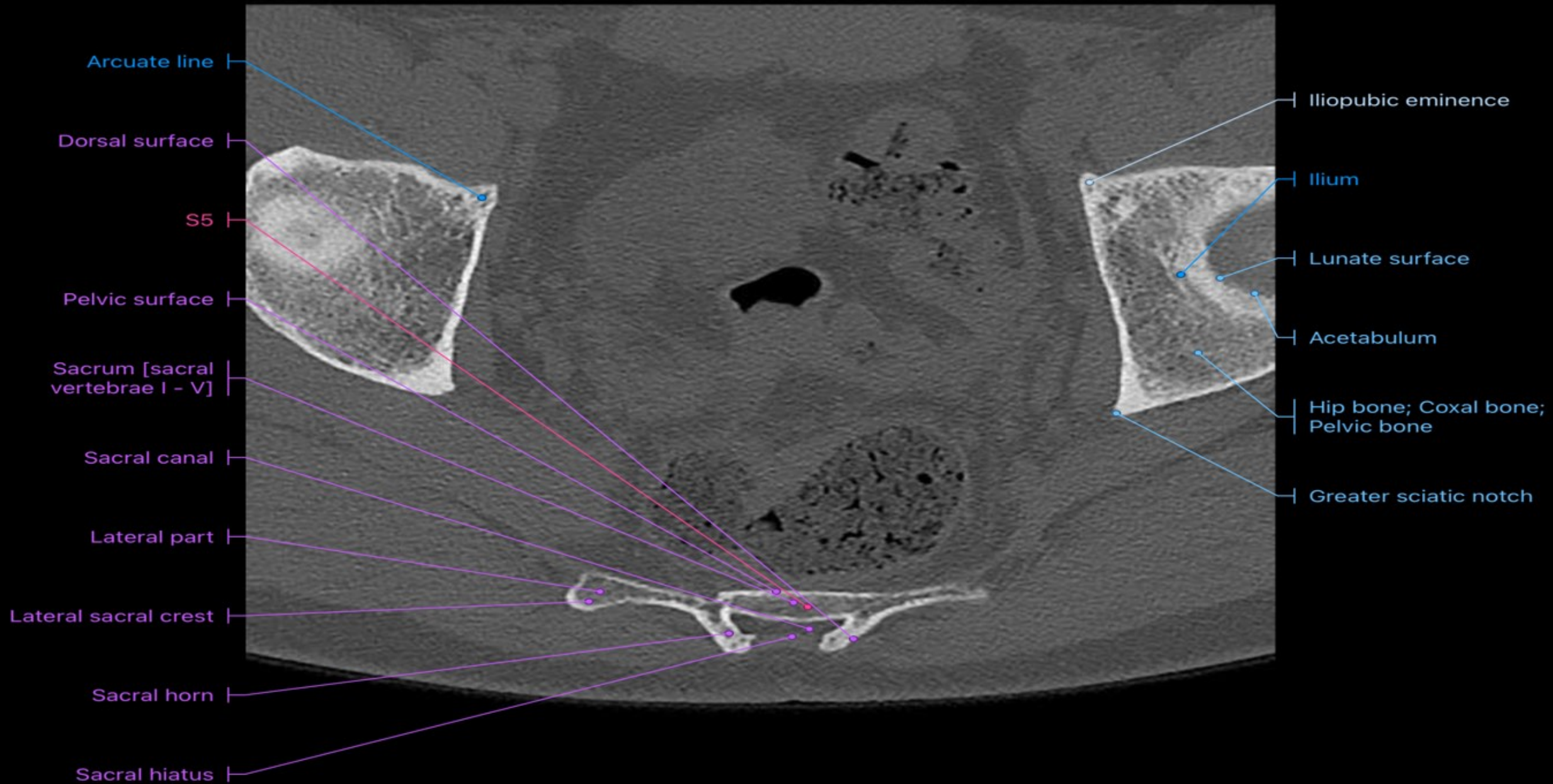


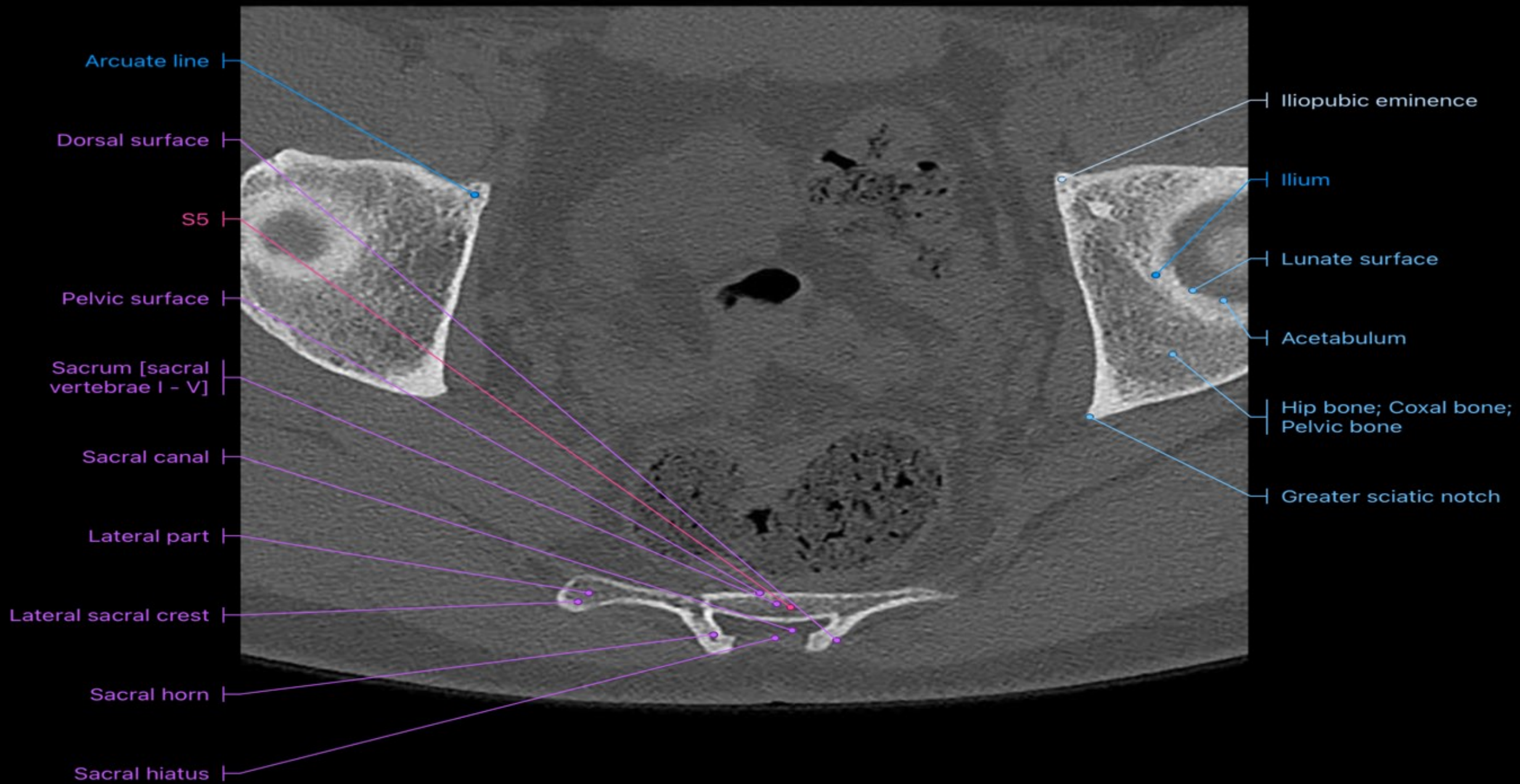


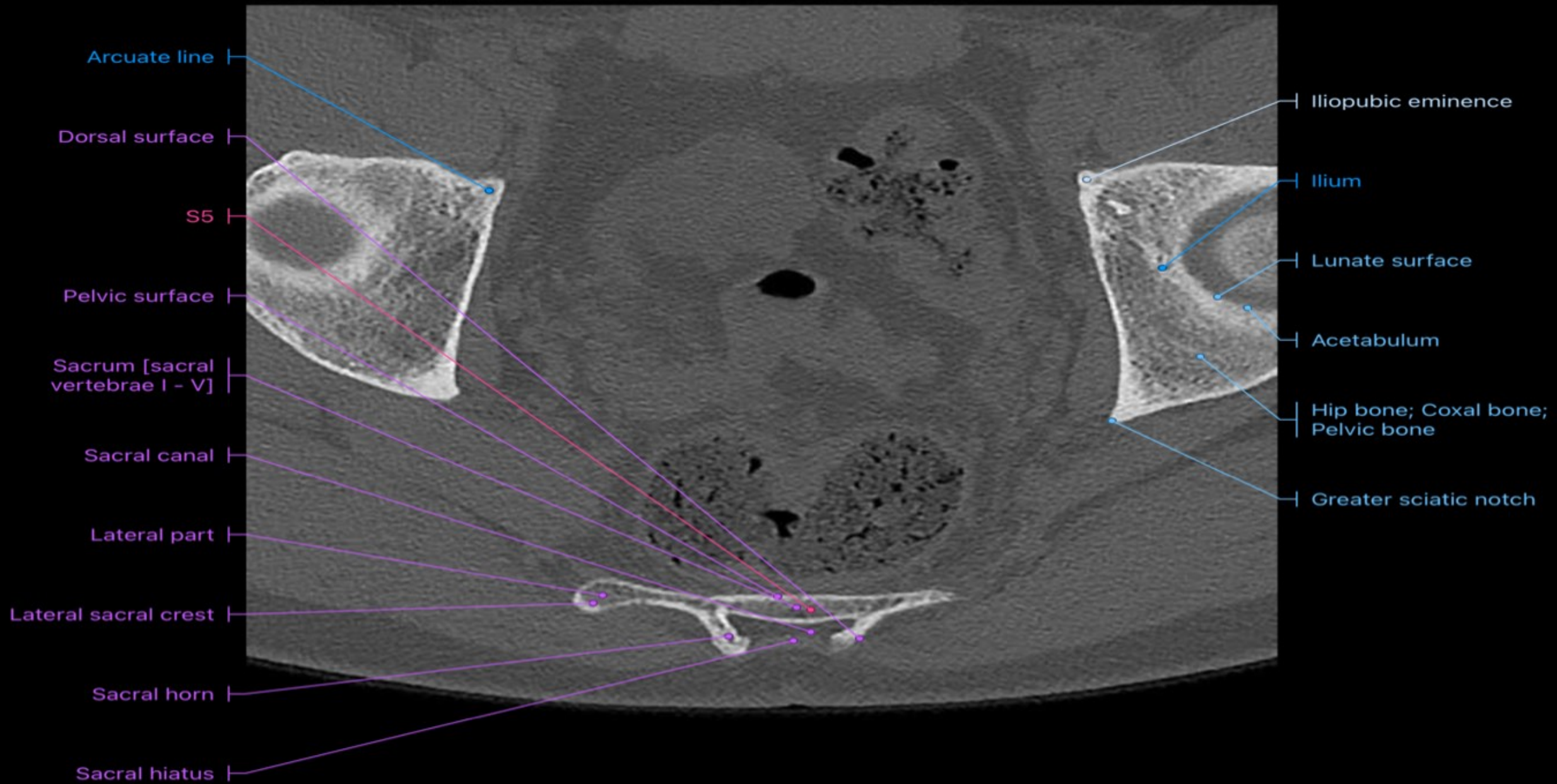


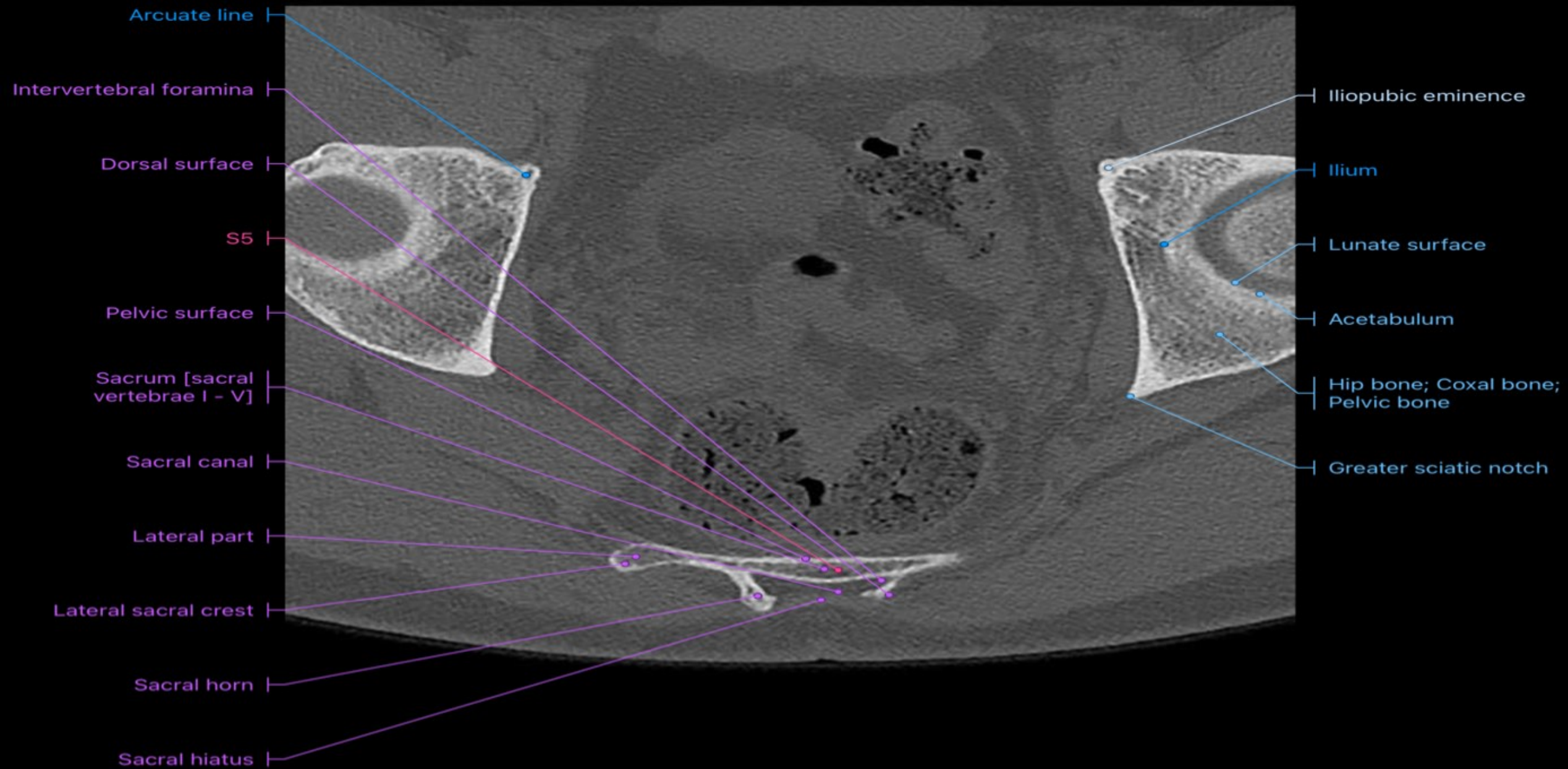


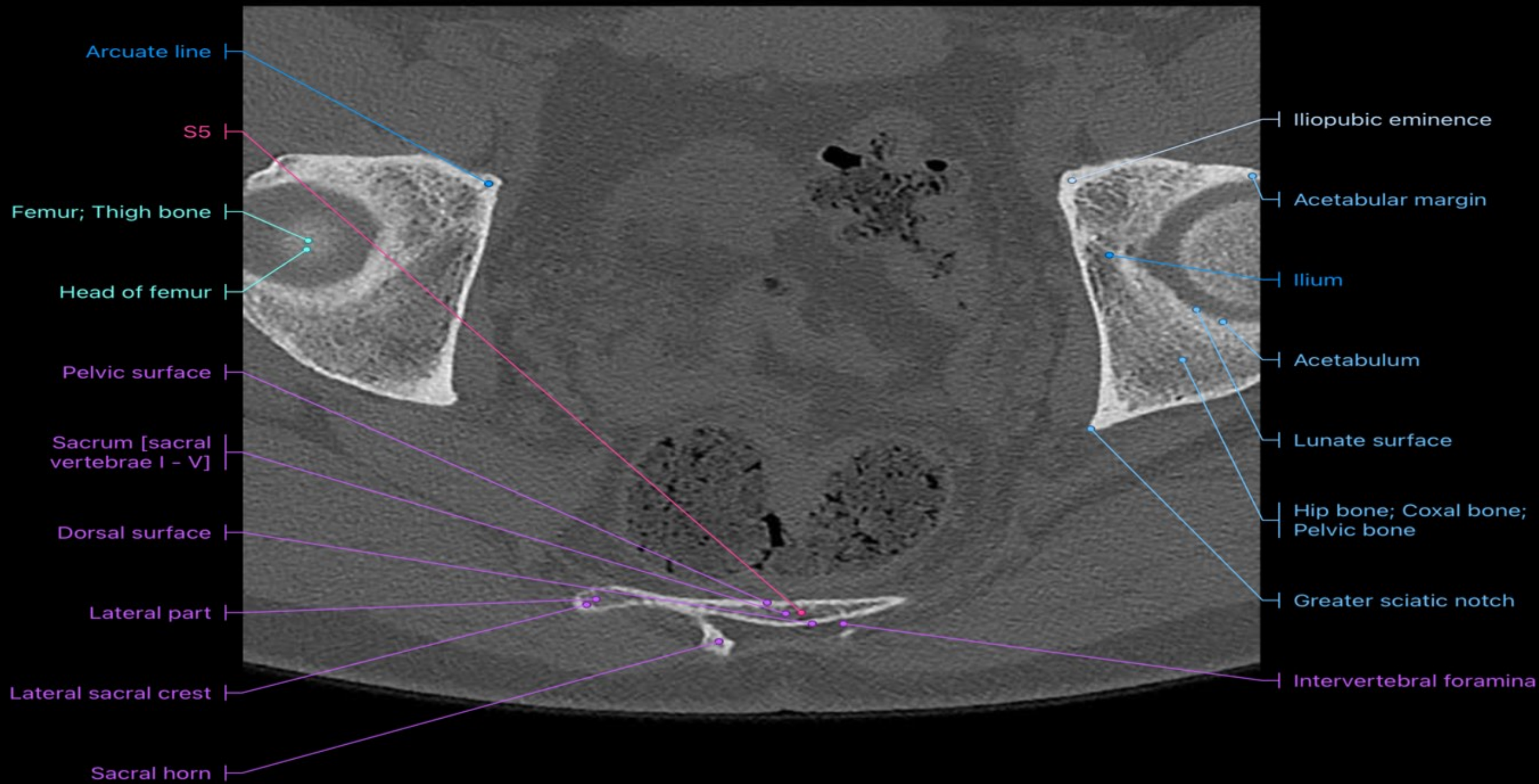


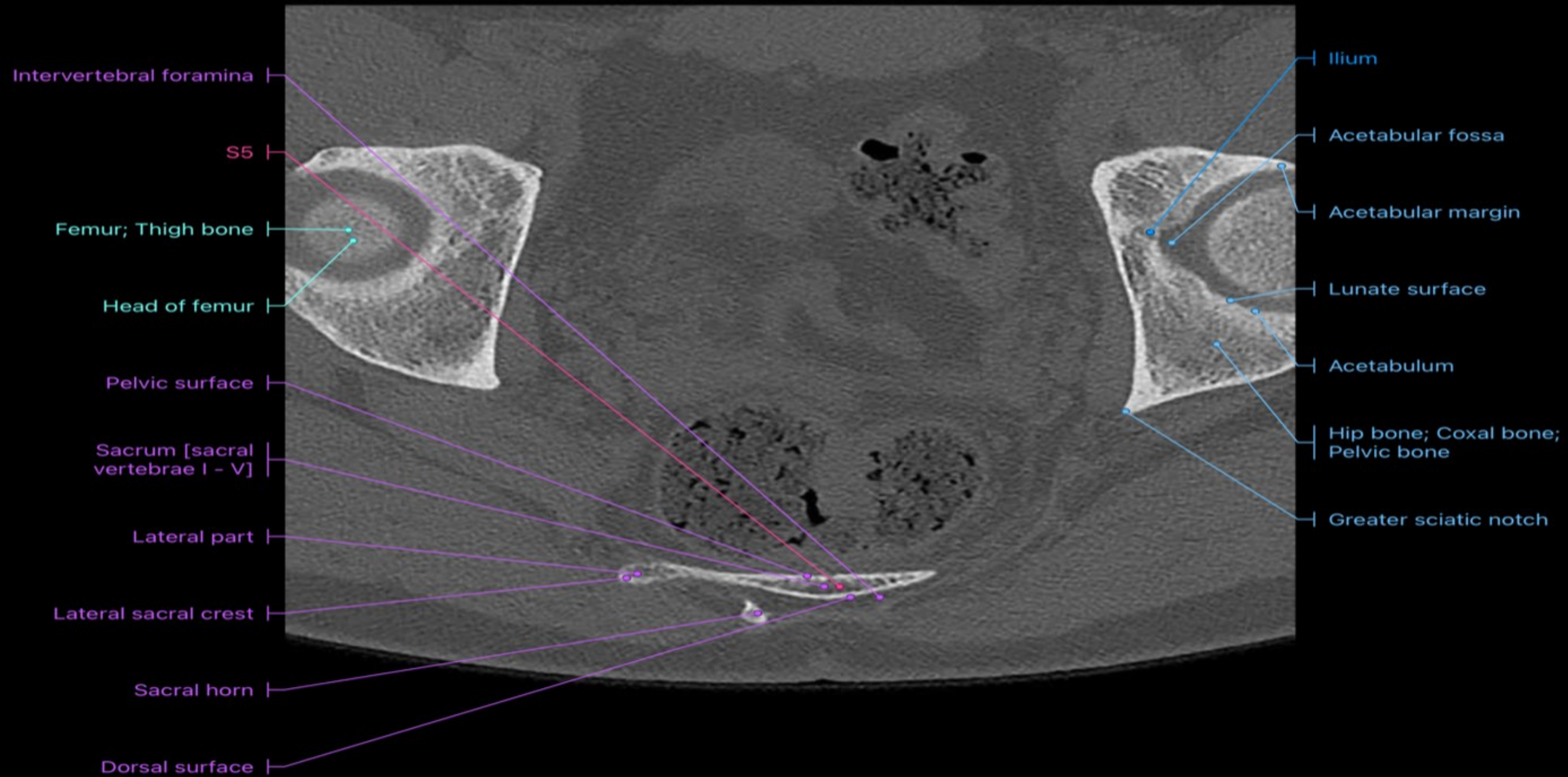


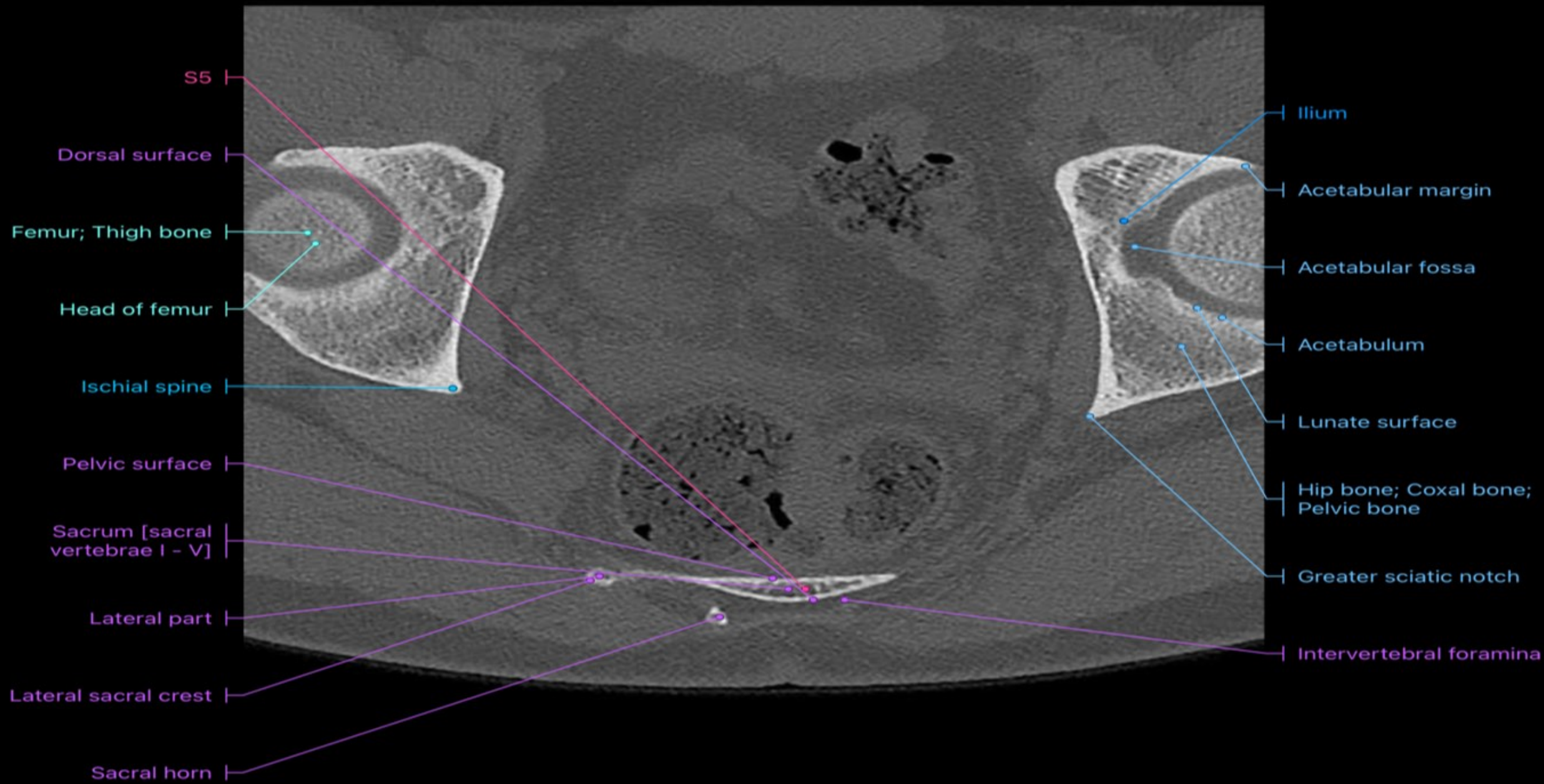


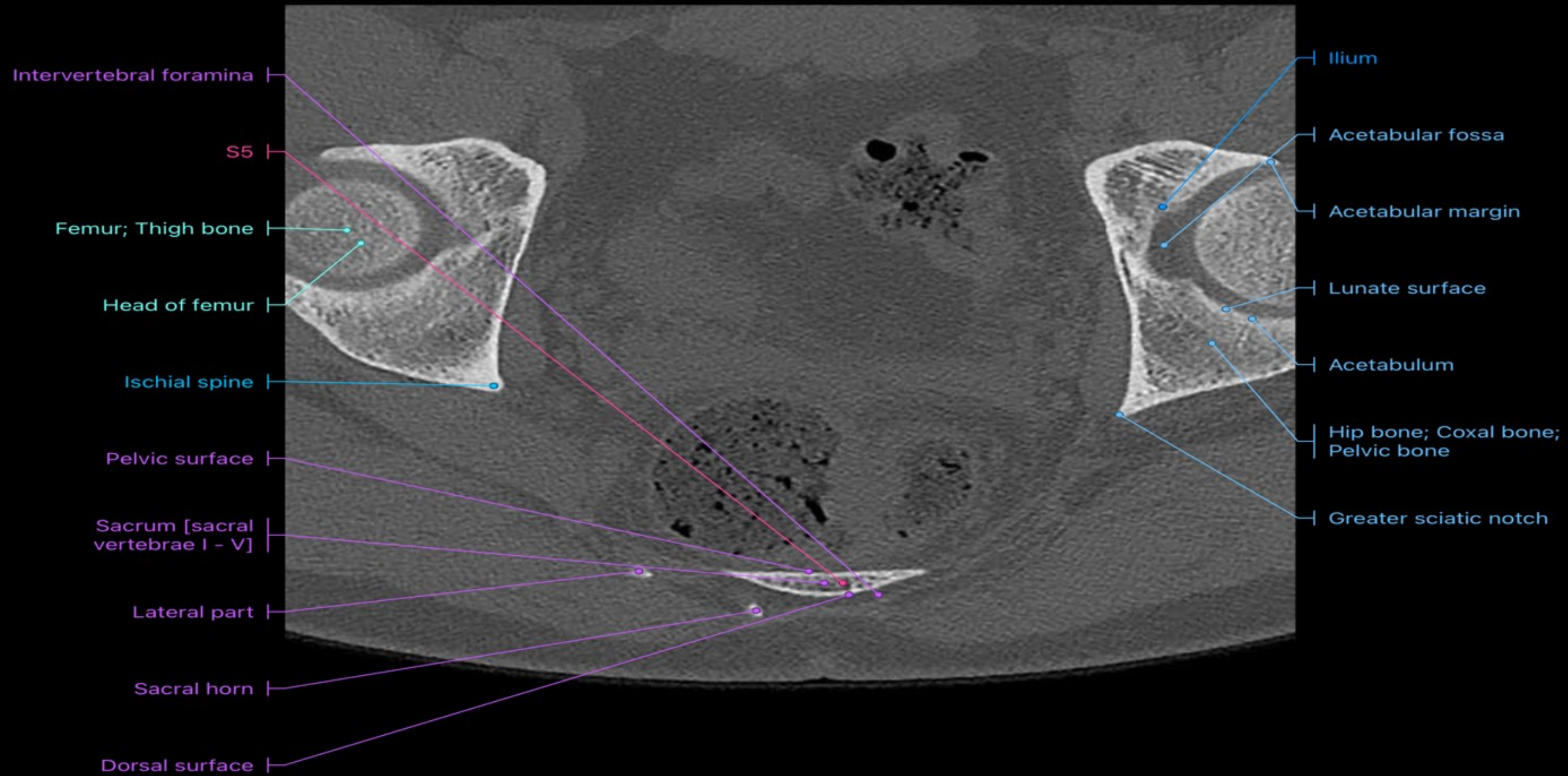












Intervertebral foramina

Femur; Thigh bone

Head of femur

Ischial spine

Pelvic surface

S5

Sacrum [sacral
vertebrae I - V]

Dorsal surface

Sacral horn

Acetabular fossa

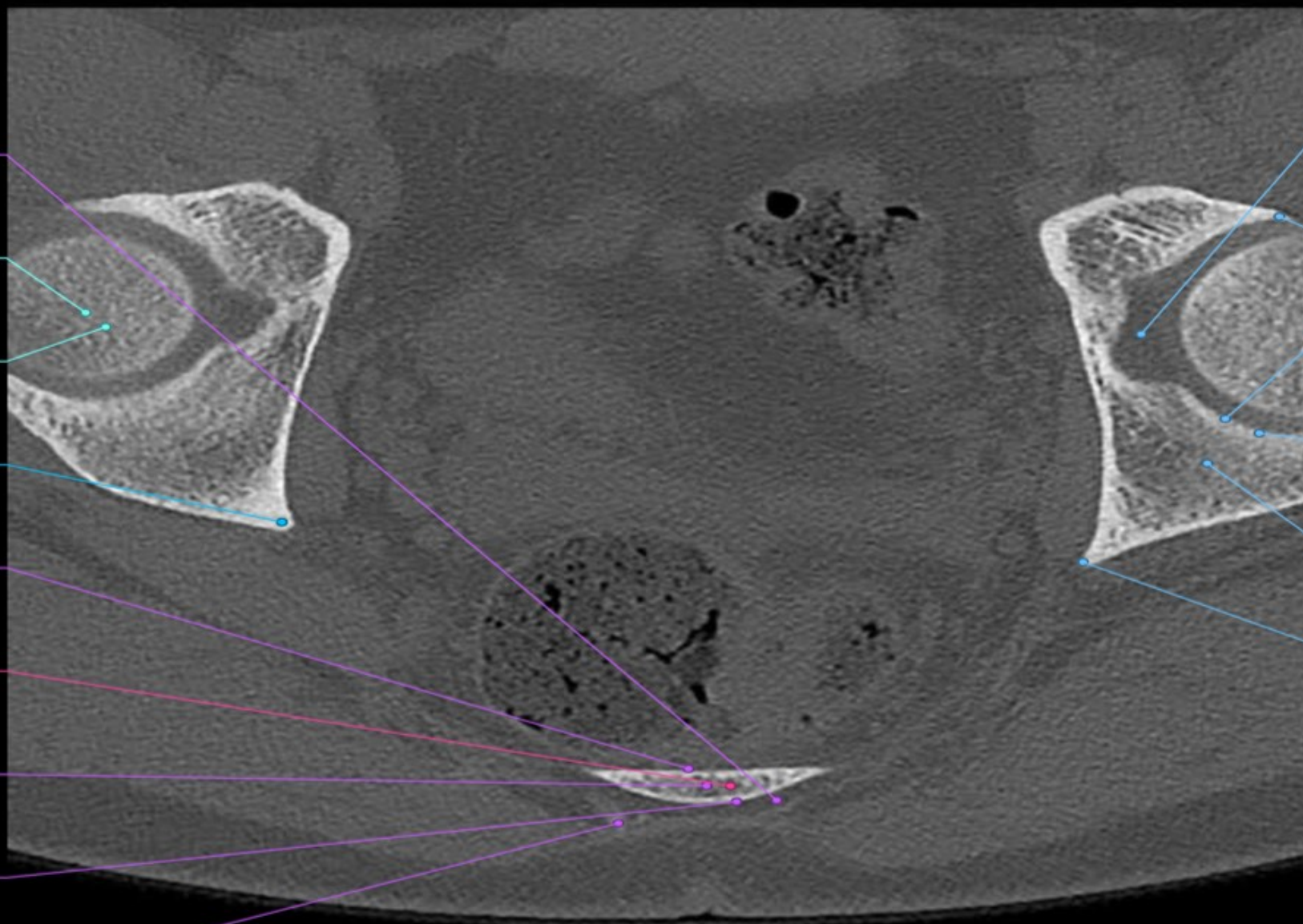
Acetabular margin

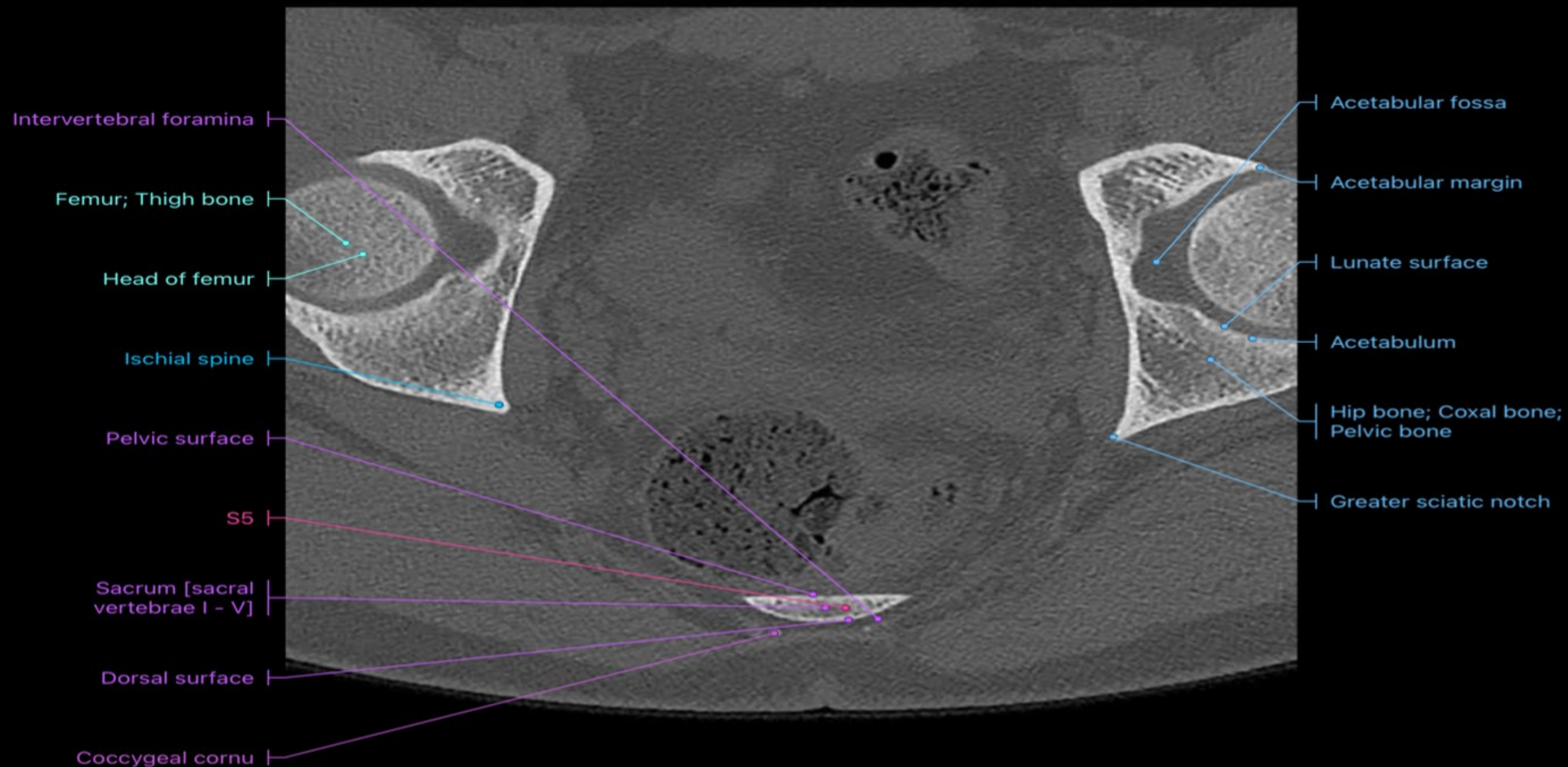
Lunate surface

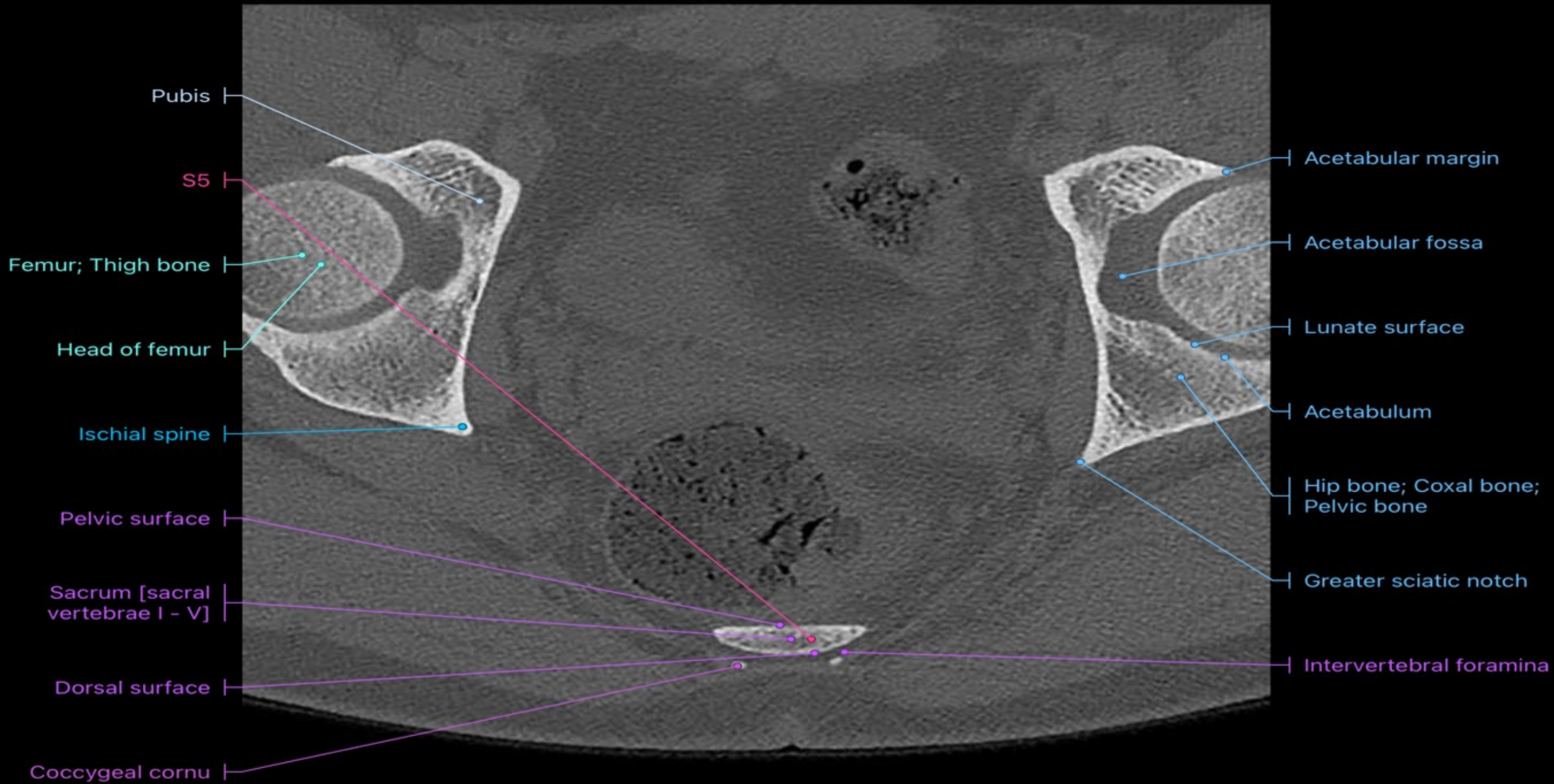
Acetabulum

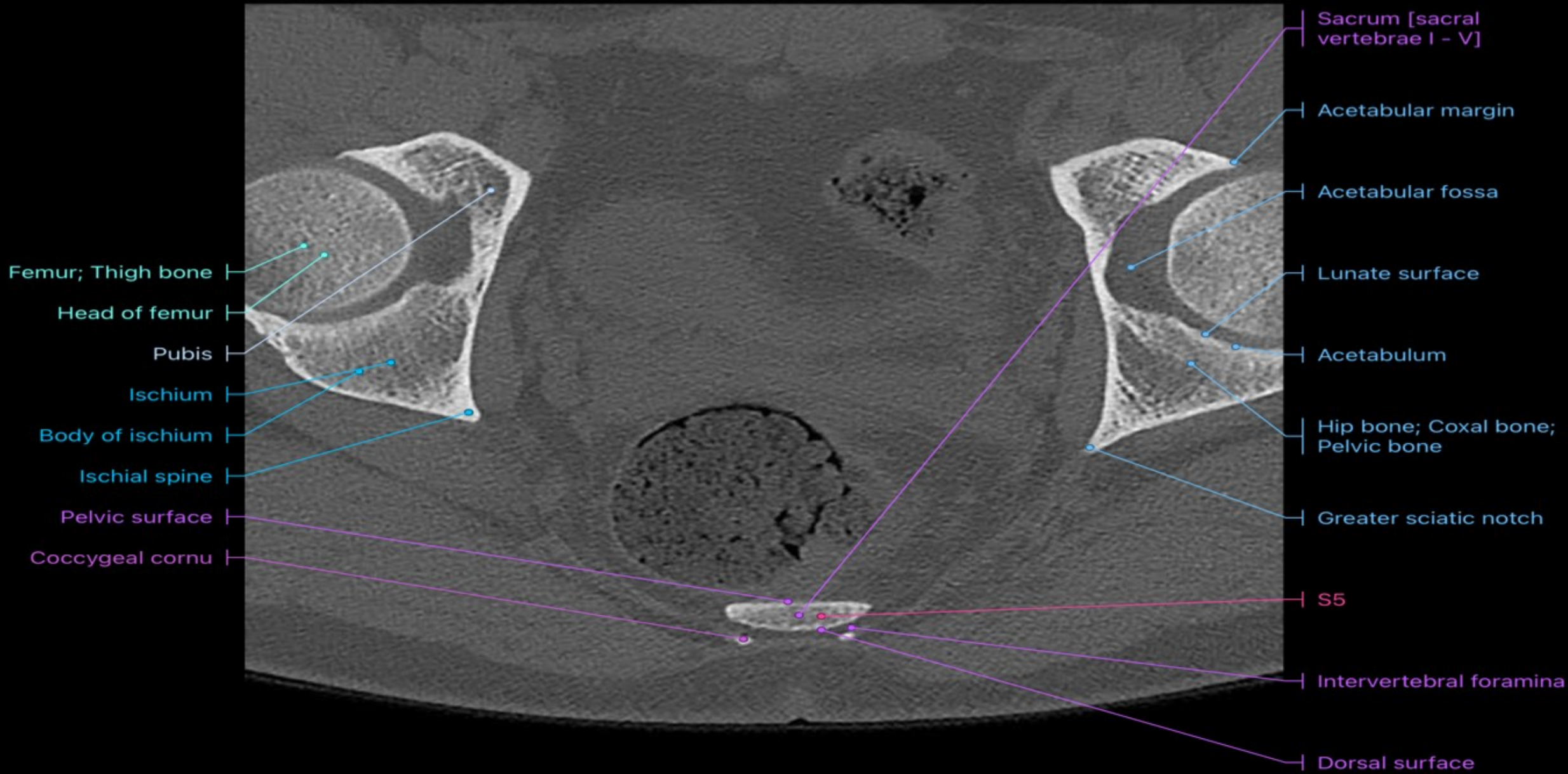
Hip bone; Coxal bone;
Pelvic bone

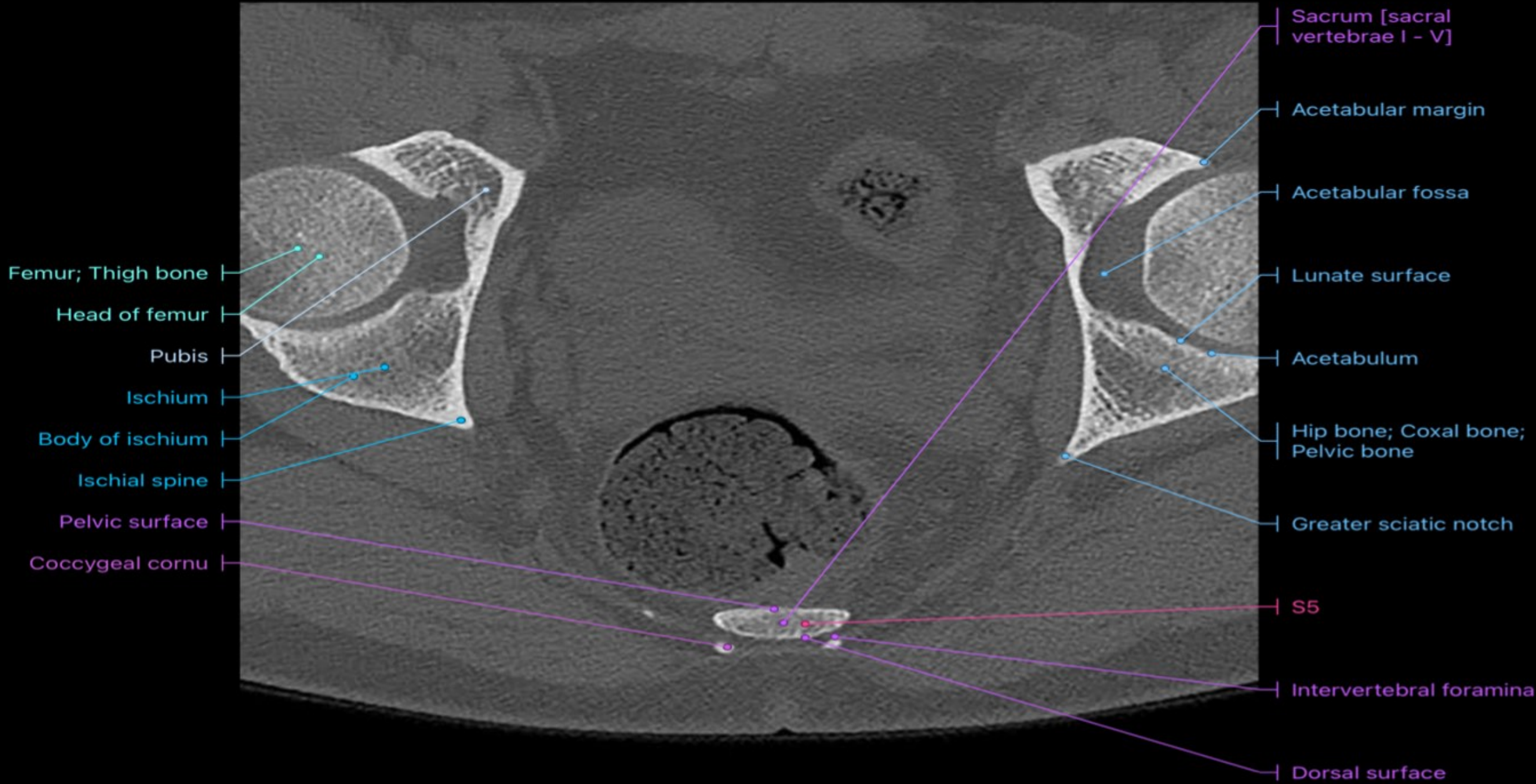
Greater sciatic notch

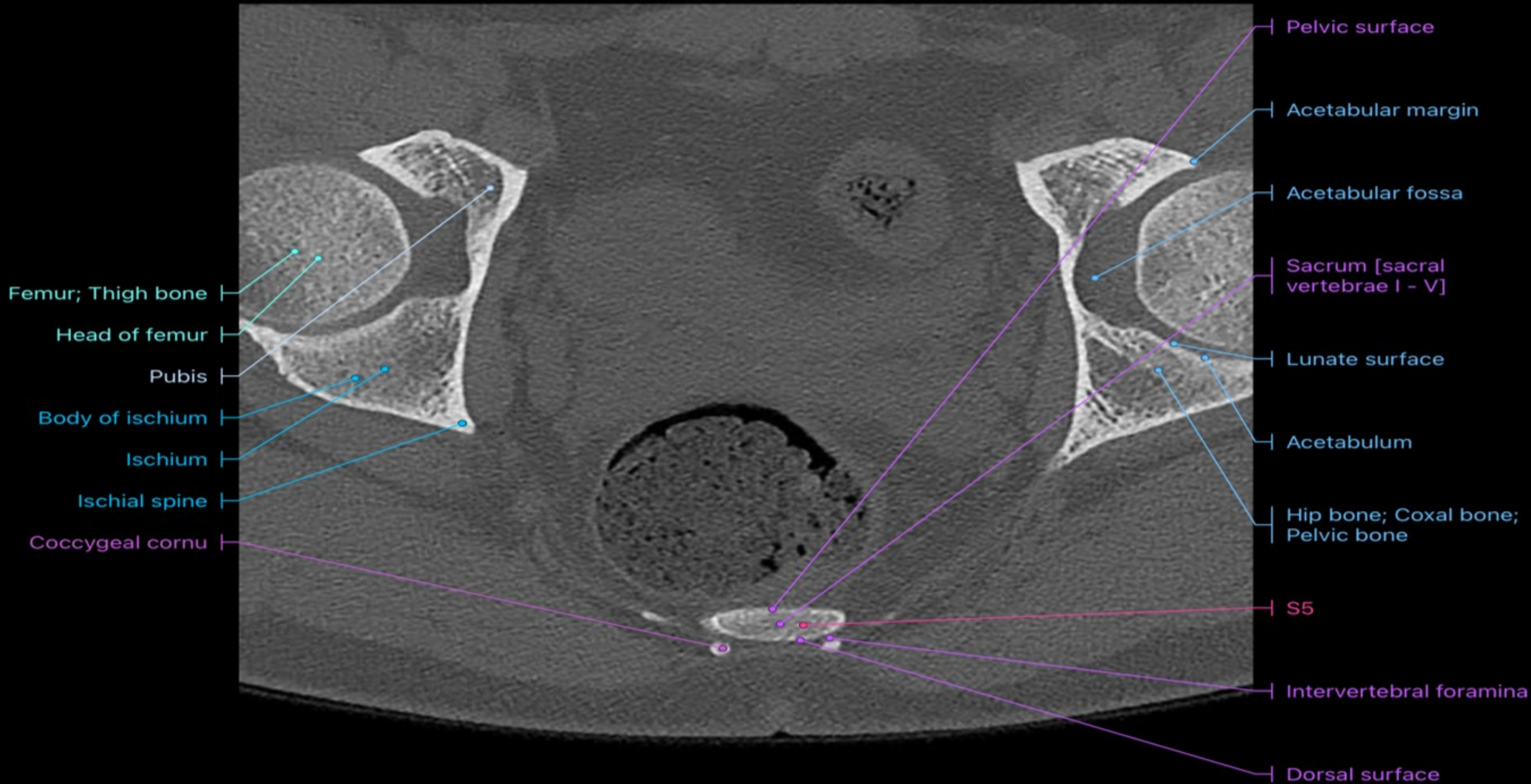


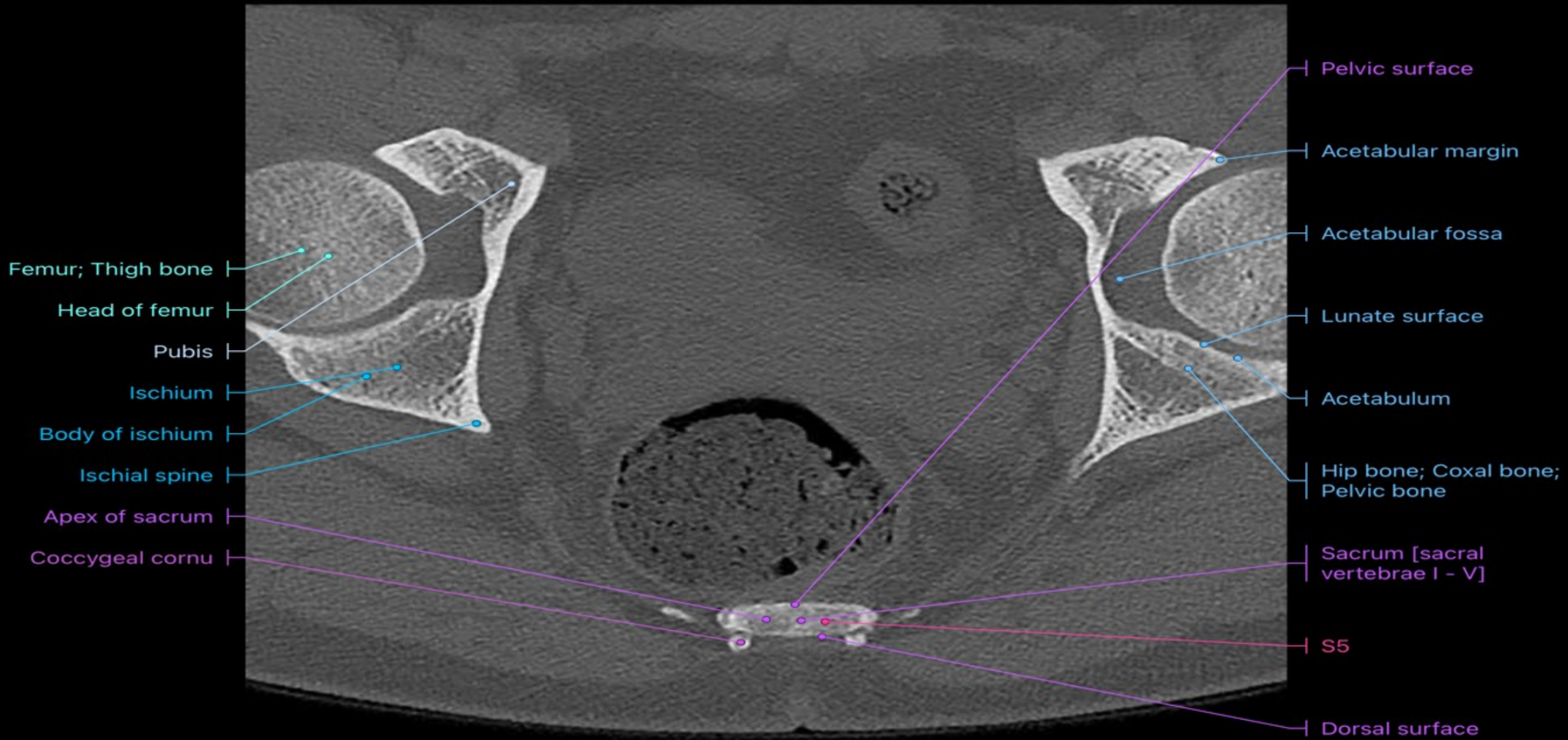


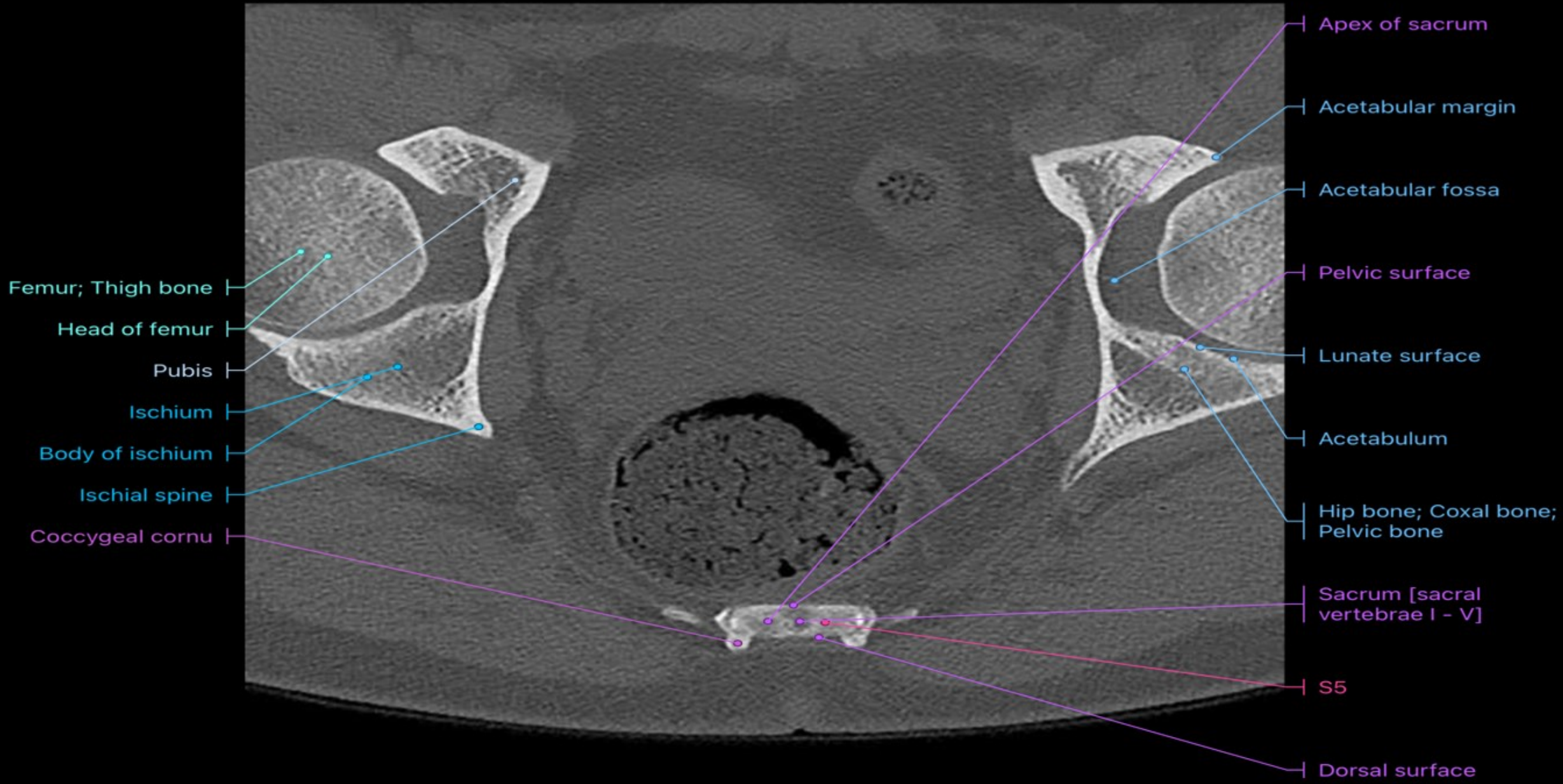


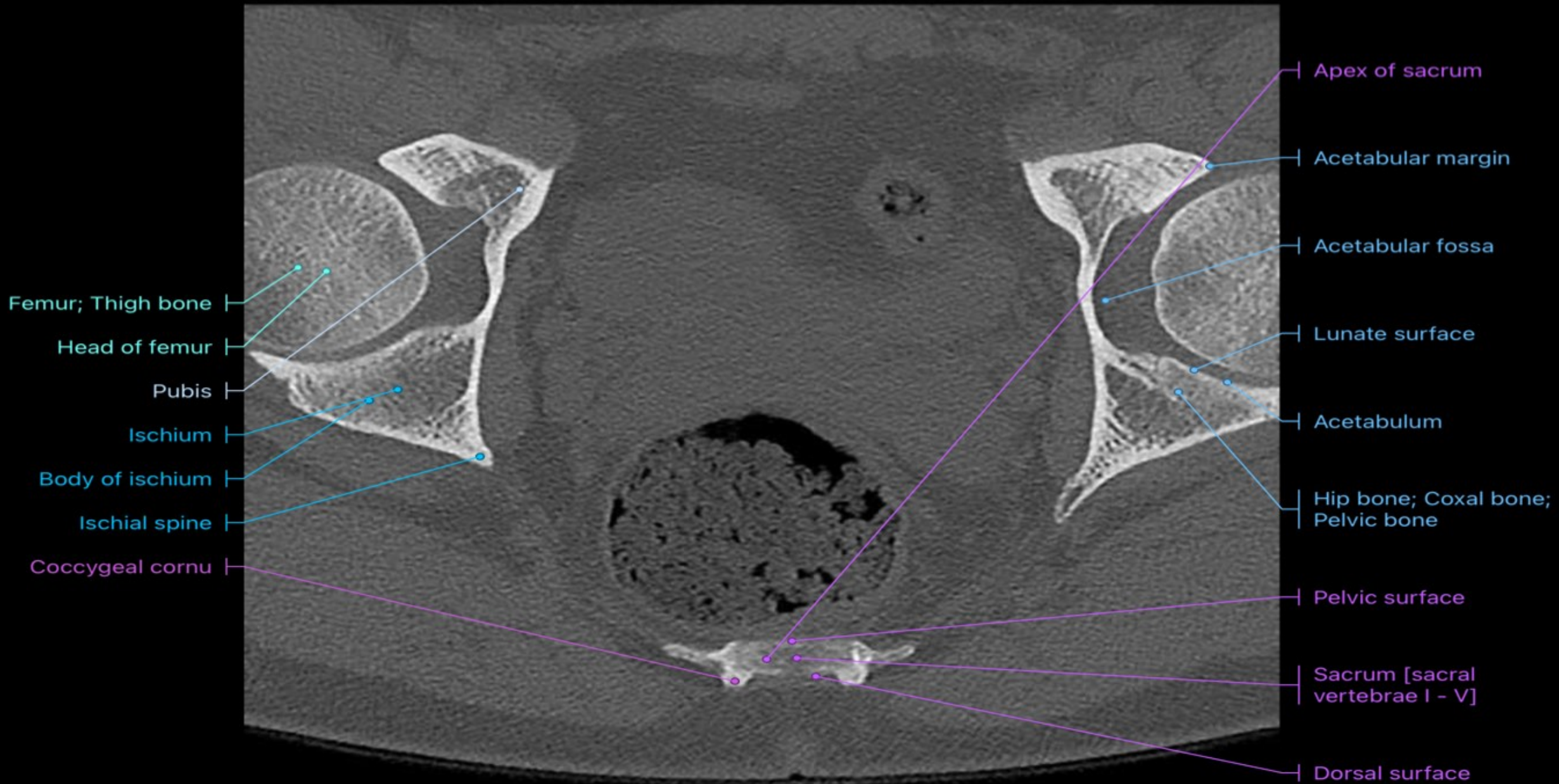


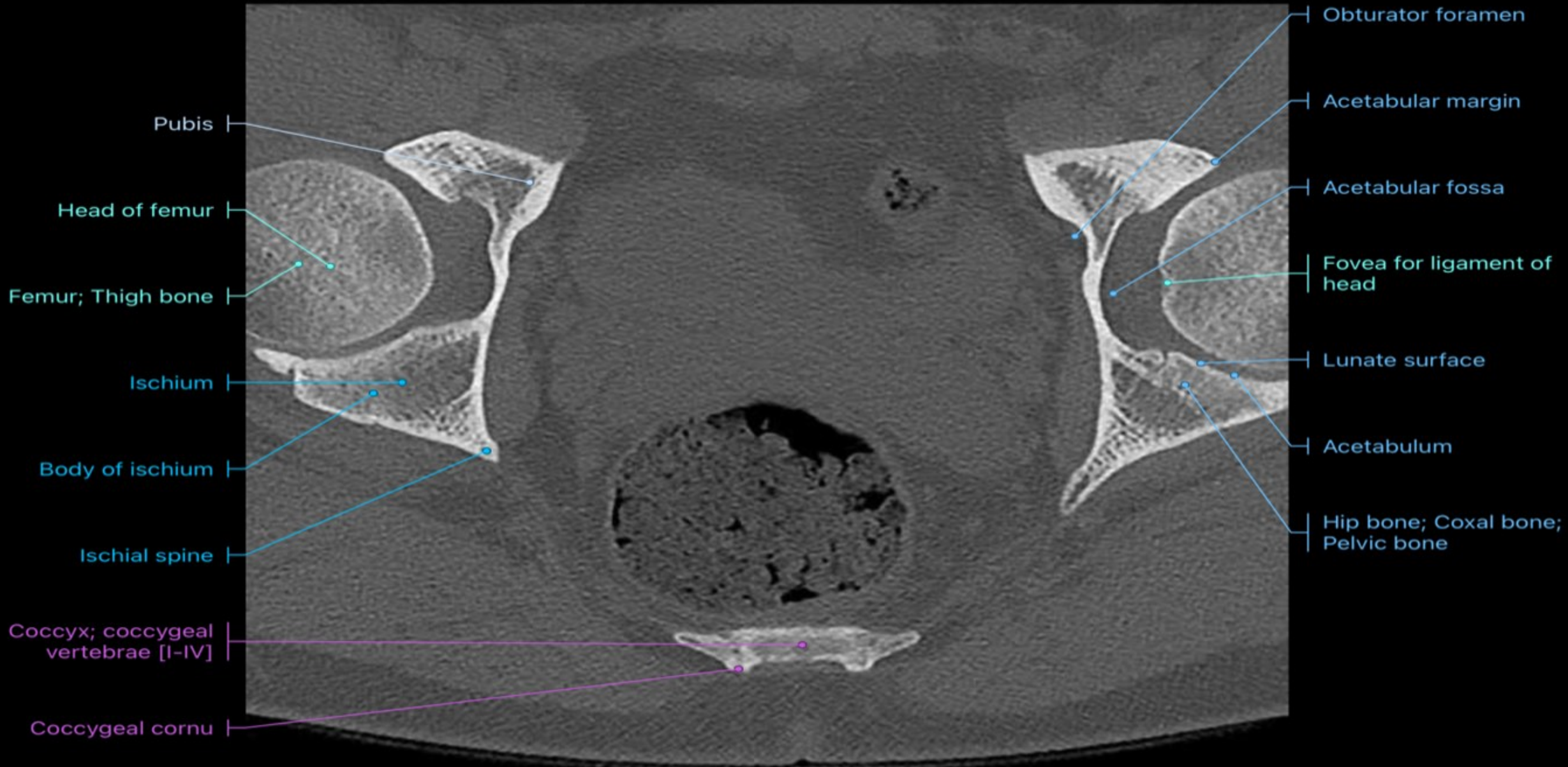


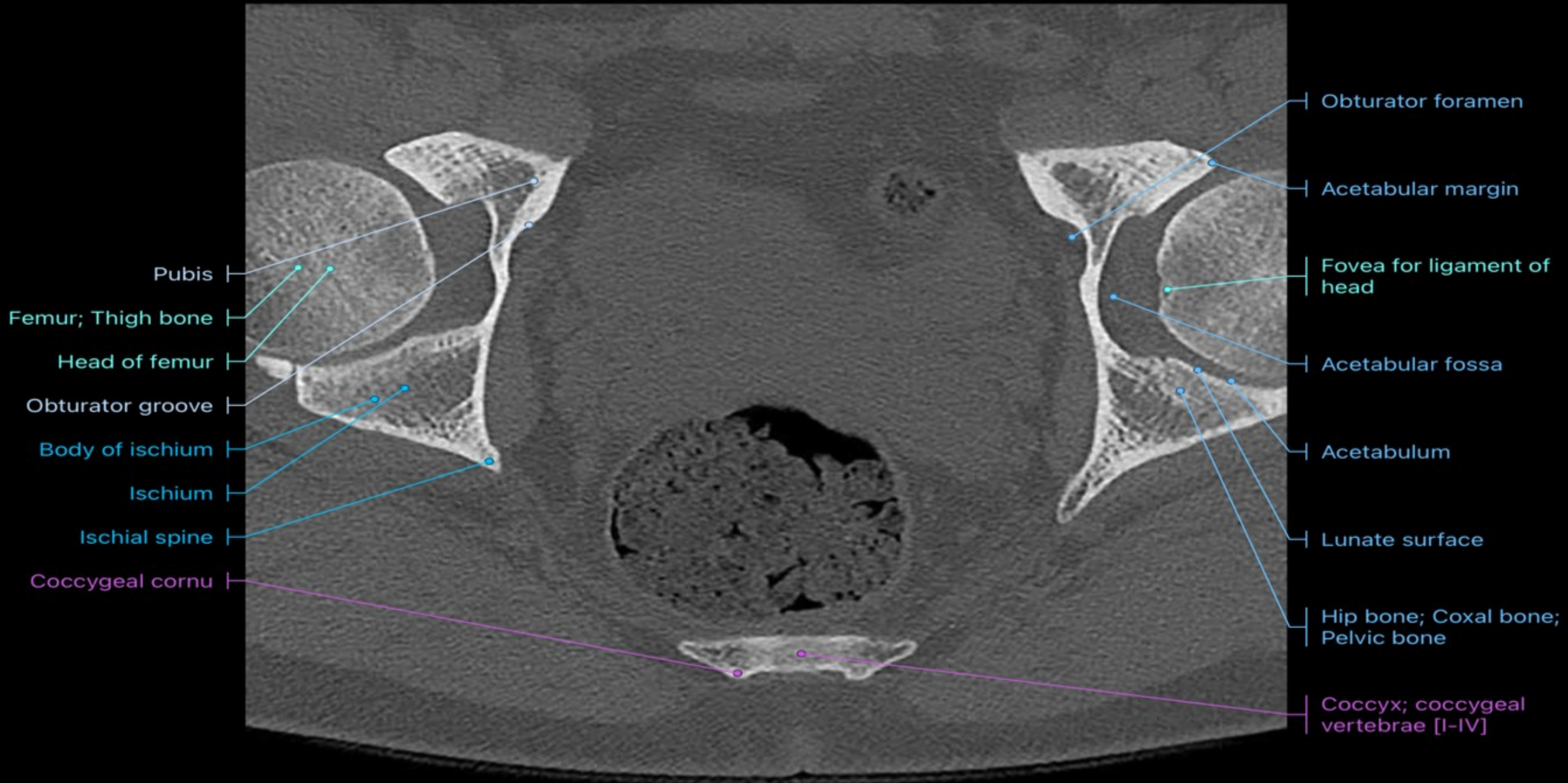


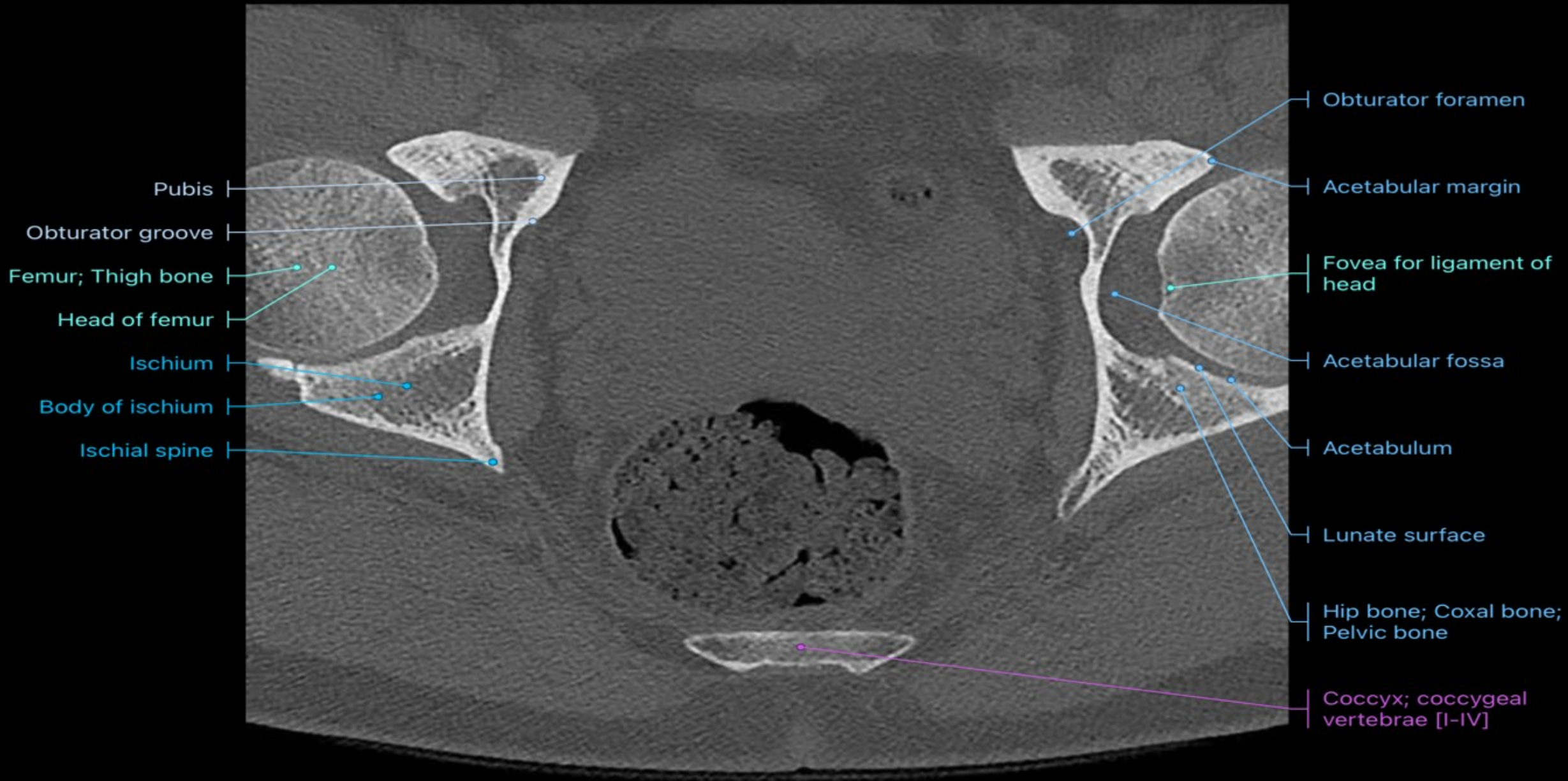


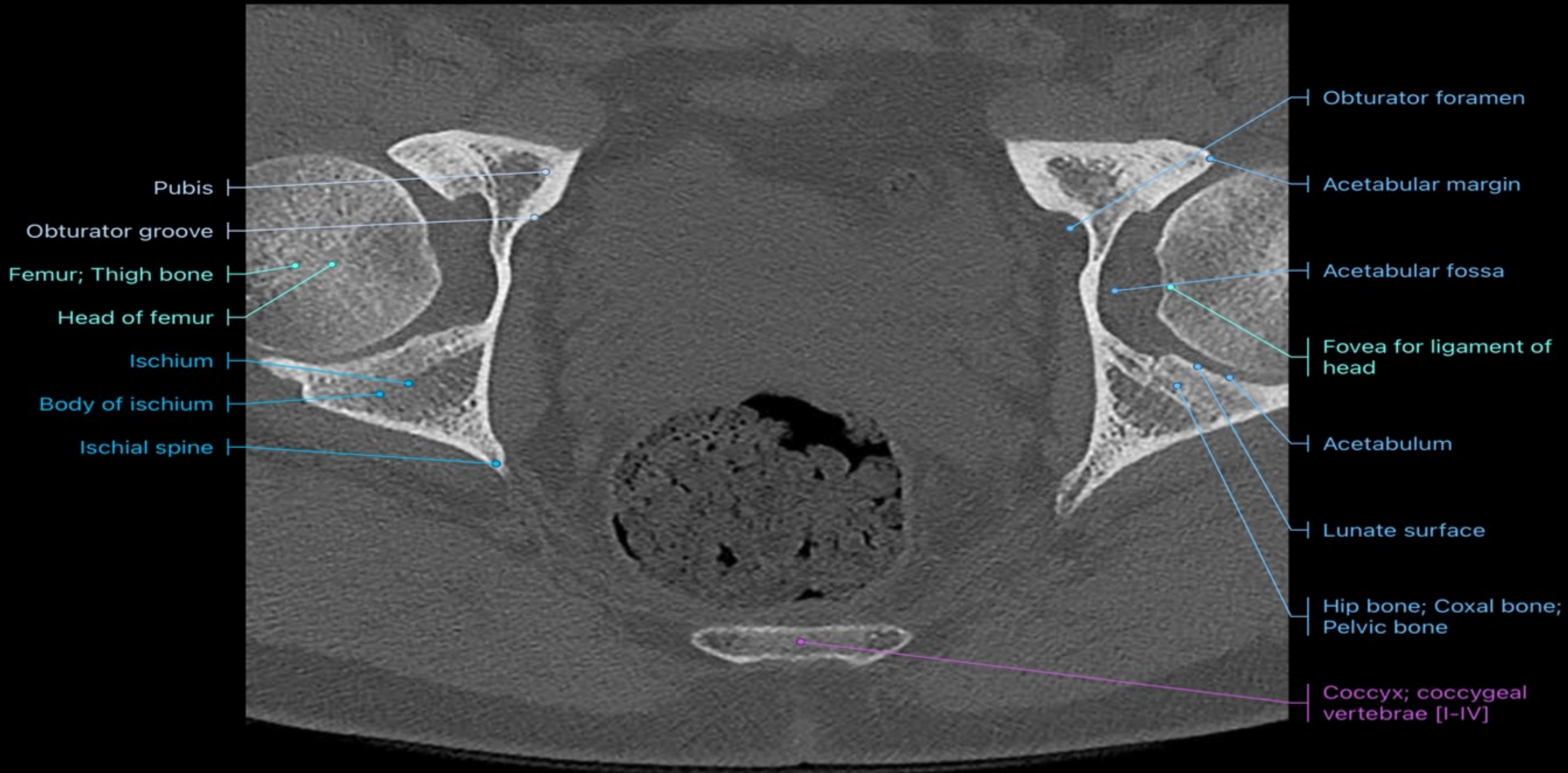












Pubis

Obturator groove

Femur; Thigh bone

Head of femur

Ischium

Body of ischium

Ischial spine

Obturator foramen

Acetabular margin

Acetabular fossa

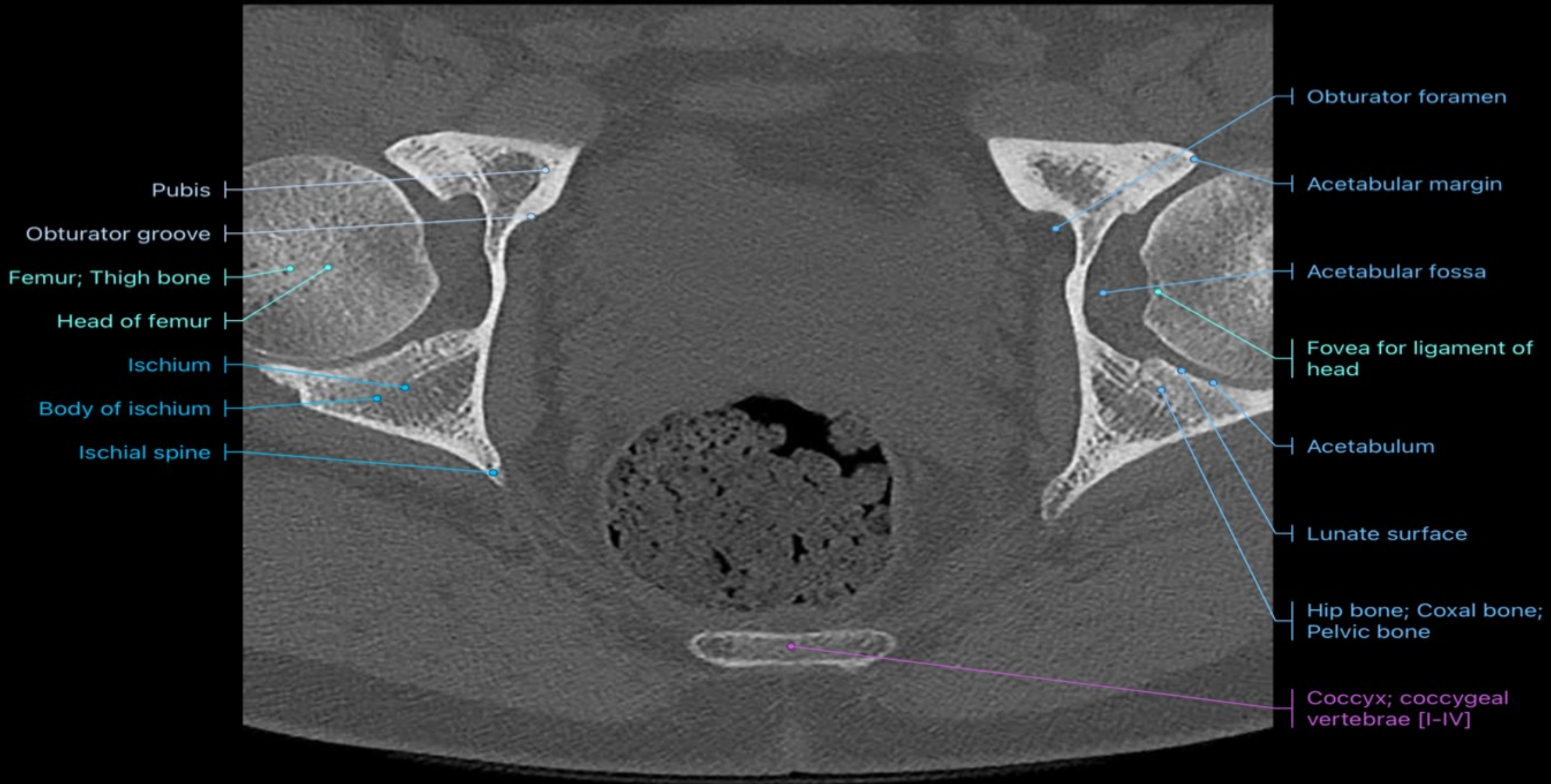
Fovea for ligament of head

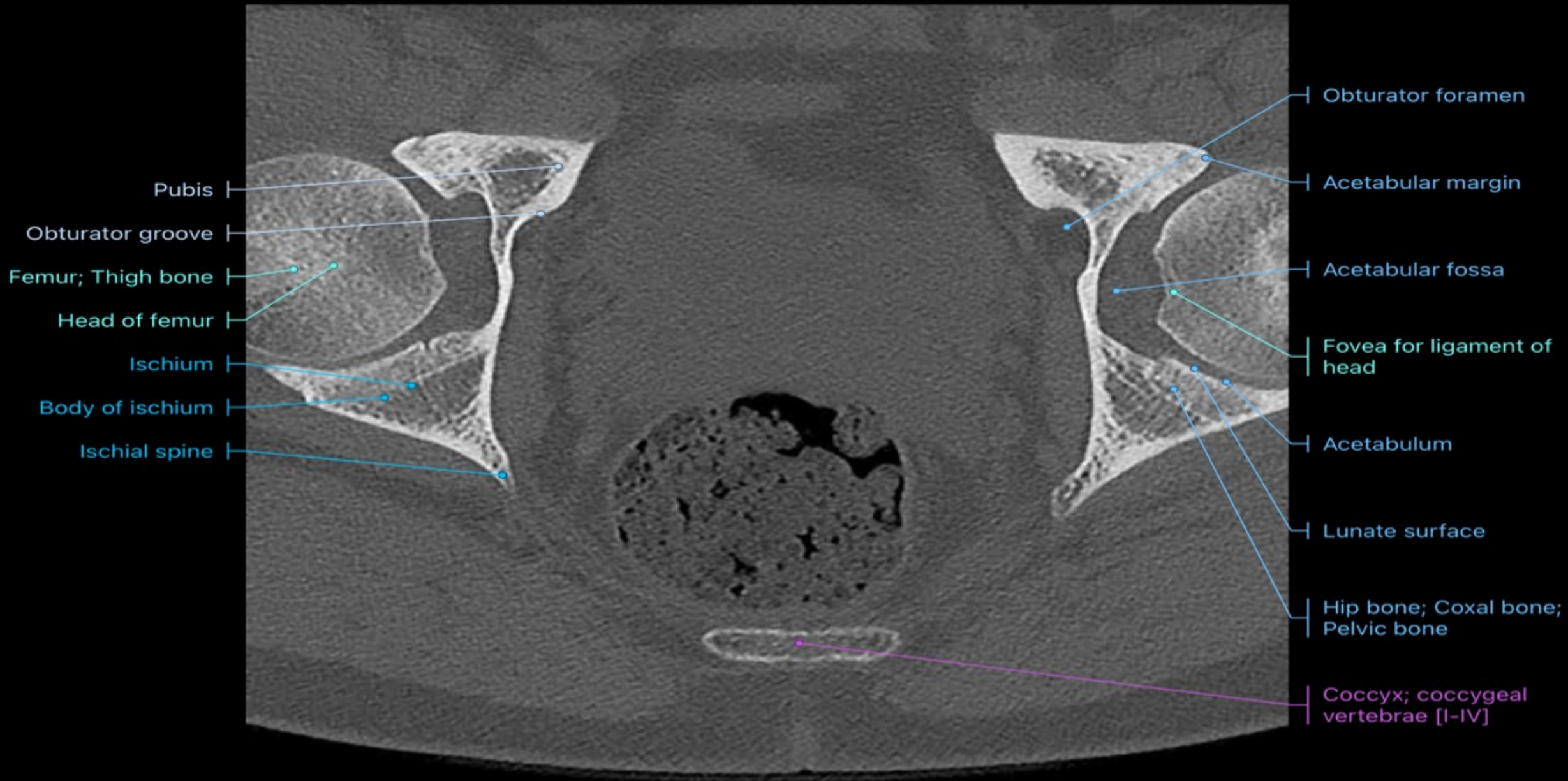
Acetabulum

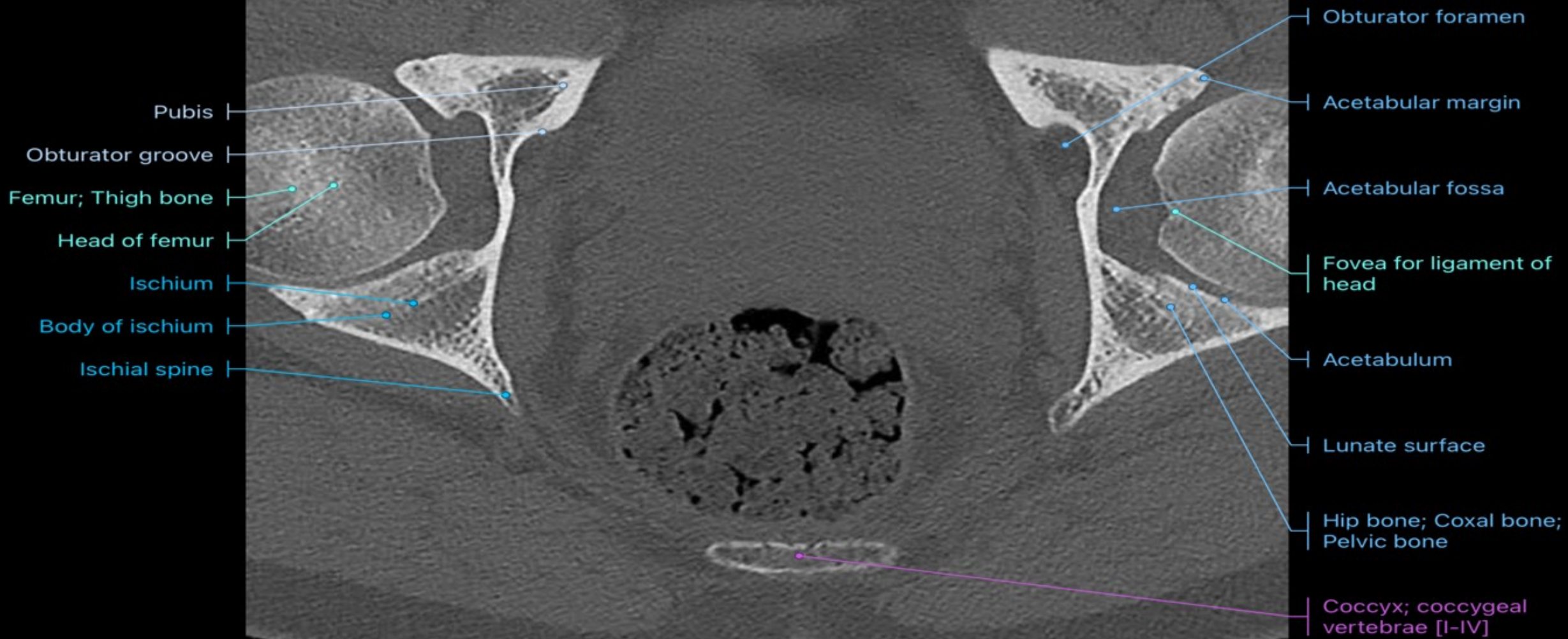
Lunate surface

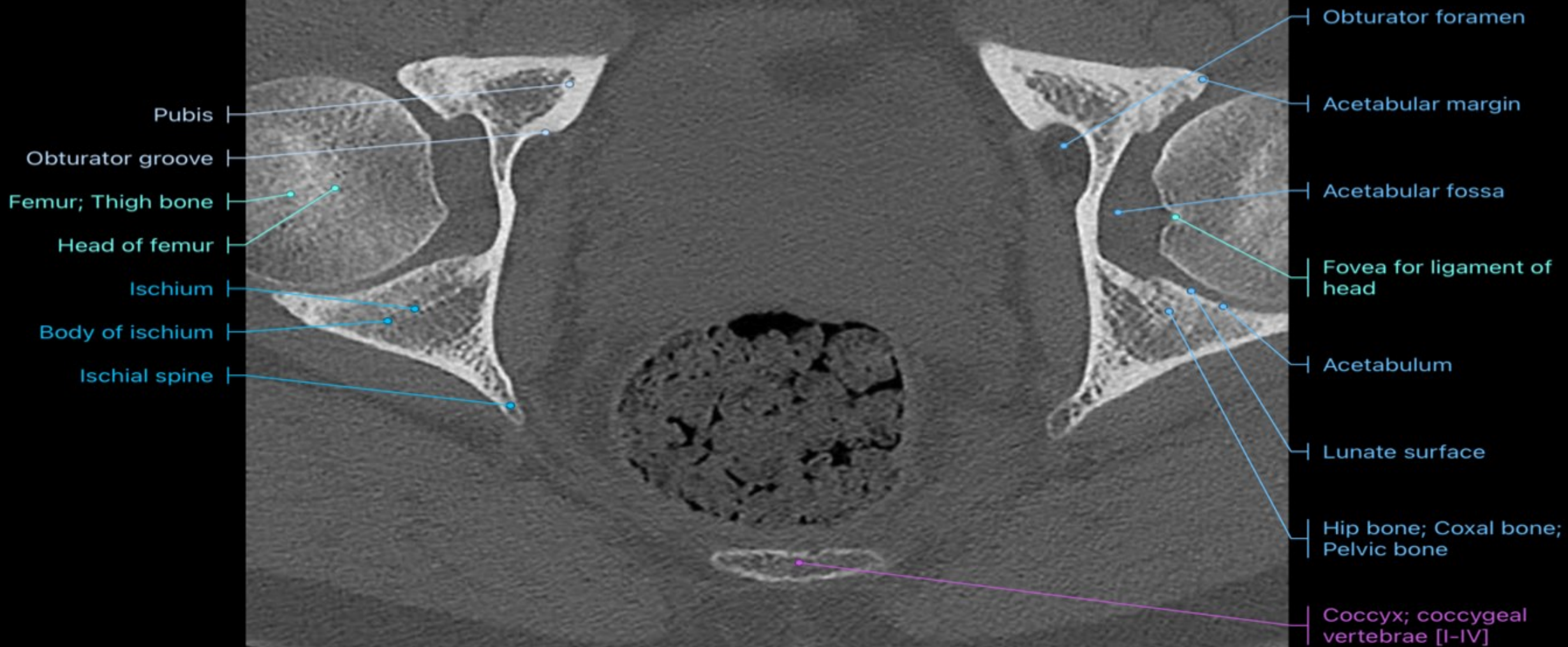
Hip bone; Coxal bone; Pelvic bone

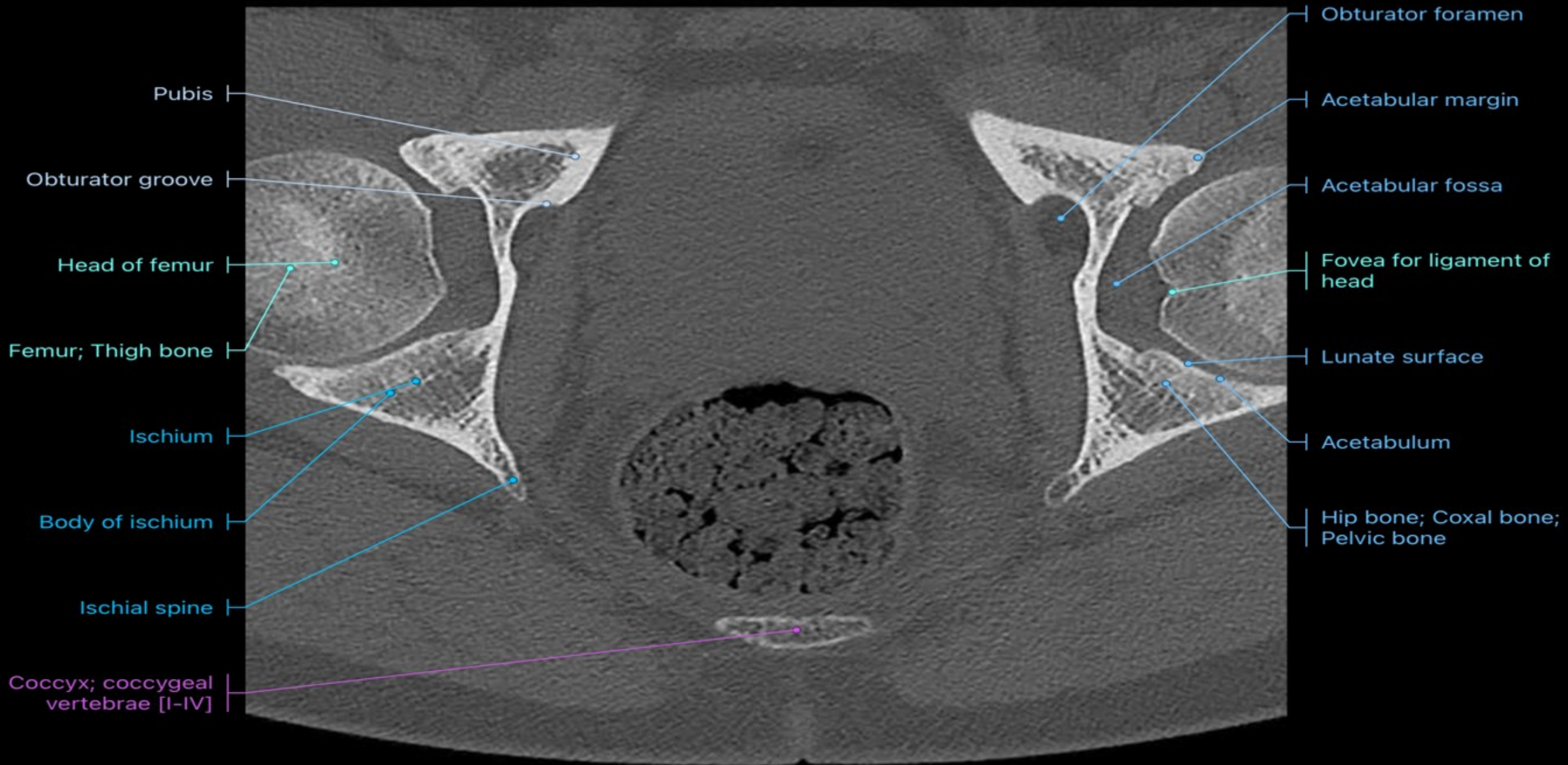
Coccyx; coccygeal vertebrae [I-IV]

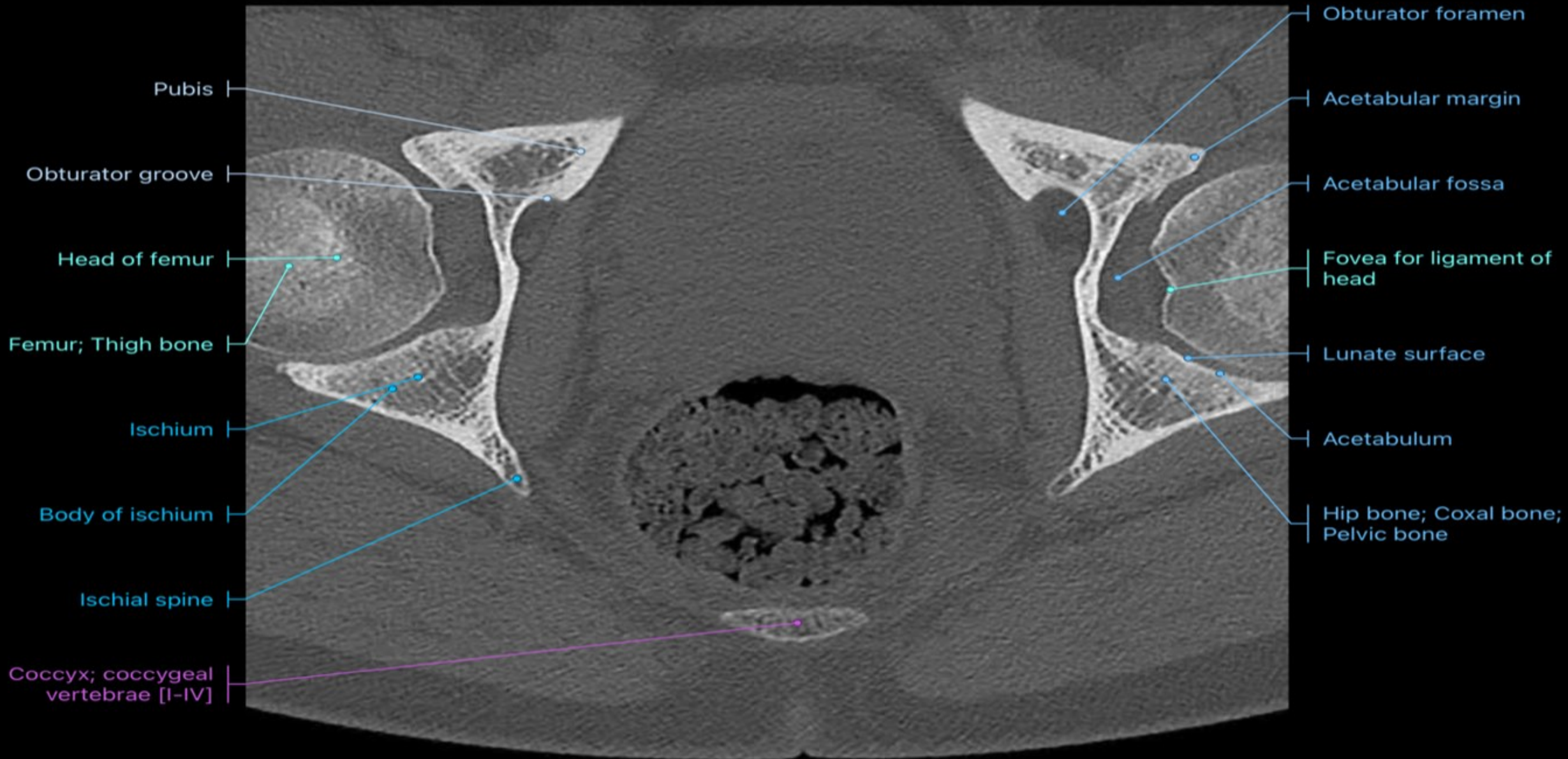












Pecten pubis; Pectineal line

Superior pubic ramus

Pubis

Obturator groove

Femur; Thigh bone

Head of femur

Body of ischium

Ischium

Ischial spine

Obturator foramen

Acetabular margin

Acetabular fossa

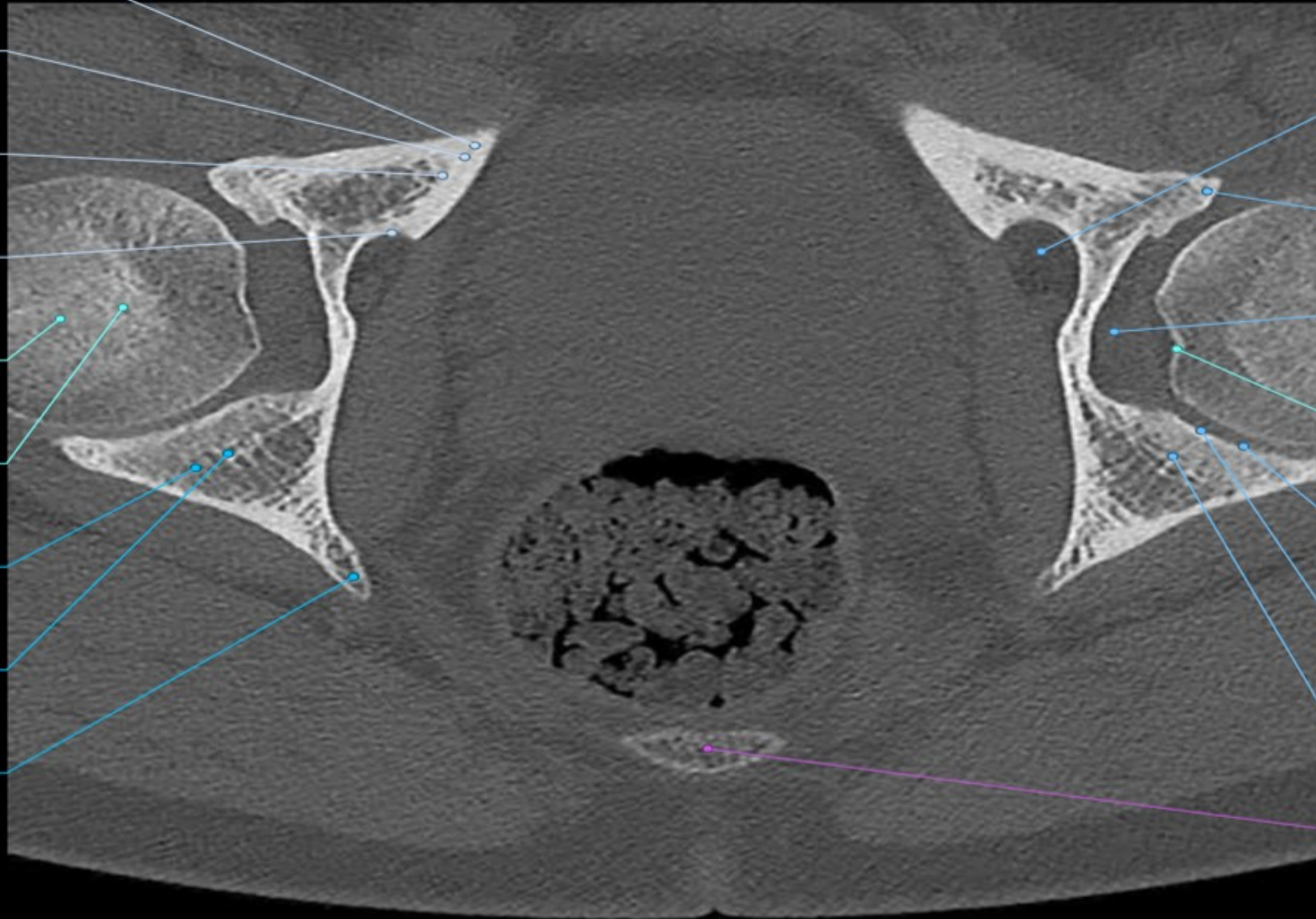
Fovea for ligament of head

Acetabulum

Lunate surface

Hip bone; Coxal bone; Pelvic bone

Coccyx; coccygeal vertebrae [I-IV]



Pecten pubis; Pectineal line

Superior pubic ramus

Pubis

Obturator groove

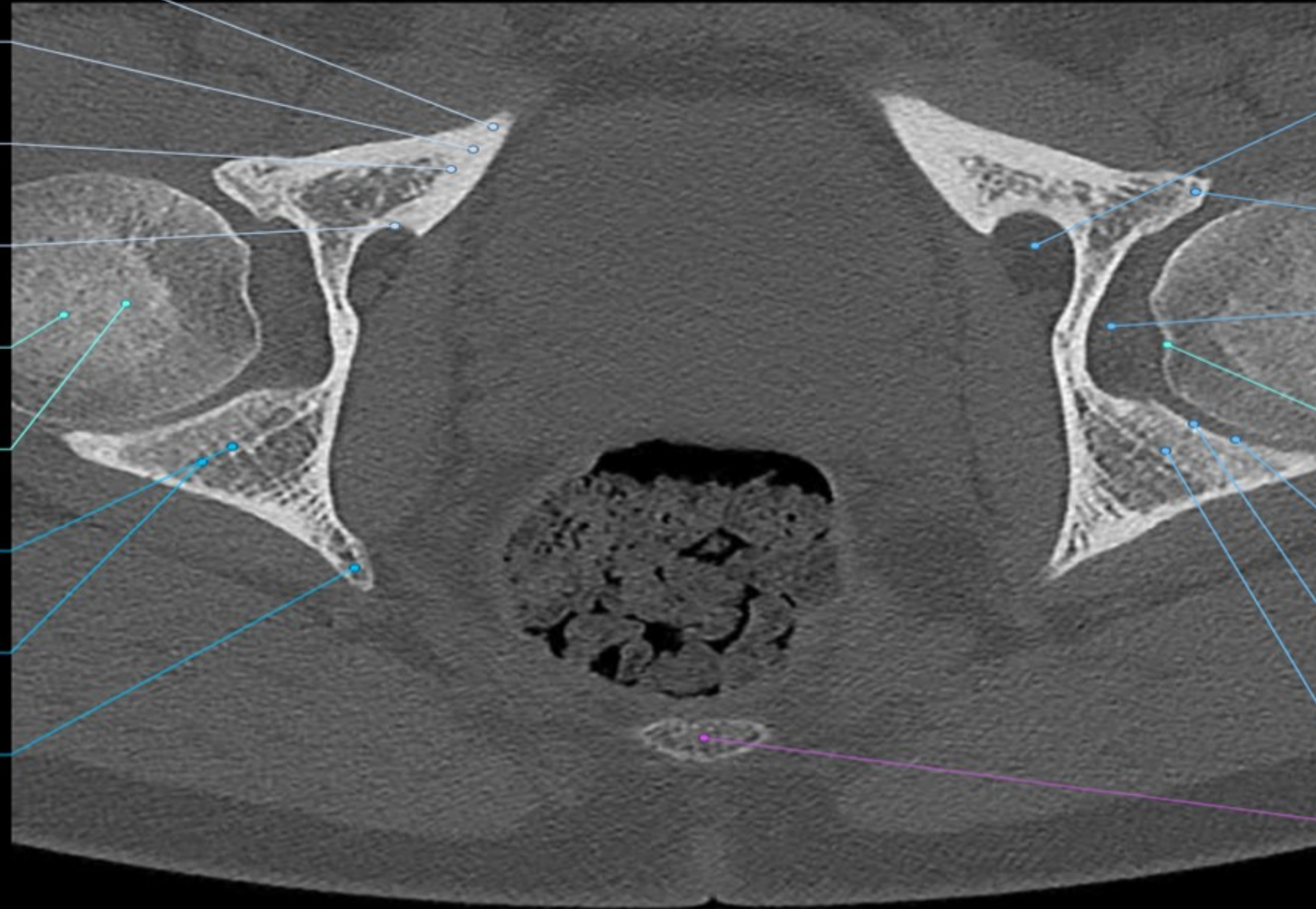
Femur; Thigh bone

Head of femur

Ischium

Body of ischium

Ischial spine



Obturator foramen

Acetabular margin

Acetabular fossa

Fovea for ligament of head

Acetabulum

Lunate surface

Hip bone; Coxal bone; Pelvic bone

Coccyx; coccygeal vertebrae [I-IV]