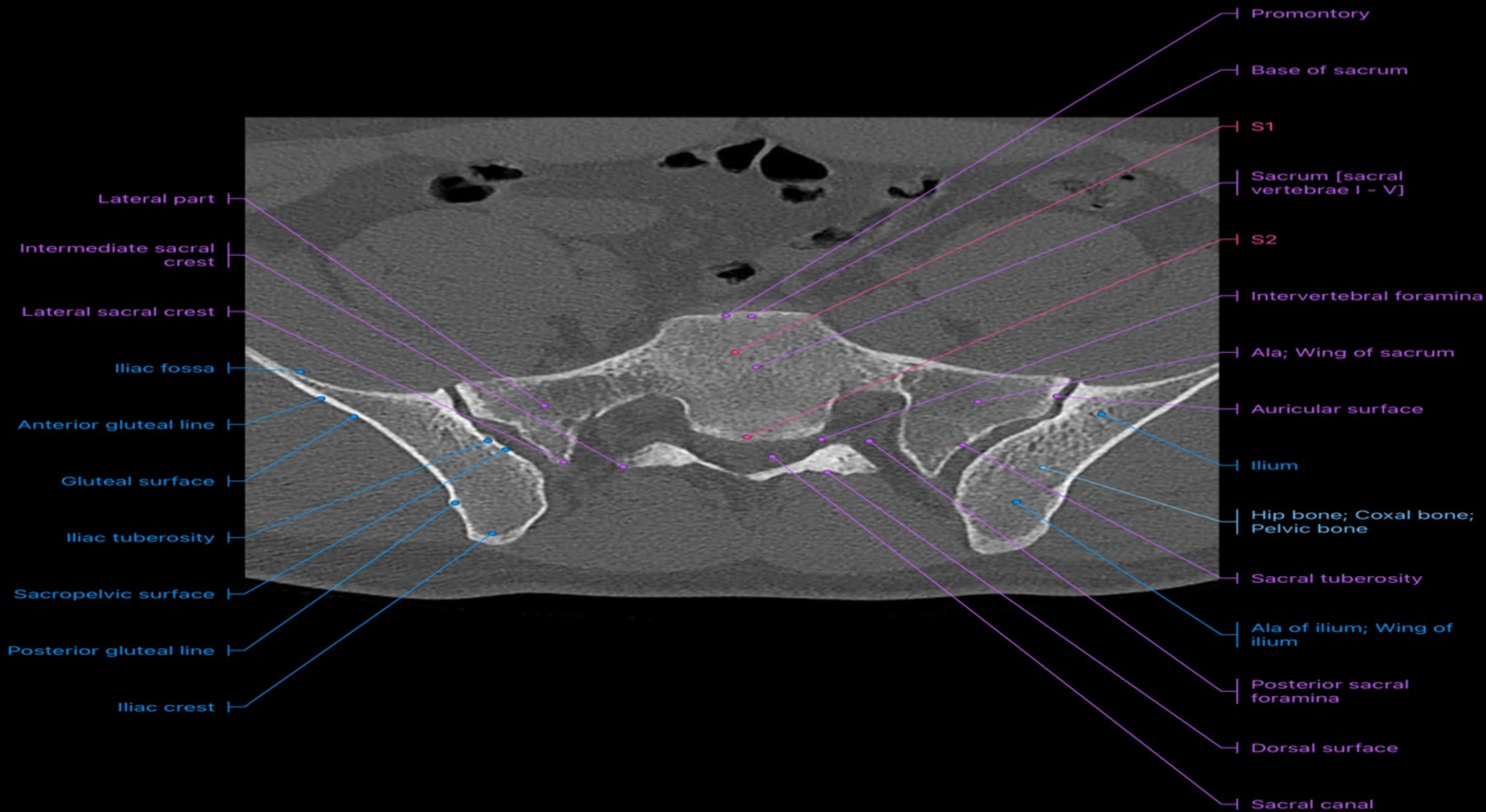
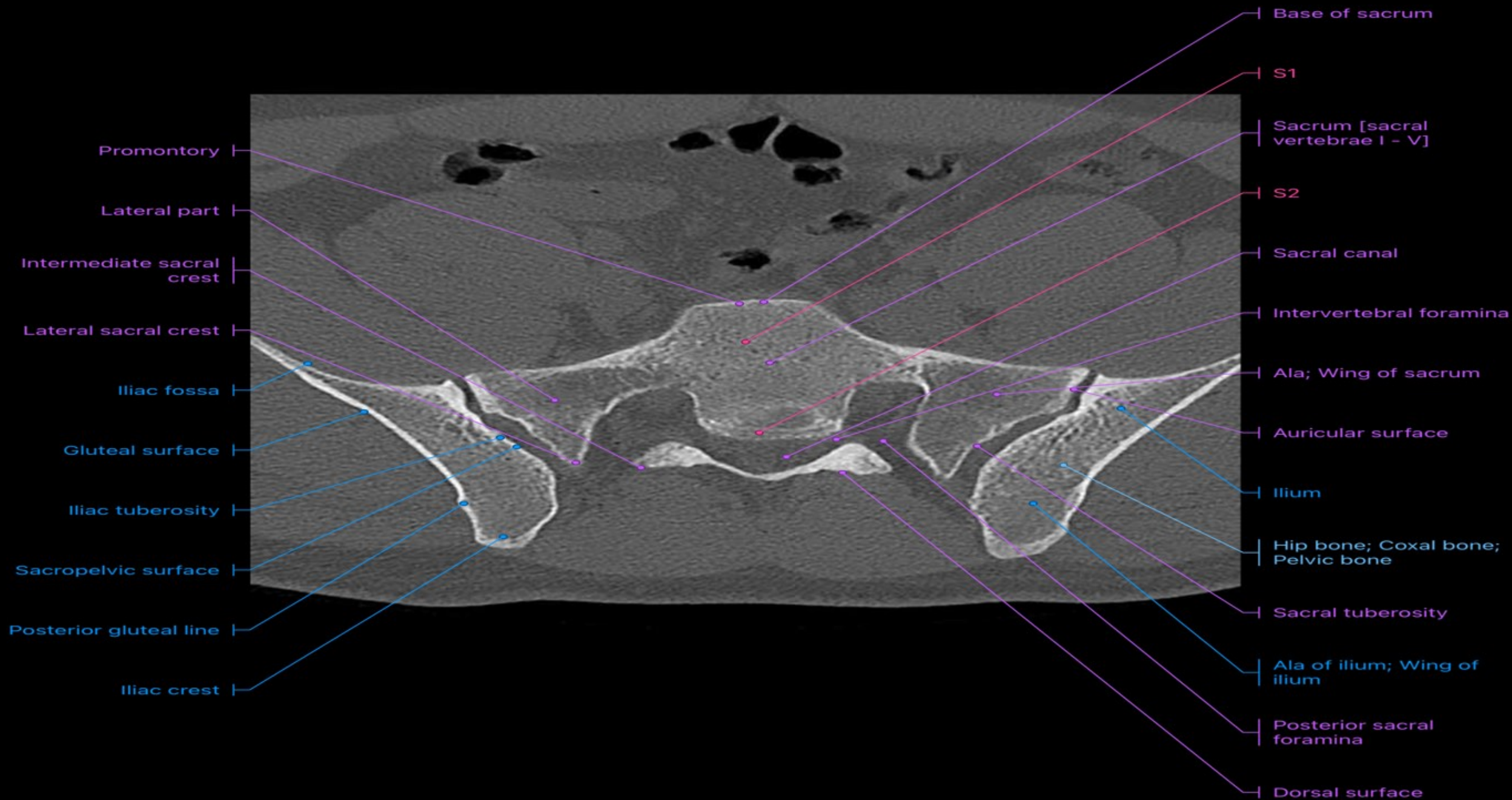
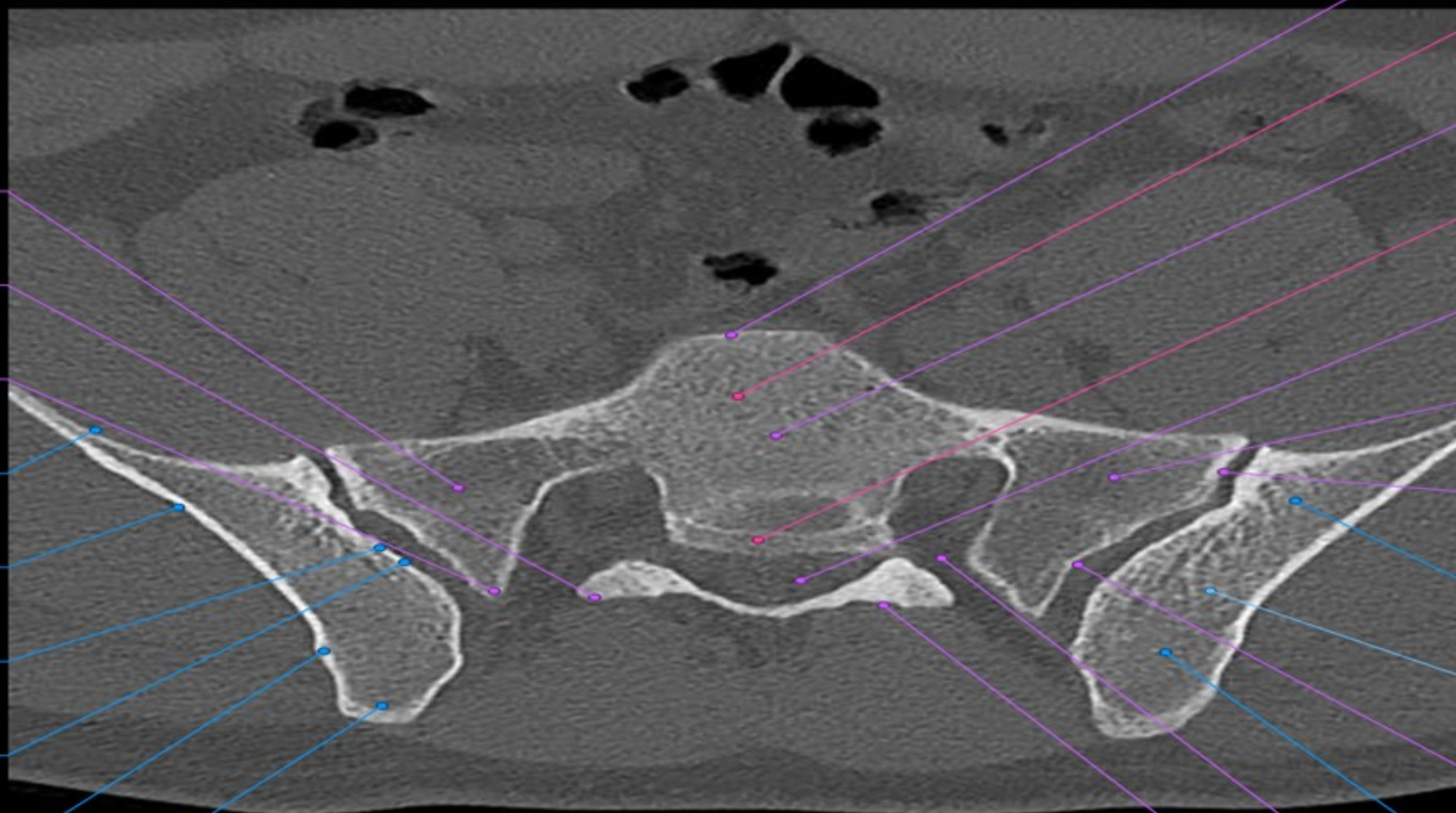


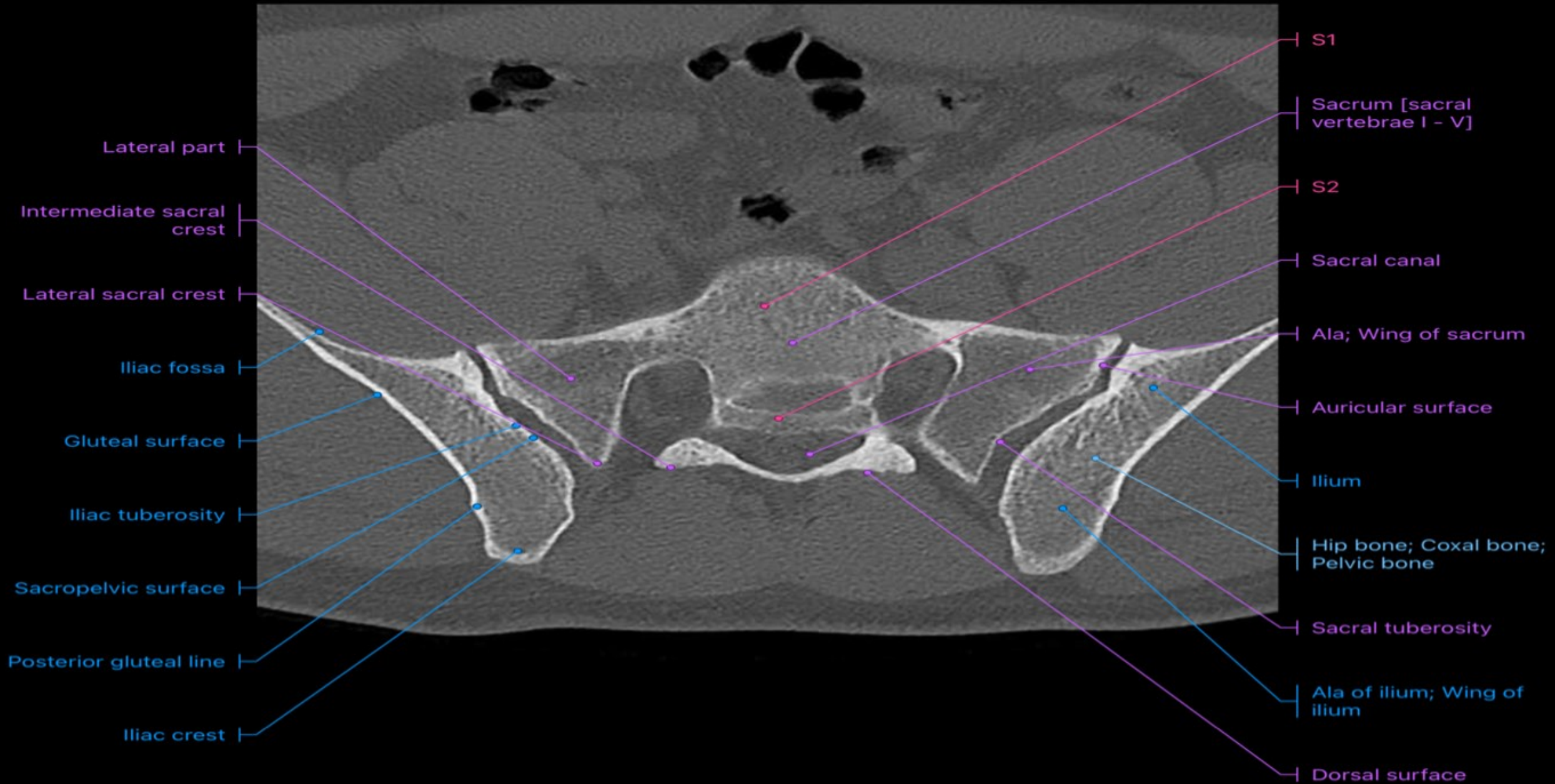


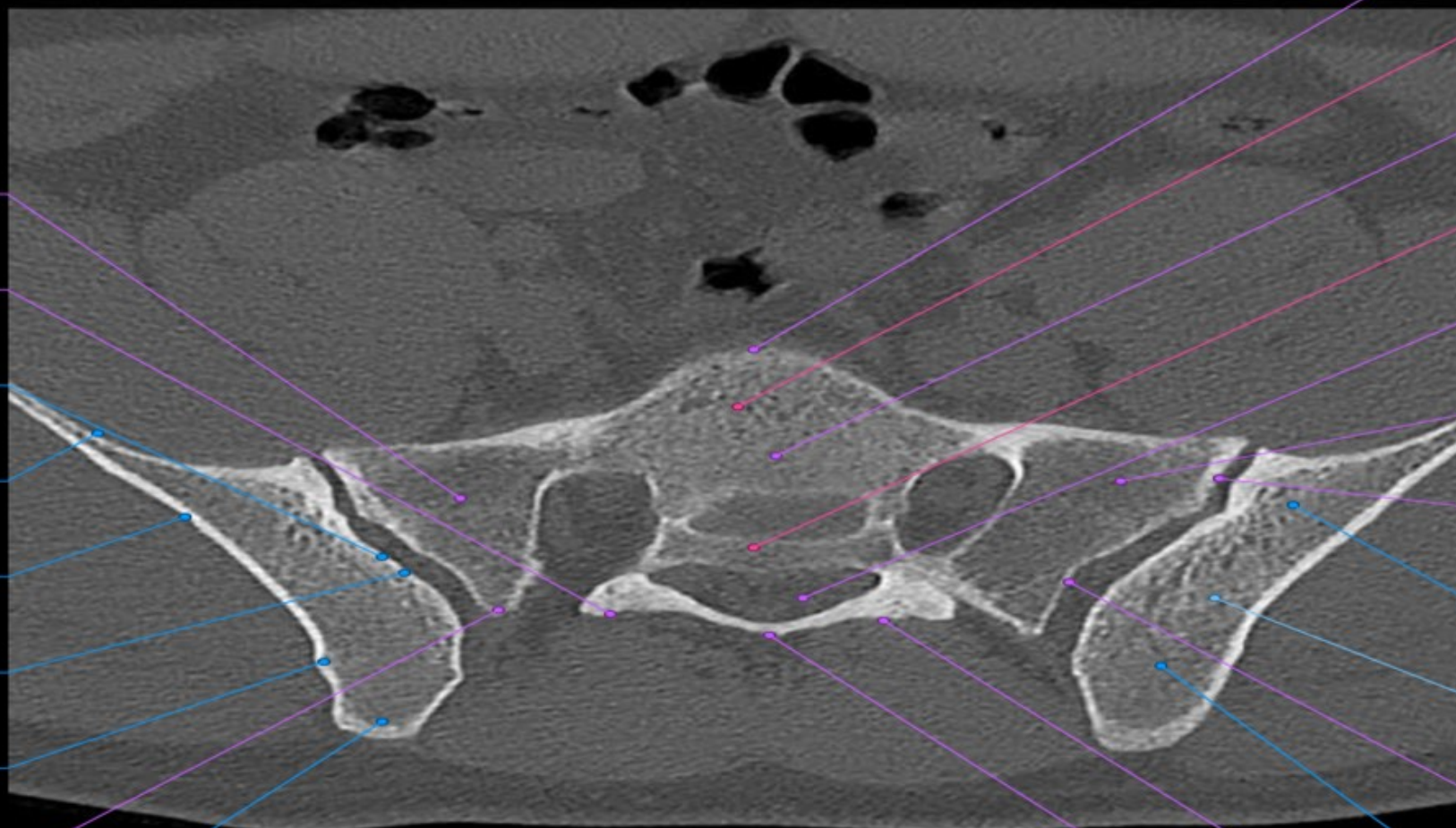




Lateral part
Intermediate sacral crest
Lateral sacral crest
Iliac fossa
Gluteal surface
Iliac tuberosity
Sacropelvic surface
Posterior gluteal line
Iliac crest

Promontory
S1
Sacrum [sacral vertebrae I - V]
S2
Sacral canal
Ala; Wing of sacrum
Auricular surface
Ilium
Hip bone; Coxal bone; Pelvic bone
Sacral tuberosity
Ala of ilium; Wing of ilium
Posterior sacral foramina
Dorsal surface





Lateral part

Intermediate sacral crest

Iliac tuberosity

Iliac fossa

Gluteal surface

Sacropelvic surface

Posterior gluteal line

Lateral sacral crest

Iliac crest

Pelvic surface

S1

Sacrum [sacral
vertebrae I - V]

S2

Sacral canal

Ala; Wing of sacrum

Auricular surface

Ilium

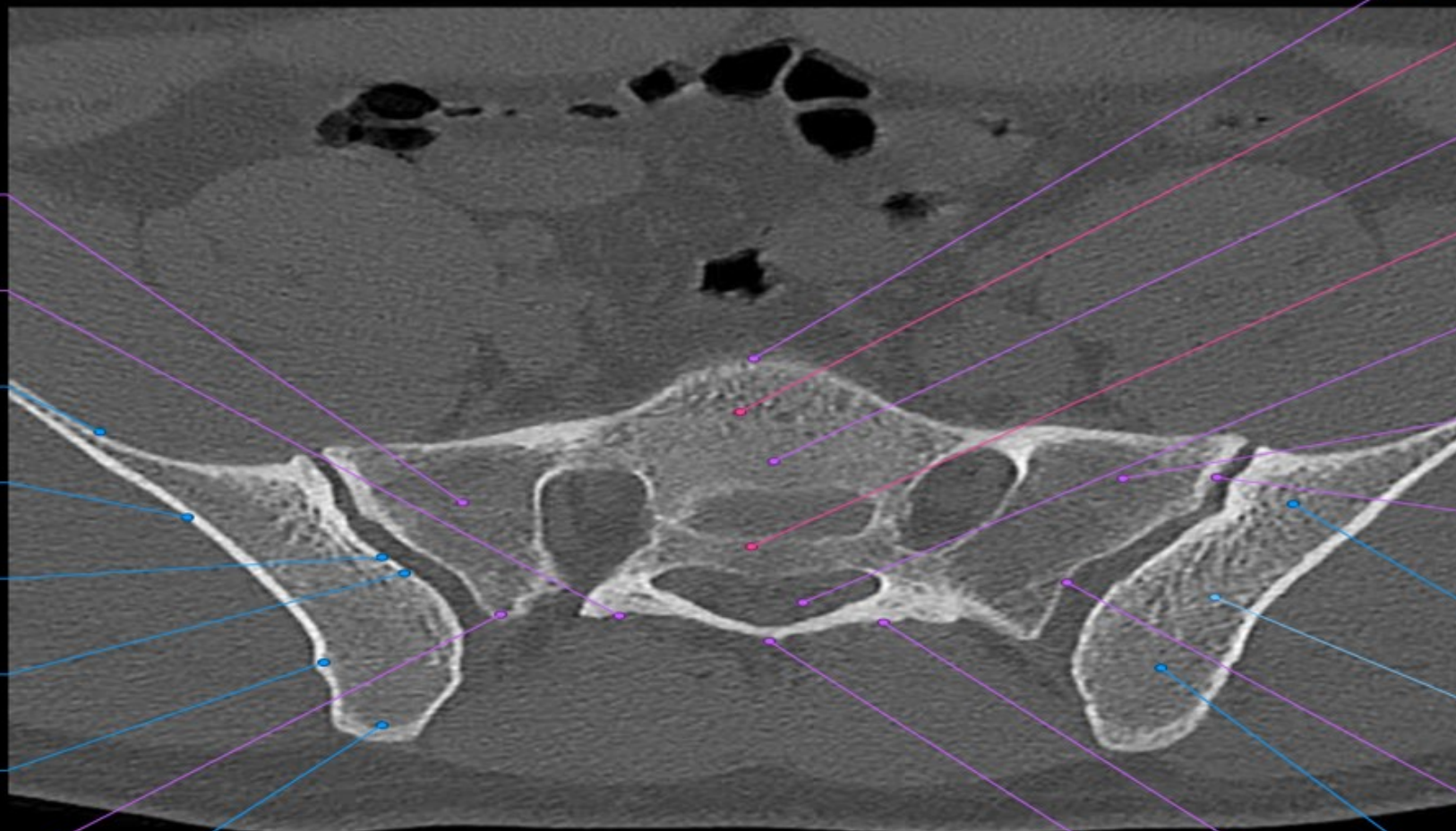
Hip bone; Coxal bone;
Pelvic bone

Sacral tuberosity

Ala of ilium; Wing of
ilium

Dorsal surface

Median sacral crest



Lateral part

Intermediate sacral crest

Iliac fossa

Gluteal surface

Iliac tuberosity

Sacropelvic surface

Posterior gluteal line

Lateral sacral crest

Iliac crest

Pelvic surface

S1

Sacrum [sacral
vertebrae I - V]

S2

Sacral canal

Ala; Wing of sacrum

Auricular surface

Ilium

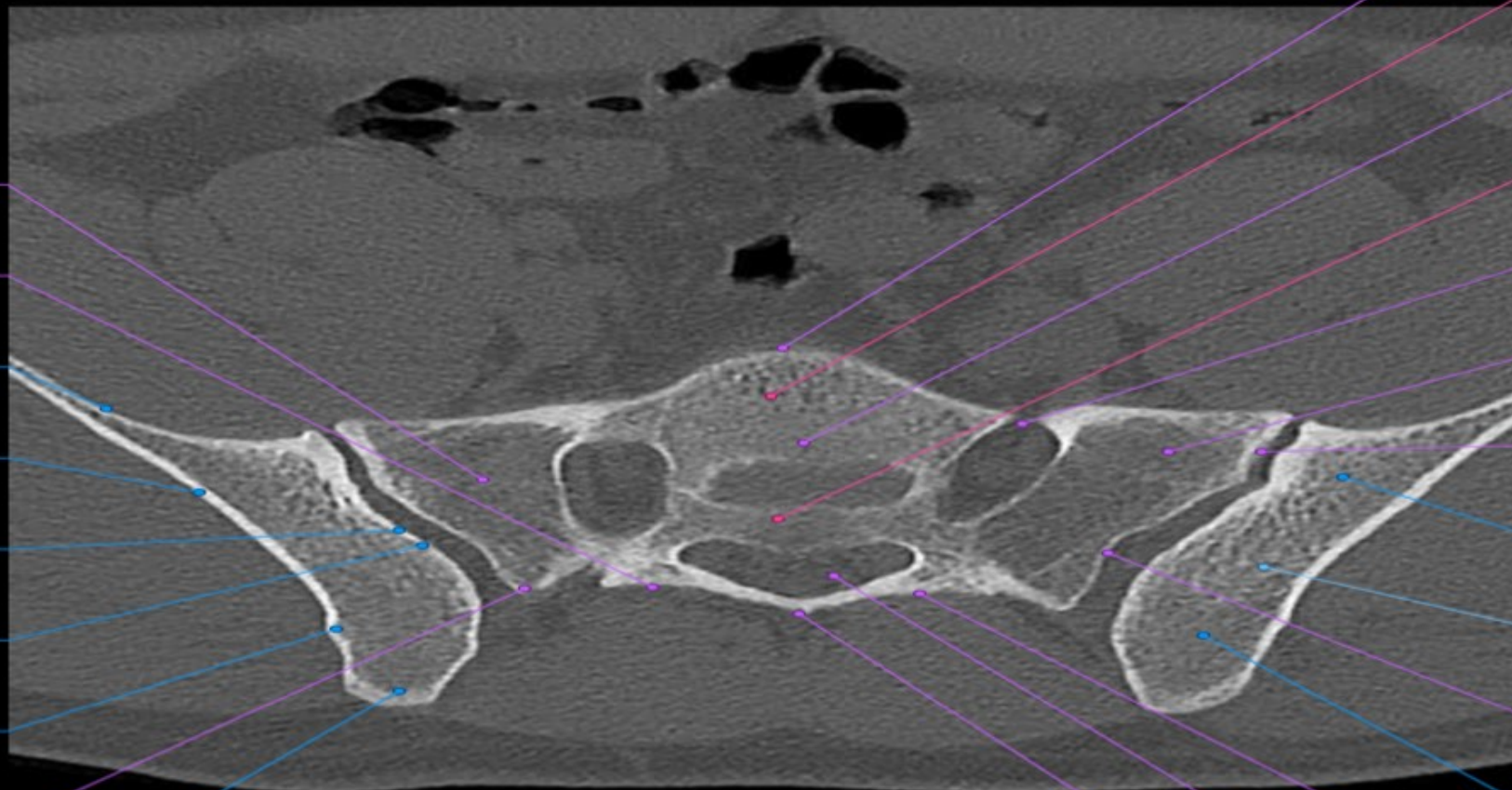
Hip bone; Coxal bone;
Pelvic bone

Sacral tuberosity

Ala of ilium; Wing of
ilium

Dorsal surface

Median sacral crest



Lateral part

Intermediate sacral crest

Iliac fossa

Gluteal surface

Iliac tuberosity

Sacropelvic surface

Posterior gluteal line

Lateral sacral crest

Iliac crest

Pelvic surface

S1

Sacrum [sacral
vertebrae I - V]

S2

Anterior sacral foramina

Ala; Wing of sacrum

Auricular surface

Ilium

Hip bone; Coxal bone;
Pelvic bone

Sacral tuberosity

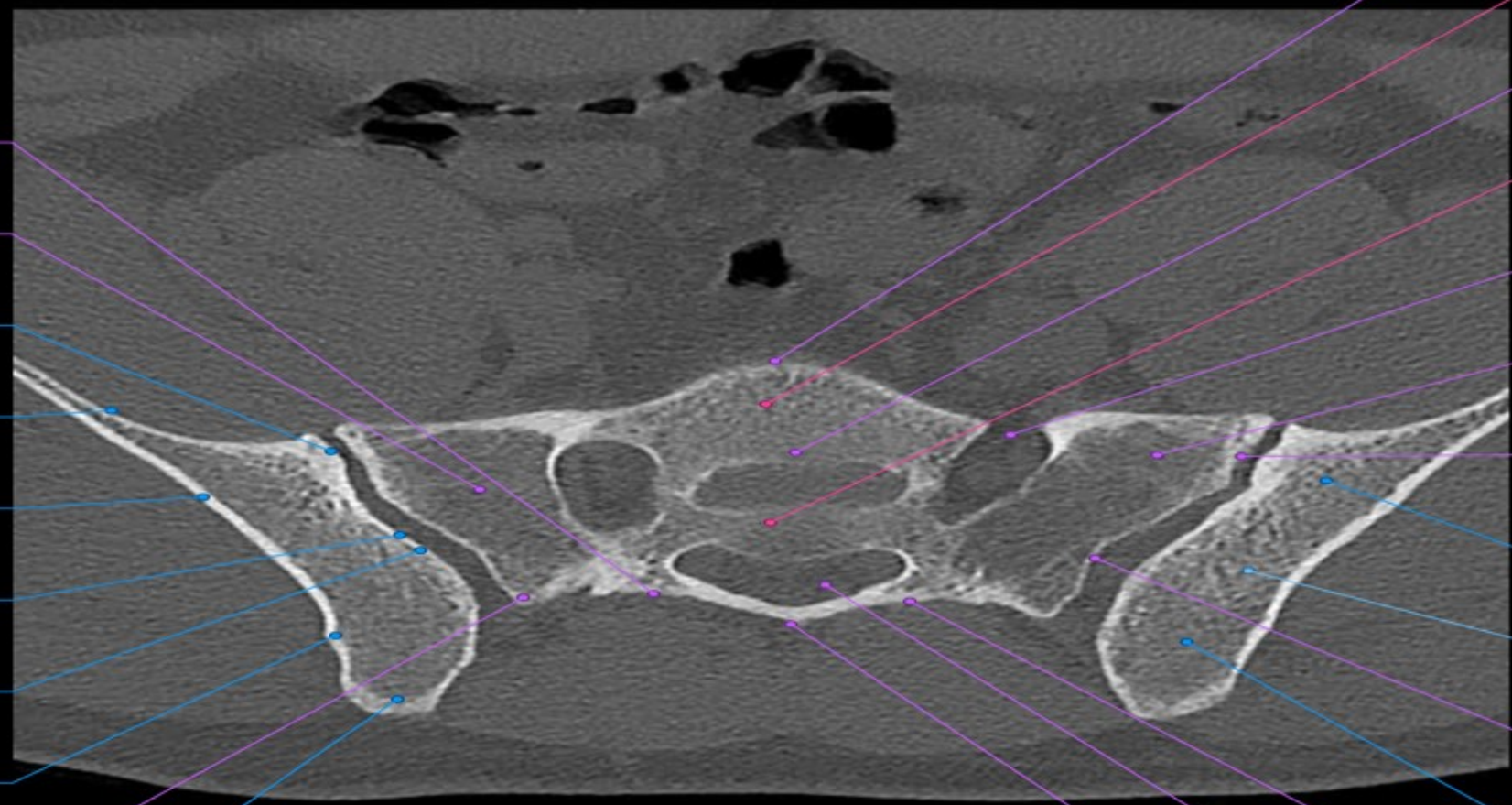
Ala of ilium; Wing of
ilium

Dorsal surface

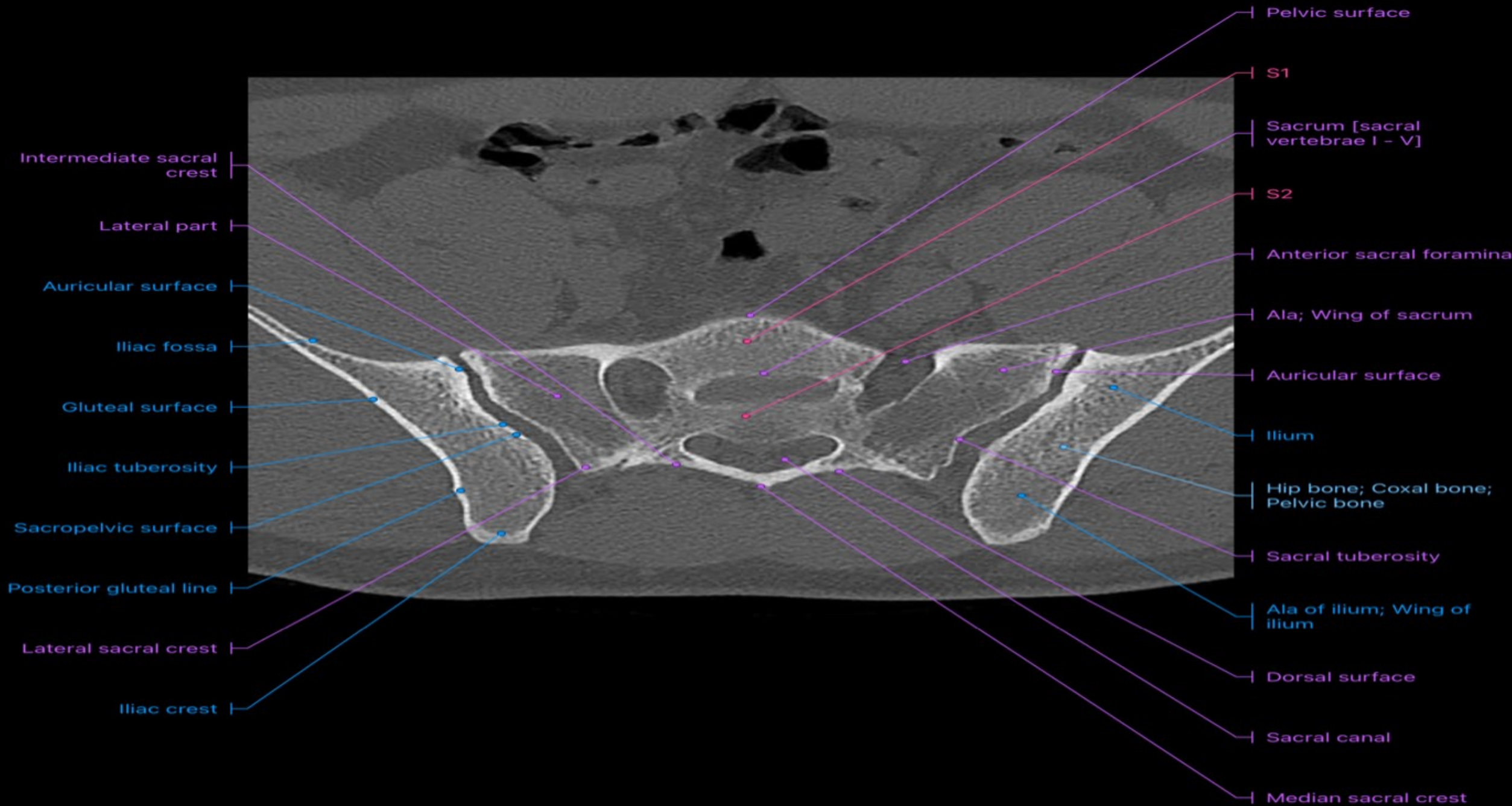
Sacral canal

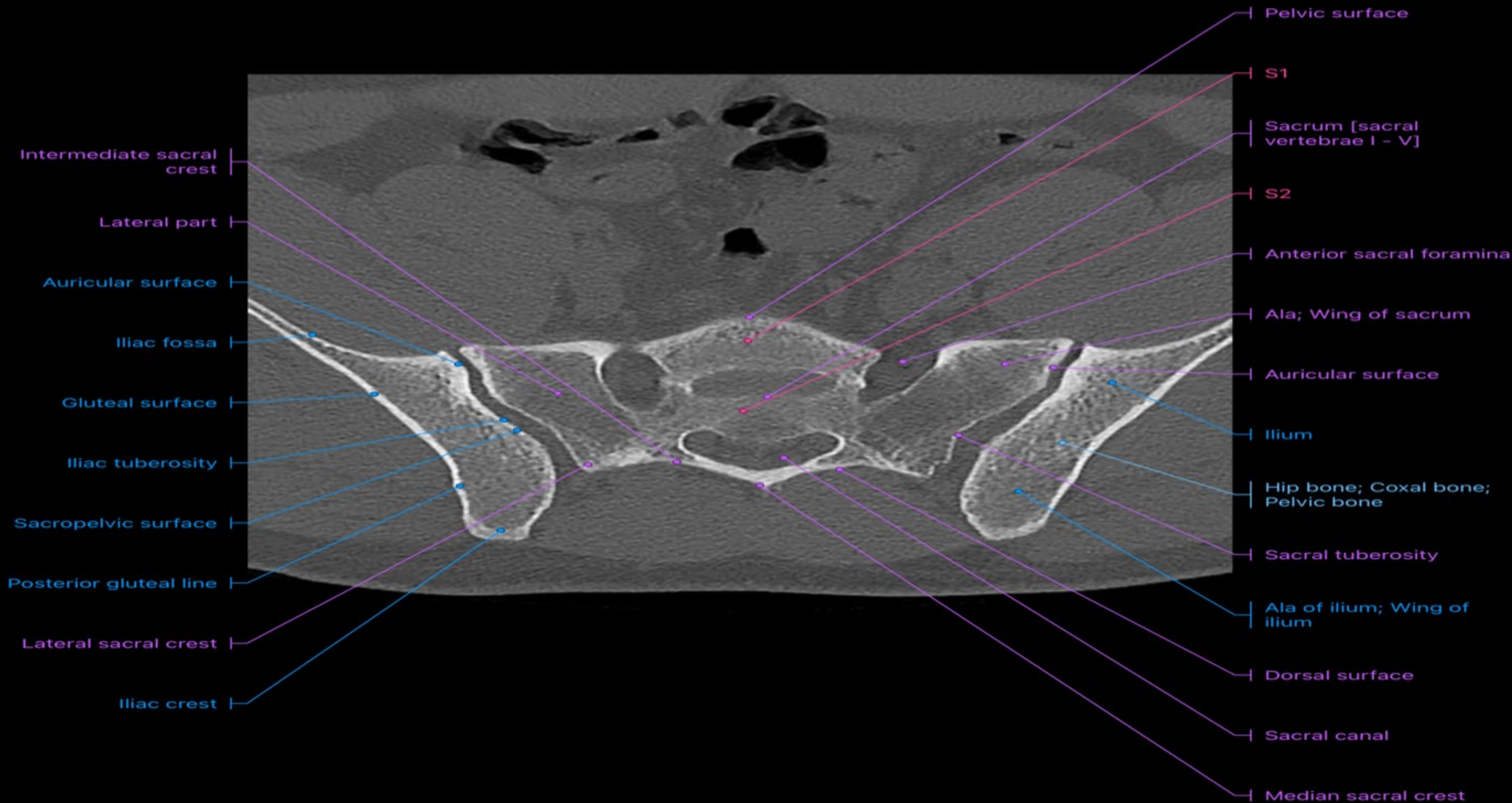
Median sacral crest

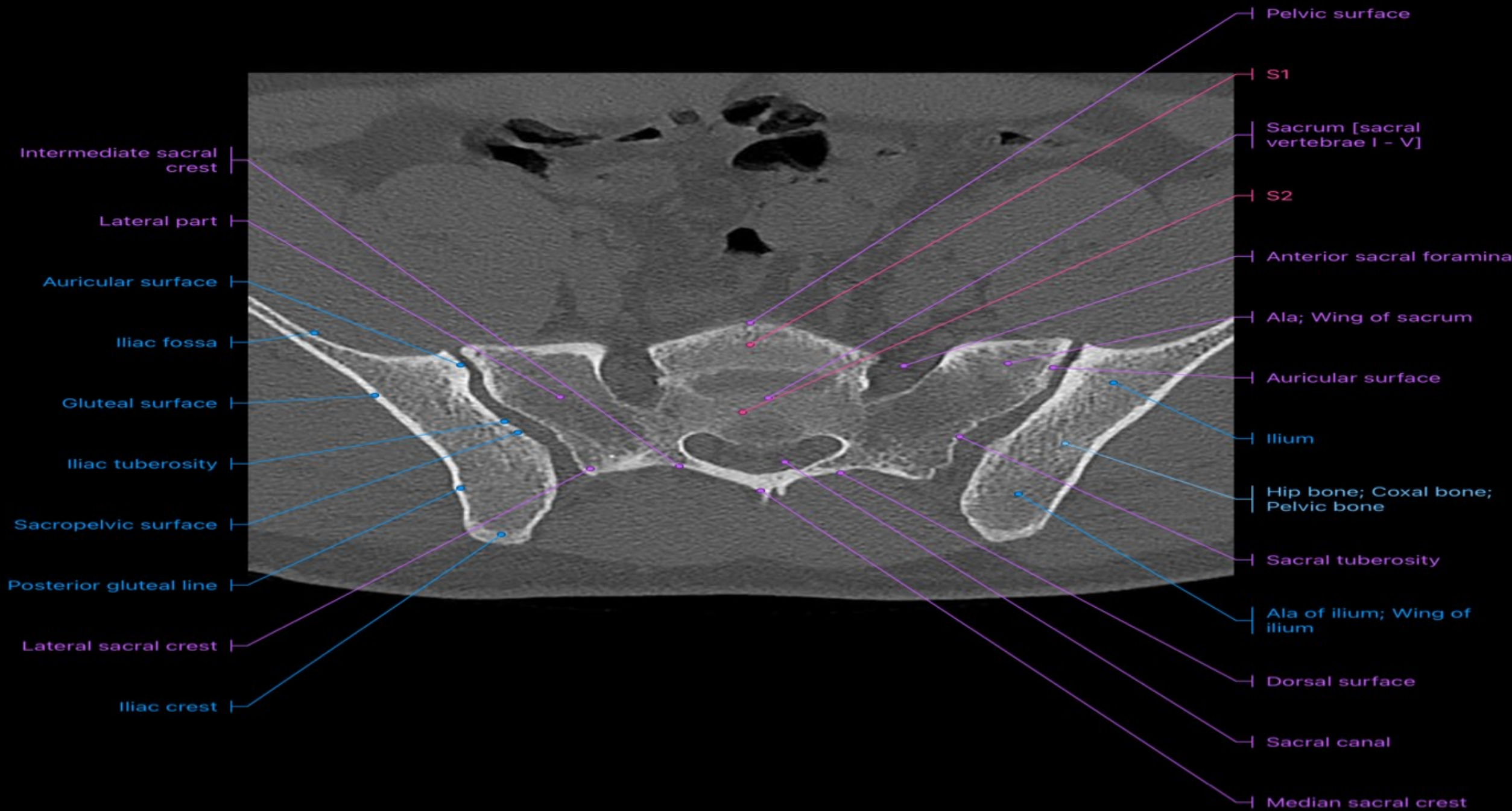
Intermediate sacral crest
Lateral part
Auricular surface
Iliac fossa
Gluteal surface
Iliac tuberosity
Sacropelvic surface
Posterior gluteal line
Lateral sacral crest
Iliac crest

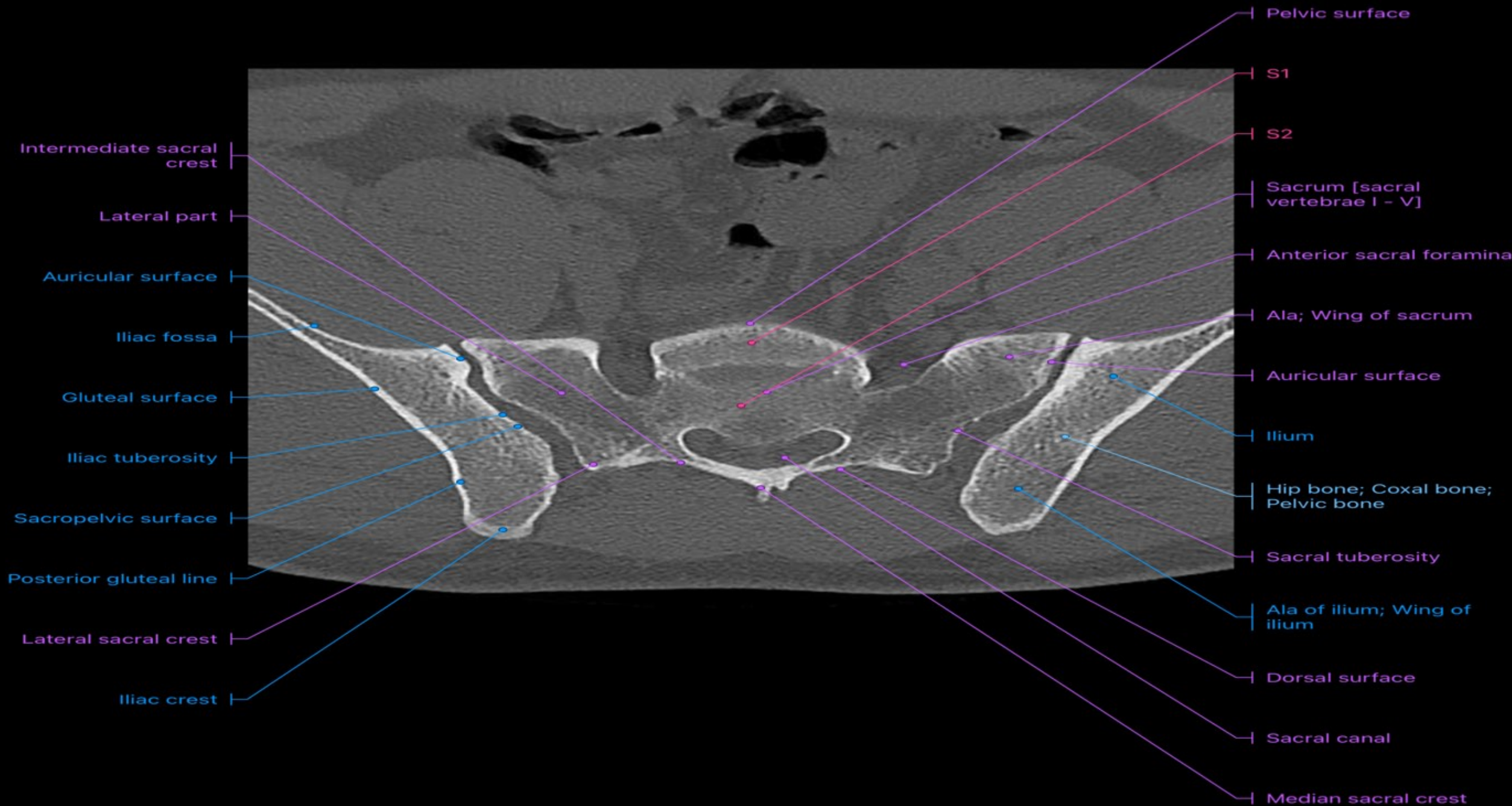


Pelvic surface
S1
Sacrum [sacral
vertebrae I - V]
S2
Anterior sacral foramina
Ala; Wing of sacrum
Auricular surface
Ilium
Hip bone; Coxal bone;
Pelvic bone
Sacral tuberosity
Ala of ilium; Wing of
ilium
Dorsal surface
Sacral canal
Median sacral crest









Intermediate sacral crest

Lateral part

Auricular surface

Iliac fossa

Gluteal surface

Iliac tuberosity

Sacropelvic surface

Posterior gluteal line

Lateral sacral crest

Iliac crest

Pelvic surface

S1

S2

Sacrum [sacral
vertebrae I - V]

Anterior sacral foramina

Ala; Wing of sacrum

Auricular surface

Ilium

Hip bone; Coxal bone;
Pelvic bone

Sacral tuberosity

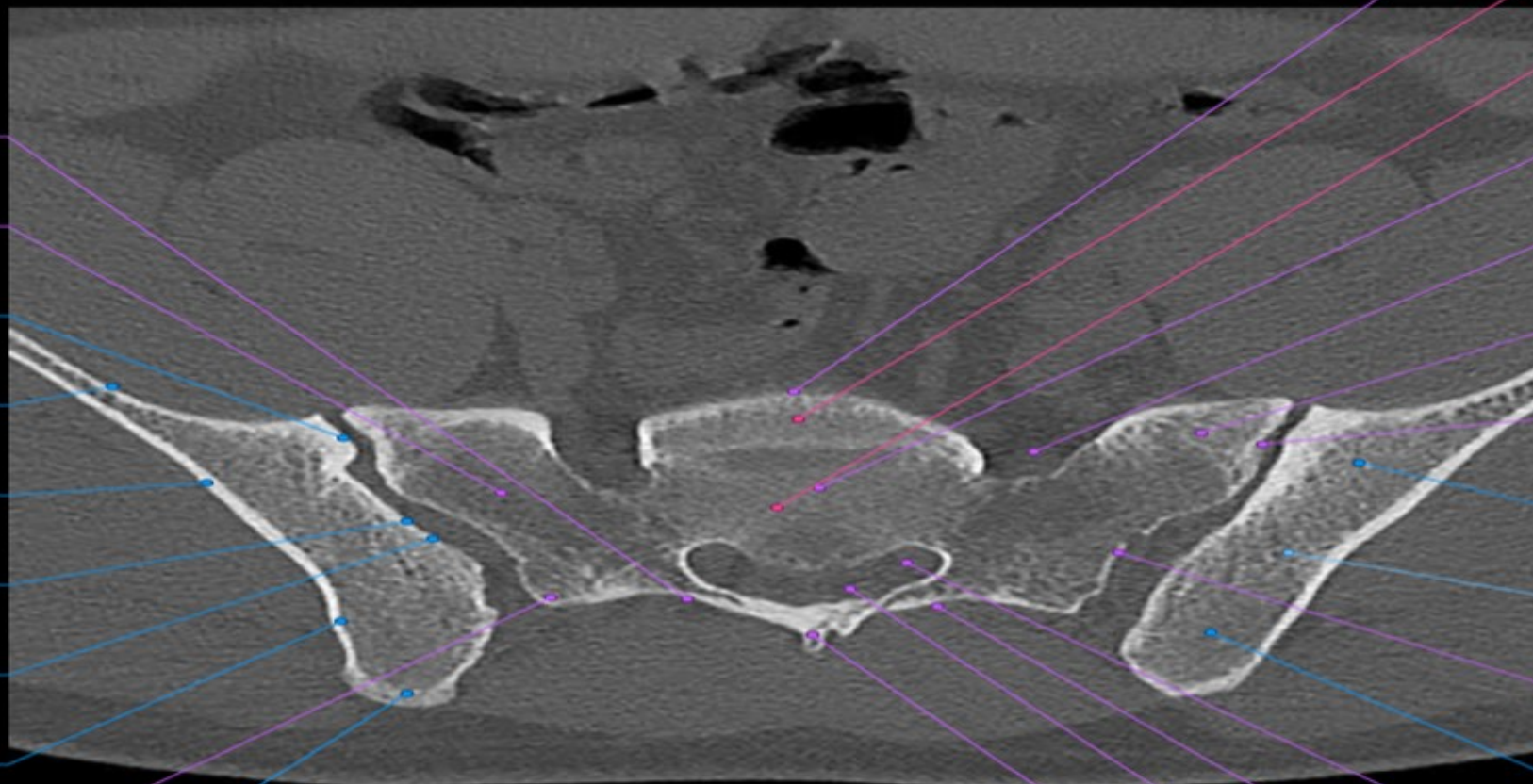
Ala of ilium; Wing of
ilium

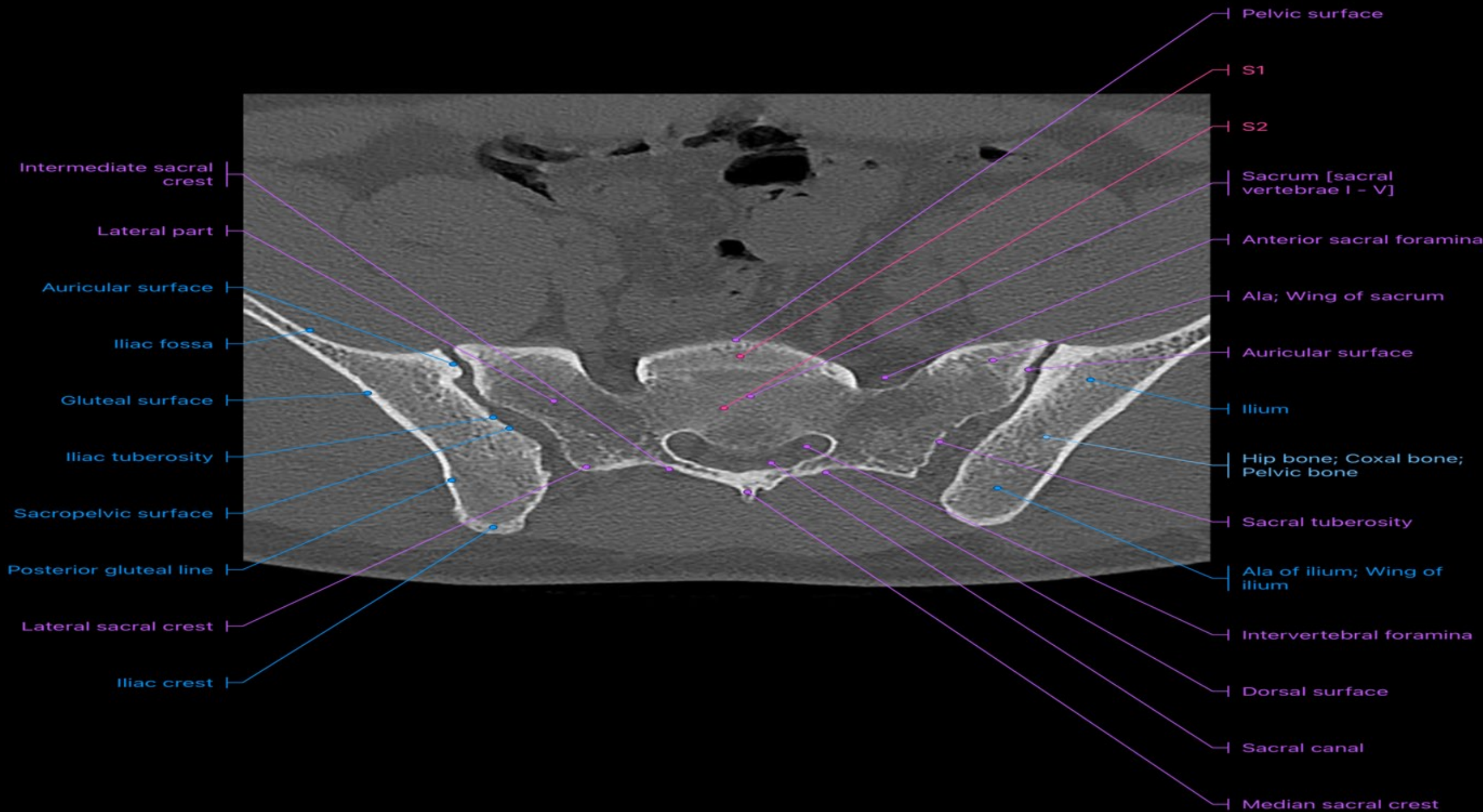
Intervertebral foramina

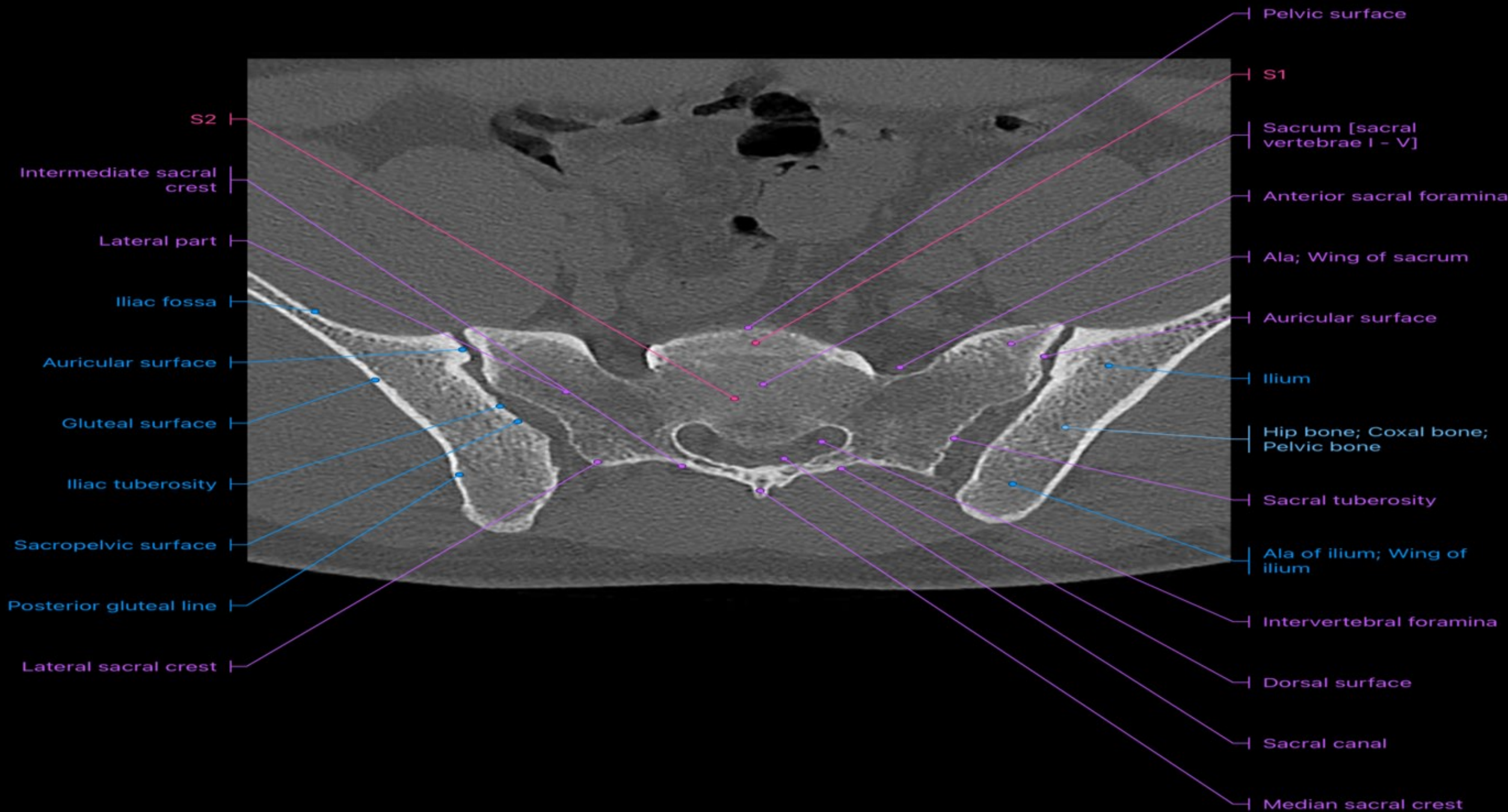
Dorsal surface

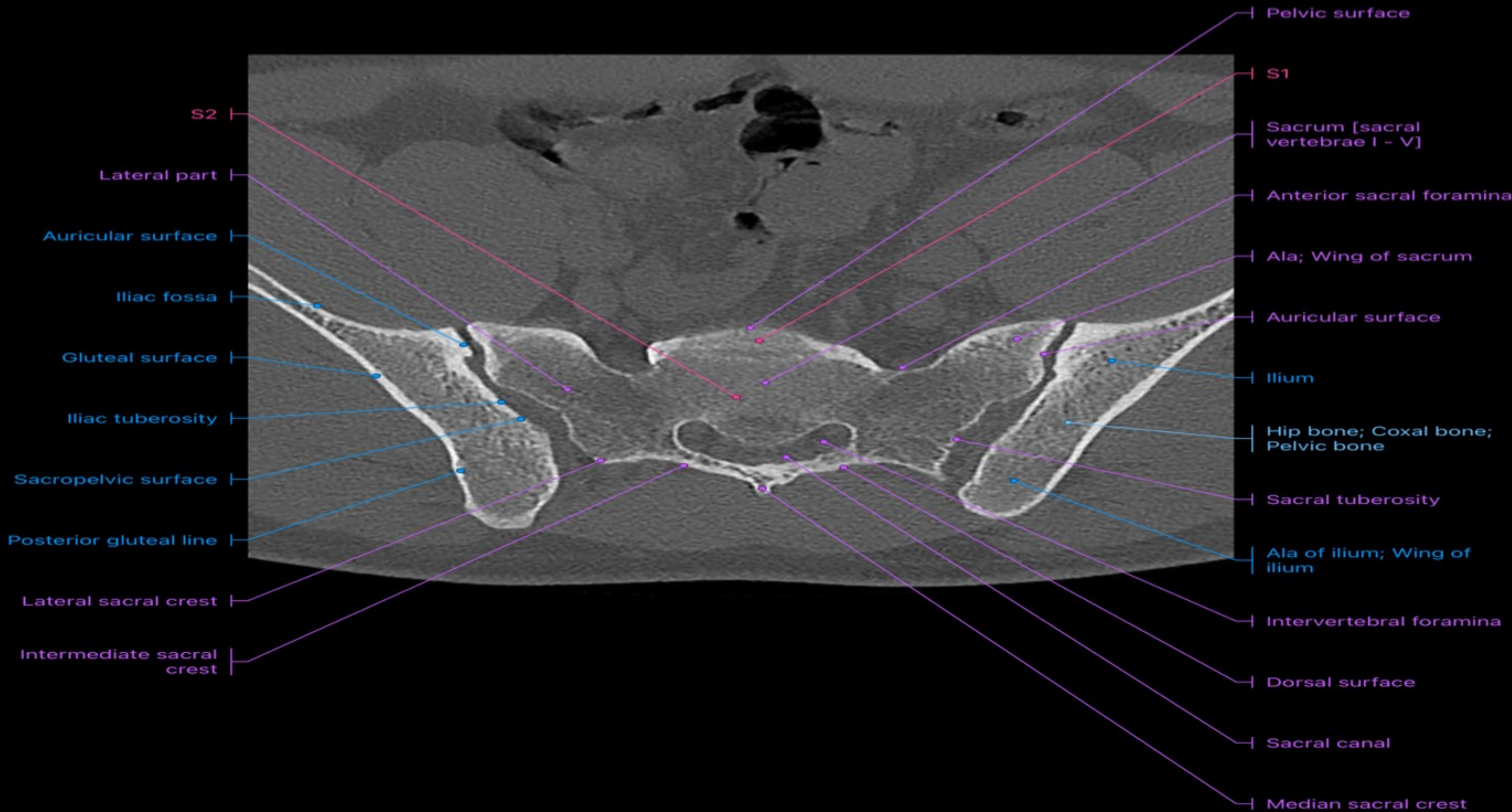
Sacral canal

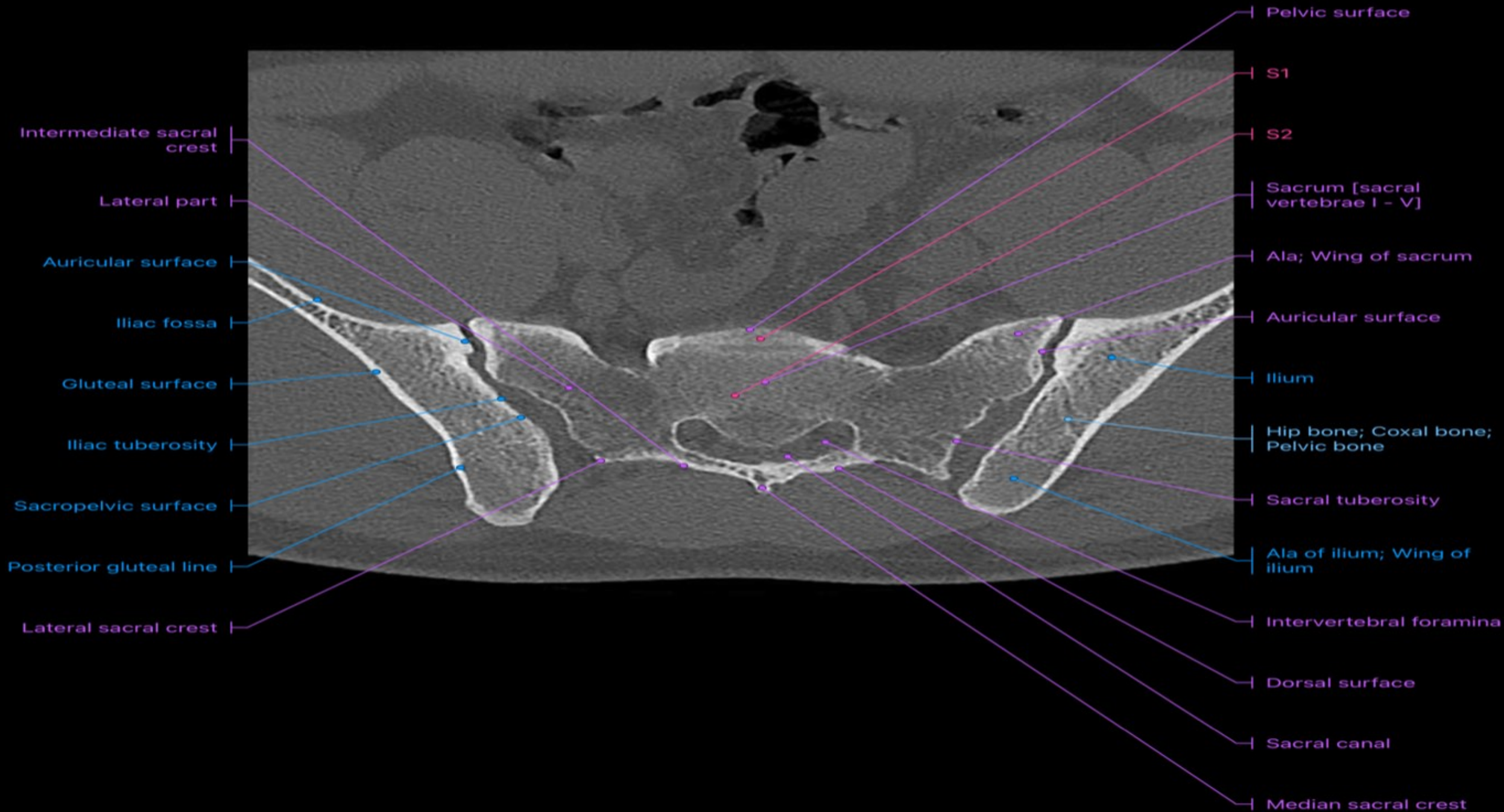
Median sacral crest

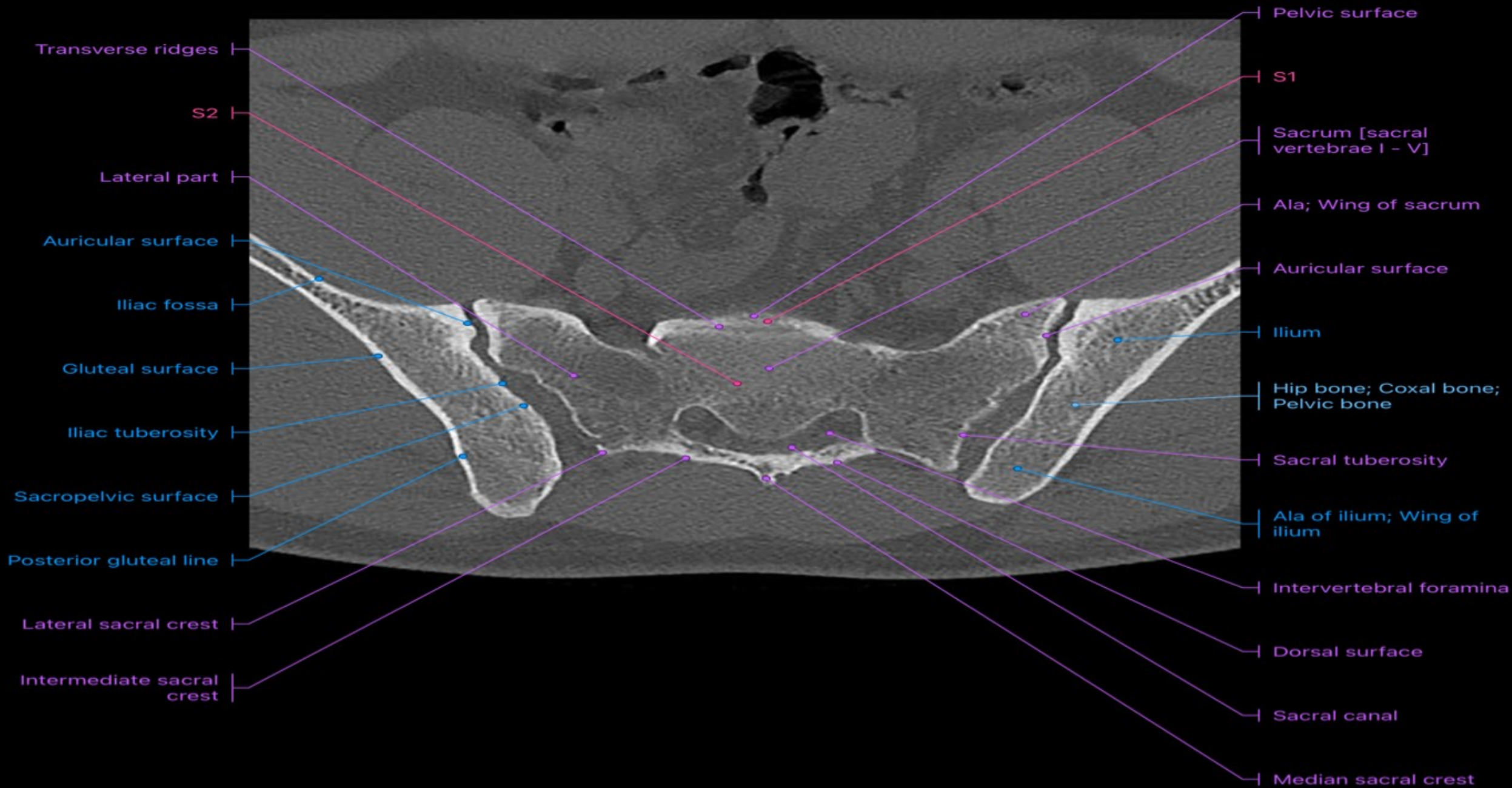


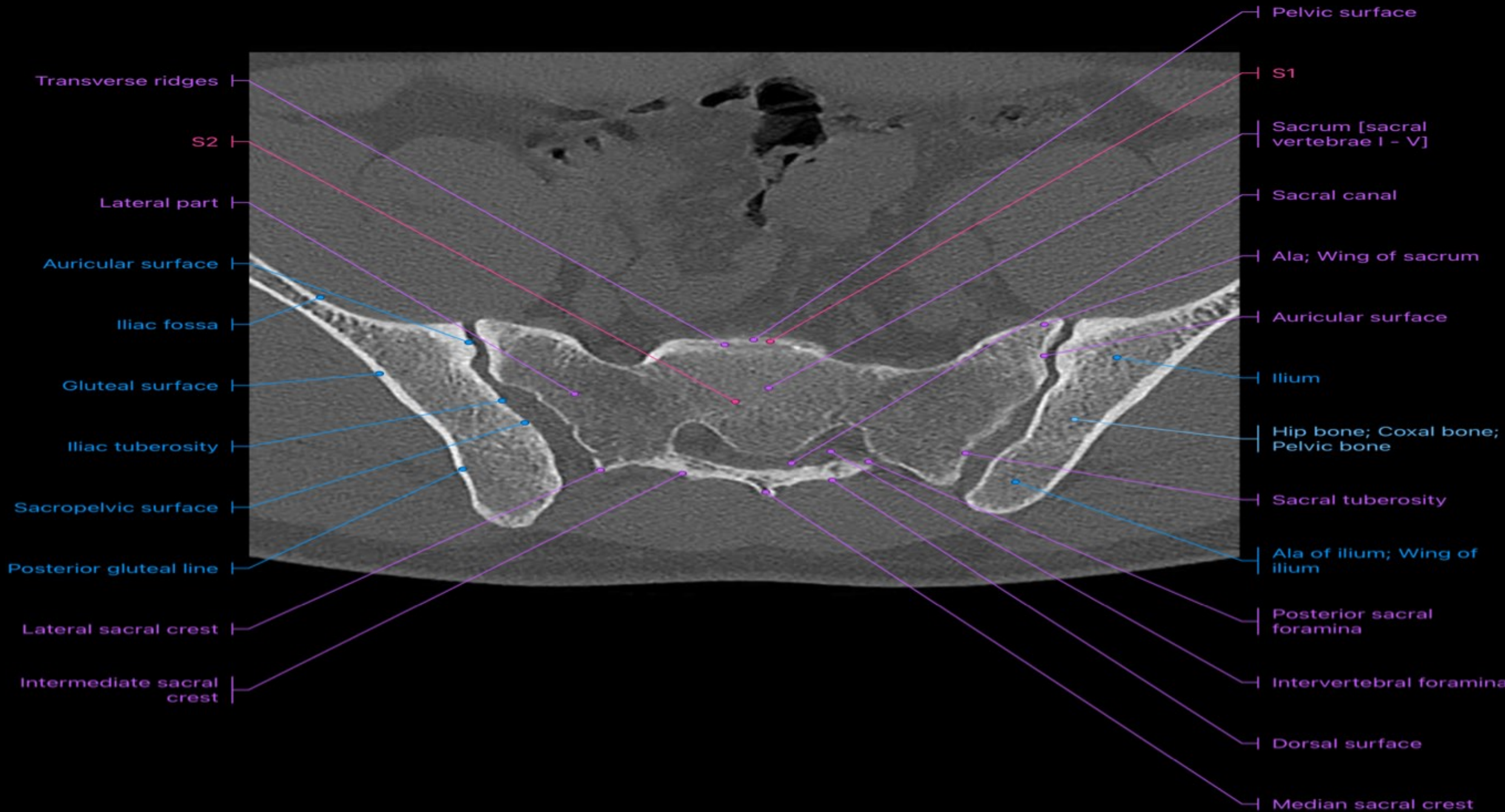


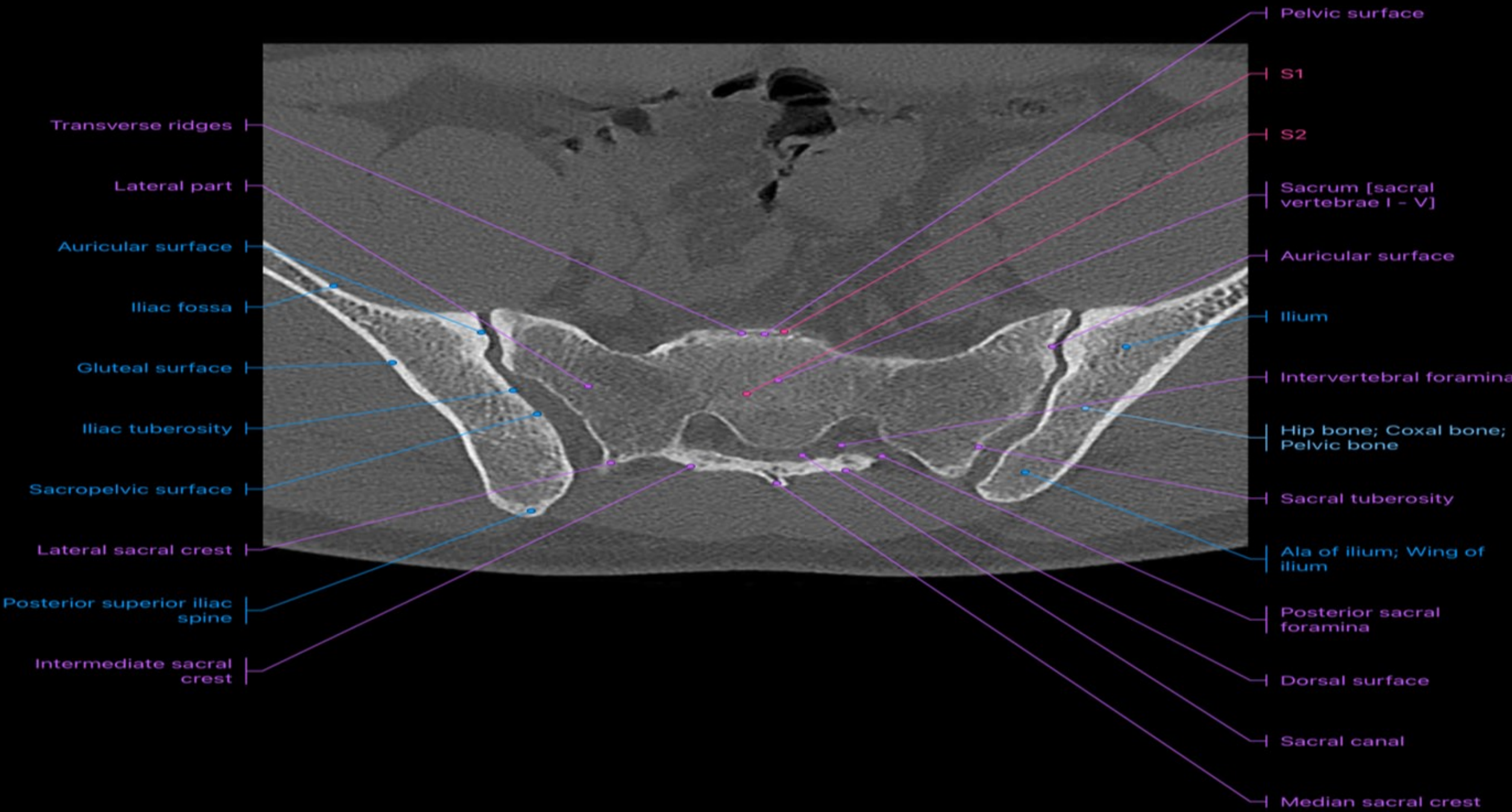


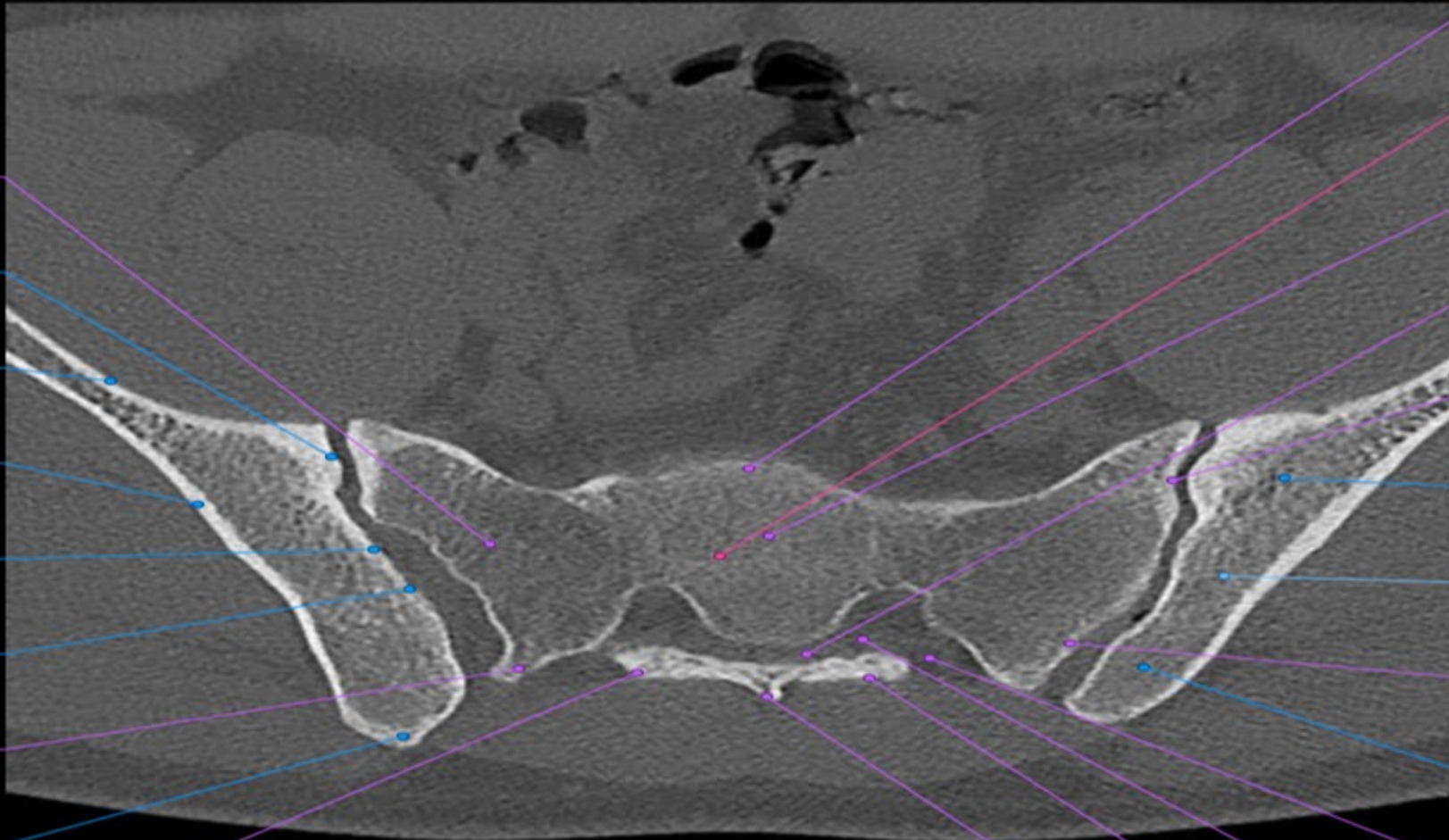












Pelvic surface

S2

Sacrum [sacral
vertebrae I - V]

Sacral canal

Auricular surface

Ilium

Hip bone; Coxal bone;
Pelvic bone

Sacral tuberosity

Ala of ilium; Wing of
ilium

Posterior sacral
foramina

Intervertebral foramina

Dorsal surface

Median sacral crest

Lateral part

Auricular surface

Iliac fossa

Gluteal surface

Iliac tuberosity

Sacropelvic surface

Lateral sacral crest

Posterior superior iliac
spine

Intermediate sacral
crest

