

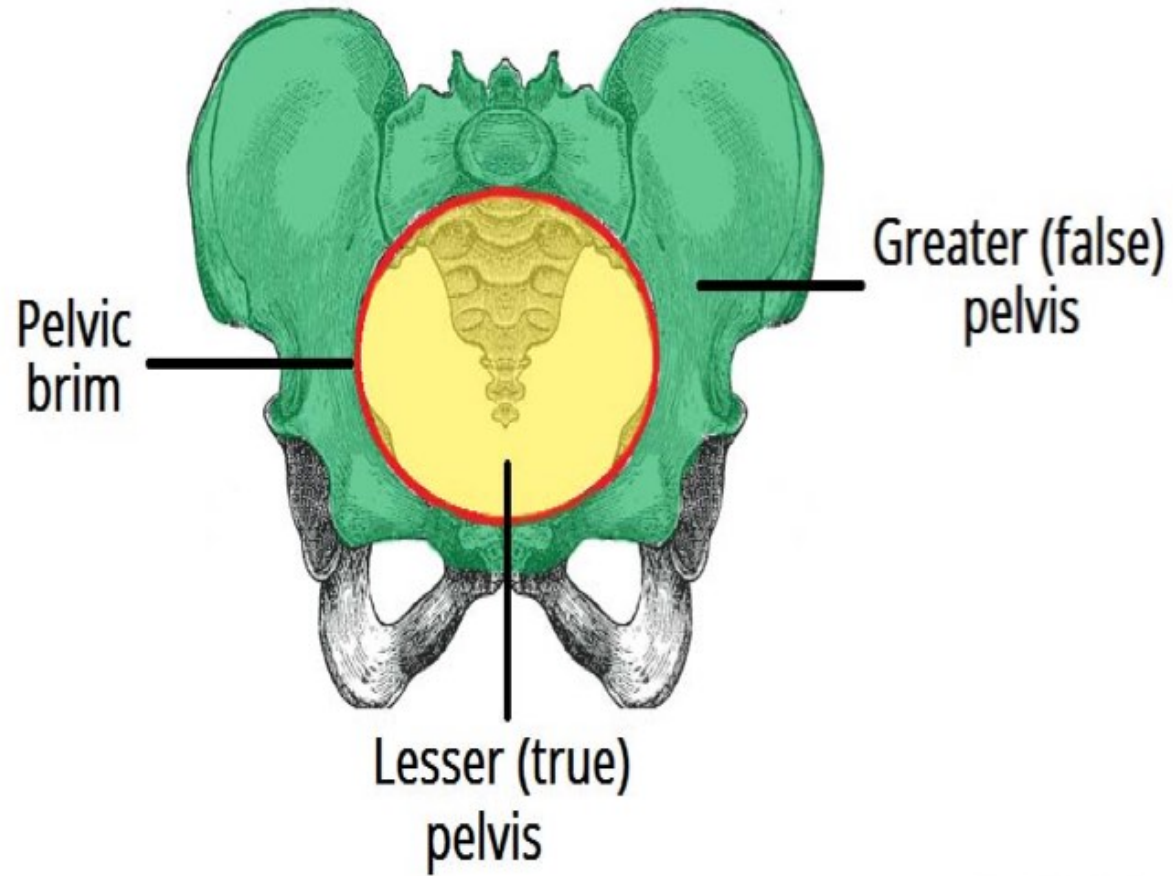
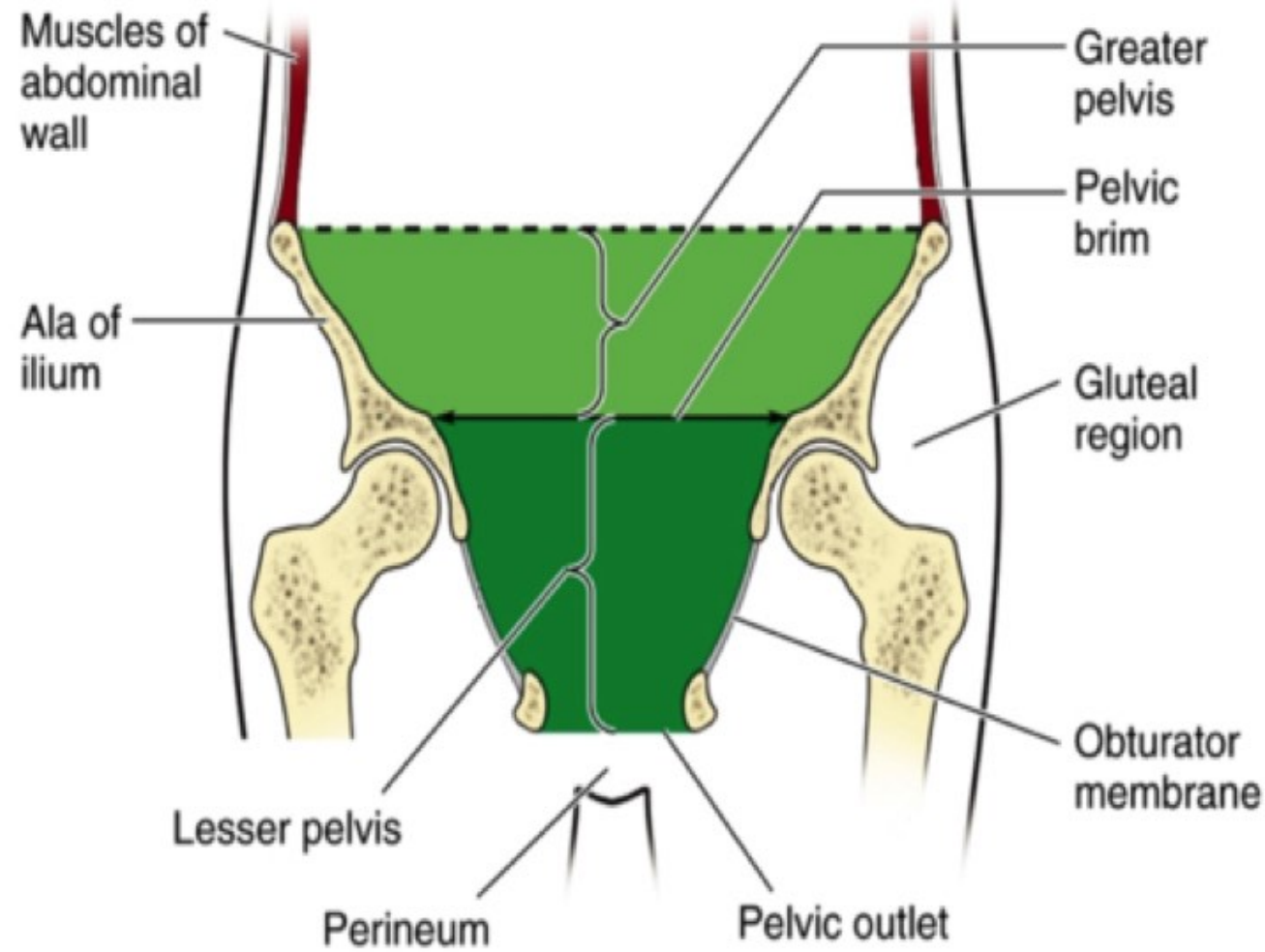
Pelvic Anatomy in CT scan

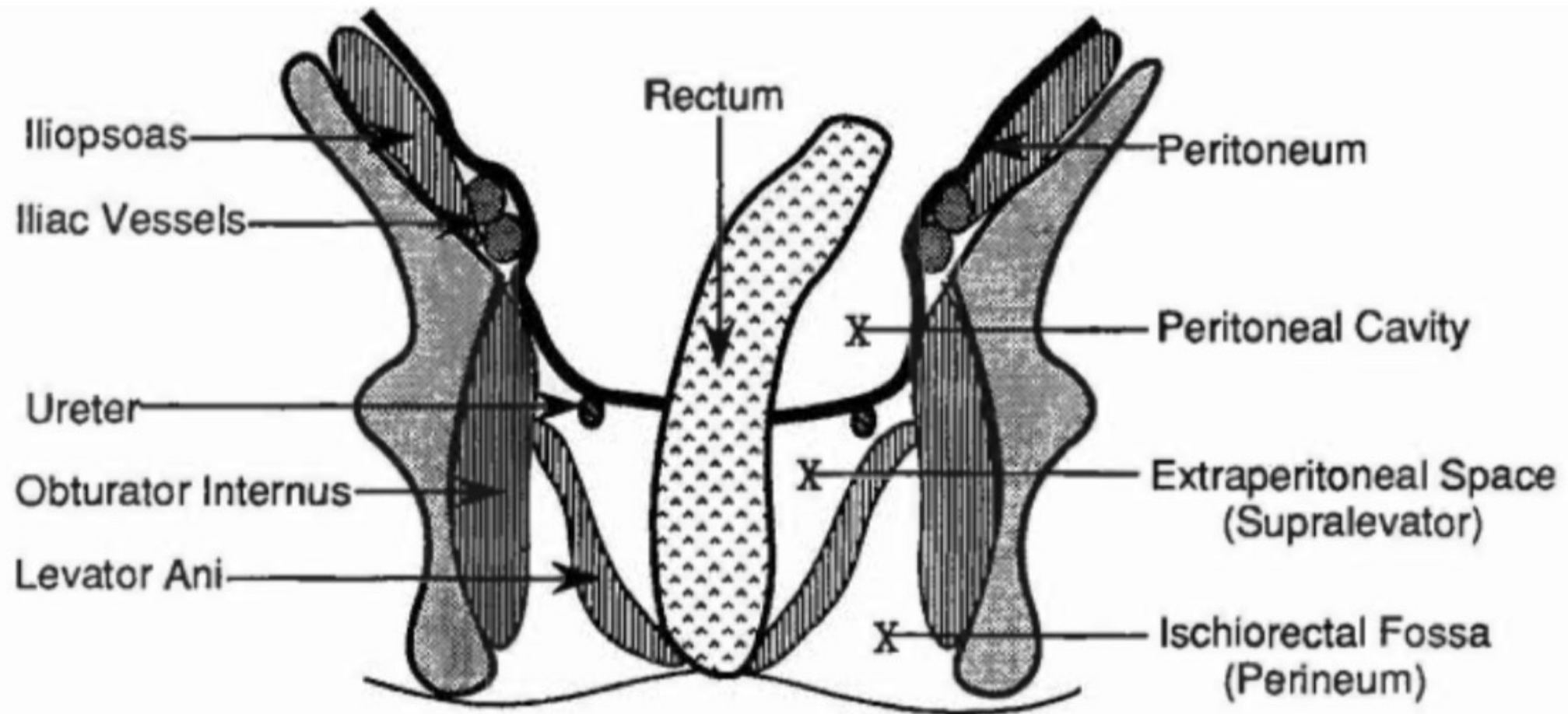
by

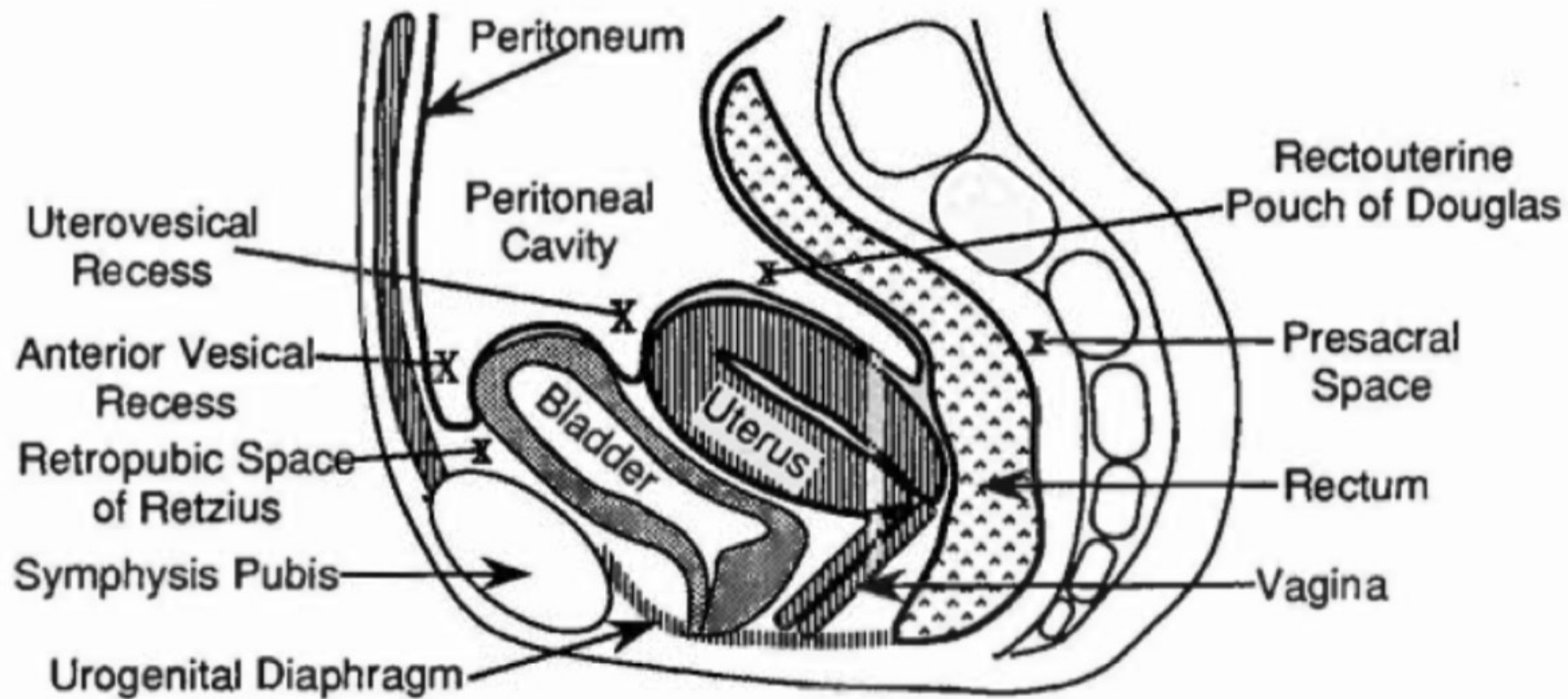
Dr Zool Hilmi Bin Awang

Landmarks

- Muscles
- Iliac and femoral vessels
- Rectum and colon
- Bladder and ureter, male (prostate, seminal vesicles and vas deferens), female (uterus and ovaries)
- Bones







A

